

Anatomie du rocher



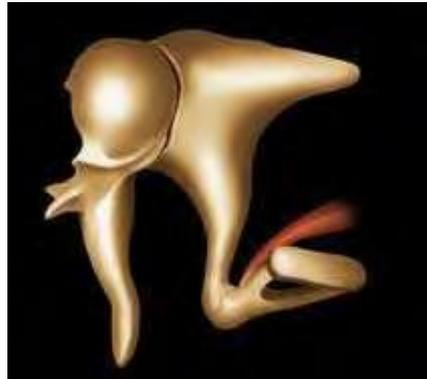

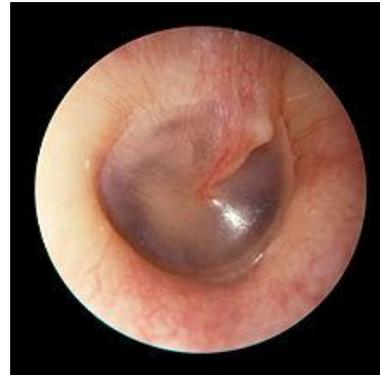

Dr Aude Lagier

EPU du 24 mars 2017



Avant
↑
→ Droite



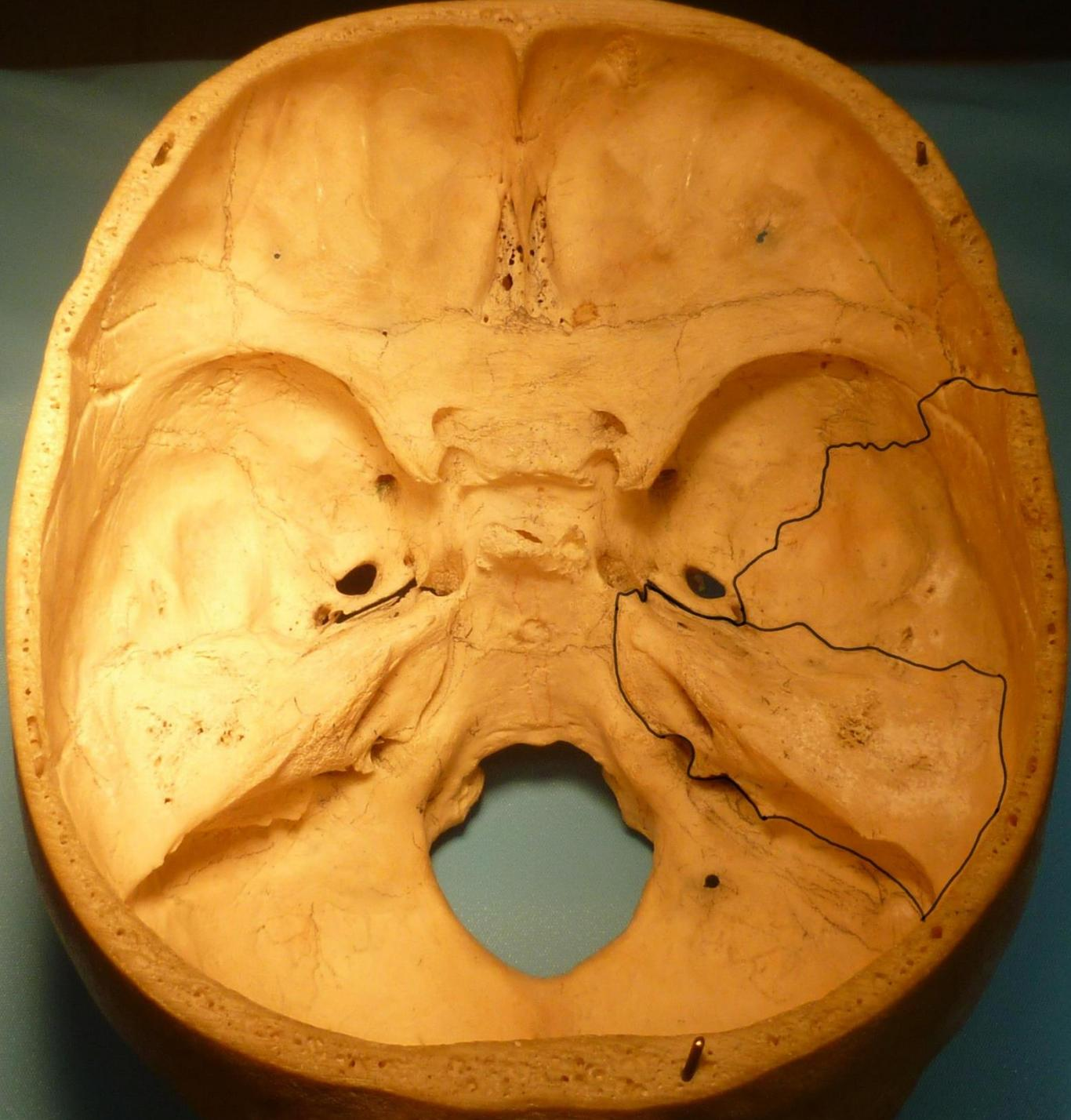

Avant



Droite





Avant



Droite



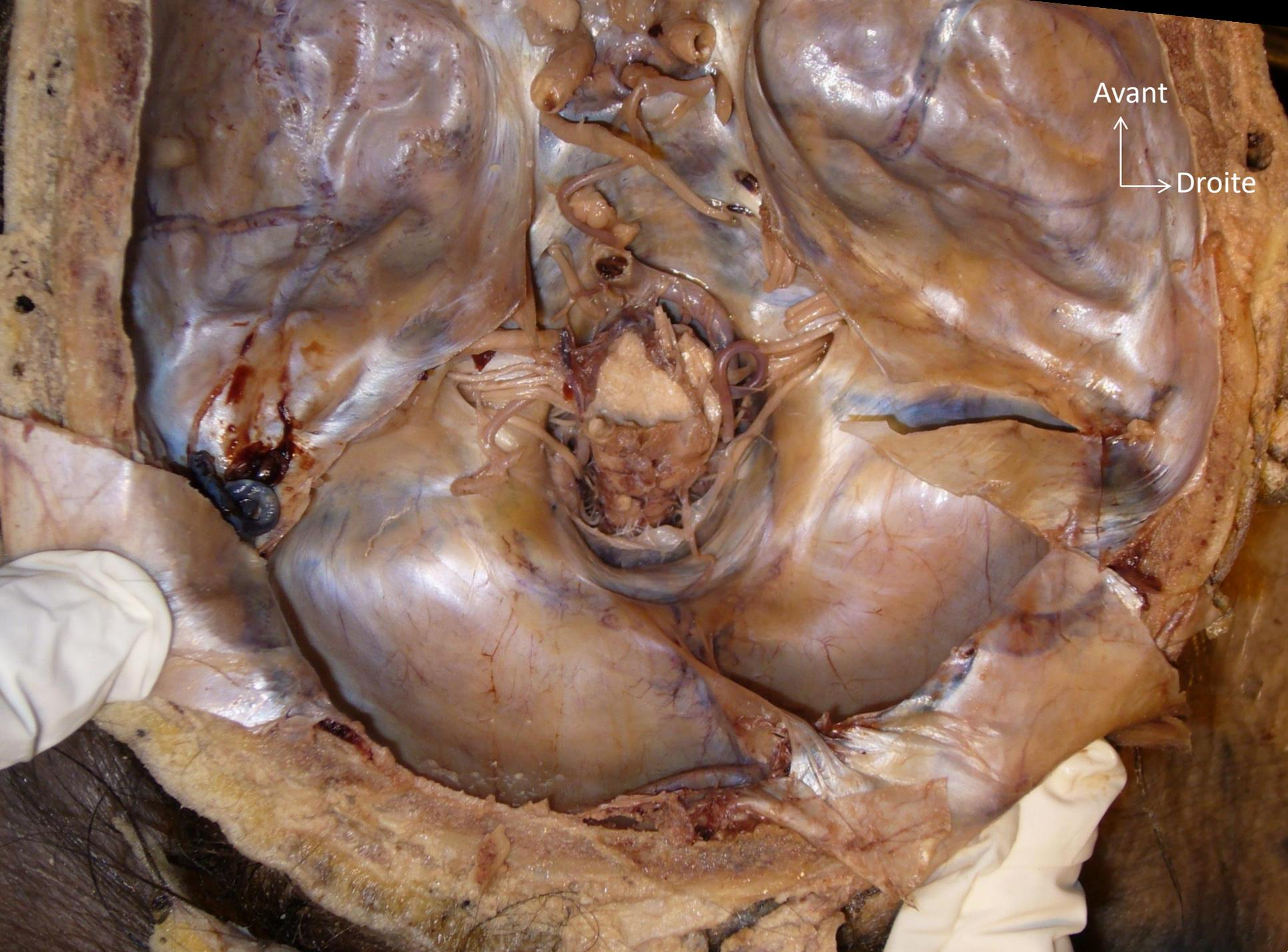

Avant



Droite





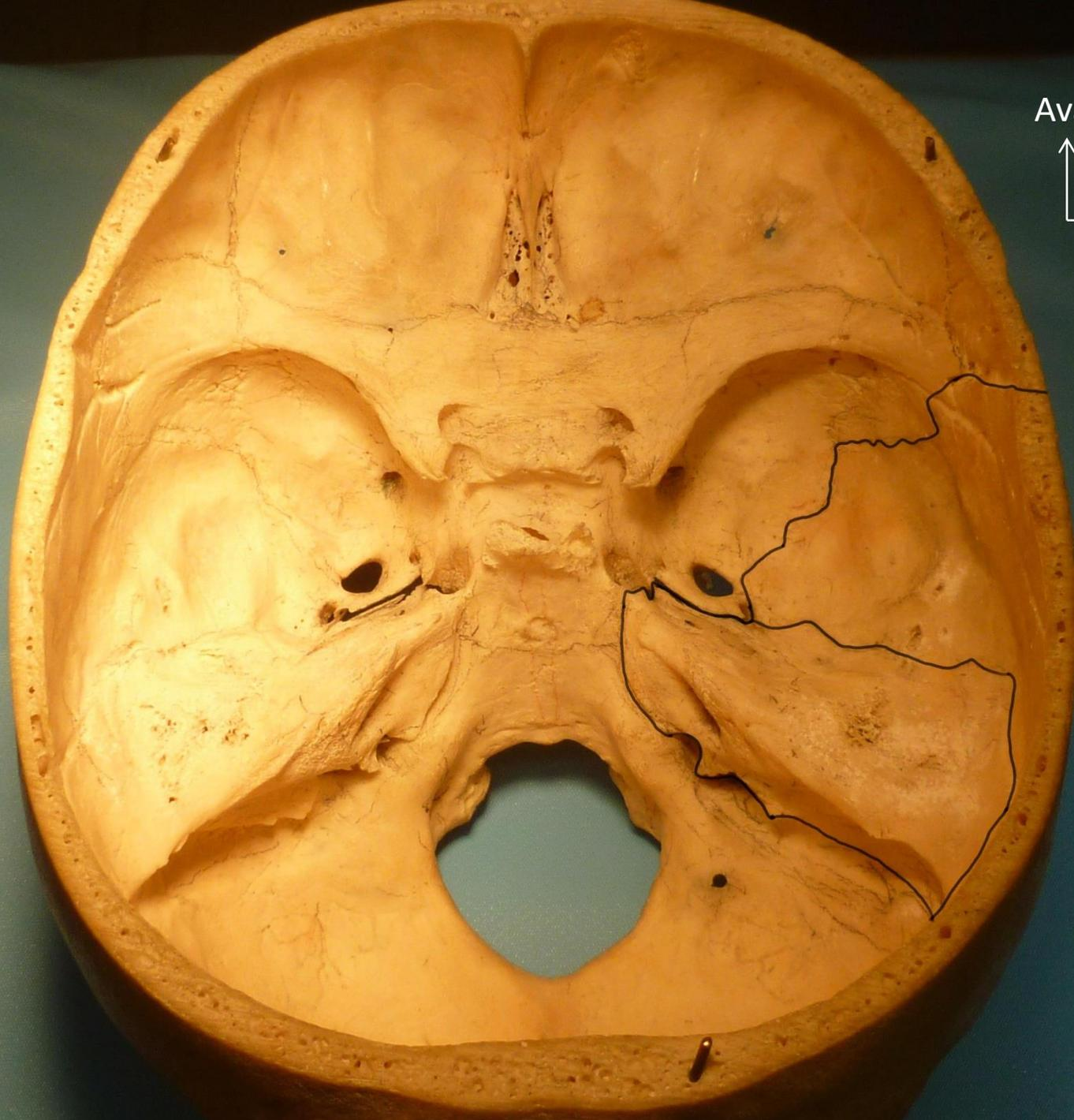

Avant
↑
→ Droite



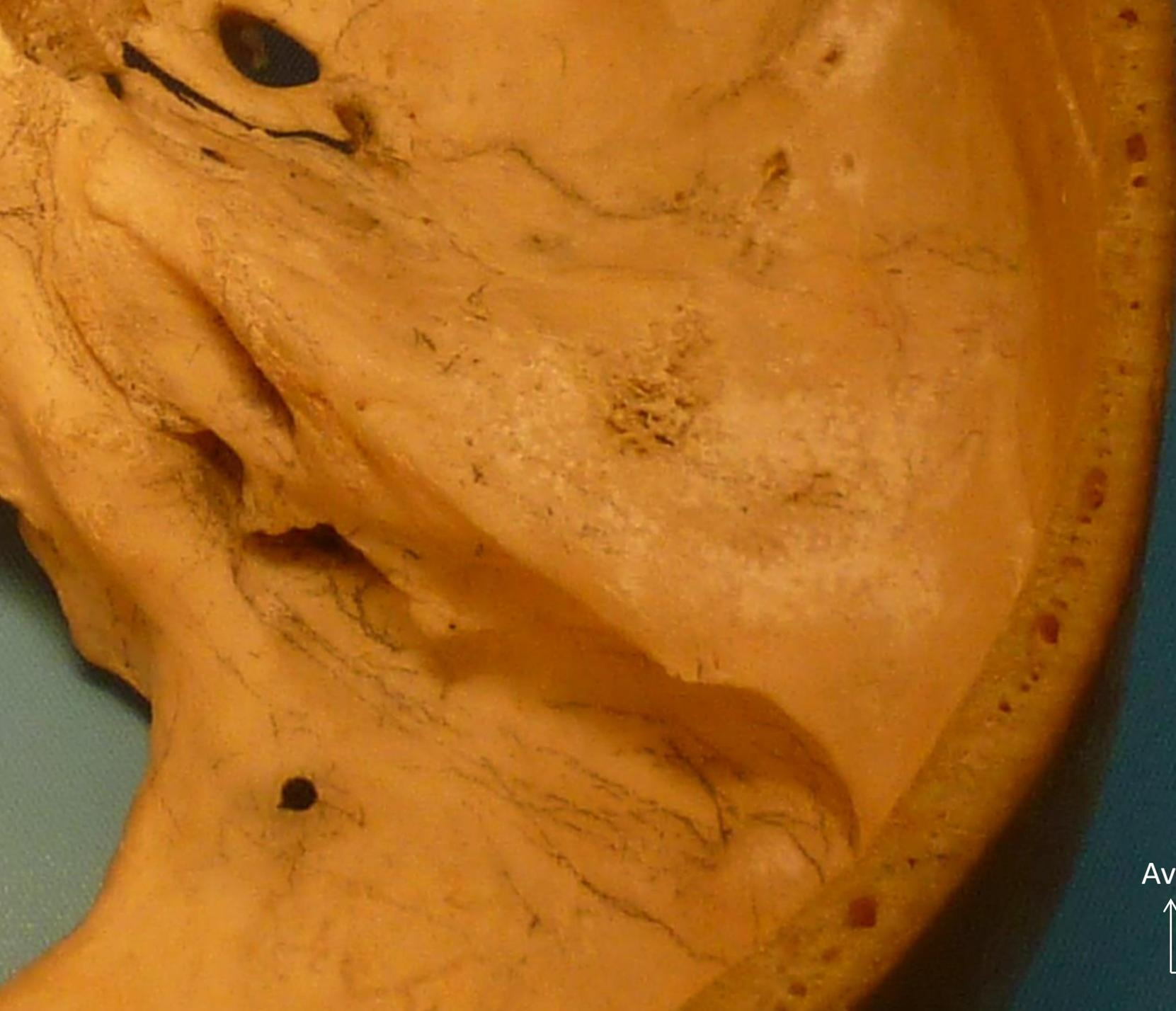

Avant

Droite





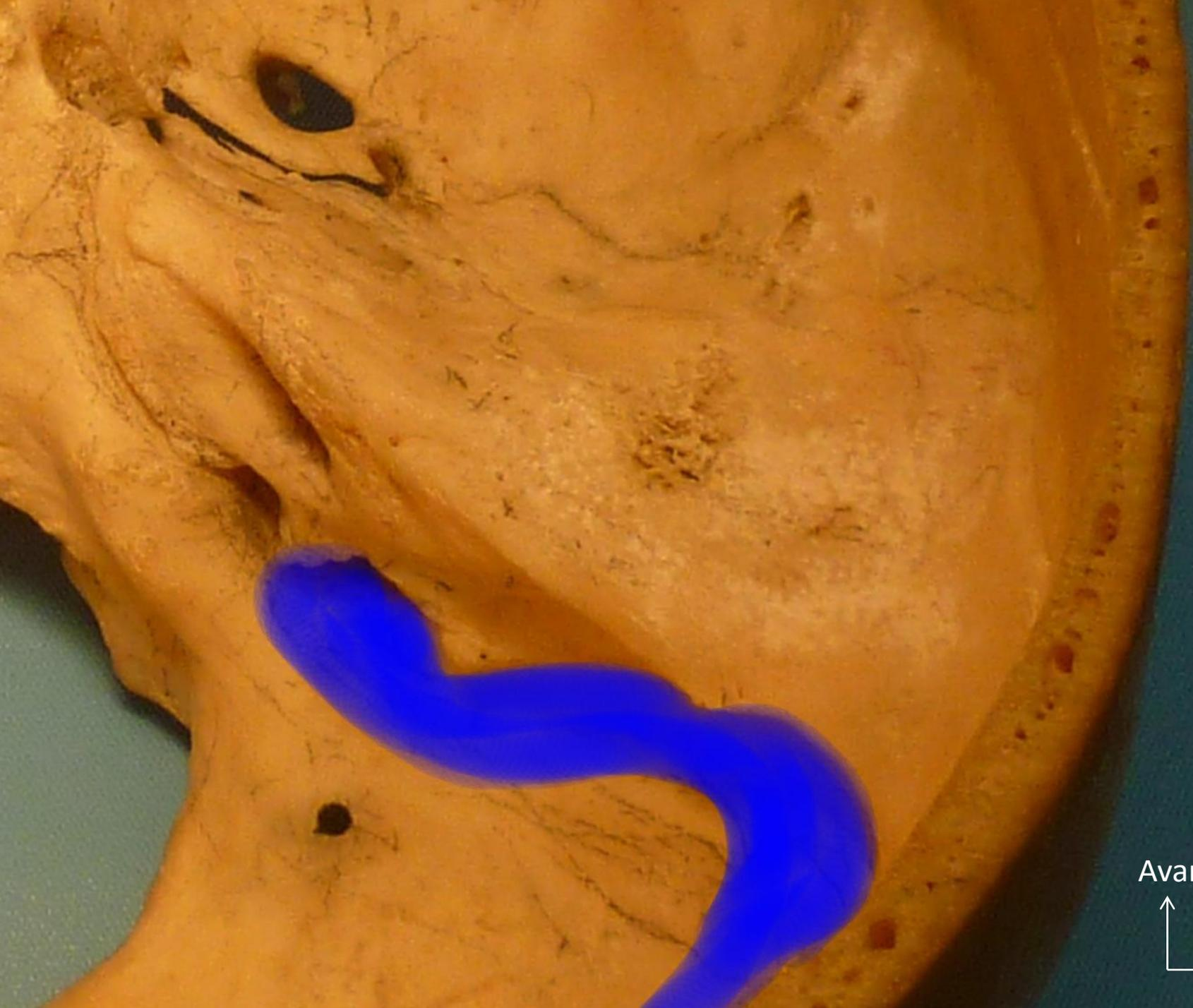

Avant
↑
Droite →

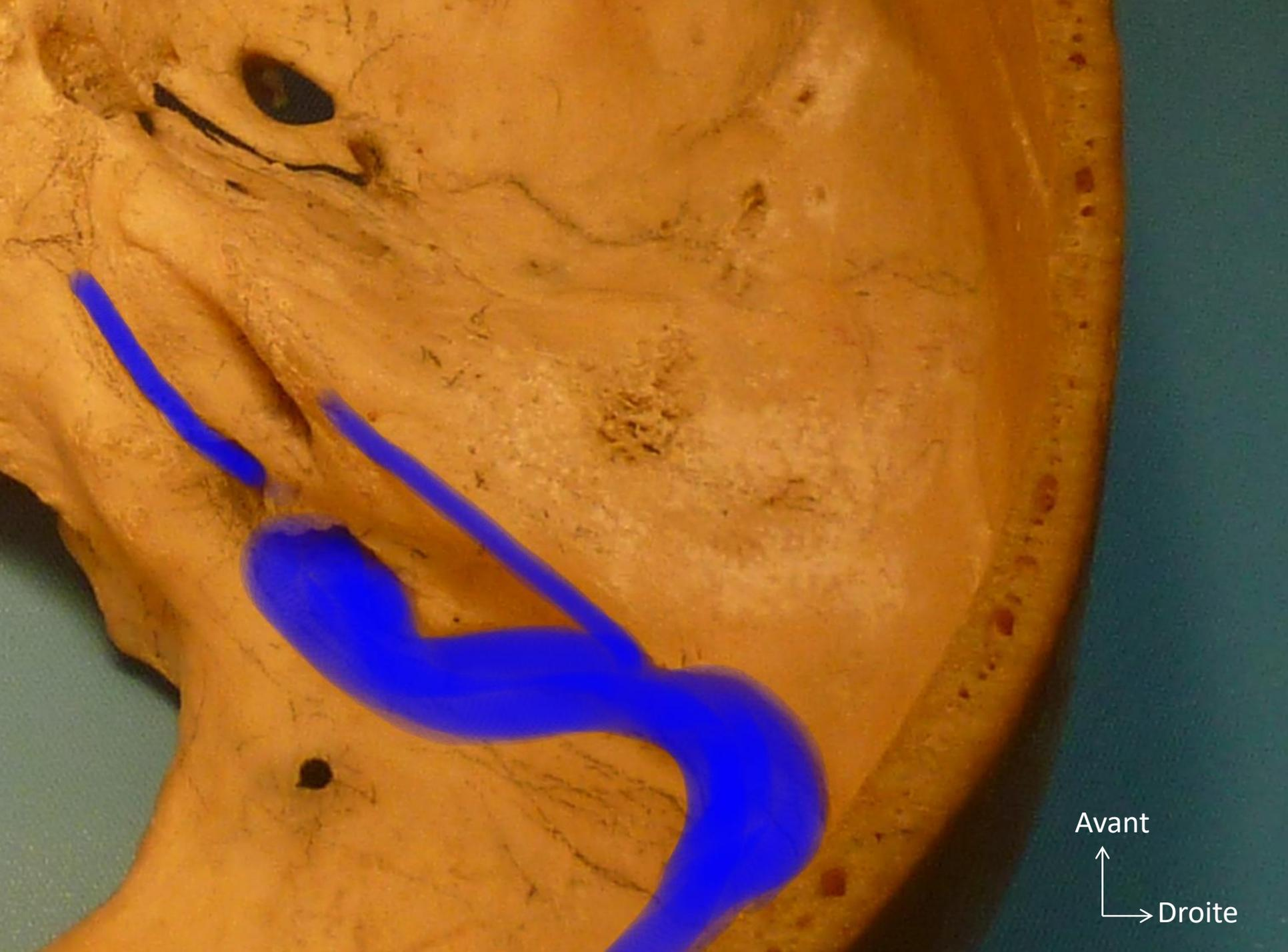

Avant



Droite



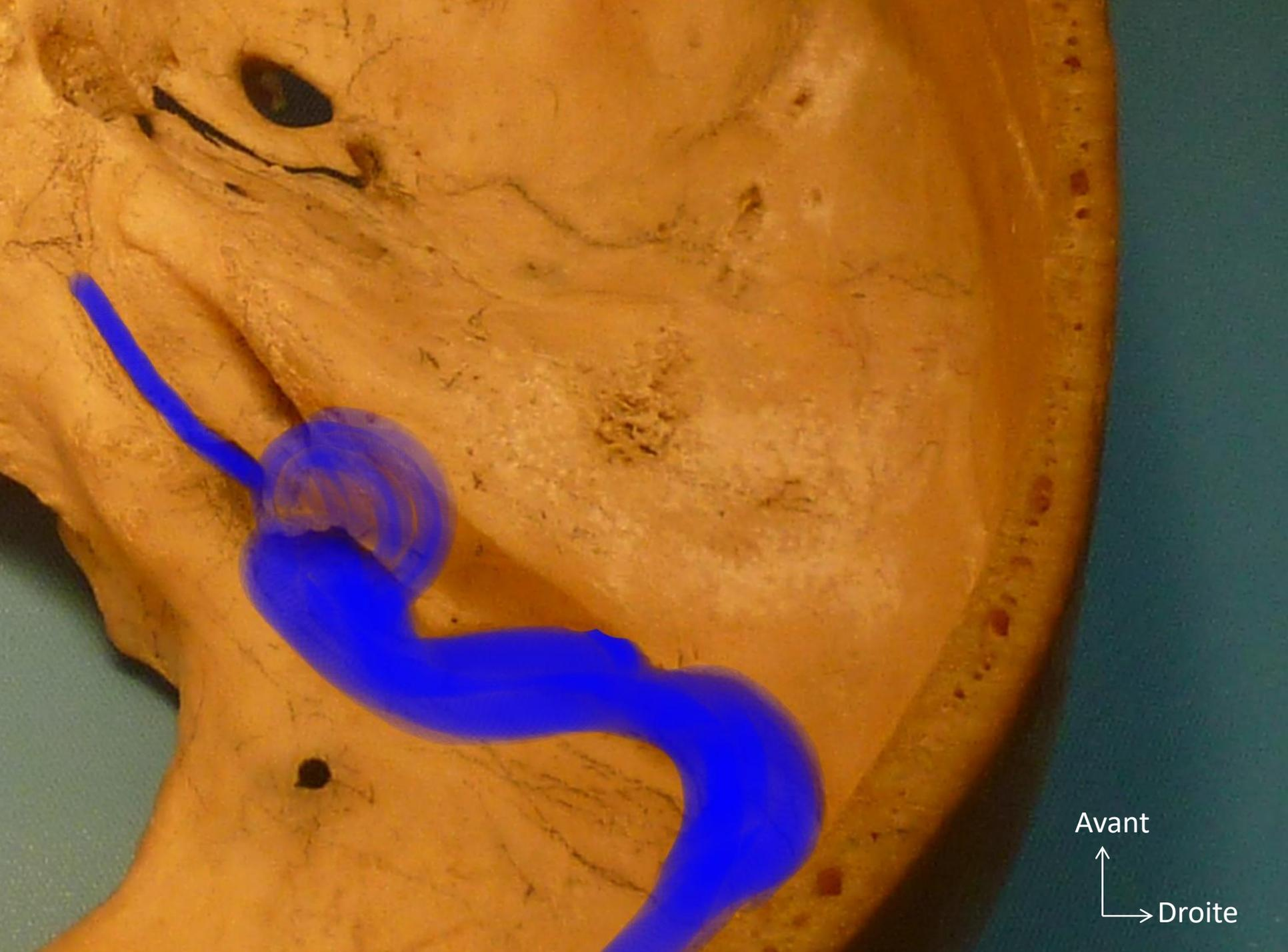

Avant

Droite

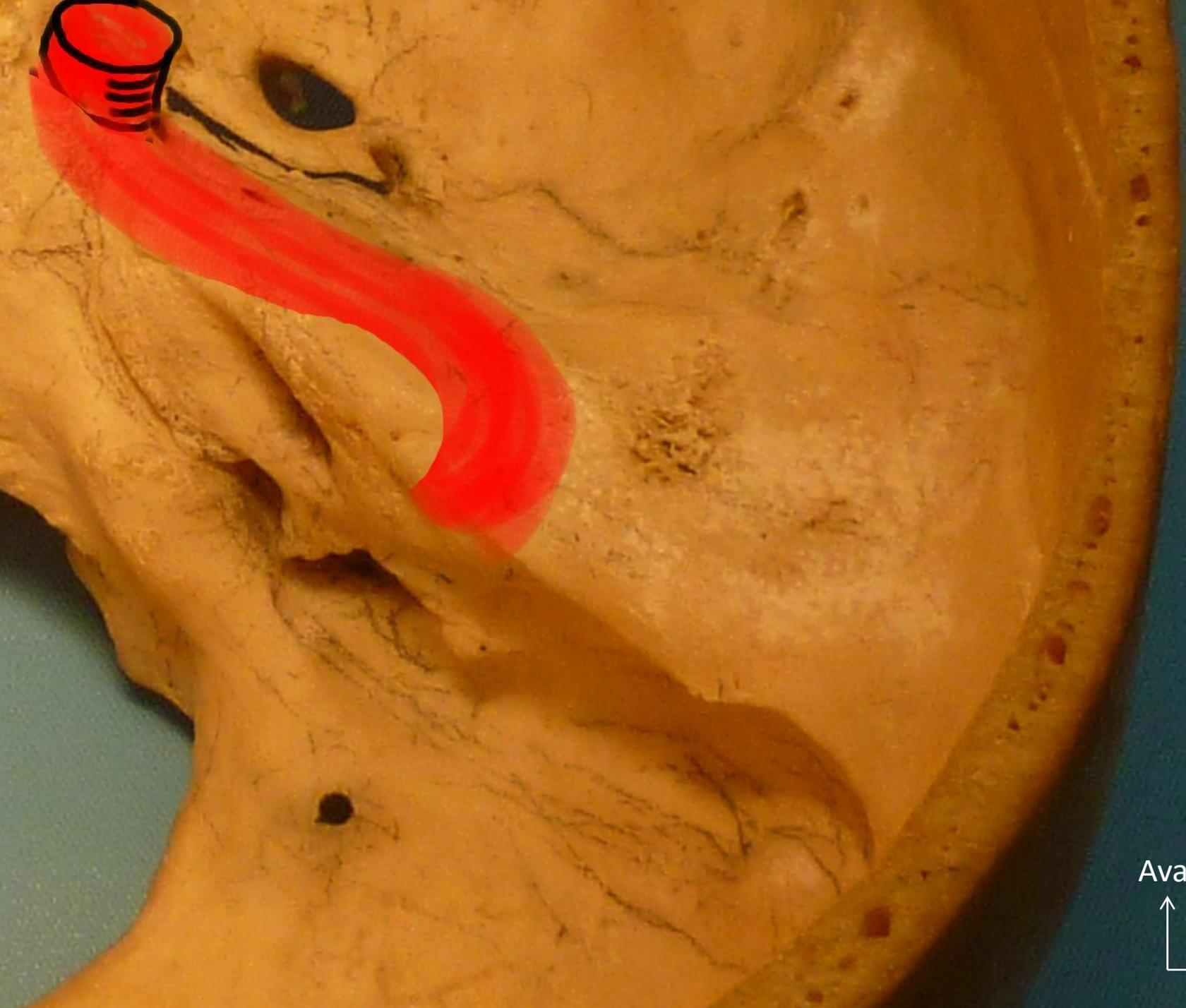

Avant
↑
Droite →



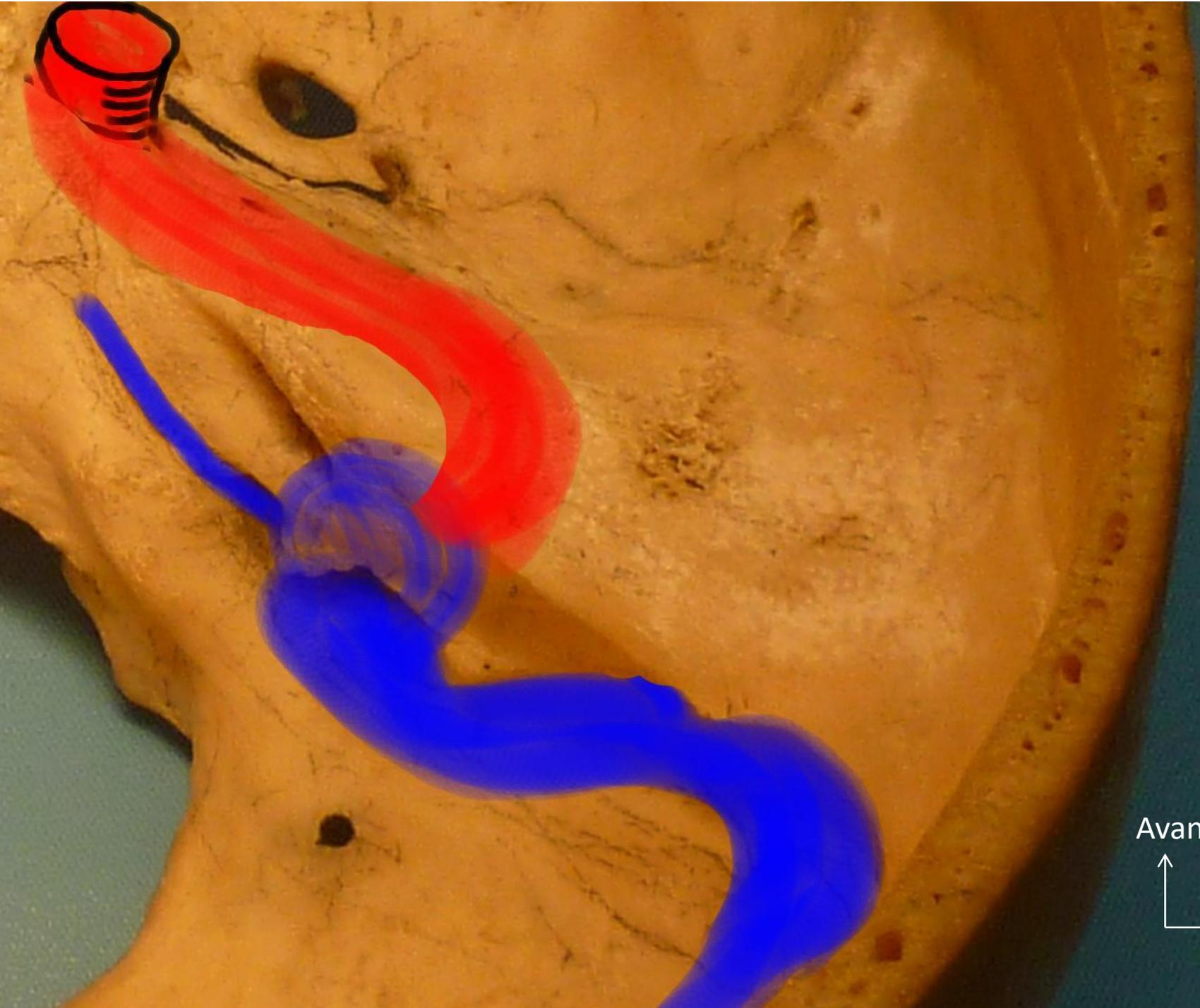

Avant
↑
Droite →

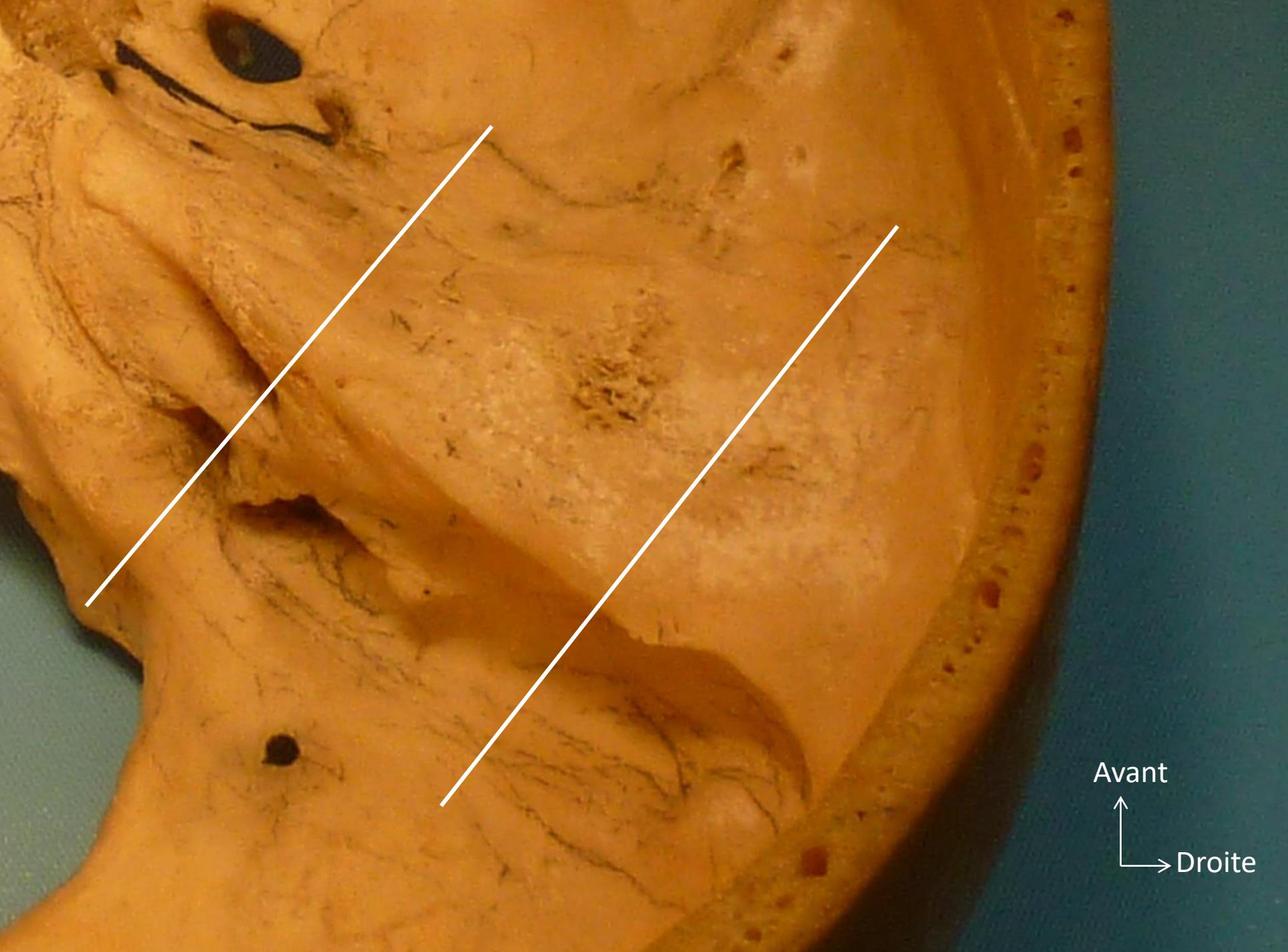

Avant



Droite





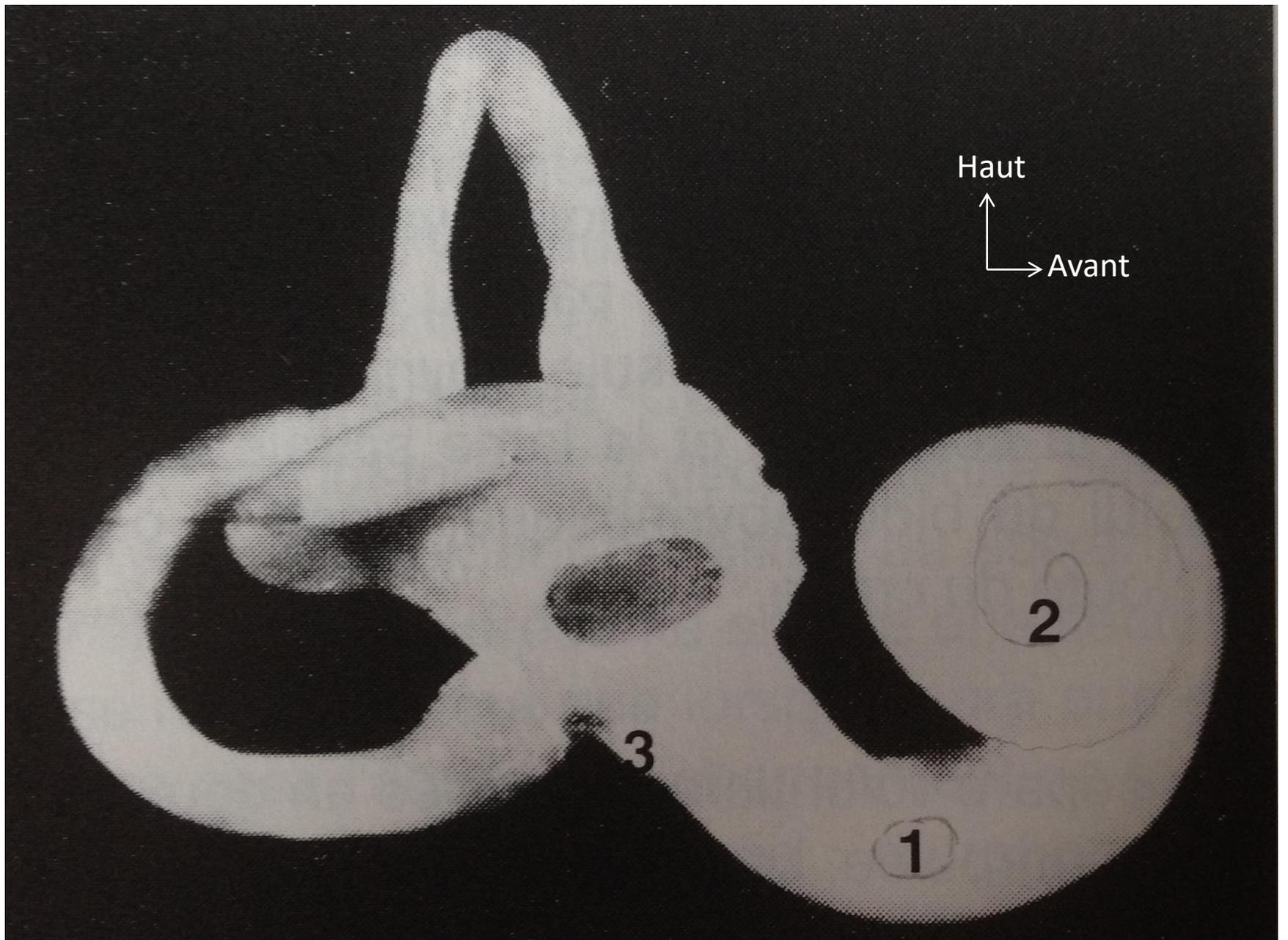

G.A Brémond, L'oreille dans le temporel. Ed Solal, Marseille, 1994



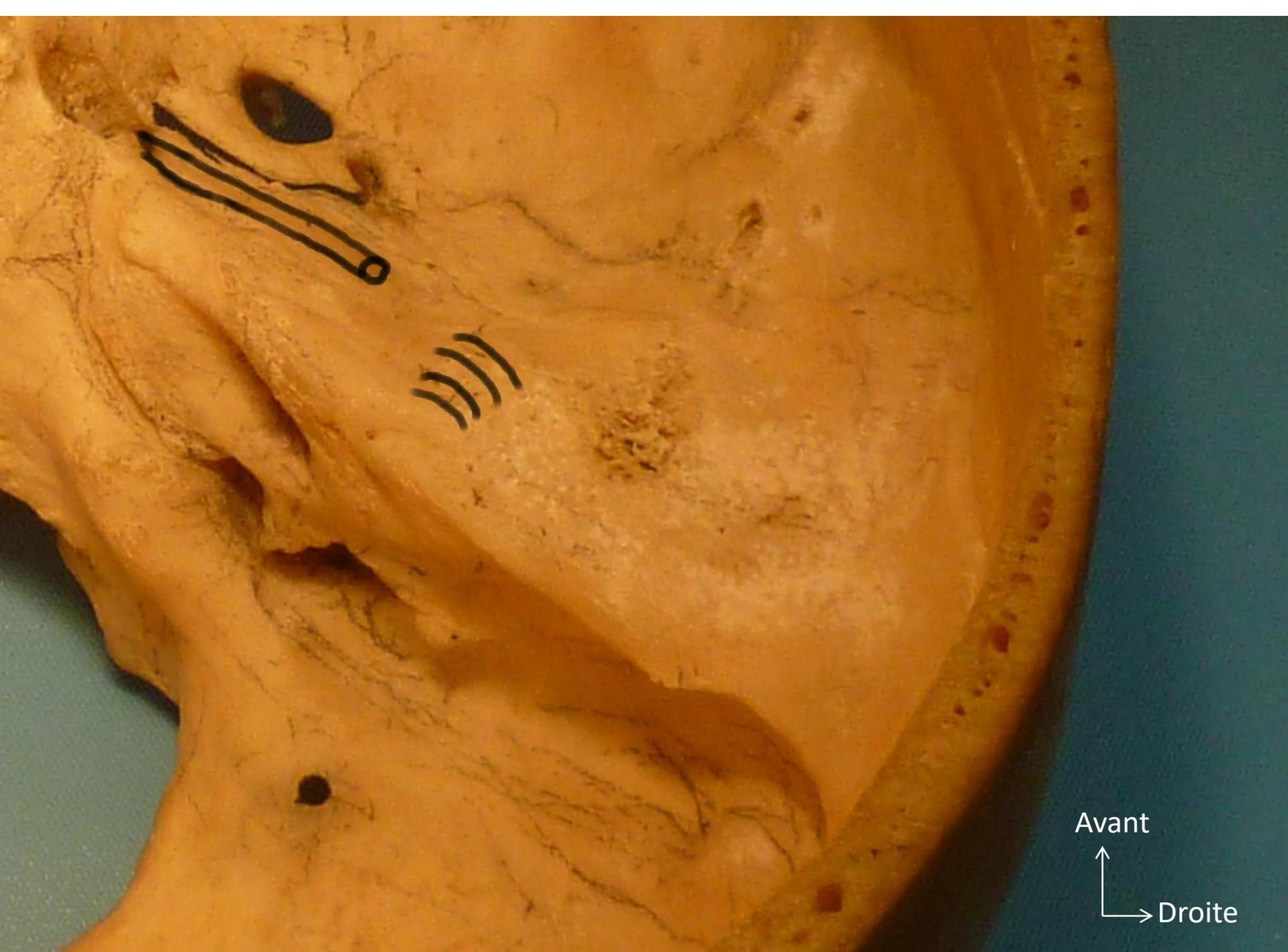

Avant
↑
Droite →



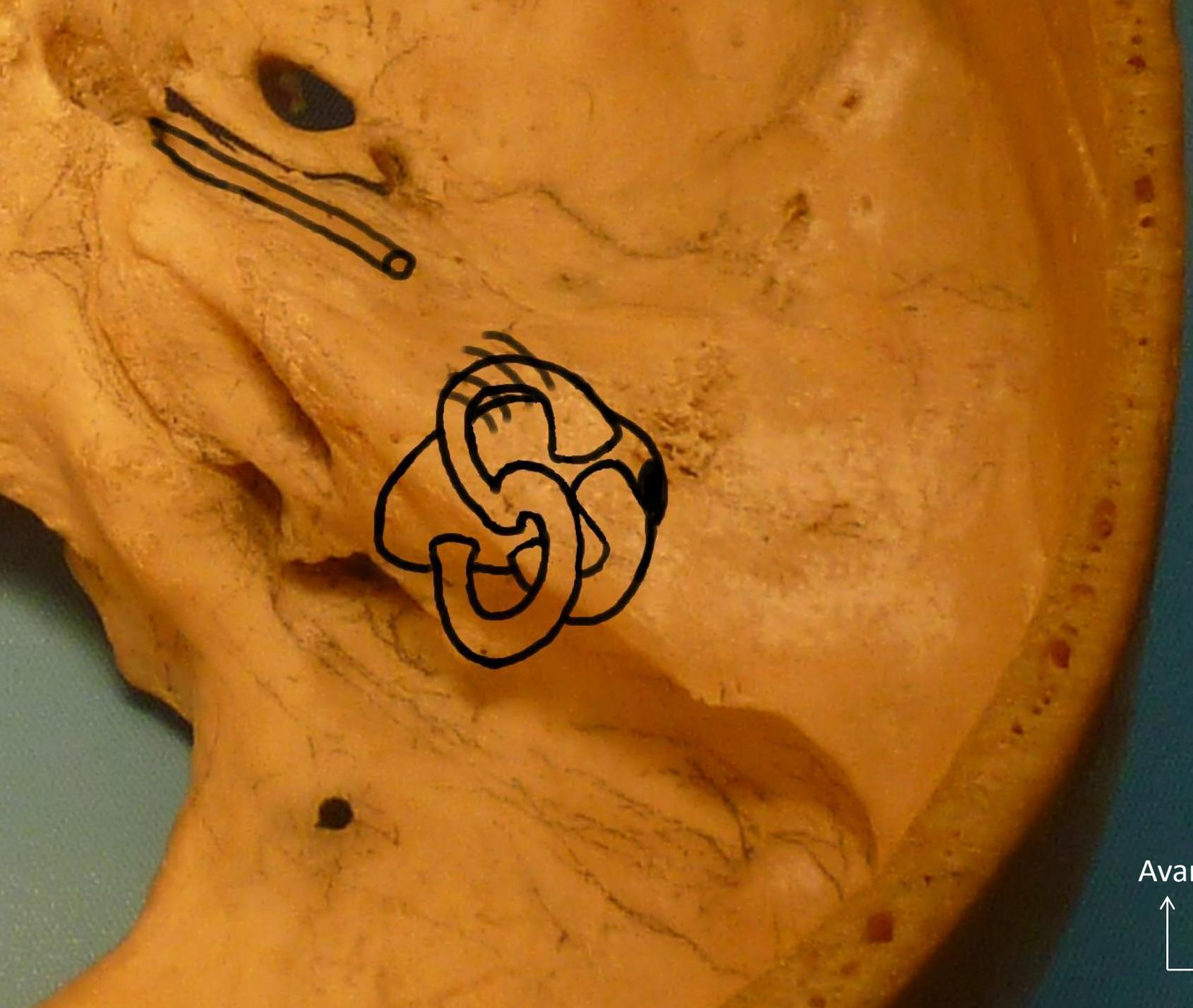

Avant
↑
Droite →



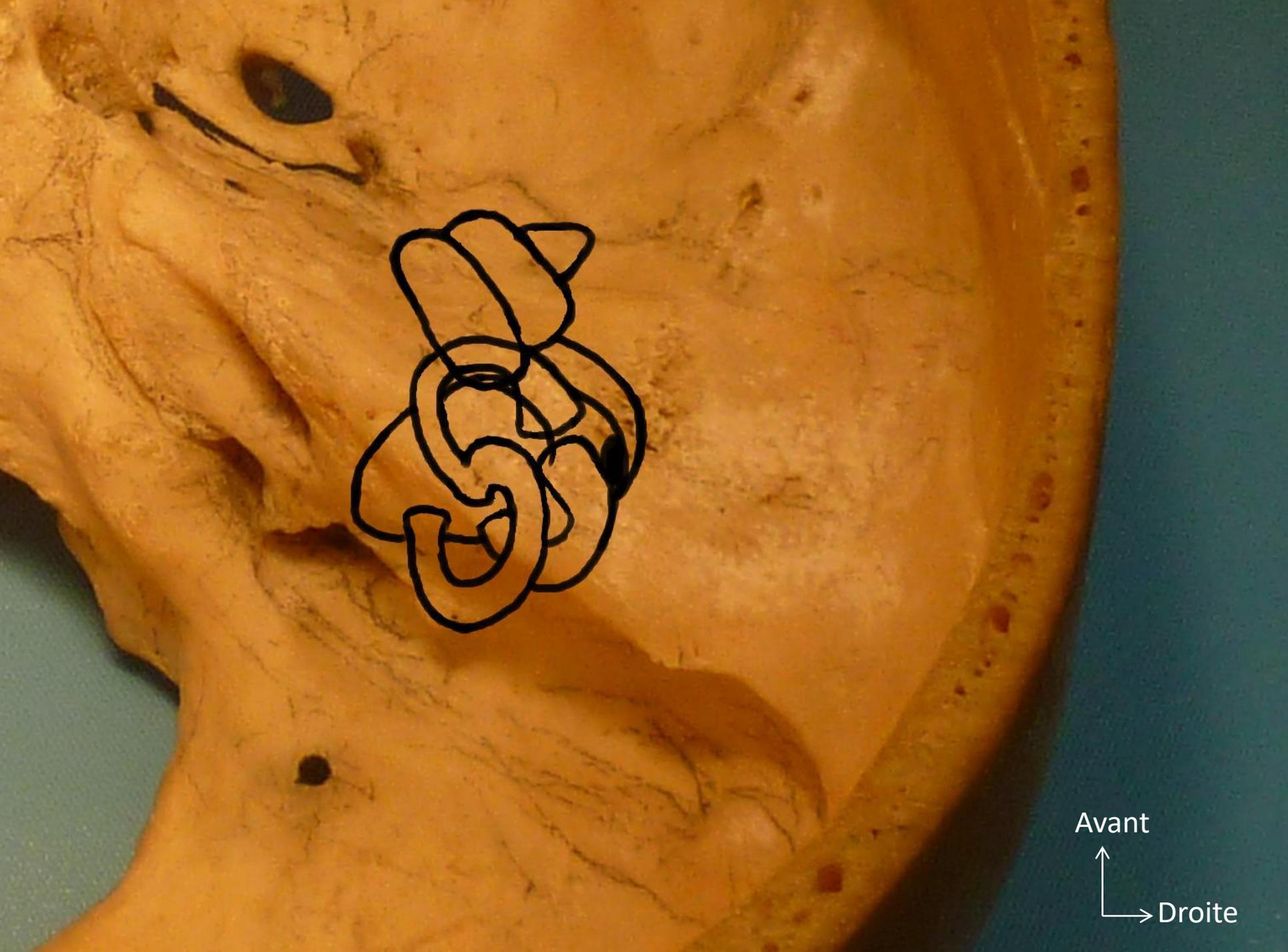

Avant
↑
Droite →



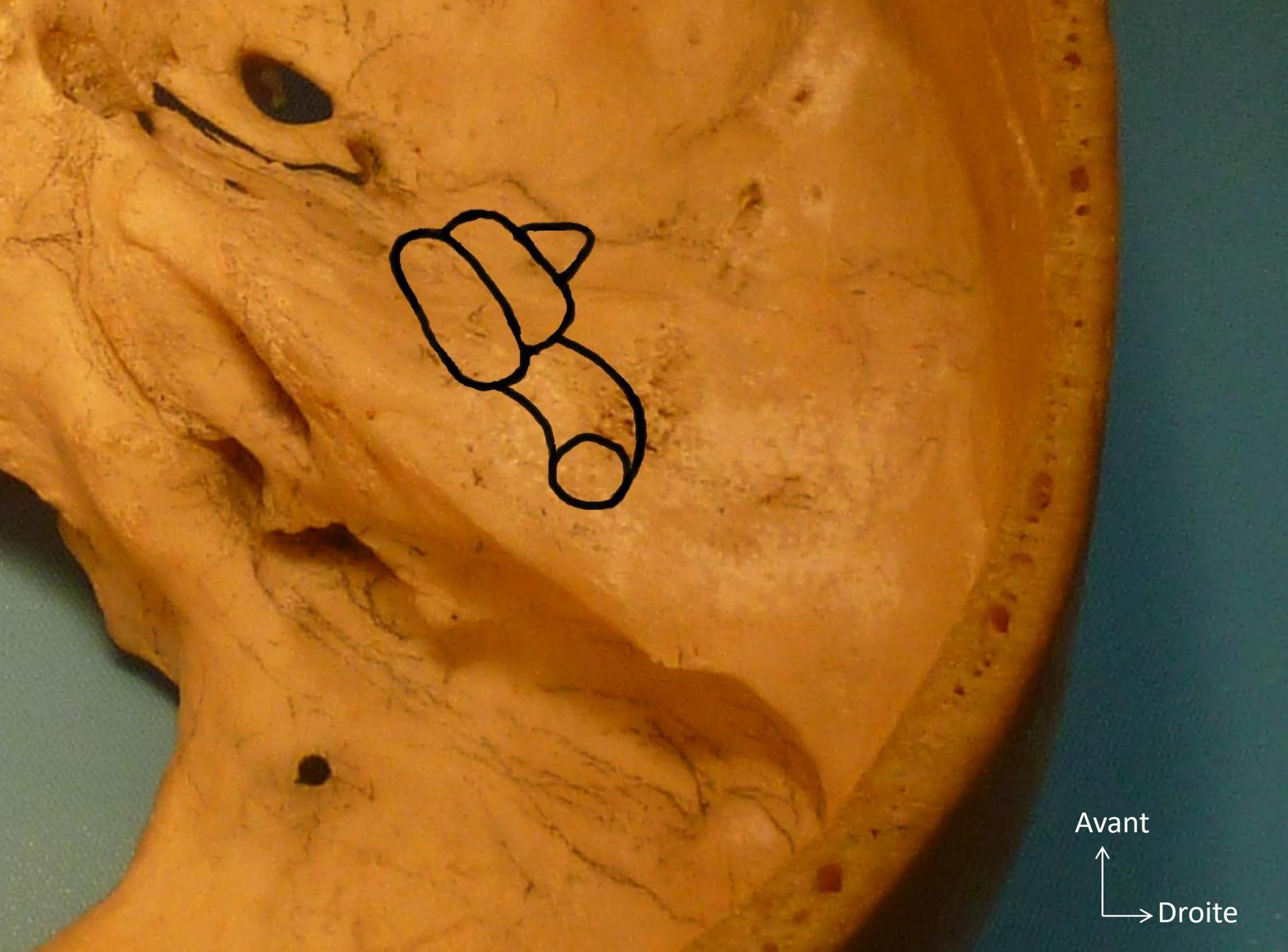

Avant



Droite



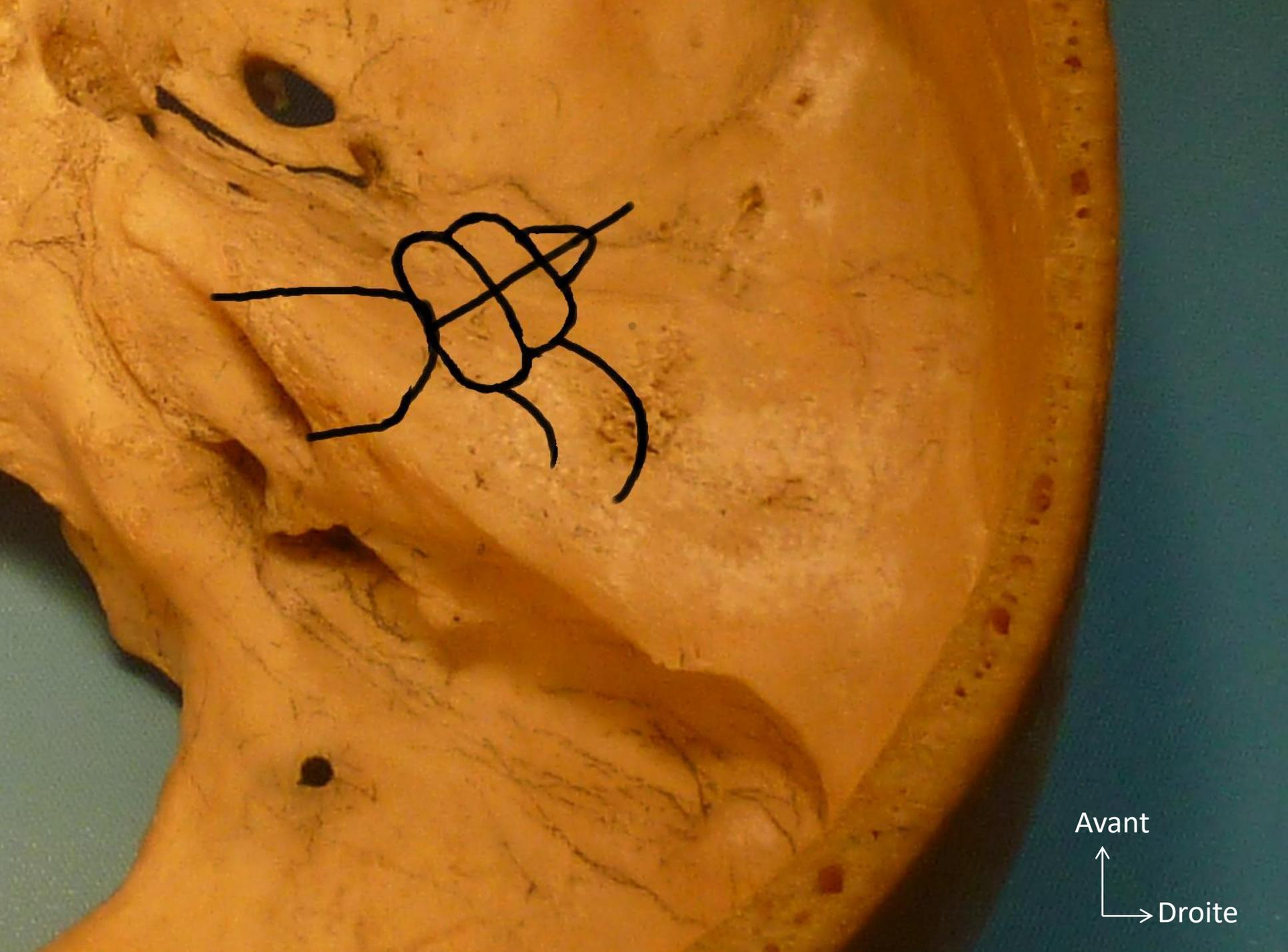

Avant

Droite

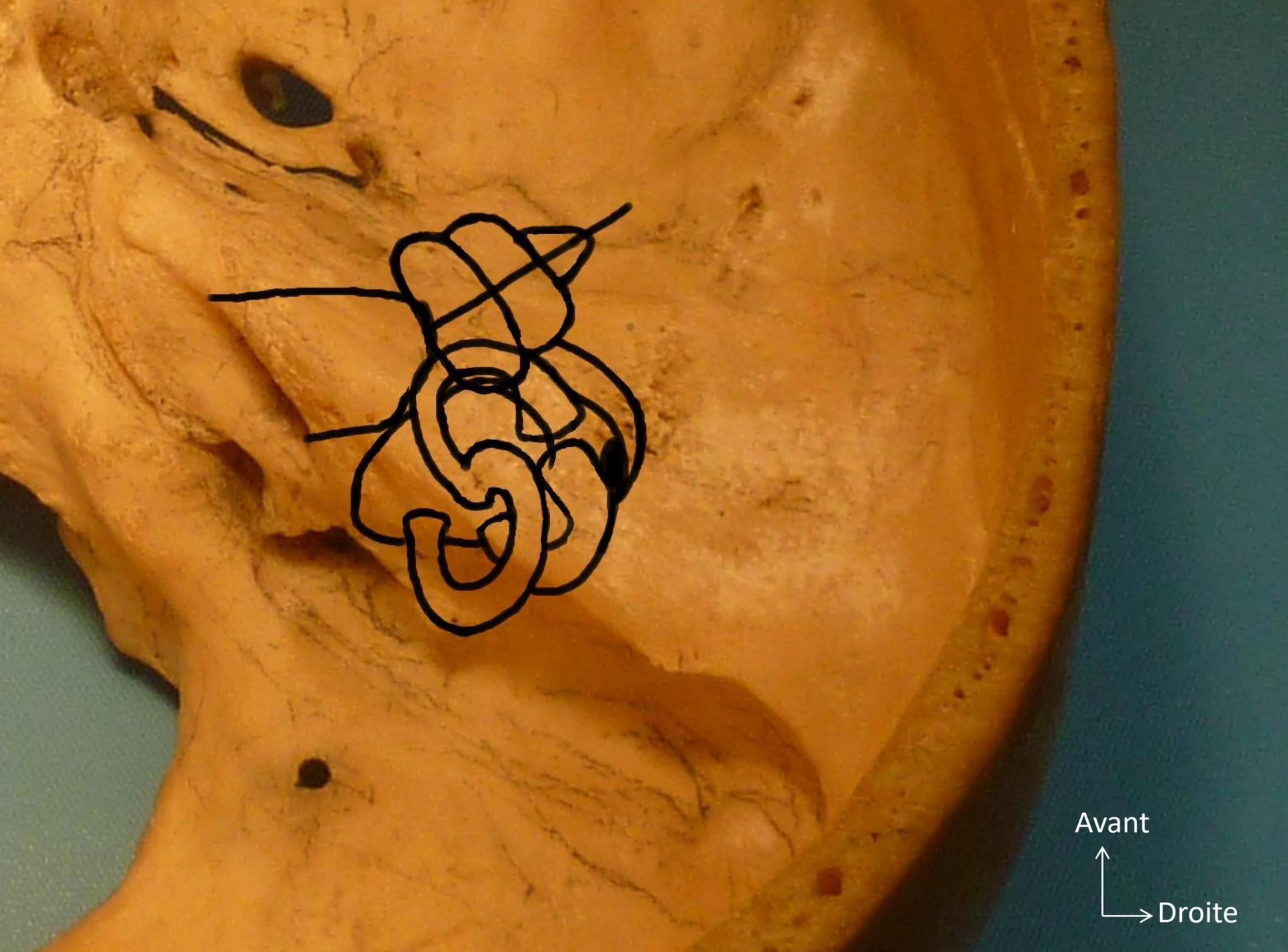

Avant
↑
Droite →



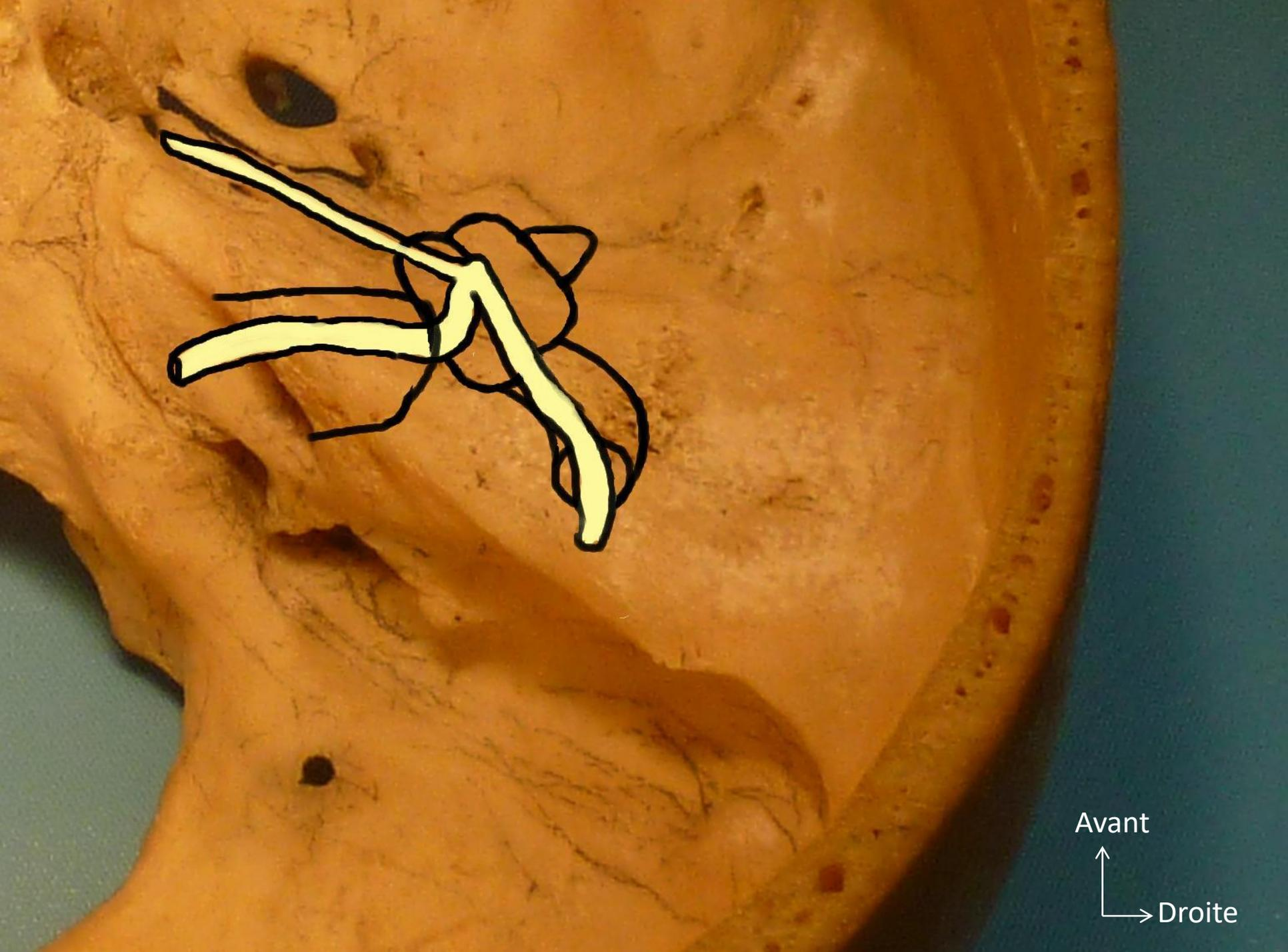

Avant
↑
Droite →

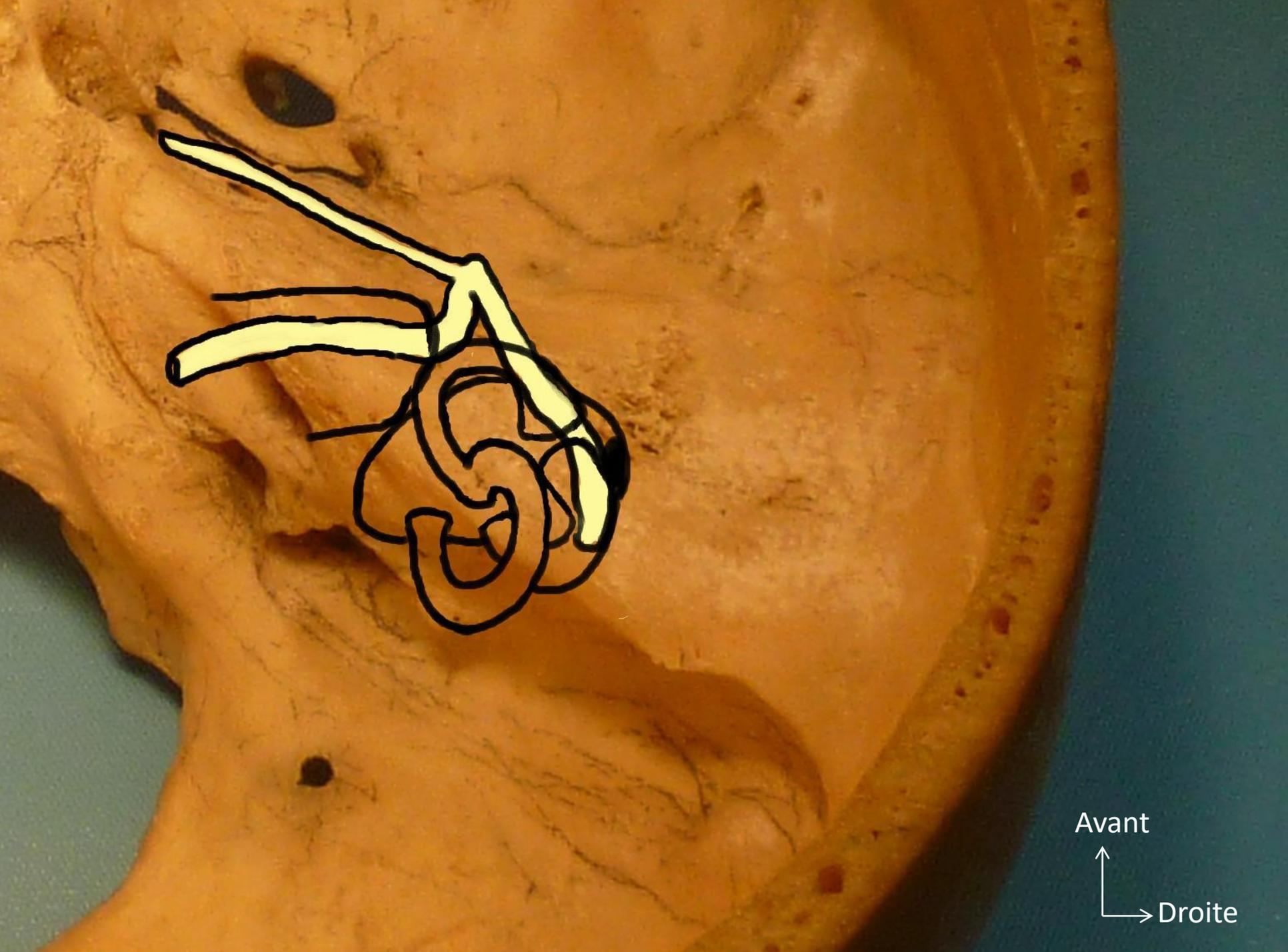

Avant



Droite



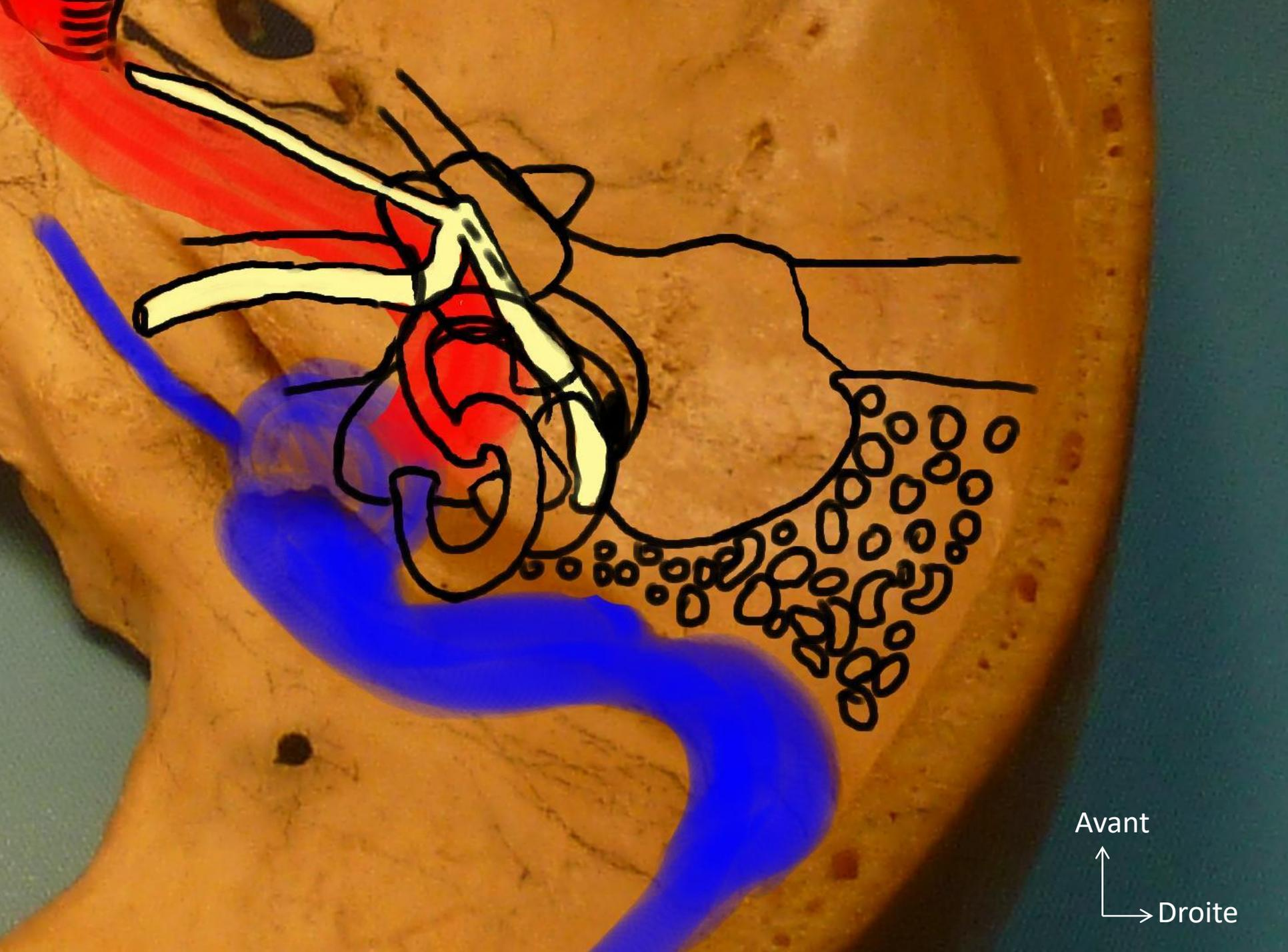

Avant



Droite





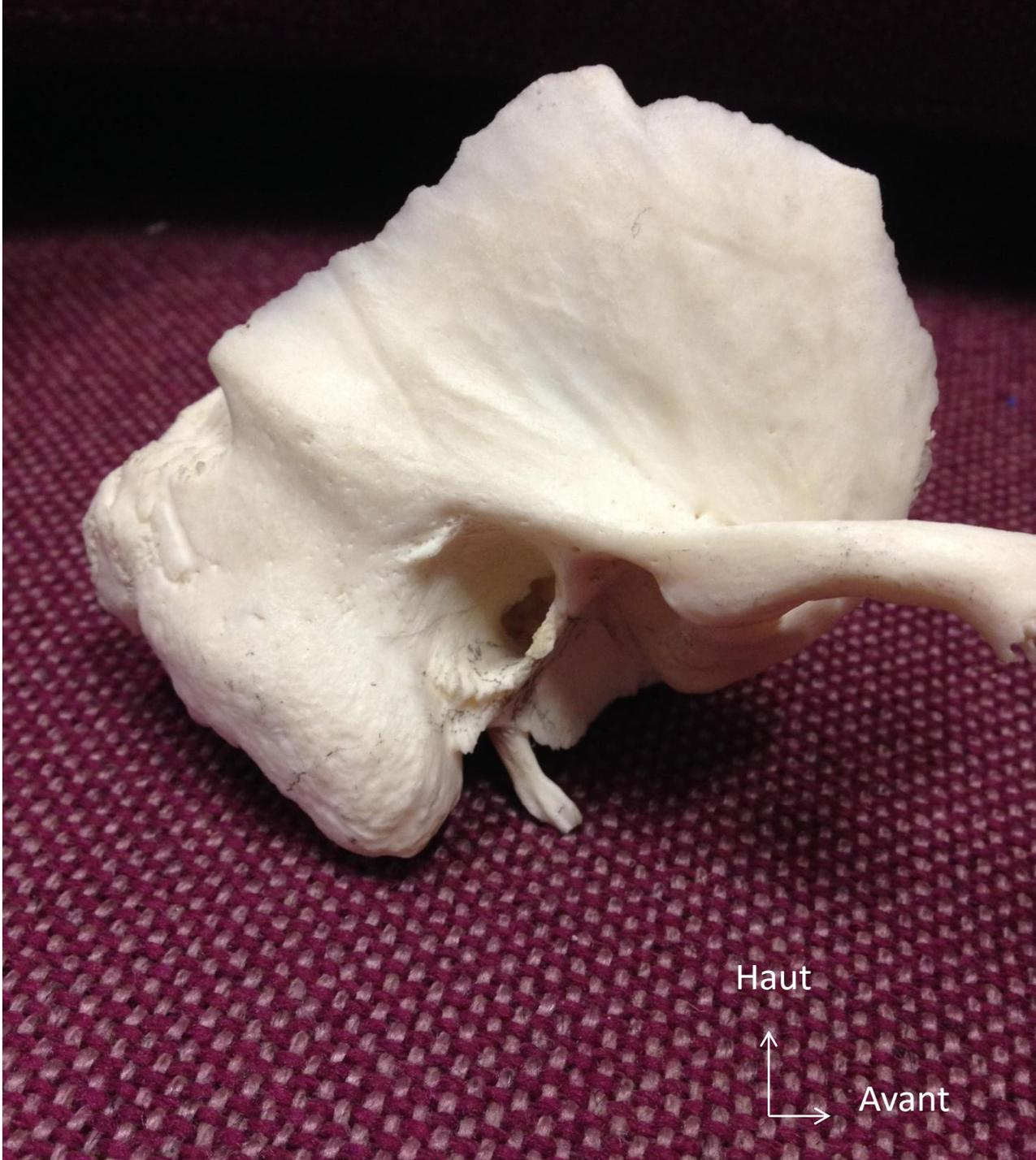

Haut

Avant



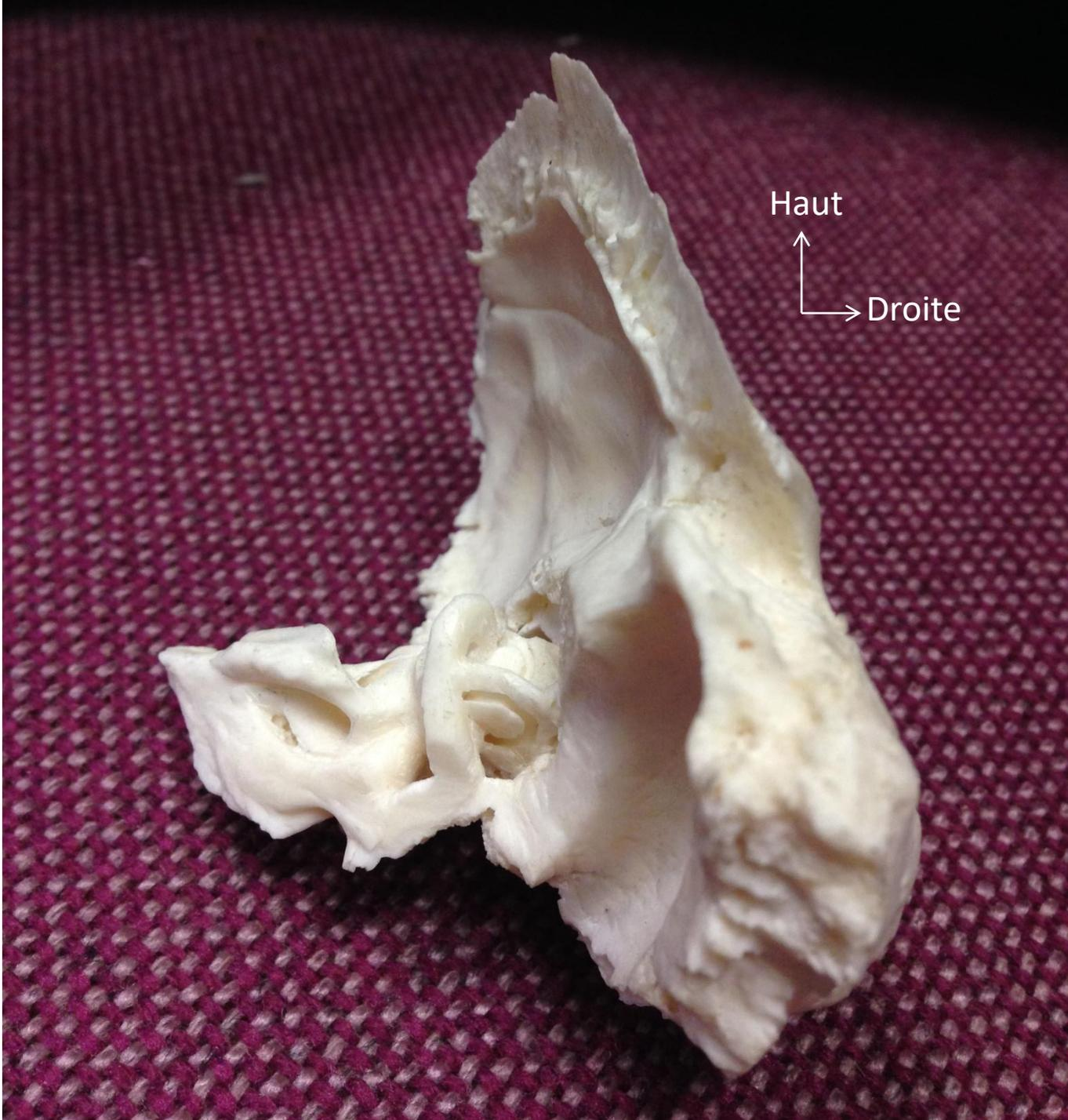

Haut



Droite





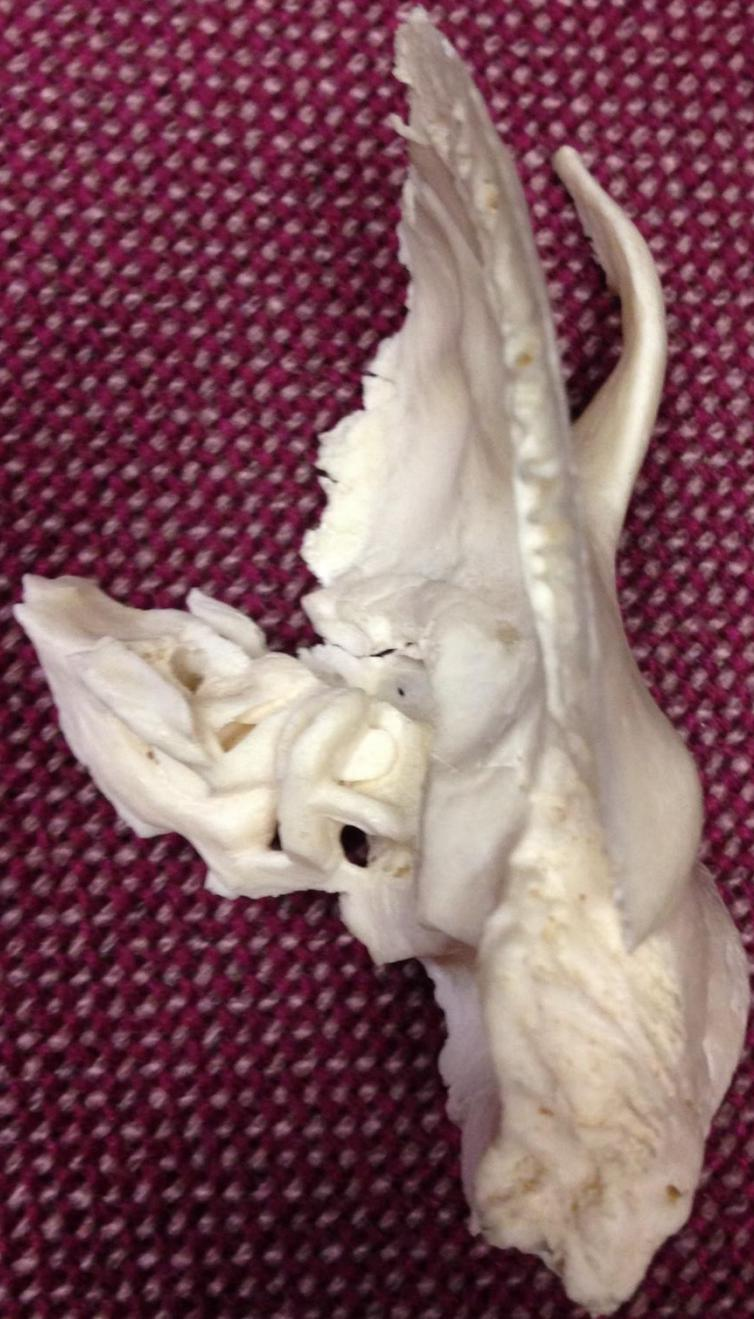

Avant



Droite





Haut



Gauche



[rocher aller-retour.mp4](#)

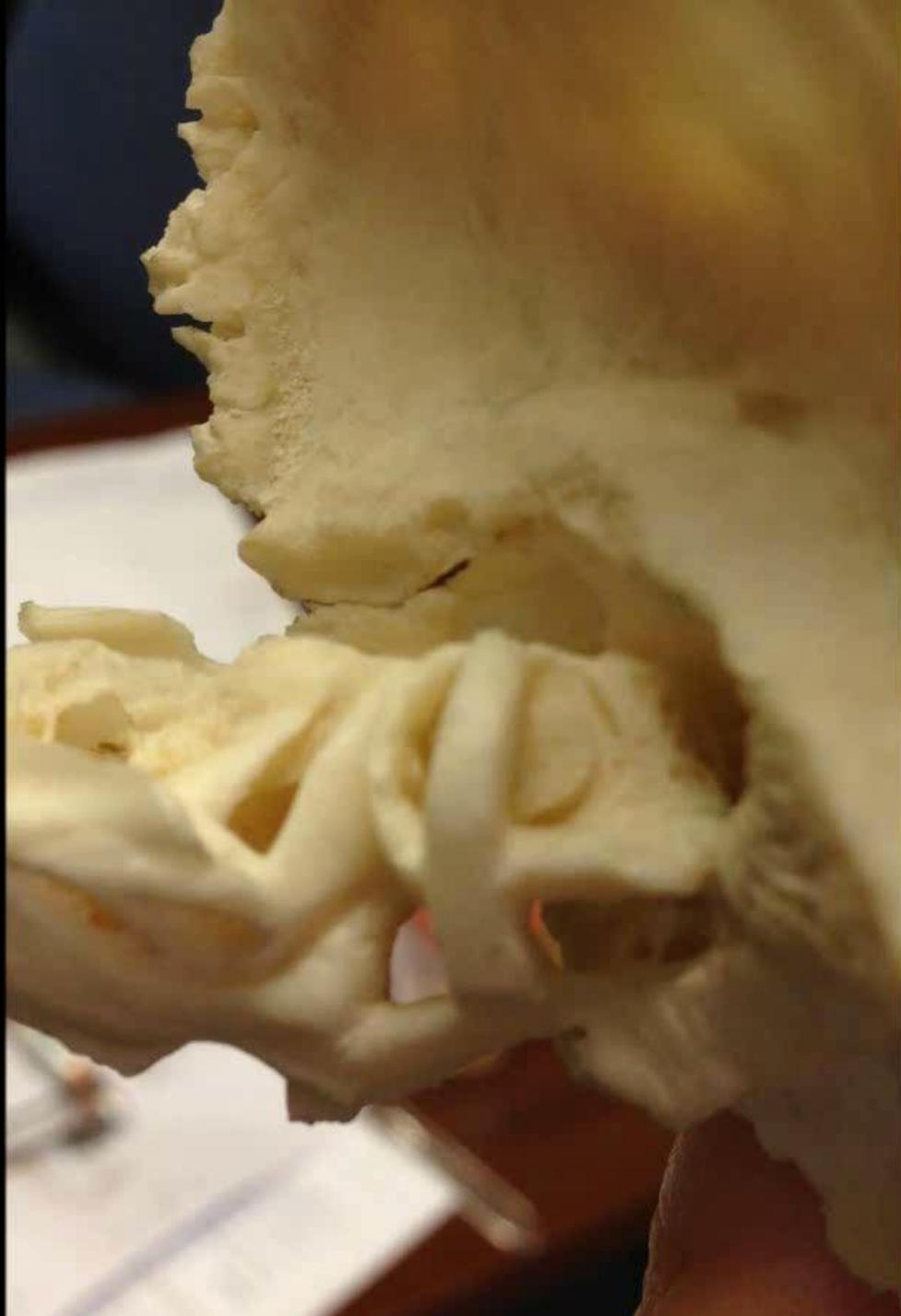

Diaporama sur l'oreille moyenne:

Thèse de Laurent Tardivet, 2005

[Diaporama tympano.pdf](#)

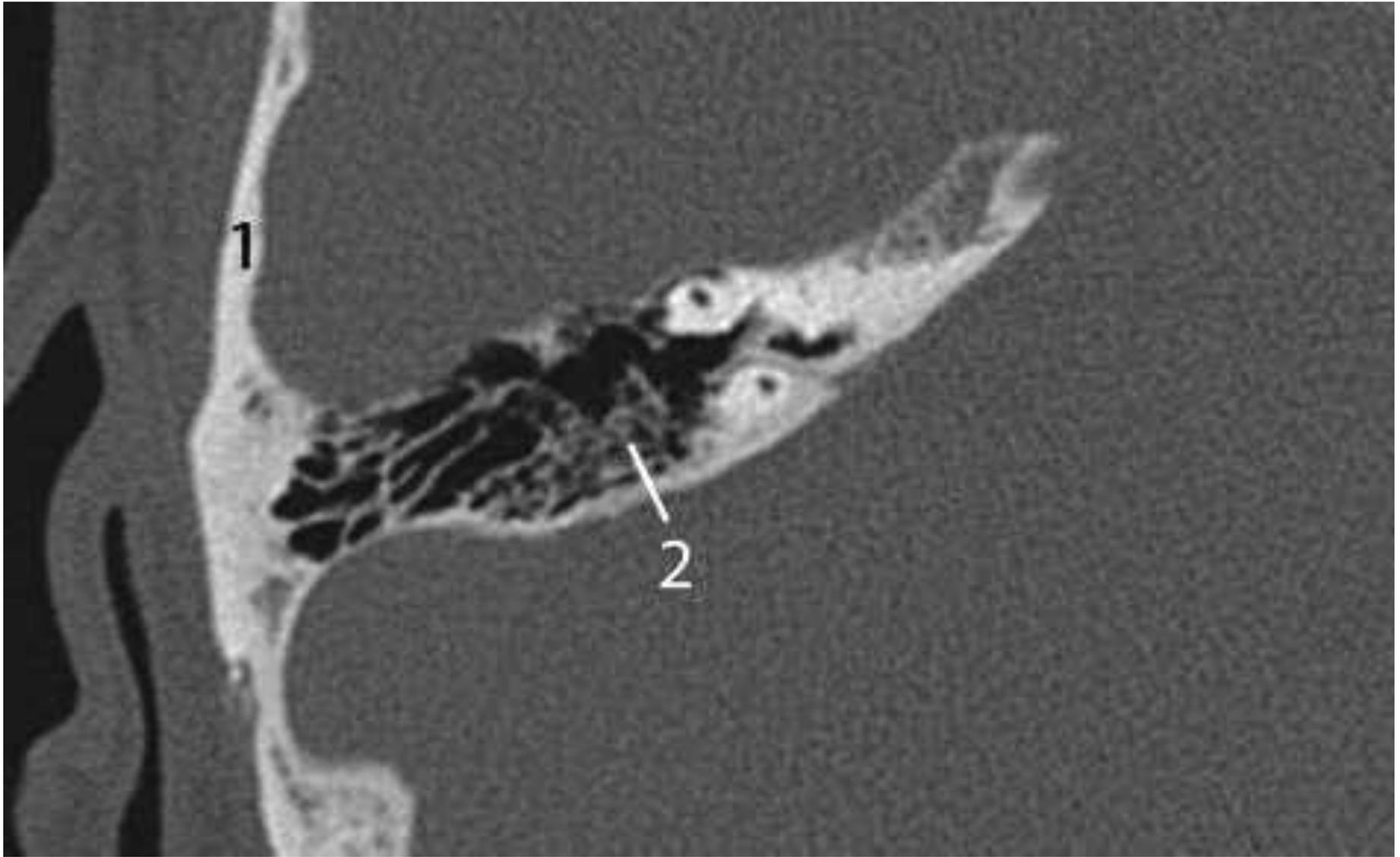

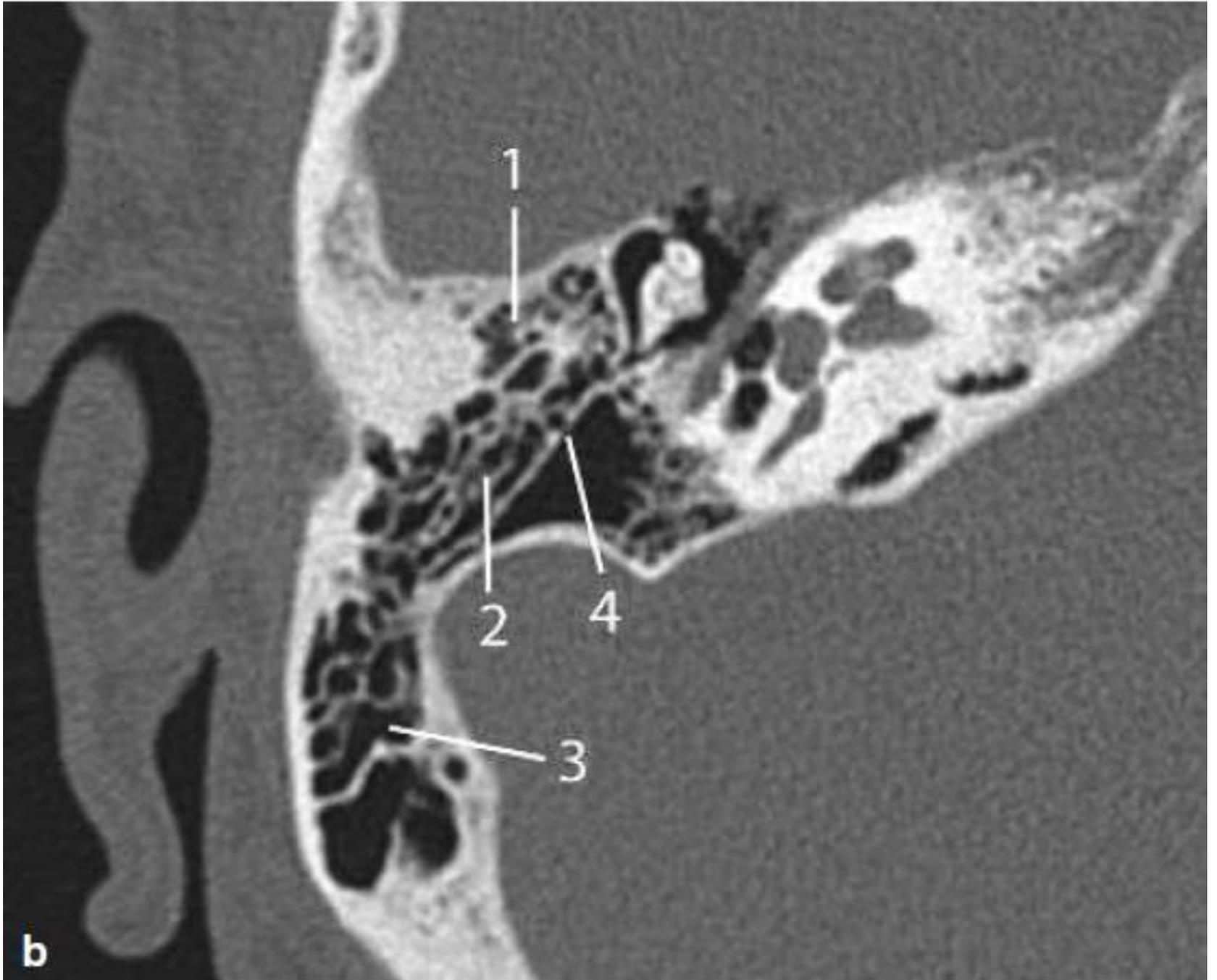

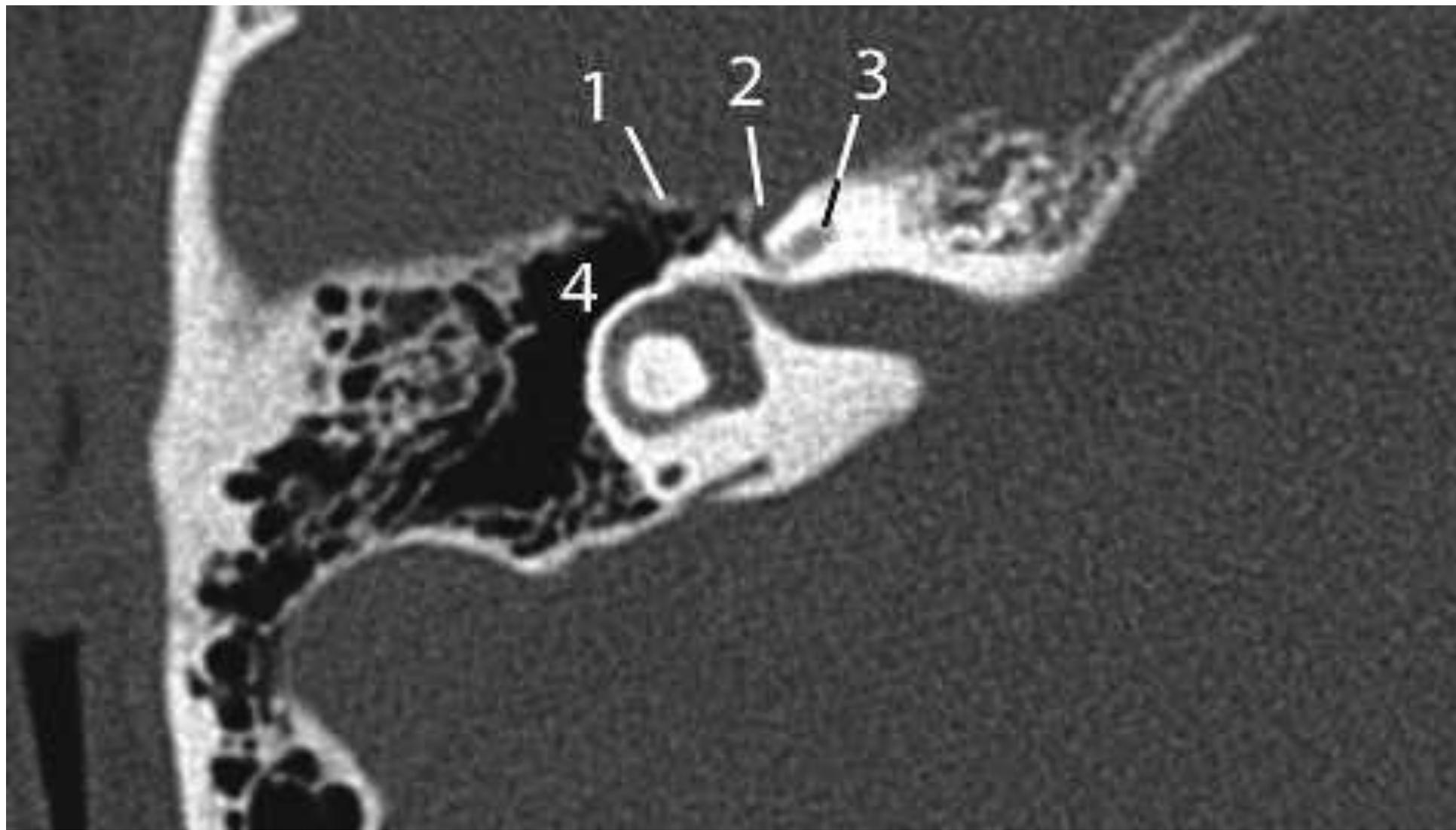

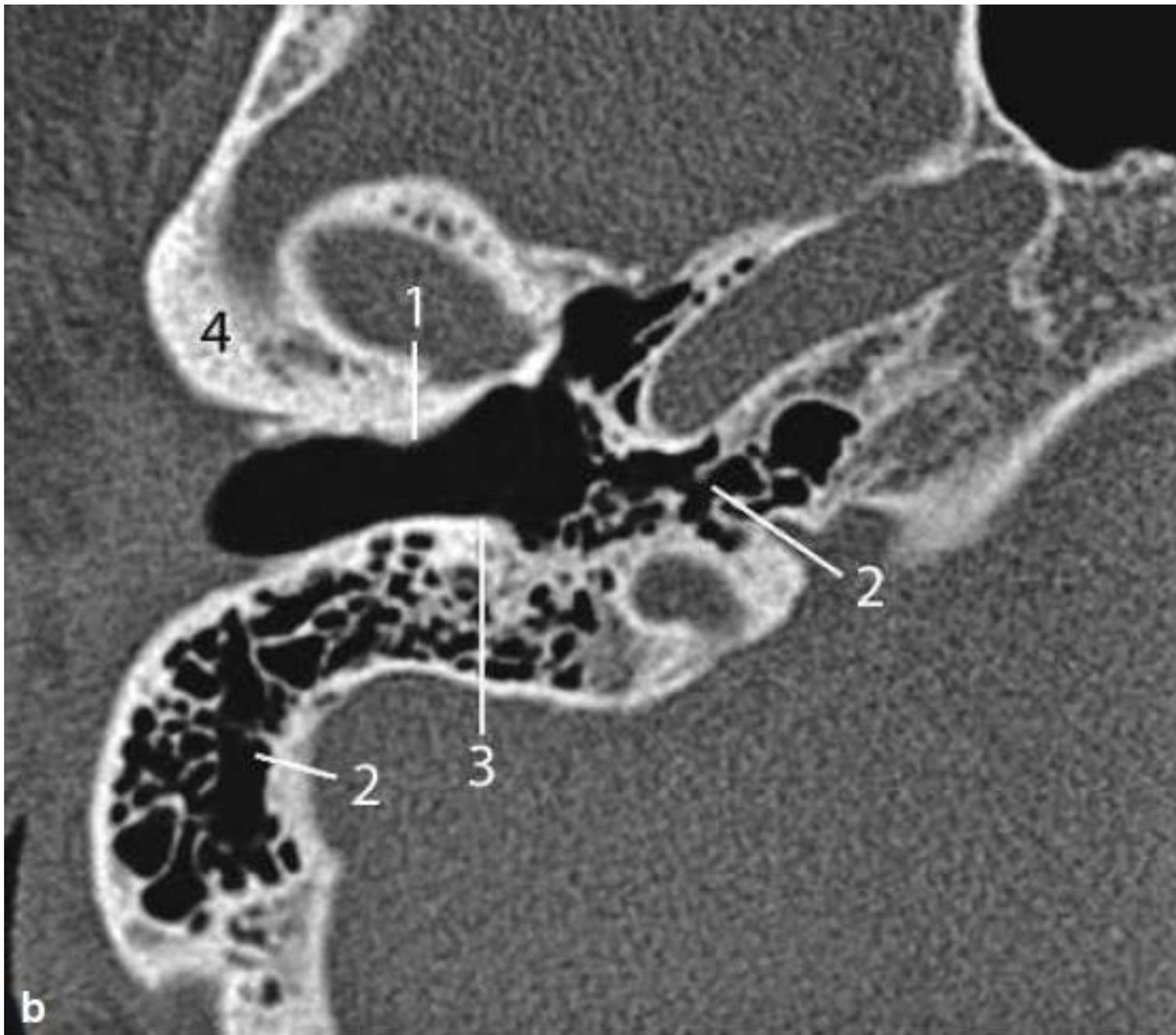

F. Veillon, Imagerie de l'oreille et de l'os temporal, Ed. Lavoisier, Paris, 2013







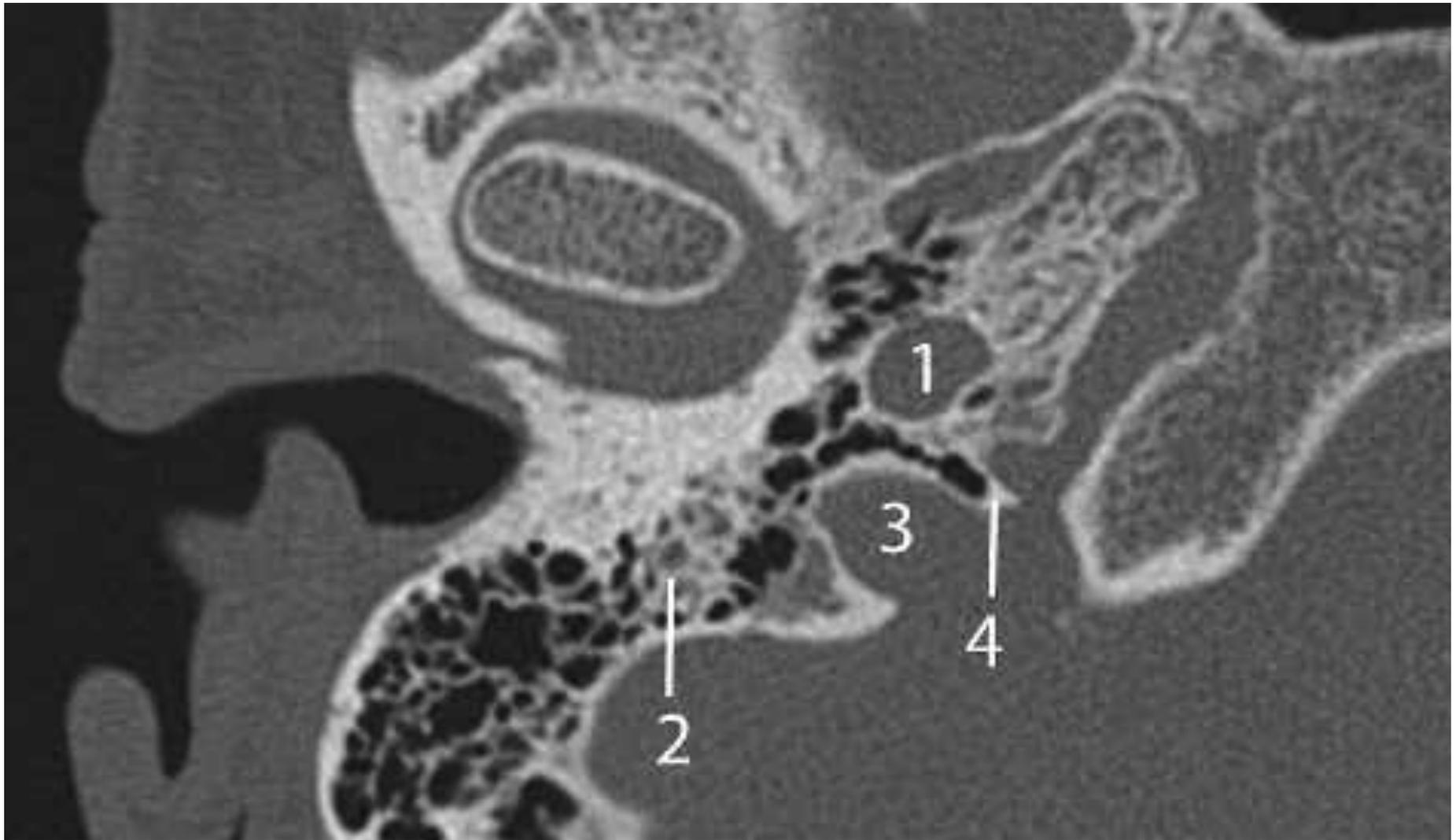

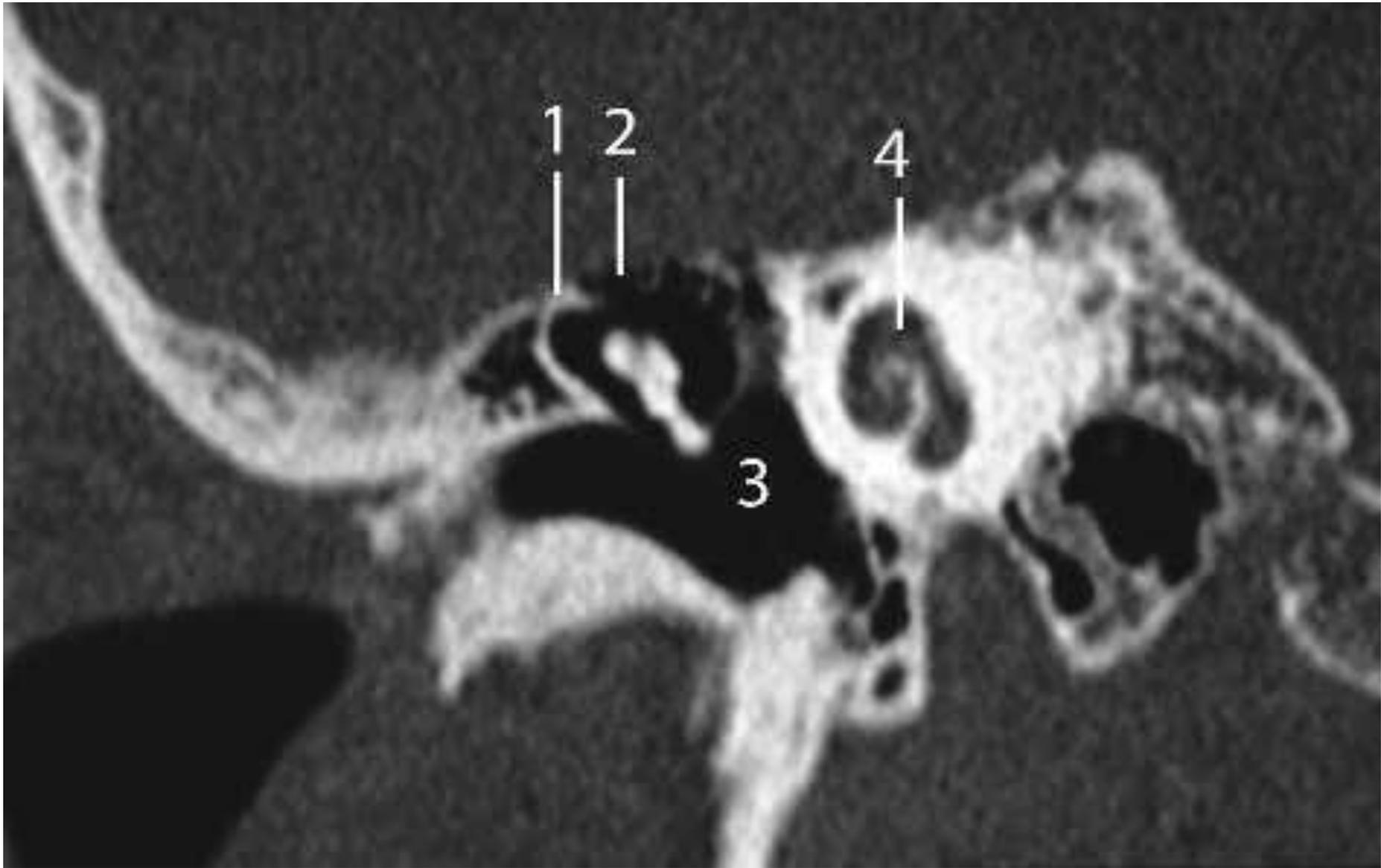

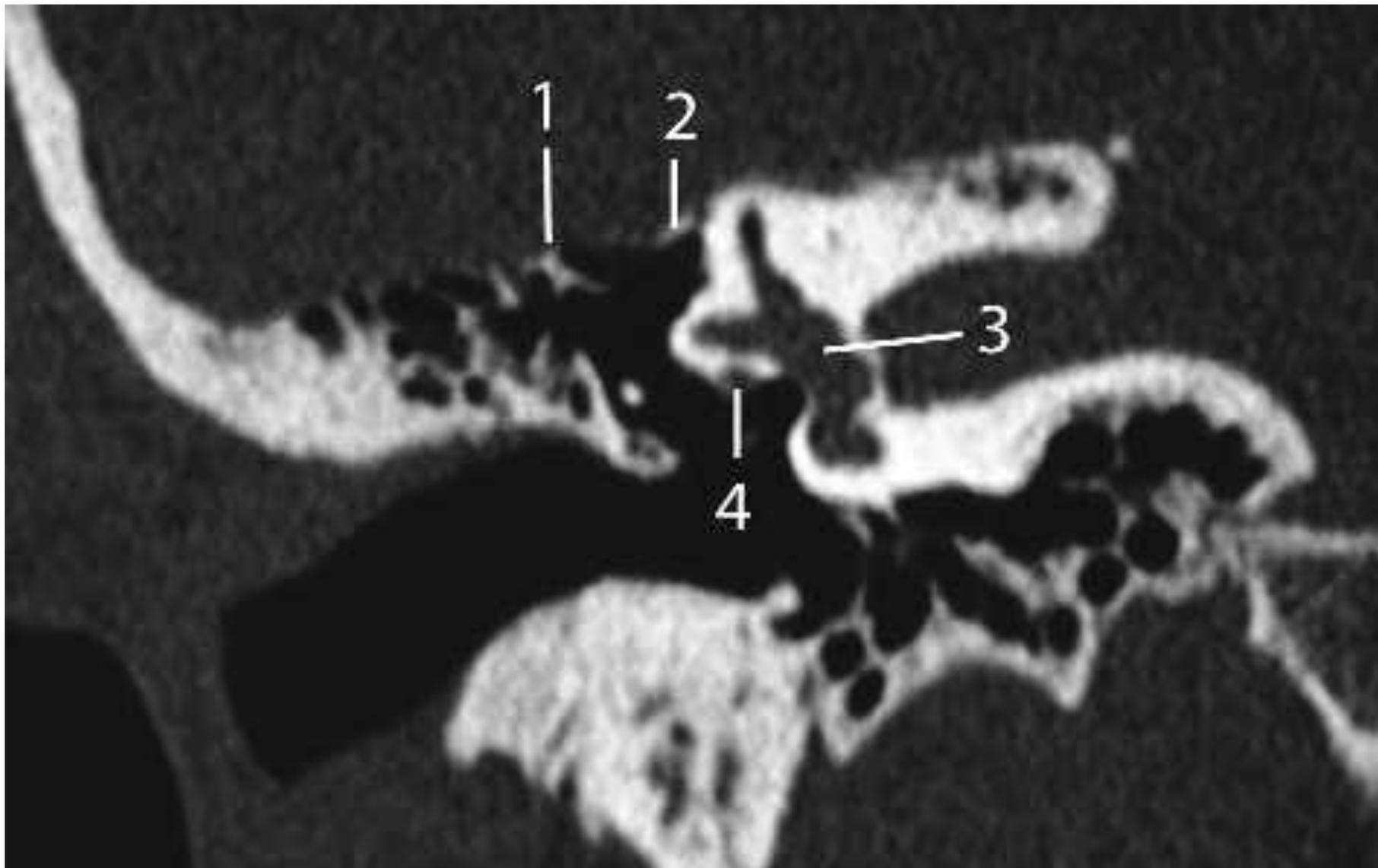

Merci pour votre attention

