



Contents lists available at ScienceDirect

Neurobiology of Aging

journal homepage: www.elsevier.com/locate/neuaging.org

Multimodal imaging of microstructural cerebral alterations and loss of synaptic density in Alzheimer's disease

Soodeh Moallemian, Eric Salmon, Mohamed Ali Bahri, Nikita Belyi, Emma Delhaye, Evelyne Balteau, Christian Degueldre, Christophe Phillips ^{*,†}, Christine Bastin ^{*,†}

GIGA-Cyclotron Research Centre-In Vivo Imaging, University of Liège, Liège, Belgium

ARTICLE INFO

Article history:

Received 11 April 2023

Revised 1 August 2023

Accepted 5 August 2023

Available online 9 August 2023

Keywords:

Alzheimer's disease

MTsat

R²*

Total volume distribution

Quantitative MRI

PET

Multivariate analysis

ABSTRACT

Multiple neuropathological events are involved in Alzheimer's disease (AD). The current study investigated the concurrence of neurodegeneration, increased iron content, atrophy, and demyelination in AD. Quantitative multiparameter magnetic resonance imaging (MRI) maps providing neuroimaging biomarkers for myelination and iron content along with synaptic density measurements using [18F] UCB-H PET were acquired in 24 AD and 19 Healthy controls (19 males). The whole brain voxel-wise group comparison revealed demyelination in the right hippocampus, while no significant iron content difference was detected. Bilateral atrophy and synaptic density loss were observed in the hippocampus and amygdala. The multivariate GLM (mGLM) analysis shows a bilateral difference in the hippocampus and amygdala, right pallidum, left fusiform and temporal lobe suggesting that these regions are the most affected despite the diverse differences in brain tissue properties in AD. Demyelination was identified as the most affecting factor in the observed differences. Here, the mGLM is introduced as an alternative for multiple comparisons between different modalities, reducing the risk of false positives while informing about the co-occurrence of neuropathological processes in AD.

© 2023 Elsevier Inc. All rights reserved.

1. Introduction

Concomitantly with an increase in average life expectancy, a major epidemiologic trend of the current century is the rise of neurodegenerative diseases worldwide, among which Alzheimer's disease (AD) is the most common type, with 60%–80% of the cases (Calabrò et al., 2021). Despite an incipient decrease in incidence, AD prevalence is expected to rise because this neurodegenerative disease increases exponentially with age (Azam et al., 2021; Tan et al., 2014). It is recognized that AD pathological processes unfold decades before the emergence of clinical signs of cognitive decline (Dean et al., 2017; Gonneaud and Chételat, 2018; Tan et al., 2014). These pathological processes include a progressive accumulation of

amyloid-beta plaques and tau neurofibrillary tangles (NFT), in addition to synaptic and neuronal loss (Gulisano et al., 2018; Jack et al., 2013; Spillantini and Goedert, 2013; Tan et al., 2014; Yin et al., 2021). According to the amyloid cascade hypothesis (Jack et al., 2013), amyloid plaques are the initial cause of AD, triggering tau NFT, synaptic and neuronal loss. Synaptic loss appears as the best correlate of cognitive decline in patients with Mild Cognitive Impairment (MCI) and with AD (DeKosky and Scheff, 1990; Scheff et al., 2006; Terry et al., 1991). Interestingly, in about 40% of cognitively normal older individuals, neurodegeneration (hippocampal atrophy) precedes detection of amyloid plaques (Jeremic et al., 2021; Villemagne et al., 2011). Accordingly, the identification of the early events in the AD pathophysiological cascade with in vivo noninvasive methods is critical to increase our understanding of the disease and inform the search for a treatment.

In the quest for early biomarkers, it has been suggested that changes in brain microstructure are among the first manifestations of AD (Bartzokis, 2011). Increased iron levels are associated with dysfunction of oligodendrocytes, notably impacting myelin repair. Moreover, an increase in free iron is toxic, inducing oxidative stress and inflammation, cell dysfunction, and, ultimately, cell death (Bartzokis, 2011; Bulk et al., 2018; Calabrò et al., 2021). So, it is hypothesized that myelin breakdown and increases in iron levels are very early events in the physiopathology of Alzheimer's disease. In support of this "myelin and iron" hypothesis, histological studies

Abbreviations: A β , Amyloid beta; AD, Alzheimer's disease; DMS48, delayed matching to sample; MMSE, mini mental state examination; MTsat, magnetization transfer saturation; R²*, effective transverse relaxation rate; Vt, total volume distribution

* Corresponding authors at: GIGA-Cyclotron Research Centre-In Vivo Imaging, University of Liège, Allée du 6 Août, 8, Liège, B30, 4000, Belgium.

E-mail addresses: smoallemian@uliege.be,

smoallemian@gmail.com (S. Moallemian), Eric.Salmon@uliege.be (E. Salmon),

M.Bahri@uliege.be (M.A. Bahri), Nikita.Belyi@uliege.be (N. Belyi),

Emma.Delhaye@uliege.be (E. Delhaye), e.balteau@gmail.com (E. Balteau),

Christian.Degueldre@uliege.be (C. Degueldre), c.phillips@uliege.be (C. Phillips),

christine.bastin@uliege.be (C. Bastin).

† Contributed equally.

showed that myelin breakdown in early AD occurs mainly in frontal and temporoparietal areas (Bartzokis, 2011; Bulk et al., 2018; Kalpouzos et al., 2017; Zecca et al., 2004). Increased iron content was also found in frontal and temporal areas of AD patients (Bulk et al., 2018). Moreover *ex vivo* studies showed that altered iron accumulation is positively correlated with the number of amyloid-beta plaques in these areas (Bulk et al., 2018; van Duijn et al., 2017). Elevated iron content has also been observed in the hippocampus of AD patients (Zeineh et al., 2015). Additionally, higher levels of ferritin (i.e., the principal iron storage protein of the body) in the cerebrospinal fluid (CSF) are associated with the poorer cognitive performance of cognitively normal, MCI, and AD participants, and predicted MCI conversion to AD (Ayton et al., 2015; Peng et al., 2021).

Novel neuroimaging tools can be used to assess brain microstructure. Indeed, specific magnetic resonance imaging (MRI) parameters have differential sensitivity for structural aspects of tissue such as fiber coherence, macromolecules, myelin, iron, and water content. Recently developed quantitative MRI techniques offer, through their sensitivity to microstructural tissue properties, a unique opportunity for establishing *in vivo* the link to findings of postmortem histological assessment of brain tissue. Notably, Multi-Parameter Mapping (MPM) has been used to create quantitative brain maps that lead to a highly specific inference of tissue properties such as myelin water fraction (i.e., myelination) and iron content in the gray matter (Draganski et al., 2011). Consistently with *ex vivo* histological studies indicating degeneration of myelin sheaths with healthy aging (Peters, 2002), myelin water fraction as measured by MPM magnetization transfer saturation maps (MTsat) was found to decrease with aging in the corpus callosum as well as in frontal and parietal white matter (Callaghan et al., 2014). Additionally, in line with *ex vivo* evidence of increased iron content in basal ganglia in normal aging (Bulk et al., 2018), MPM imaging detected *in vivo* a positive correlation between iron deposit in the basal ganglia and age (Callaghan et al., 2014; Draganski et al., 2011). Increased iron content was related to lower blood oxygen level dependent (BOLD) signal in older adults (Kalpouzos et al., 2017). A more recent aging study on a large-scale cohort confirmed the age-related atrophy and demyelination, and reported an overlap between interregional volume and tissue property differences in aging that affected predominantly motor and executive networks (Taubert et al., 2020).

In this context, our main objective was to use quantitative MRI to detect *in vivo* microstructural differences (myelin water fraction and iron content) between individuals with AD characterized by significant amyloid burden in the brain and healthy older individuals (amyloid-negative and/or cognitively healthy). In AD, investigation of brain microstructure with quantitative MRI using MPM protocol has only recently started. One study (Acosta-Cabronero et al., 2016) used quantitative susceptibility mapping in MRI to show that AD patients have increased iron content in the putamen, caudate nucleus, and amygdala. The same authors (Acosta-Cabronero et al., 2013) indicated that in healthy older adults, iron accumulation can be found in frontal lobes, affecting brain regions related to motor functions. Steiger and colleagues observed a decrease in gray matter volume and myelin, and an increase of iron in widespread brain regions including the basal ganglia in older adults using quantitative MRI technique (Steiger et al., 2016). Another work directly evaluated, in healthy older participants, the concurrent relation between CSF markers of amyloid-beta and tau AD pathology, and MRI relaxometry-based measures of myelin content in the brain (Dean et al., 2017). They found that lower CSF amyloid-beta and higher tau levels were related to regional decreases in the brain MRI myelin measures, particularly in brain regions known to be preferentially affected in AD, including white matter in the frontal, temporal, corpus callosum, and cingulum regions.

To our knowledge, no study has used quantitative MPM to assess *in vivo* myelin and iron in AD concomitantly. Moreover, little is known about *in vivo* co-occurrence of cerebral microstructural changes and synaptic loss. The latter can be assessed with positron emission tomography (PET) imaging using radiotracers binding to synaptic vesicle protein 2A (SV2A). With SV2A-PET imaging, AD-related decreased synaptic density was found in several cortical areas and the thalamus, with the most significant effect size in the hippocampus (Bastin et al., 2020; Chen et al., 2018).

In the current study, co-occurrence of microstructural alterations with reduced regional cerebral uptake of [18F]UCB-H PET indexing synaptic density was assessed with a multivariate model applied to the different imaging modalities (MPM and SV2A-PET). If myelin decrease and iron burden are early events preceding synaptic loss and neuronal death (Bartzokis, 2011), one should observe a co-occurrence in microstructural abnormalities and decreased synaptic density in the case of AD, likely in the hippocampus whose alteration drives symptoms in the patients (Bastin et al., 2020). Of note, in the current cross-sectional study, we cannot assess the chronology of pathological changes across the different modalities. Nevertheless, we hypothesize that, if pathological processes are triggering one another as suggested by Bartzokis (2011), one should observe colocalization of pathological markers in the brain.

2. Methods

2.1. Participants

The data come from a published study that focused on *in vivo* imaging of synaptic loss (Bastin et al., 2020). Two groups of older participants were included in the study. The first group consisted of 24 amyloid-positive patients from the AD continuum ($A\beta$ -positive group), which encompasses individuals diagnosed with MCI as well as those diagnosed with probable AD. These patients were recruited from the Memory Clinic at Liege University Hospital. They were diagnosed based on current NIA-AA criteria (Albert et al., 2011; Jack et al., 2018; McKhann et al., 2011). As part of the initial diagnostic process, [18F]FDG-PET was used as a biomarker of neurodegeneration in all patients. Also, global cognition was assessed with the Mini-mental state examination (MMSE). $A\beta$ positivity was determined based on [18F]Flutemetamol-PET by qualitative visual inspection and by cortical standardized uptake value ratios (SUVR) above a quantitative threshold determined in a database of healthy older adults (Bastin et al., 2020). In $A\beta$ -positive group, 5 patients were diagnosed with MCI (MMSE between 26 and 30) and 19 with probable AD, with MMSE scores between 14 and 26 (mild stage, MMSE > 20, n = 15; moderate stage, MMSE < 20, n = 4). The second group comprised 19 cognitively healthy controls (HC) (with MMSE between 28 and 30). In the HC group, amyloid-negativity was confirmed in 8 participants. For participants who did not undergo an amyloid PET, because they refused an additional PET exam, they were considered healthy controls if they showed no or only minimal hippocampal atrophy on MRI, as assessed by visual inspection by a neurologist (Dubois et al., 2007). Both groups were matched for age, sex, and education. Table 1 shows a summary of the participants.

2.2. Data acquisition

Our data consists of dynamic PET and MRI.

2.2.1. SV2A-PET

Dynamic PET acquisitions were carried out using a Siemens/CTI (Knoxville, TN) ECAT HR+ PET scanner. An intravenous bolus of [18F]UCB-H[37] of 157.06 ± 8.96 MBq was administered. For a total of 100 minutes, the dynamic PET was conducted with time frames of $6 \times 10s$,

Table 1
Demographics, clinical characteristics, and neuropsychological scores of AD and HC groups

Mean \pm SD	A β -positive patients (n = 24)	Healthy controls (n = 19)	T (df) = Tstat, p-value
Age	73.08 \pm 8.07	71.95 \pm 4.58	T(41) = 0.55, p = 0.59
Gender (F/M)	0.54 \pm 0.51 (13/11)	0.53 \pm 0.51 (11/8)	Chi ² = 0.21, p = 0.65
Education (years)	13.37 \pm 3.35	13.1 \pm 3.56	T(41) = 0.25, p = 0.80
MMSE	23.71 \pm 3.95	29.16 \pm 1.12	T(41) = 5.82, p < 0.001
Memory (DMS48) % Correct	81.5 \pm 15.74	98.53 \pm 1.87	T(41) = 4.68, p < 0.001

Key: A β , amyloid beta; AD, Alzheimer's disease; df, degrees of freedom; DMS48, Delayed Matching to Sample (visual recognition memory); F, female; HC, healthy controls; M, male; MMSE, mini mental state examination; SD, standard deviation; Tstat, T-student statistics.

8*30s, 5*120s, and 17*300s. All PET images were reconstructed using filtered back projection (Hann filter, 4.9 mm full width half maximum), including corrections for measured attenuation, dead time, random events, and scatter using standard software (ECAT 7.1, Siemens/CTI, Knoxville, TN). The transaxial resolution in water, under these acquisition and reconstruction conditions, is 6.5–7 mm (voxel size 2.57 x 2.57 x 2.43 mm³). A mean unchanged plasma fraction was calculated for each group and used for modeling based on blood samples collected in 7 controls and 6 patients. Further information on PET acquisition and processing can be found in (Bastin et al., 2020).

2.2.2. Multi-parametric mapping MRI

MRI data has been acquired on a 3T whole-body MRI-scanner (Magnetom Prisma, Siemens Medical Solution, Erlangen, Germany) using a standard 32-channel head receiving coil. The whole-brain MRI acquisitions included a MPM protocol (Weiskopf et al., 2013). This protocol allows the estimation of (semi)quantitative maps for various parameters, including magnetization transfer saturation (MTsat), proportional to myelin; proton density (PD), proportional to water content; transverse relaxation (R2*), proportional to iron; and effective longitudinal relaxation (R1). The MPM protocol consists of 3 co-localized 3D multi-echo fast low angle shot (FLASH) acquisitions with 1 mm isotropic resolution and 2 additional calibration sequences to correct for inhomogeneities in the radio frequency (RF) transmit field (Lutti et al., 2010). The FLASH datasets were acquired with predominantly PD, T1 and MT weighting determined by the repetition time (TR = 24.5 ms) and flip angle (FA = 6° for PD and MT, 21° for T1), referred to in the following as PDw, T1w, and MTw echoes. MTw contrast was obtained using an additional off-resonance Gaussian-shaped RF pulse with 4 ms duration and 220 nominal flip angle, 2 kHz off-resonance before nonselective excitation. A high readout bandwidth of 320 Hz/pixel was used to minimize off-resonance and chemical shift artifacts (Helms and Dechent, 2009). Volumes were acquired in 176 sagittal slices using a 256 x 224 voxel matrix. GeneRalized Autocalibrating Partial Parallel Acquisition parallel imaging was combined with partial Fourier acquisition to speed up acquisition time to approximately 20 minutes. Gradient echoes were acquired with alternating readout gradient polarity at 6 equidistant echo times (2.34, 4.68, 7.02, 9.36, 11.7, 14.04) ms. Two additional echoes were acquired for the PDw and T1w acquisitions at 16.38 ms and 18.72 ms.

B1 field mapping images (transmit B1+ and receive B1- fields) were also acquired to reduce spatial heterogeneities related to B1 effect, which was essential for proper quantification of T1 (or R1 = 1/T1) in particular. Finally, B0 field mapping images were acquired for image distortions correction: two magnitude images acquired at 2 different TE's, and pre-subtracted phase images.

2.3. Image data processing

Collected data were anonymized and organized according to the Brain Imaging Data Structure (BIDS) (Gorgolewski et al., 2016) and

its extensions for PET (Knudsen et al., 2020) and qMRI (Karakuzu et al., 2022) data, the latter using BIDSme (<https://github.com/CyclotronResearchCentre/bidsme>), and the former with custom MATLAB scripts. All information needed for subsequent analysis was incorporated into the dataset. Data is available from the corresponding authors upon reasonable request.

2.3.1. MRI

To obtain the quantitative maps, MRI data were processed with SPM12 (www.fil.ion.ucl.ac.uk/spm) and the hMRI (<https://hmri.info/>) toolbox, where the latter is an extension to SPM (Tabelow, 2019). T1w, PDw, and MTw images acquired at multiple TEs were extrapolated to TE = 0 to increase the signal-to-noise ratio and remove the otherwise remaining R2* bias (Tabelow, 2019). The TE = 0 extrapolated MTw, PDw, and T1w images were used to calculate MT saturation, R1 and apparent signal amplitude A* maps. A* maps were rescaled to generate PD maps. All quantitative maps were corrected for inhomogeneities from local RF transmit field (B1+), using B1 and B0 field mapping images (Lutti et al., 2010). The receive bias field map (B1-) was used to correct PD maps for instrumental biases (Ashburner and Friston, 2005). R2* maps were estimated using the ESTATICS method from the three different FLASH acquisitions by accounting for the varying contrasts. The ordinary least squares (OLS) log-linear fit was also used to detect and down weight echoes affected by motion artifacts (Weiskopf et al., 2014). R1 maps were corrected for the RF transmit field inhomogeneity B1+ (Preibisch and Deichmann, 2009). Quantitative maps were segmented into gray matter (GM), white matter (WM), and cerebrospinal fluid (CSF) using the unified segmentation approach as implemented in SPM (Ashburner and Friston, 2005). Inter-subject registration of the GM and WM tissue maps was performed using Diffeomorphic Anatomical Registration Through Exponentiated Lie Algebra, a nonlinear diffeomorphic algorithm (Ashburner, 2007). This algorithm estimates the deformations that best align the tissue probability maps by iterative registration of these maps to their average. The tissue probability maps were then normalized to the stereotactic space specified by the Montreal Neurological Institute (MNI) template using the resultant Diffeomorphic Anatomical Registration Through Exponentiated Lie Algebra template and deformations. Example quantitative maps are illustrated in Fig. 1. Then, for voxel-based morphometry (VBM) analysis, specific tissue-weighted smoothing, with a 3 mm full width half maximum isotropic kernel, was applied to avoid mixing values from different tissues classes, as would happen with standard Gaussian smoothing.

A GM mask was created using the mean segmented MTsat image from all participants to be later used as an explicit mask in the statistical analysis.

2.3.2. PET

PET data were processed as described previously (Bastin et al., 2020). In brief, [18F]UCB-H PET dynamic frames were corrected for motion without re-slicing. The images were corrected for partial volume effects (PVE) using the iterative Yang voxel-wise method

implemented in the PETPVC toolbox (Thomas et al., 2016), with GM, WM, CSF and “other” as ROI masks. Kinetic modeling using PVE-corrected dynamic PET data and image-derived input function was done with PMOD (Version 3.7, PMOD Technologies, Zurich, Switzerland). Input function was derived from the dynamic images (Bahri et al., 2017) and corrected for metabolites using the measured group mean unchanged plasma fraction. Logan graphical analysis (with $t^* = 25$ min) was used to calculate the distribution volume (Vt) map of [18F]UCB-H in the brain. Finally individual Vt maps were coregistered with their corresponding MTsat map, then their spatial normalization transformations were applied to warp the Vt maps in the same reference space. Fig. 1 shows example Vt maps for a participant with AD and a healthy control.

2.4. Statistical analyses

All analyses focused on GM only as PET images indexing synaptic density are only interpretable for gray matter. Therefore, an explicit mask for GM was applied on all the analysis. Since each parametric map has a specific unit, for example, Hertz for $R2^*$ images and ml/cc for Vt maps, their intensities are not directly comparable. Thus, all maps were Z-transformed - per modality and across participants - using the grand mean and variance over each voxel, to ensure comparability of different modalities for our multivariate analysis. All statistical analyses were performed on standardized data.

For quantitative MRI, we decided not to investigate R1 and PD maps, as they are associated with multiple tissue properties at the same time, and would lead to underestimation of microstructural differences that we are interested in.

Three quantitative modalities (MTsat, $R2^*$, and Vt) and GM density maps were individually analyzed using a univariate 2-sample t-test general linear model (GLM) with age and sex of the participants as covariates. We tested the difference between the two groups for each modality. The t-student contrast defined for MTsat, Vt, and GM volume (GMvol) maps was HC > AD, hypothesizing that healthy controls have more myelin, synapses, and GM volume than AD patients. For $R2^*$ maps, we used contrasted AD > HC, hypothesizing that $R2^*$ values in AD group are superior to those of healthy participants, as increased iron load is considered toxic.

A multivariate analysis of variance (MANOVA) model was specified using the design matrixes of the three univariate models in the MSPM toolbox (Cyger et al., 2021), a newly developed toolbox working under SPM as a multivariate extension of univariate GLM (Chen et al., 2014; Mcfarquhar et al., 2016). The multivariate GLM (mGLM) models the multivariate observations as $Y = XB + E$, where $Y_{43 \times 4} = [Y_1, Y_2, Y_3, Y_4]$ is the multi-modal data matrix, each row of Y represents one participant, and each column of Y represents one modality MTsat, $R2^*$, GMvol, and Vt at a single voxel; and $X_{43 \times 4} = [X_1, X_2, X_3, X_4]$ is the design matrix, representing the AD and HC groups in the first two columns, and age and sex of the participants in the last two columns. The matrix B is a 4×4 matrix of size of regression coefficients; and E is the residual matrix of size 43×4 . Matrix B is estimated using an ordinary least square method.

The regression model can be used to partition the total variation in the outcome into explained variance and unexplained variance. In this sense, the total sums of square and cross products (SSCP) terms are calculated as: $SSCP_{Total} = SSCP_{Model} + SSCP_{Residual}$. The SSCP matrix is used to estimate the variance-covariance matrix of the predictor variables in linear regression analysis, and can be presented as $SSCP_{Total} = (\hat{Y}^T \hat{Y} - N \bar{y} \bar{y}^T) + E^T E$, where in our case $N = 4$, the total number of observations. To test the null hypothesis that all the coefficients in B are equal to zero, we can compute the eigenvalues of

$SSCP_{Model} SSCP_{Residual}^{-1}$. Then the Willk's lambda summary statistics Λ is calculated based on the eigenvalues solving the equation of eigen-decomposition for the determinant matrix.

Here, we determine the canonical vectors for our test statistic. In this context, canonical vectors refer to the linear combinations of the original variables that maximize the separation between groups or conditions in the multivariate space (Tabachnick and Fidell, 2007). These vectors are determined by performing a MANOVA and extracting the canonical variates. The F-test is then applied to test the significance of the overall multivariate effect. Canonical vectors provide insights into the relationships between variables and facilitate the identification of the most influential factors driving group differences. For illustrative purposes only, we extracted the original values, after Z-transformation, from the MTsat, $R2^*$, GMvol, and Vt maps used at the voxels within significant clusters, which corresponds to the difference in real tissue property values.

To test the hypothesis of the association between all dependent variables and contrasts among predictors, we applied this linear hypothesis: $H_0: CBL = 0$, where $L_{4 \times 4}$ is a full rank matrix to test the hypothesis, here an identity matrix to test the hypothesis for the joint effect of all modalities (columns of B). The contrast matrix $C = [1, -1, 0, 0]$ would perform a standard F-test to assess the difference between the 2 groups, AD and HC. See Tabachnick and Fidell (2007) for mathematical details.

Additional group comparison was performed on MTsat, $R2^*$, GMvol, and Vt maps after adjustment for age and gender covariates and masking for the significant ROIs resulted from the mGLM model.

Correlation analyses between memory, age, and sex with different modalities, was performed on the AD and HC group.

3. Results

Statistical inference was performed using a p -value < 0.05 “family-wise error rate” (FWER) corrected, at the voxel or cluster extent levels. For the latter, the cluster forming threshold used was a voxel level $p < 0.001$ uncorrected.

3.1. Univariate analyses

Coordinates and anatomical labels of the peaks are presented in Table 2, showing the voxel-wise comparisons of two groups of AD and HC for different univariate analysis performed on MTsat, $R2^*$, GMvol, and Vt maps.

3.1.1. Magnetization transfer saturation (MTsat)

MTsat maps revealed a significant difference at cluster-level between AD patients and healthy controls after correcting for FWER ($p < 0.05$) which covers the right hippocampus and amygdala indicating lower values in AD than in controls. Fig. 2A shows the statistical parametric map of univariate analysis of MTsat maps at $p < 0.001$ uncorrected.

3.1.2. Effective transverse relaxation rate ($R2^*$)

No significant difference in $R2^*$ maps, representative of iron level content in the brain, was detected between the groups. However, at a more lenient statistical threshold ($p < 0.001$ uncorrected), the results for $R2^*$ analysis show differences in the superior part of orbitofrontal cortex bilaterally as well as in the left hippocampus and right mid-temporal gyrus (see Fig. 2B).

3.1.3. Voxel-based morphometry

We could identify significant reduction in GM volume in AD group ($p < 0.05$, corrected for FWER) bilaterally in hippocampus and

Table 2
Significant differences between AD participants and healthy controls for MTsat and Vt maps

Peak [x y z] coordinates	Cluster p-value	Cluster size #voxels	Brain region
MTsat (df = 39)			
[31 -7 -27]	0.001	2508	Right Para Hippocampal
[37 -21 -12]			Right Hippocampus
[20 -11 -20]			Right Amygdala
GM volume (df = 39)			
[30 1 -34]	0.000	5855	Right Hippocampus
[21 -1 -16]			Right Amygdala
[31 -24 -15]			Right Para
			Hippocampal
[-21 -1 -16]	0.000	4848	Left Amygdala
[-27 -11 -16]			Left Hippocampus
[-25 -4 -38]			Left Fusiform
[-24 -23 -23]	0.000	966	Left Hippocampus
[-40 -51 -15]	0.020 ^a	30	Left fusiform
[6 5 -12]	0.009 ^a	27	Left Olfactory bulb
[-38 -12 12]	0.012 ^a	57	Left Insula
[5 34 31]	0.019 ^a	34	Right Mid. Cingulate
[-7 38 14]	0.016 ^a	41	Left Pre. ACC
[52 -46 -16]	0.015 ^a	47	Right Inf. Temporal
[36 -33 -23]	0.01 ^a	69	Right Fusiform
Vt (df = 39)			
[25 -11 -15]	0.000 ^a	1462	Right Hippocampus
[30 -9 -21]			Right Amygdala
[17 -7 -15]			Right Para
			Hippocampal
[40 49 22]	0.008 ^a	137	Right Mid. Frontal
[-27 -12 -16]	0.000 ^a	1506	Left Hippocampus
[-22 -36 4]			Left Thalamus
[3 -6 8]	0.000	200	Right Thalamus

Brain regions were labeled with the AAL3 atlas toolbox in SPM. This table shows up to 3 peaks (at least 8 mm apart) within each cluster. Clusters were thresholded to contain > 20 voxels. Coordinates are MNI coordinates. FWER correction was applied for $p < 0.05$ at cluster level.

Key: AD, Alzheimer's disease; df, degree of freedom; FWER, family-wise error rate; GM, gray matter; MTsat, magnetization transfer saturation; Vt, total volume distribution.

^a Significant at voxel level ($p < 0.05$).

fusiform cortex, and in left amygdala, olfactory bulb, and anterior cingulate cortex (Fig. 2C).

3.1.4. Total [18F]UCB-H volume distribution

Vt data shows higher intensities in healthy controls compared to AD patients in the left and right hippocampus and amygdala at voxel-level ($p_{FWE} < 0.05$) as well as, right and left thalamus (Fig. 2D).

3.1.5. Correlation analyses

The results from Pearson's correlation analyses in the AD group are presented in Table 3. There were significant correlations between MTsat and GMvol maps ($r = 0.462$, $p < 0.05$) in right parahippocampal cortex. A strong correlation was also observed in the left fusiform between MTsat and Vt maps ($r = 0.724$, $p < 0.001$). $R2^*$ and GMvol maps were negatively correlated in right parahippocampal cortex ($r = -0.574$, $p < 0.01$) and left fusiform ($r = -0.628$, $p < 0.01$). GMvol and Vt maps were found positively correlated in left hippocampus ($r = 0.472$, $p < 0.05$) and fusiform ($r = 0.447$, $p < 0.05$).

In the AD group, there were no significant correlations between memory (indexed by DSM48 score) and the different imaging modalities. Moreover, MTsat showed a negative correlation with age and gender in left and right hippocampus of AD participants

($r = -0.431$, $r = -0.445$, $p < 0.05$), as well as in left fusiform and temporal clusters.

The results of Fisher's z-transformation test support the homogeneity of regression slopes between the groups. Detailed correlation results for age and gender are presented in the Supplementary Data (Tables S1, S2, and S4).

3.2. Multivariate analysis

The multivariate GLM (mGLM) model, controlling for the effect of age and sex, shows significant difference at voxel-level ($p_{FWE} < 0.05$) between the 2 groups in both left and right hippocampus and amygdala, left fusiform and superior temporal gyrus, and right para hippocampal (Fig. 3). Coordinates and anatomical labels of the peaks are presented in Table 4. We also investigated the multicollinearity between different maps in the significant clusters of the mGLM model. The variance inflation factor (VFI) in all cases is in the (0.98, 1.3) range, suggesting no multicollinearity.

3.2.1. Canonical vectors

Canonical vectors are evaluated for the mGLM model for each modality. The canonical vectors at the peak voxel of significant clusters presented in Table 4 are illustrated in Fig. 3 with colored bars. They suggest that MTsat maps were the most contributing factor to the observed difference between AD and HC groups.

The violin plots in Fig. 4 represent the distribution of mean voxel values across participants within different modalities and the significant clusters from the mGLM model in the original maps (after Z-transformation and correcting for age and gender). Group comparison for each ROI was computed with Student t test ($p < 0.05$) as presented in Table 5. A significant difference was detected in the left fusiform and temporal for MTsat maps. In $R2^*$ maps, we could indicate a statistically significant difference in the left hippocampus. GM volume was significantly different in all the selected ROIs between the groups. Significant differences were observed in the right para hippocampal and left temporal.

The multivariate approach results for the difference in the right hippocampus go along with those of the univariate analyses of MTsat, GMvol, and Vt maps; narrowing the regions in which different micro- and macrostructural alterations coincide.

4. Discussion

In this study, we investigated the association of myelination, iron accumulation, gray matter volume, and synaptic density, in patients with Alzheimer's disease (i.e., presence of cerebral amyloid burden) compared to healthy individuals (with no/minimal hippocampal atrophy) in a univariate and multivariate manner to discuss the co-occurrence of these AD-related neuropathological events at the voxel level.

The 3 different microstructure markers are assumed to play a role during AD, with a hypothesized cascade of pathological processes whereby increased iron and decreased myelin would lead to neuronal death and a reduction of synapses (Bartzokis, 2011). Only a longitudinal study could capture this hypothetical chronology. Nevertheless, we hypothesized that, when reaching the clinical stage where amyloid-positive individuals demonstrate symptoms of cognitive decline, co-occurrence of alterations in the myelination, iron level, and synaptic density should be seen if they were linked in previous stages.

On the other perspective, macrostructural tissue loss has proved to be a sensitive marker for neurodegeneration despite its poor pathologic specificity (Mc Donald et al., 2010). Macrostructural atrophy was observed where microstructural abnormalities occurred, but

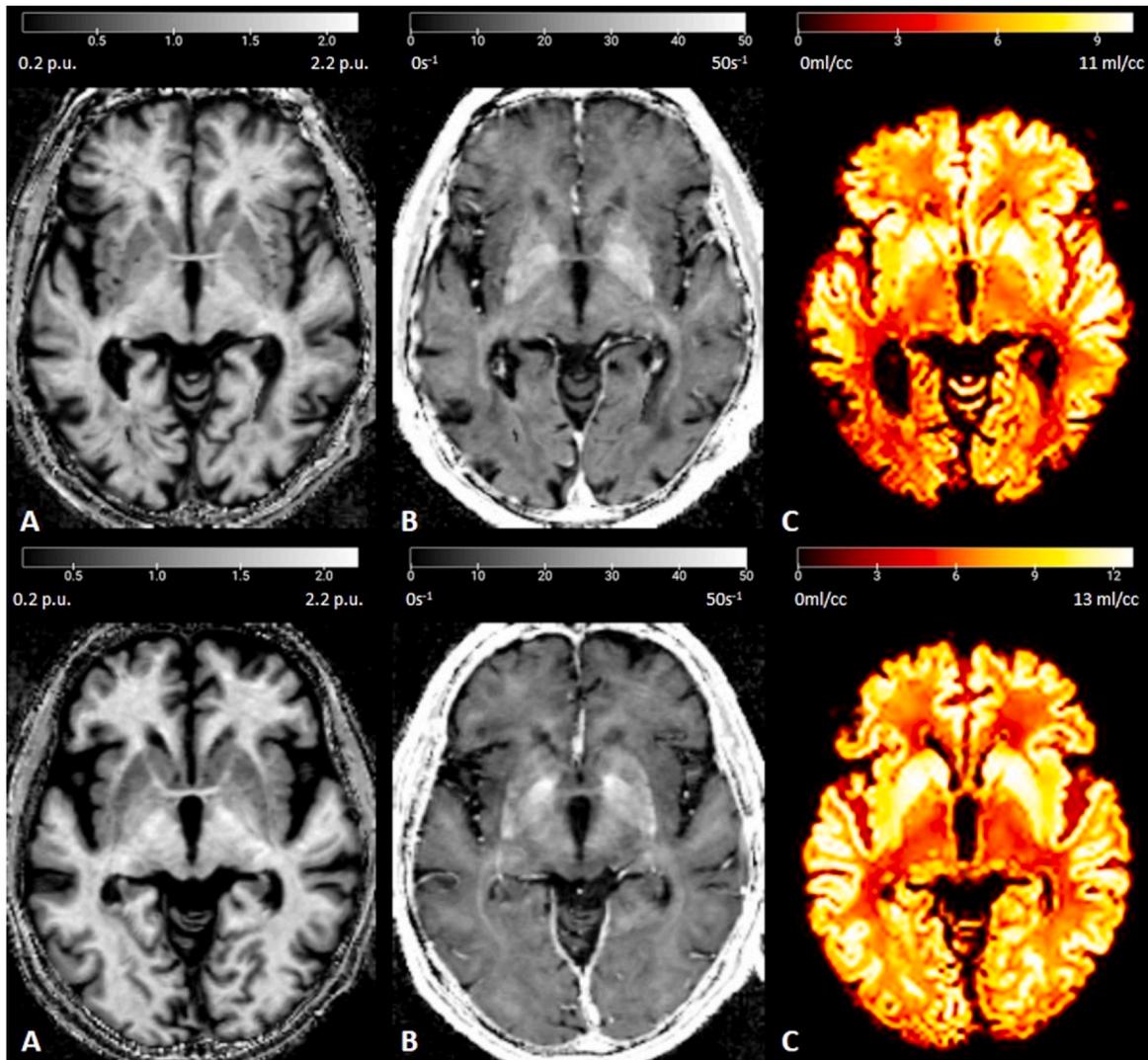

Fig. 1. Example maps of 2 participants. First row, Alzheimer's disease (AD) patient, second row, healthy control. (A) Magnetization transfer saturation, MTsat; (B) Effective transverse relaxation rate, $R2^*$; (C) Total volume distribution, V_t .

correlations differed in different brain regions. Patterns of GM volume loss and $A\beta$ aggregation in mild cognitive impairment and AD patients in frontal regions (Wirth et al., 2018).

4.1. Myelination

Taubert et al. showed an age-related myelin loss in the somatosensory and motor cortices as well as in thalamus nuclei (Taubert et al., 2020). Here, we reported a significant difference in the right hippocampus, indicating less myelin content in AD patients than healthy controls. At a more lenient statistical threshold ($p < 0.001$ uncorrected), there was a bilateral difference between groups indicating less myelin content in bilateral hippocampi in AD. This asymmetry of myelin deficits at the strictest statistical threshold can be related to our small sample size (only 24 participants within the AD continuum). These results agree with the previous findings on myelin deficits that lead to motor dysfunction, impaired cognitive functions, psychiatric disorders, and neurodegenerative disease (Wang et al., 2018; Chen et al., 2021). To assess the asymmetry of GM

myelin alterations in AD, future studies with larger sample sizes and specifically designed analyses could provide more insights.

We also could show positive correlations between myelination, as indexed by MTsat map, and GM volume in AD, suggesting concurrence of GM loss and demyelination in the right para hippocampal area. Myelination was also highly correlated with synaptic density in the left fusiform. Our findings supports previous works that show myelin deficits are shown to relate to neurological setbacks such as motor dysfunction and neural degeneration (Wang et al., 2018). More generally, little is known about the GM myelination in the brain (Timmmer and Simons, 2019), the specific relationship for myelination in gray matter is less well-studied. This is the first study to investigate myelination in GM using quantitative MRI method in Alzheimer's disease.

4.2. Iron level

Studies on brain aging using the MPM approach demonstrated consistent findings on widespread negative correlation between age

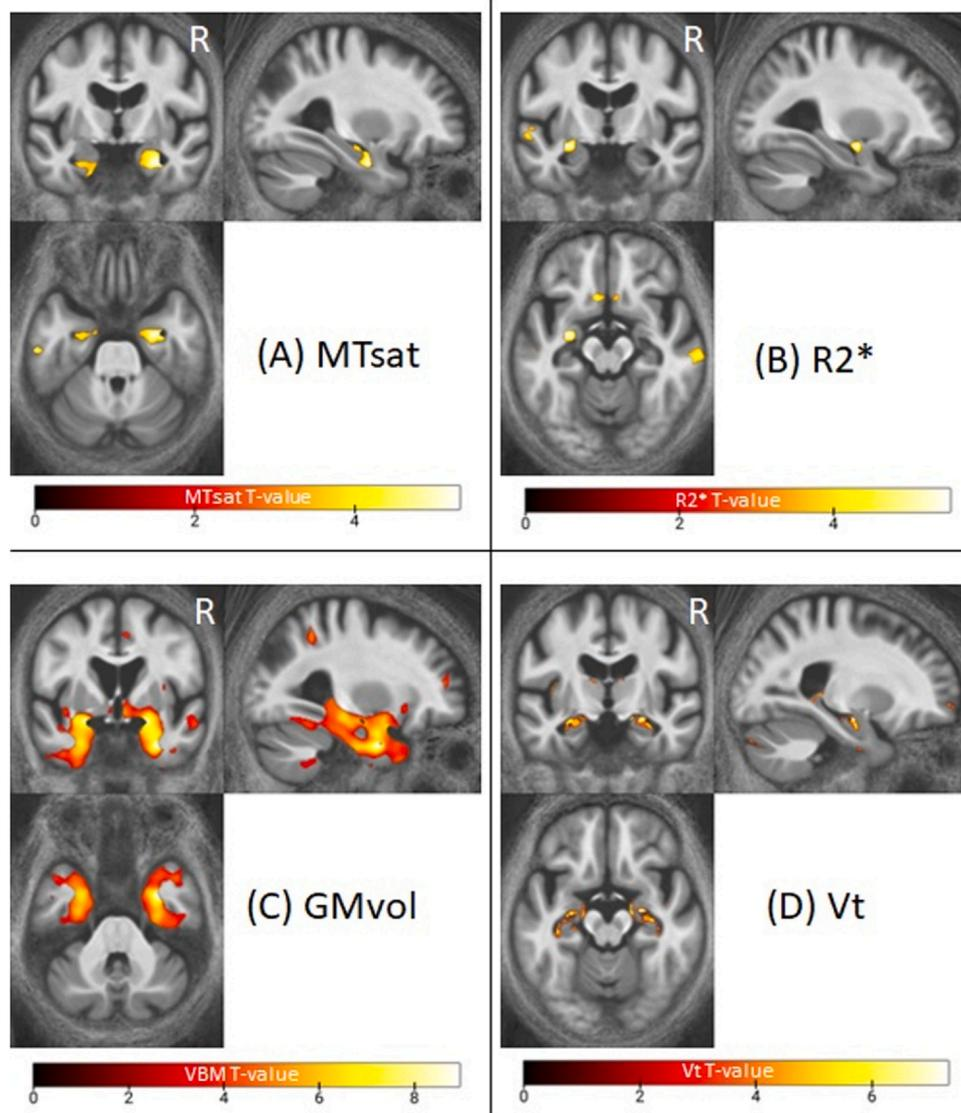

Fig. 2. Statistical parametric maps of the univariate analysis for the difference between AD and HC groups. The SPMs were super imposed on the mean MTsat map for both groups on MNI space. For illustration purposes displayed at $p < 0.001$ uncorrected for FWER. Abbreviations: AD, Alzheimer's disease; FWER, family-wise error rate; GMvol, gray matter volume; HC, healthy controls; MTsat, magnetization transfer saturation; $R2^*$, effective transverse relaxation rate; Vt, total volume distribution.

and MT saturation indicative for myelin loss paralleled by positive correlations between age and $R2^*$ in basal ganglia interpreted as iron content increases (Callaghan et al., 2014; Draganski et al., 2011; Taubert et al., 2020). We could not confirm the correlation between myelin and iron in our AD group. Previous *in vivo* studies (Zeineh et al., 2015; van Duijn et al., 2017) showed that although iron content in the brain cortex and hippocampus is not affected by normal aging, in case of AD, accumulation of iron is observed in plaques, activated iron-containing microglia, and, in the most severe cases of AD, in the mid-cortical layers along myelinated fibers. Duijn et al also showed a difference in iron and myelin distribution in frontal cortex between the healthy controls and AD patients that are visible after development of AD pathological hallmarks (van Duijn et al., 2017).

We didn't observe any significant group difference (at voxel level) at the corrected statistical threshold for $R2^*$ maps indicative of iron content. However, at a more lenient statistical threshold ($p < 0.001$ uncorrected), we observed an increase in the iron content bilaterally in temporal lobe, and olfactory bulb, left hippocampus, and right supra marginal gyrus.

Su et al. reported that the iron content in the brain increased in 1 year compared to the baseline in AD participants and that iron accumulation was correlated with the neuropsychiatric behavior of participants (Su et al., 2016). Here, we showed a negative correlation between iron and GM volume in the right para hippocampal and left fusiform. The voxel-level comparison in the left hippocampus shows a significant mean difference between the groups.

4.3. GM volume

Voxel-based morphometry analysis showed bilateral difference between our groups, indicating loss in GM volume in AD patients consistently with the ROI comparisons, which are in accordance with aging studies that illustrate bilateral GM loss with respect to aging covering amygdala and hippocampus (Callaghan et al., 2014; Taubert et al., 2020). AD patients also showed reduced GM volume in left insula, olfactory bulb, and cingulate gyrus.

Although a correlation between memory and GM volume in hippocampus was expected (Dubois et al., 2007), here, we could not

Table 3
Pearson's correlations between different maps in AD group

	Pearson's r	p-value	Lower 95% CI	Upper 95% CI	Fisher's z	VIF
Left hippocampus						
MTsat - R2*	0.158	0.460	-0.262	0.528	0.160	1.026
MTsat - GMvol	0.281	0.184	-0.138	0.614	0.288	1.086
MTsat - Vt	0.122	0.569	-0.296	0.501	0.123	1.015
R2* - GMvol	0.053	0.805	-0.358	0.447	0.053	1.003
R2* - Vt	-0.066	0.758	-0.457	0.346	-0.066	0.996
GMvol - Vt	0.472^a	0.020^a	0.085	0.736	0.513	1.287
Right hippocampus						
MTsat - R2*	0.234	0.271	-0.187	0.583	0.239	1.058
MTsat - GMvol	0.382	0.065	-0.025	0.681	0.403	1.171
MTsat - Vt	0.289	0.171	-0.130	0.620	0.297	1.091
R2* - GMvol	0.146	0.497	-0.274	0.519	0.147	1.022
R2* - Vt	-0.109	0.611	-0.491	0.308	-0.110	0.988
GMvol - Vt	0.187	0.383	-0.234	0.549	0.189	1.036
Right para hippocampal						
MTsat - R2*	0.043	0.844	-0.367	0.438	0.043	1.002
MTsat - GMvol	0.462^a	0.023^a	0.072	0.730	0.500	1.271
MTsat - Vt	-0.159	0.458	-0.528	0.261	-0.160	0.975
R2* - GMvol	-0.574^b	0.003^b	-0.794	-0.223	-0.654	0.752
R2* - Vt	-0.012	0.954	-0.414	0.393	-0.012	1
GMvol - Vt	0.218	0.305	-0.203	0.571	0.222	1.050
Left fusiform						
MTsat - R2*	-0.070	0.745	-0.460	0.343	-0.070	0.995
MTsat - GMvol	0.302	0.151	-0.115	0.629	0.312	1.100
MTsat - Vt	0.724^c	<0.001^c	0.453	0.873	0.916	2.102
R2* - GMvol	-0.628^b	0.001^b	-0.823	-0.301	-0.738	0.717
R2* - Vt	-0.061	0.778	-0.453	0.351	-0.061	0.996
GMvol - Vt	0.447^a	0.029^a	0.053	0.720	0.480	1.250
Left temporal						
MTsat - R2*	0.180	0.400	-0.241	0.544	0.182	0.968
MTsat - GMvol	0.212	0.320	-0.209	0.567	0.215	0.955
MTsat - Vt	0.193	0.367	-0.229	0.553	0.195	0.963
R2* - GMvol	0.330	0.115	-0.085	0.647	0.343	0.891
R2* - Vt	-0.100	0.641	-0.484	0.316	-0.101	0.990
GMvol - Vt	-0.013	0.951	-0.414	0.392	-0.013	1

Key: AD, Alzheimer's disease; CI, confidence interval; GMvol, gray matter volume; MTsat, magnetization transfer saturation; R2*, effective transverse relaxation rate; Vt, total volume distribution.

^a Significant correlation $p < 0.05$;

^b Significant correlation $p < 0.01$;

^c Significant correlation $p < 0.001$.

detect a significant correlation in our AD group perhaps due to the small size of the group.

4.4. Synaptic density

Our findings on the synaptic density, which is indexed by the Vt maps, show that synaptic loss occurred bilaterally in the hippocampus, where we could detect differences in the myelination and GM volume. Other regions that faced decreased synaptic density are the right and left thalamus. These results agree with previously published findings in (Bastin et al., 2020).

4.5. Concurrence of all image-derived biomarkers

The most important findings are provided by the multivariate results indicating that there is a significant co-occurrence of demyelination, iron accumulation, and GM and synaptic loss, in the hippocampal area bilaterally, left fusiform and temporal regions of AD brains compared to healthy brains. A recent study on aging indicates a complex pattern of atrophy, demyelination, and iron content change in the somatosensory cortex and motor area (Taubert et al., 2020).

Assuming that the probability maps are independent, the canonical vector information that measures the contribution rate of each modality within the multivariate model shows that in the clusters derived from statistical parametric map from mGLM, MTsat maps

contribute the most to the observed difference, while R2* maps contribute the least in all clusters (see Fig. 3). Currently, it is not possible to summarize and evaluate whether the profile of canonical vectors within a particular cluster is uniform or diverse. Furthermore, the interpretation of the findings is limited due to the lack of directionality of effects based on F-tests.

Comparisons of the original mean voxel values from the Z-transformed maps within the regions that the mGLM model could detect as significantly different between the groups suggest that most of these maps are independent. As a result, the canonical vectors are reliable measures for demonstrating the contribution rate of different image-derived biomarkers in the brain.

4.6. Limitations and conclusion

One limitation of the current study is the fact that only eight HC participants had a [18F]Flutemetamol PET scan to confirm A β -negativity. Although participants who did not undergo an amyloid PET were considered controls if they showed no or only minimal hippocampal atrophy on MRI, as assessed by visual inspection by a neurologist (Dubois et al., 2007), this does not preclude the possibility of the A β -positivity of some of the healthy controls. Despite this potential uncertainty, it is noteworthy that the AD group still showed a decrease in synaptic density in the hippocampus at voxel-level analysis. Another limitation is the lack of verification of the microstructural changes of the brain in different stages within the AD group, which consisted of

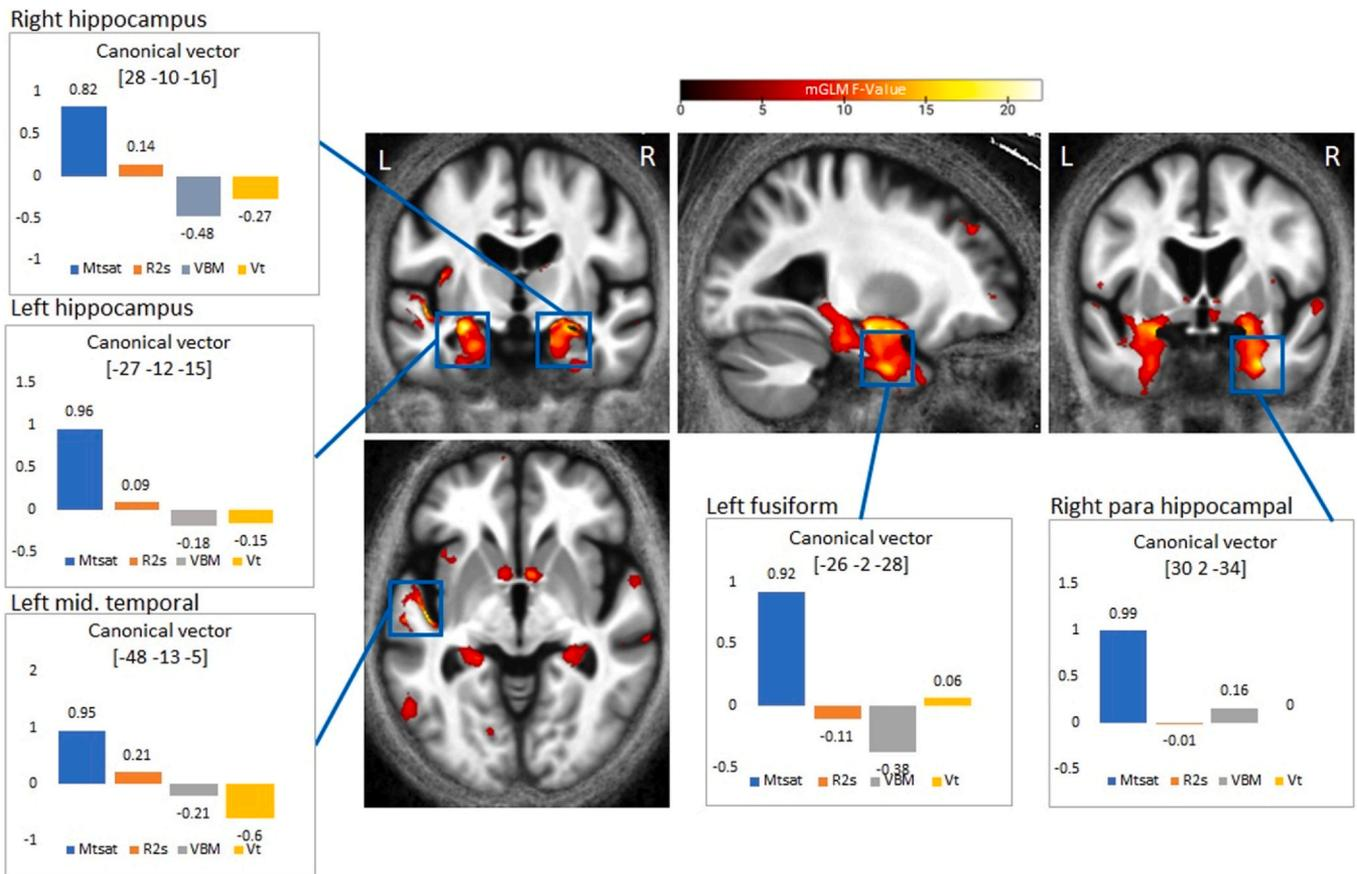

Fig. 3. Statistical parametric map of the multivariate analysis for the difference between AD and HC groups. The mSPM was super imposed on the mean MTsat map for both groups in MNI space. For illustration purposes displayed at $p < 0.001$ uncorrected for FWER. Canonical vectors for the peak voxel of each cluster in Table 4 are depicted in colored bars (blue = MTsat, orange = $R2^*$, gray, GM vol., yellow = Vt) with arbitrary units. Abbreviations: FWER, family-wise error rate; GMvol, gray matter volume; MTsat, magnetization transfer saturation; $R2s$, effective transverse relaxation rate; Vt, total volume distribution. (For interpretation of the references to color in this figure legend, the reader is referred to the Web version of this article.)

Table 4
Significant differences between AD and HC groups in the mGLM model

MSPM (df = 36)			
peak [x y z] coordinates	Cluster p-value	Cluster size #voxels	Brain region
[-27 -12 -15]	0.000 ^a	569	Left Hippocampus
[-22 0 -16]			Left Amygdala
[28 -10 -16]	0.000 ^a	707	Right Hippocampus
[19 -2 -16]			Right Pallidum
[22 -8 -21]			Right Amygdala
[30 2 -34]	0.000 ^a	111	Right Para Hippocampal
[-26 -2 -38]	0.002 ^a	54	Left Fusiform
[-48 -13 -5]	0.006 ^a	30	Left Sup. Temporal

Brain regions were labeled with the AAL3 atlas toolbox in SPM. This table shows up to 3 peaks (at least 8 mm apart) within each cluster. Clusters were thresholded to contain > 20 voxels. FWER correction was applied for $p < 0.05$ at cluster level.

Key: AD, Alzheimer's disease; df, degree of freedom; FWER, family-wise error rate; HC, healthy controls; mGLM, multivariate GLM.

^a Significant at voxel level ($p < 0.05$).

participants at various stages. There is still the need to conduct a longitudinal study from a large dataset that contains participants in different stages of AD. This would provide valuable insights into the chronobiology of microstructural changes and enable early detection of neurodegenerative diseases. Additionally, voxel-based quantification (VBQ) technique could be employed to preserve the quantitative value of the original qMRI maps (Draganski et al., 2011). Furthermore, future research

should explore the use of quantitative susceptibility mapping (QSM) to overcome the limitations of $R2^*$, as it is independent of water content, echo time, and field strength (Li et al., 2021).

Although MTsat maps are suggested to be proportional to the myelin content in the brain, they might also carry information on other macromolecular compounds in the brain that might reduce the specificity of MTsat to myelin alone. Inhomogeneous magnetization transfer (ihMT) is an alternative variant for MT that can address this issue (Munsch et al., 2021; Varma et al., 2020).

In conclusion, in this study, we compared individuals with Alzheimer's pathology (amyloid positive) and healthy controls (HC) with multiple univariate and multivariate general linear models (GLMs) for three semi-quantitative maps (MTsat, $R2^*$, and Vt) as well as gray matter (GM) volume. The complex interaction between various AD risk factors, such as myelination, iron accumulation, and neural degeneration, necessitates the use of a multivariate analytic approach. This approach is preferred over conducting multiple univariate comparisons for each modality studied, as it reduces the risk of false positives associated with multiple testing and increases sensitivity.

Although our study had a small sample size, the findings suggest that combining different image-derived AD risk factors in a multivariate analysis allows for the identification of specific brain regions where multiple neuropathological processes associated with the early stages of AD coincide. In addition to considering iron content and myelin using quantitative MRI, the novelty of our study lies in the comprehensive assessment of combined AD image-derived

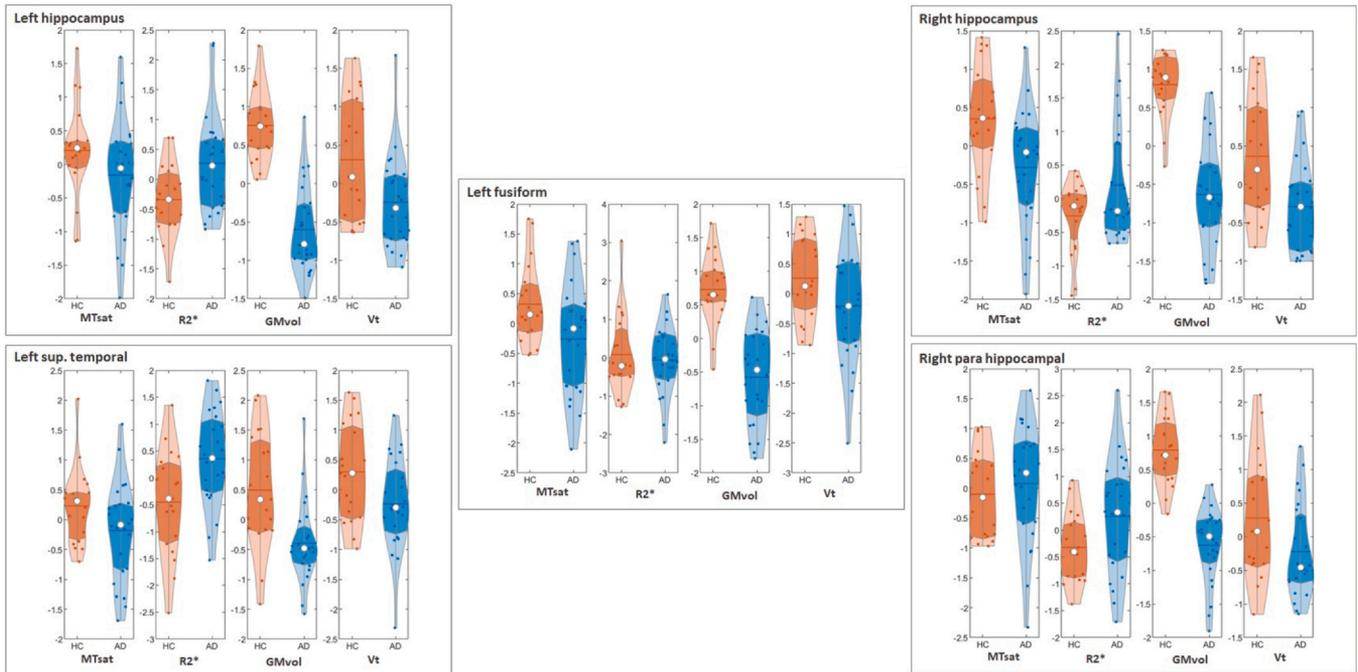

Fig. 4. Raw voxel distribution of Z-transformed maps within each mGLM significant cluster. Each violin plot represents the distribution of the mean values across participants within each AD (in blue) and HC (in red) cohort in the original map, after adjusting for age and gender. White circles represent the median value within each group per cluster. The range of y axes is based on the variations within each modality. The first and third quartiles are shown with darker shadows within each violin. The mean value within each group per modality and cluster is shown with the horizontal line. Abbreviations: AD, Alzheimer’s disease; GMvol, gray matter volume; HC, healthy controls; mGLM, multivariate GLM; MTsat, magnetization transfer saturation; R2*, effective transverse relaxation rate; Vt, total volume distribution. (For interpretation of the references to color in this figure legend, the reader is referred to the Web version of this article.)

Table 5

ROI based group comparison in MTsat, R2*, GM volume, Vt maps

Modality	T (df) = tstat	p_value	Mean_diff ± SD	Cohen’s d
Left hippocampus, #voxels per cluster = 569				
MTsat	T(41) = -1.6	p = 0.12	-0.44 ± 0.90	0.49
R2*	T(41) = 2.53	p = 0.01	0.59 ± 0.74	0.79
GMvol	T(41) = -6.93	p < 0.001	-1.38 ± 0.65	2.14
Vt	T(41) = -2.68	p = 0.01	-0.58 ± 0.71	0.81
Right hippocampus, #voxels per cluster = 707				
MTsat	T(41) = -2.71	p < 0.001	-0.70 ± 0.82	0.83
R2*	T(41) = 1.87	p = 0.07	0.44 ± 0.75	0.59
GMvol	T(41) = -7.50	p < 0.001	-1.47 ± 0.62	2.34
Vt	T(41) = -3.19	p < 0.001	-0.69 ± 0.71	0.96
Right para hippocampal, #voxels per cluster = 111				
MTsat	T(41) = 0.50	p = 0.62	0.14 ± 0.91	0.16
R2*	T(41) = 2.15	p = 0.38	0.59 ± 0.87	0.68
GMvol	T(41) = -7.16	p < 0.001	-1.47 ± 0.67	2.20
Vt	T(41) = -2.09	p = 0.04	-0.51 ± 0.81	0.63
Left fusiform, #voxels per cluster = 54				
MTsat	T(41) = -2.17	p = 0.04	-0.62 ± 0.90	0.68
R2*	T(41) = -.44	p = 0.66	-0.13 ± 0.99	0.13
GMvol	T(41) = -5.97	p < 0.001	-1.35 ± 0.72	1.86
Vt	T(41) = -1.80	p = 0.07	-0.49 ± 0.87	0.57
Left Sup. Temporal, #voxels per cluster = 30				
MTsat	T(41) = -1.72	p = 0.09	-0.51 ± 0.95	0.54
R2*	T(41) = 2.78	p = 0.09	0.79 ± 0.93	0.85
GMvol	T(41) = -3.46	p < 0.001	-0.95 ± 0.91	1.04
Vt	T(41) = -2.27	p = 0.03	-0.59 ± 0.85	0.69

The ROIs were selected from the statistical parametric map of the mGLM model. T-tests were performed for confidence interval of .95% on the adjusted values for age and gender. Key: df, degrees of freedom; diff, difference; GM, gray matter; GMvol, gray matter volume; mGLM, multivariate GLM; MTsat, magnetization transfer saturation; R2*, effective transverse relaxation rate; SD, standard deviation; Vt, total volume distribution.

biomarkers across the entire brain. In summary, our study underscores the importance of investigating AD from various pathological perspectives, as it is believed to involve a cascade of processes. By characterizing AD using non-invasive imaging techniques, we enhance the opportunity to detect and study the disease in its early stages, when interventions are most likely to be effective.

Disclosure statement

The authors have no potential financial or personal conflicts of interest, including relationships with other people or organizations that could inappropriately influence this work.

Author contributions

Study design: SM, CP, CB; Data collection: ES, ED, CB; Data analysis: SM, MAB, NB, CD, CP, CB; Manuscript preparation and editing: SM, ES, MAB, NB, WD, EB, CD, CP, CB.

Acknowledgements

Funding: This work was supported by the ULiege Research Concerted Action (SLEEPDEM, grant 17/2109) and Walloon Region in the framework of the PIT program PROTHER-WAL under grant agreement No. 7289. [¹⁸F]flutemetamol was provided by GE Healthcare. CB is a Senior Research Associate at the F.R.S.-FNRS and CP is a Research Director at the F.R.S.-FNRS.

Appendix A. Supporting material

Supplementary data associated with this article can be found in the online version at doi:10.1016/j.neurobiolaging.2023.08.001.

References

- Acosta-Cabrero, J., Betts, M.J., Cardenas-Blanco, A., Yang, S., Nestor, P.J., 2016. In vivo MRI mapping of brain iron deposition across the adult lifespan. *J. Neurosci.* 36, 364–374. <https://doi.org/10.1523/JNEUROSCI.1907-15.2016>
- Acosta-Cabrero, J., Williams, G.B., Cardenas-Blanco, A., Arnold, R.J., Lupson, V., Nestor, P.J., 2013. In vivo quantitative susceptibility mapping (QSM) in Alzheimer's disease. *PLoS ONE* 8, e81093. <https://doi.org/10.1371/journal.pone.0081093>
- Albert, M.S., DeKosky, S.T., Dickson, D., Dubois, B., Feldman, H.H., Fox, N.C., Gamst, A., Holtzman, D.M., Jagust, W.J., Petersen, R.C., Snyder, P.J., Carrillo, M.C., Thies, B., Phelps, C.H., 2011. The diagnosis of mild cognitive impairment due to Alzheimer's disease: recommendations from the National Institute on Aging-Alzheimer's Association workgroups on diagnostic guidelines for Alzheimer's disease. *Alzheimer's Dement. J. Alzheimer's Assoc.* 7, 270–279. <https://doi.org/10.1016/j.jalz.2011.03.008>
- Ashburner, J., 2007. A fast diffeomorphic image registration algorithm. *NeuroImage* 38, 95–113. <https://doi.org/10.1016/j.neuroimage.2007.07.007>
- Ashburner, J., Friston, K.J., 2005. Unified segmentation. *NeuroImage* 26, 839–851. <https://doi.org/10.1016/j.neuroimage.2005.02.018>
- Ayton, S., Faux, N.G., Bush, A.I., 2015. Ferritin levels in the cerebrospinal fluid predict Alzheimer's disease outcomes and are regulated by APOE. *Nat. Commun.* 6, 6760. <https://doi.org/10.1038/ncomms7760>
- Azam, S., Haque, M.E., Balakrishnan, R., Kim, I.-S., Choi, D.-K., 2021. The ageing brain: molecular and cellular basis of neurodegeneration. *Front. Cell Dev. Biol.* 9, 683459. <https://doi.org/10.3389/fcell.2021.683459>
- Bahri, M.A., Plenevaux, A., Aerts, J., Bastin, C., Becker, G., Mercier, J., Valade, A., Buchanan, T., Mestdagh, N., Ledoux, D., Seret, A., Luxen, A., Salmon, E., 2017. Measuring brain synaptic vesicle protein 2A with positron emission tomography and [¹⁸F]UCB-H. *Alzheimer's Dement. Transl. Res. Clin. Interv.* 3, 481–486. <https://doi.org/10.1016/j.trci.2017.08.004>
- Bartzokis, G., 2011. Alzheimer's disease as homeostatic responses to age-related myelin breakdown. *Neurobiol. Aging* 32, 1341–1371. <https://doi.org/10.1016/j.neurobiolaging.2009.08.007>
- Bastin, C., Bahri, M.A., Meyer, F., Manard, M., Delhay, E., Plenevaux, A., Becker, G., Seret, A., Mella, C., Giacomelli, F., Degueldre, C., Baletau, E., Luxen, A., Salmon, E., 2020. In vivo imaging of synaptic loss in Alzheimer's disease with [¹⁸F]UCB-H positron emission tomography. *Eur. J. Nucl. Med. Mol. Imaging* 47, 390–402. <https://doi.org/10.1007/s00259-019-04461-x>
- Bulk, M., Abdelmoula, W.M., Nabuurs, R.J.A., van der Graaf, L.M., Mulders, C.W.H., Mulder, A.A., Jost, C.R., Koster, A.J., van Buchem, M.A., Natté, R., Dijkstra, J., van der Weerd, L., 2018. Postmortem MRI and histology demonstrate differential iron accumulation and cortical myelin organization in early- and late-onset Alzheimer's disease. *Neurobiol. Aging* 62, 231–242. <https://doi.org/10.1016/j.neurobiolaging.2017.10.017>
- Calabrò, M., Rinaldi, C., Santoro, G., Crisafulli, C., Department of Biomedical and Dental Sciences and Morphofunctional Imaging, University of Messina, Italy, 2021. The biological pathways of Alzheimer's disease: a review. *AIMS Neurosci.* 8, 86–132. <https://doi.org/10.3934/Neuroscience.2021005>
- Callaghan, M.F., Freund, P., Draganski, B., Anderson, E., Cappelletti, M., Chowdhury, R., Diedrichsen, J., FitzGerald, T.H.B., Smittenaar, P., Helms, G., Lutti, A., Weiskopf, N., 2014. Widespread age-related differences in the human brain microstructure revealed by quantitative magnetic resonance imaging. *Neurobiol. Aging* 35, 1862–1872. <https://doi.org/10.1016/j.neurobiolaging.2014.02.008>
- Chen, G., Adleman, N.E., Saad, Z.S., Leibenluft, E., Cox, R.W., 2014. Applications of multivariate modeling to neuroimaging group analysis: a comprehensive alternative to univariate general linear model. *NeuroImage* 99, 571–588. <https://doi.org/10.1016/j.neuroimage.2014.06.027>
- Chen, J.-F., Liu, K., Hu, B., Li, R.R., Xin, W., Chen, H., Wang, F., Chen, L., Li, R.X., Ren, S.Y., Xiao, L., Chan, J.R., Mei, F., 2021. Enhancing myelin renewal reverses cognitive dysfunction in a murine model of Alzheimer's disease. *Neuron* 109 (14), 2292–2307. <https://doi.org/10.1016/j.neuron.2021.05.012>. e5, Epub 2021 Jun 7. PMID: 34102111; PMCID: PMC8298291.
- Chen, M.-K., Mecca, A.P., Naganawa, M., Finnema, S.J., Toyonaga, T., Lin, S., Najafzadeh, S., Ropchan, J., Lu, Y., McDonald, J.W., Michalak, H.R., Nabulsi, N.B., Arnsten, A.F.T., Huang, Y., Carson, R.E., van Dyck, C.H., 2018. Assessing synaptic density in Alzheimer's disease with synaptic vesicle glycoprotein 2A positron emission tomographic imaging. *JAMA Neurol.* 75, 1215. <https://doi.org/10.1001/jamaneurol.2018.1836>
- Dean, D.C., Hurlley, S.A., Kecskemeti, S.R., O'Grady, J.P., Canda, C., Davenport-Sis, N.J., Carlsson, C.M., Zetterberg, H., Blennow, K., Asthana, S., Sager, M.A., Johnson, S.C., Alexander, A.L., Bendlin, B.B., 2017. Association of amyloid pathology with myelin alteration in preclinical Alzheimer's disease. *JAMA Neurol.* 74, 41–49. <https://doi.org/10.1001/jamaneurol.2016.3232>
- DeKosky, S.T., Scheff, S.W., 1990. Synapse loss in frontal cortex biopsies in Alzheimer's disease: correlation with cognitive severity. *Ann. Neurol.* 27, 457–464. <https://doi.org/10.1002/ana.410270502>
- Draganski, B., Ashburner, J., Hutton, C., Kherif, F., Frackowiak, R.S.J., Helms, G., Weiskopf, N., 2011. Regional specificity of MRI contrast parameter changes in normal ageing revealed by voxel-based quantification (VBQ). *NeuroImage* 55, 1423–1434. <https://doi.org/10.1016/j.neuroimage.2011.01.052>
- Dubois, B., Feldman, H.H., Jacova, C., DeKosky, S.T., Barberger-Gateau, P., Cummings, J., Delacourte, A., Galasko, D., Gauthier, S., Jicha, G., Meguro, K., O'Brien, J., Pasquier, F., Robert, P., Rossor, M., Salloway, S., Stern, Y., Visser, P.J., Scheltens, P., 2007. Research criteria for the diagnosis of Alzheimer's disease: revising the NINCDS-ADRDA criteria. *Lancet Neurol.* 6, 734–746. [https://doi.org/10.1016/S1474-4422\(07\)70178-3](https://doi.org/10.1016/S1474-4422(07)70178-3)
- Gonneaud, J., Chételat, G., 2018. Which is to blame for cognitive decline in ageing: amyloid deposition, neurodegeneration or both? *Brain J. Neurol.* 141, 2237–2241. <https://doi.org/10.1093/brain/awy174>
- Gorgolewski, K.J., Auer, T., Calhoun, V.D., Craddock, R.C., Das, S., Duff, E.P., Flandin, G., Ghosh, S.S., Glatard, T., Halchenko, Y.O., Handwerker, D.A., Hanke, M., Keator, D., Li, X., Michael, Z., Maumet, C., Nichols, B.N., Nichols, T.E., Pellman, J., Poline, J.-B., Rokem, A., Schaefer, G., Sochat, V., Triplett, W., Turner, J.A., Varoquaux, G., Poldrack, R.A., 2016. The brain imaging data structure, a format for organizing and describing outputs of neuroimaging experiments. *Sci. Data* 3, 160044. <https://doi.org/10.1038/sdata.2016.44>
- Gulisano, W., Maugeri, D., Baltrons, M.A., Fà, M., Amato, A., Palmeri, A., D'Adamo, L., Grassi, C., Devanand, D.P., Honig, L.S., Puzzo, D., Arancio, O., 2018. Role of amyloid- β and tau proteins in Alzheimer's disease: confuting the amyloid cascade. *J. Alzheimer's Dis.* 64, S611–S631. <https://doi.org/10.3233/JAD-179935>
- Gyger, L., Ramponi, C., Mall, J.F., Swierkosz-Lenart, K., Stoyanov, D., Lutti, A., von Gunten, A., Kherif, F., Draganski, B., 2021. Temporal trajectory of brain tissue property changes induced by electroconvulsive therapy. *NeuroImage* 232, 117895. <https://doi.org/10.1016/j.neuroimage.2021.117895>
- Helms, G., Dechent, P., 2009. Increased SNR and reduced distortions by averaging multiple gradient echo signals in 3D FLASH imaging of the human brain at 3T. *J. Magn. Reson. Imaging JMRI* 29, 198–204. <https://doi.org/10.1002/jmri.21629>
- Jack, C.R., Knopman, D.S., Jagust, W.J., Petersen, R.C., Weiner, M.W., Aisen, P.S., Shaw, L.M., Vemuri, P., Wiste, H.J., Weigand, S.D., Lesnick, T.G., Pankratz, V.S., Donohue, M.C., Trojanowski, J.Q., 2013. Tracking pathophysiological processes in Alzheimer's disease: an updated hypothetical model of dynamic biomarkers. *Lancet Neurol.* 12, 207–216. [https://doi.org/10.1016/S1474-4422\(12\)70291-0](https://doi.org/10.1016/S1474-4422(12)70291-0)
- Jack, C.R., Bennett, D.A., Blennow, K., Carrillo, M.C., Dunn, B., Haeberlein, S.B., Holtzman, D.M., Jagust, W., Jessen, F., Karlawish, J., Liu, E., Molinuevo, J.L., Montine, T., Phelps, C., Rankin, K.P., Rowe, C.C., Scheltens, P., Siemers, E., Snyder, H.M., Sperling, R., Contributors, Elliott, C., Masliah, E., Ryan, L., Silverberg, N., 2018. NIA-AA research framework: toward a biological definition of Alzheimer's disease. *Alzheimer's Dement.* 14, 535–562. <https://doi.org/10.1016/j.jalz.2018.02.018>
- Jeremic, D., Jiménez-Díaz, L., Navarro-López, J.D., 2021. Past, present and future of therapeutic strategies against amyloid- β peptides in Alzheimer's disease: a systematic review. *Ageing Res. Rev.* 72, 101496. <https://doi.org/10.1016/j.arr.2021.101496>

- Kalpouzos, G., Garzón, B., Sitnikov, R., Heiland, C., Salami, A., Persson, J., Bäckman, L., 2017. Higher striatal iron concentration is linked to frontostriatal underactivation and poorer memory in normal aging. *Cereb. Cortex* 27, 3427–3436. <https://doi.org/10.1093/cercor/bhx045>
- Karakuzu, A., Appelhoff, S., Auer, T., Boudreau, M., Feingold, F., Khan, A.R., Lazari, A., Markiewicz, C., Mulder, M., Phillips, C., Salo, T., Stikov, N., Whitaker, K., de Hollander, S., 2022. qMRI-BIDS: an extension to the brain imaging data structure for quantitative magnetic resonance imaging data. *Sci. Data* 9, 517. <https://doi.org/10.1038/s41597-022-01571-4>
- Knudsen, G.M., Ganz, M., Appelhoff, S., Boellaard, R., Bormans, G., Carson, R.E., Catana, C., Doudet, D., Gee, A.D., Greve, D.N., Gunn, R.N., Halldin, C., Herscovitch, P., Huang, H., Keller, S.H., Lammertsma, A.A., Lanzenberger, R., Liow, J.-S., Lohith, T.G., Lubberink, M., Lyoo, C.H., Mann, J.J., Matheson, G.J., Nichols, T.E., Nørgaard, M., Ogden, T., Parsey, R., Pike, V.W., Price, J., Rizzo, G., Rosa-Neto, P., Schain, M., Scott, P.J., Searle, G., Slifstein, M., Suhara, T., Talbot, P.S., Thomas, A., Veronese, M., Wong, D.F., Yaqub, M., Zanderigo, F., Zoghbi, S., Innis, R.B., 2020. Guidelines for the content and format of PET brain data in publications and archives: a consensus paper. *J. Cereb. Blood Flow Metab.* 40, 1576–1585. <https://doi.org/10.1177/0271678X20905433>
- Li, Y., Sethi, S.K., Zhang, C., Miao, Y., Yerramsetty, K.K., Palutla, V.K., Gharabaghi, S., Wang, C., He, N., Cheng, J., Yan, F., Haacke, E.M., 2021. Iron content in deep gray matter as a function of age using quantitative susceptibility mapping: a multi-center study. *Front. Neurosci.* 14. <https://doi.org/10.3389/fnins.2020.607705>
- Lutti, A., Hutton, C., Finsterbusch, J., Helms, G., Weiskopf, N., 2010. Optimization and validation of methods for mapping of the radiofrequency transmit field at 3T. *Magn. Reson. Med.* 64, 229–238. <https://doi.org/10.1002/mrm.22421>
- Mc Donald, J.M., Savva, G.M., Brayne, C., Welzel, A.T., Forster, G., Shankar, G.M., Selkoe, D.J., Ince, P.G., Walsh, D.M., 2010. The presence of sodium dodecyl sulphate-stable A β dimers is strongly associated with Alzheimer-type dementia. *Brain* 133, 1328–1341. <https://doi.org/10.1093/brain/awq065>
- Mcfarquhar, M., Williams, S., Mckie, S., Emsley, R., Suckling, J., Elliott, R., 2016. Multivariate and repeated measures (MRM): a new toolbox for dependent and multimodal group-level neuroimaging data. *NeuroImage* 132, 373–389. <https://doi.org/10.1016/j.neuroimage.2016.02.053>
- McKhann, G.M., Knopman, D.S., Chertkow, H., Hyman, B.T., Jack, C.R., Kawas, C.H., Klunk, W.E., Koroshetz, W.J., Manly, J.J., Mayeux, R., Mohs, R.C., Morris, J.C., Rossor, M.N., Scheltens, P., Carrillo, M.C., Thies, B., Weintraub, S., Phelps, C.H., 2011. The diagnosis of dementia due to Alzheimer's disease: recommendations from the National Institute on Aging-Alzheimer's Association workgroups on diagnostic guidelines for Alzheimer's disease. *Alzheimer's Dement.* 7, 263–269. <https://doi.org/10.1016/j.jalz.2011.03.005>
- Munsch, F., Varma, G., Taso, M., Girard, O., Guidon, A., Duhamel, G., Alsop, D.C., 2021. Characterization of the cortical myeloarchitecture with inhomogeneous magnetization transfer imaging (ihMT). *NeuroImage* 225, 117442. <https://doi.org/10.1016/j.neuroimage.2020.117442>
- Peng, Y., Chang, X., Lang, M., 2021. Iron homeostasis disorder and Alzheimer's disease. *Int. J. Mol. Sci.* 22, 12442. <https://doi.org/10.3390/ijms22212442>
- Peters, A., 2002. The effects of normal aging on myelin and nerve fibers: a review. *J. Neurocytol.* 31 (8–9), 581–593. <https://doi.org/10.1023/a:1025731309829>. PMID: 14501200.
- Preibisch, C., Deichmann, R., 2009. Influence of RF spoiling on the stability and accuracy of T1 mapping based on spoiled FLASH with varying flip angles. *Magn. Reson. Med.* 61, 125–135. <https://doi.org/10.1002/mrm.21776>
- Scheff, S.W., Price, D.A., Schmitt, F.A., Mufson, E.J., 2006. Hippocampal synaptic loss in early Alzheimer's disease and mild cognitive impairment. *Neurobiol. Aging* 27, 1372–1384. <https://doi.org/10.1016/j.neurobiolaging.2005.09.012>
- Spillantini, M.G., Goedert, M., 2013. Tau pathology and neurodegeneration. *Lancet Neurol.* 12, 609–622. [https://doi.org/10.1016/S1474-4422\(13\)70090-5](https://doi.org/10.1016/S1474-4422(13)70090-5)
- Steiger, T.K., Weiskopf, N., Bunzeck, N., 2016. Iron level and myelin content in the ventral striatum predict memory performance in the aging brain. *J. Neurosci.* 36, 3552–3558. <https://doi.org/10.1523/JNEUROSCI.3617-15.2016>
- Su, L., Blamire, M., Watson, A., He, R., Aribisala, J., B., T. O128;TMBrien, J., 2016. Cortical and subcortical changes in Alzheimer's disease: a longitudinal and quantitative MRI study. *Curr. Alzheimer Res.* 13, 534–544.
- Tabachnick, B.G., Fidell, L.S., 2007. *Using Multivariate Statistics*, 5th ed. Pearson/Allyn and Bacon, Boston.
- Tabelow, K., 2019. hMRI—a toolbox for quantitative MRI in neuroscience and clinical research. *NeuroImage* 194, 191–210. <https://doi.org/10.1016/j.neuroimage.2019.01.029>
- Tan, C.-C., Yu, J.-T., Tan, L., 2014. Biomarkers for preclinical Alzheimer's disease. *J. Alzheimer's Dis. JAD* 42, 1051–1069. <https://doi.org/10.3233/JAD-140843>
- Tan, C.-C., L.T., Yu, J.T., 2014. Biomarkers for preclinical Alzheimer's disease. *J. Alzheimer's Dis. JAD*.
- Taubert, M., Roggenhofer, E., Melie-Garcia, L., Muller, S., Lehmann, N., Preisig, M., Vollenweider, P., Marques-Vidal, P., Lutti, A., Kherif, F., Draganski, B., 2020. Converging patterns of aging-associated brain volume loss and tissue microstructure differences. *Neurobiol. Aging* 88, 108–118. <https://doi.org/10.1016/j.neurobiolaging.2020.01.006>
- Terry, R.D., Masliah, E., Salmon, D.P., Butters, N., DeTeresa, R., Hill, R., Hansen, L.A., Katzman, R., 1991. Physical basis of cognitive alterations in Alzheimer's disease: synapse loss is the major correlate of cognitive impairment. *Ann. Neurol.* 30, 572–580. <https://doi.org/10.1002/ana.410300410>
- Thomas, B.A., Cuplov, V., Bousse, A., Mendes, A., Thielemans, K., Hutton, B.F., Erlandsson, K., 2016. PETPVC: a toolbox for performing partial volume correction techniques in positron emission tomography. *Phys. Med. Biol.* 61, 7975–7993. <https://doi.org/10.1088/0031-9155/61/22/7975>
- Timmler, S., Simons, M., 2019. Grey matter myelination. *Glia* 67, 2063–2070. <https://doi.org/10.1002/glia.23614>
- van Duijn, S., Bulik, M., van Duinen, S.G., Nabuurs, R.J.A., van Buchem, M.A., van der Weerd, L., Natté, R., 2017. Cortical iron reflects severity of Alzheimer's disease. *J. Alzheimer's Dis.* 60 (4), 1533–1545. <https://doi.org/10.3233/JAD-161143>. PMID: 29081415; PMCID: PMC5676973.
- Varma, G., Munsch, F., Burns, B., Duhamel, G., Girard, O.M., Guidon, A., Lebel, R.M., Alsop, D.C., 2020. Three-dimensional inhomogeneous magnetization transfer with rapid gradient-echo (3D ihMTRAGE) imaging. *Magn. Reson. Med.* 84, 2964–2980. <https://doi.org/10.1002/mrm.28324>
- Villemagne, V.L., Pike, K.E., Chételat, G., Ellis, K.A., Mulligan, R.S., Bourgeat, P., Ackermann, U., Jones, G., Szoeke, C., Salvado, O., Martins, R., O'Keefe, G., Mathis, C.A., Klunk, W.E., Ames, D., Masters, C.L., Rowe, C.C., 2011. Longitudinal assessment of A β and cognition in aging and Alzheimer's disease. *Ann. Neurol.* 69, 181–192. <https://doi.org/10.1002/ana.22248>
- Wang, S.-S., Zhang, Z., Zhu, T.-B., Chu, S.-F., He, W.-B., Chen, N.-H., 2018. Myelin injury in the central nervous system and Alzheimer's disease. *Brain Res. Bull.* 140, 162–168. <https://doi.org/10.1016/j.brainresbull.2018.05.003>
- Weiskopf, N., Callaghan, M.F., Josephs, O., Lutti, A., Mohammadi, S., 2014. Estimating the apparent transverse relaxation time (R2*) from images with different contrasts (ESTATICS) reduces motion artifacts. *Front. Neurosci.* 8, 27. <https://doi.org/10.3389/fnins.2014.00278>
- Weiskopf, N., Suckling, J., Williams, G., Correia, M.M., Inkster, B., Tait, R., Ooi, C., Bullmore, E.T., Lutti, A., 2013. Quantitative multi-parameter mapping of R1, PD*, MT, and R2* at 3T: a multi-center validation. *Front. Neurosci.* 7, 95. <https://doi.org/10.3389/fnins.2013.00095>
- Wirth, M., Bejanin, A., La Joie, R., Arenaza-Urquijo, E.M., Gonneaud, J., Landeau, B., Perrotin, A., Mézenge, F., de La Sayette, V., Desgranges, B., Chételat, G., 2018. Regional patterns of gray matter volume, hypometabolism, and beta-amyloid in groups at risk of Alzheimer's disease. *Neurobiol. Aging* 63, 140–151. <https://doi.org/10.1016/j.neurobiolaging.2017.10.023>
- Yin, X., Qian, W., Qiu, Y., Zhao, C., Zhou, Z., Bao, J., 2021. The role of amyloid-beta and tau in the early pathogenesis of Alzheimer's disease. *Med. Sci. Monit. Int. Med. J. Exp. Clin. Res.* 27, e933084–1–e933084-7. <https://doi.org/10.12659/MSM.933084>
- Zecca, L., Youdim, M.B.H., Riederer, P., Connor, J.R., Crichton, R.R., 2004. Iron, brain ageing and neurodegenerative disorders. *Nat. Rev. Neurosci.* 5, 863–873. <https://doi.org/10.1038/nrn1537>
- Zeineh, M.M., Chen, Y., Kitzler, H.H., Hammond, R., Vogel, H., Rutt, B.K., 2015. Activated iron-containing microglia in the human hippocampus identified by magnetic resonance imaging in Alzheimer's disease. *Neurobiol. Aging* 36, 2483–2500. <https://doi.org/10.1016/j.neurobiolaging.2015.05.022>