

## Mild clinical presentation in *KLHL40*-related nemaline myopathy (NEM 8)

Andreea M. Seferian<sup>a,\*</sup>, Edoardo Malfatti<sup>b,c,d</sup>, Caroline Bosson<sup>e</sup>, Laurent Pelletier<sup>e</sup>,  
Jessica Taytard<sup>f</sup>, Veronique Forin<sup>g</sup>, Teresa Gidaro<sup>a</sup>, Elena Gargaun<sup>a</sup>, Pierre Carlier<sup>h</sup>,  
Julien Fauré<sup>e</sup>, Norma B. Romero<sup>b,c,d</sup>, John Rendu<sup>e</sup>, Laurent Servais<sup>a,\*</sup>

<sup>a</sup> I-Motion – Research Center for Pediatric Neuromuscular Diseases, Armand Trousseau Hospital, Paris, France

<sup>b</sup> Sorbonne Universities, UPMC Univ Paris 06, INSERM UMRS974, CNRS FRE3617, Center for Research in Myology, GHU La Pitié-Salpêtrière, Paris, France

<sup>c</sup> Unit of Neuromuscular Morphology, Institute of Myology, GHU La Pitié-Salpêtrière, Paris, France

<sup>d</sup> Reference center for Neuromuscular Pathologies for Eastern Paris, Institute of Myology, AP-HP, GHU La Pitié-Salpêtrière, Paris, France

<sup>e</sup> Department of Biochemistry, Molecular Biochemistry and Genetics, Toxicology and Pharmacology, Grenoble Alpes University, GIN Institute of Neurosciences, Grenoble, France

<sup>f</sup> Pediatric Pulmonology Department, AP-HP, Armand Trousseau Hospital, Université Pierre et Marie Curie-Paris6, Inserm U938, Paris, France

<sup>g</sup> Pediatric Rehabilitation Department, AP-HP, Armand Trousseau Hospital, Paris, France

<sup>h</sup> NMR Laboratory, Institute of Myology, AIM & CEA, Paris, France

Received 12 April 2016; received in revised form 1 July 2016; accepted 25 July 2016

### Abstract

Nemaline myopathies are clinically and genetically heterogeneous muscle diseases characterized by the presence of nemaline bodies (rods) in muscle fibers. Mutations in the *KLHL40* (kelch-like family member 40) gene (NEM 8) are common cause of severe/lethal nemaline myopathy. We report an 8-year-old girl born to consanguineous Moroccan parents, who presented with hypotonia and poor sucking at birth, delayed motor development, and further mild difficulties in walking and fatigability. A muscle biopsy revealed the presence of nemaline bodies. *KLHL40* gene Sanger sequencing disclosed a never before reported pathogenic homozygous mutation which resulted in absent *KLHL40* protein expression in the muscle. This further expands the phenotypical spectrum of *KLHL40* related nemaline myopathy.

© 2016 Elsevier B.V. All rights reserved.

**Keywords:** Nemaline myopathy; *KLHL40*

### 1. Introduction

Nemaline myopathy is a rare congenital muscle disorder associating hypotonia, muscle weakness, and often skeletal deformities with the presence of nemaline bodies (rods) in muscle fibers [1]. This disorder has a marked clinical variability, ranging from neonatal lethal to mild non-progressive forms with onset in childhood and adulthood. Nemaline myopathy has been classified into six clinical categories according to the severity of the disease, the age of onset and the pattern of muscle weakness [2].

To date, eleven genes have been identified for nemaline myopathy:  $\alpha$ -skeletal actin (*ACTA1*, MIM#161800) [3], muscle specific cofilin (*CFL2*, MIM#610687) [4], nebulin (*NEB*, MIM#256030) [5], slow troponin T (*TNNT1*, MIM#605355) [6],  $\beta$ -tropomyosin (*TPM2*, MIM#609285) [7], slow  $\alpha$ -tropomyosine (*TPM3*, MIM#609284) [8], kelch-repeat and BTB-[POZ]-domain containing 13 (*KBTBD13*, MIM#609273) [9] and kelch-like family member 40 (*KLHL40*, MIM#615340) [10] and member 41 (*KLHL41*, MIM#607701) [11], leiomodlin 3 (*LMOD3*, MIM#616112) [12] and very recently myosin XVIIIIB (*MYO18B*) [13].

Mutations in the *KLHL40* gene (NEM 8) have been associated with severe/lethal nemaline myopathy [10]. *KLHL40* belongs to the superfamily of kelch-repeat-containing proteins [14] and is crucial for myogenesis through regulation of E2F1-DP1 [15] and for skeletal muscle maintenance, binding to *NEB* and *LMOD3*.

Almost all (96%) of 32 affected individuals described in the seminal paper by Ravenscroft et al. had acute respiratory failure

\* Corresponding author. I-Motion – Plateforme d'Essais Cliniques Pédiatriques, Hôpital Armand Trousseau, Bâtiment Lemarié, Porte 20, 2ème étage 26 Avenue du Dr Arnold Netter, 75012 Paris, France. Fax: +33 01 44 73 65 83.

E-mail addresses: [a.seferian@institut-myologie.org](mailto:a.seferian@institut-myologie.org) (A.M. Seferian), [l.servais@institut-myologie.org](mailto:l.servais@institut-myologie.org) (L. Servais).

and swallowing problems. Fetal akinesia, hypokinesia and contractures were present at birth in more than three quarters of the cases. The average age at death was 5 months ( $n = 14$ ) [10]. Later on, Kawase et al. described a *KLHL40* mutated patient with congenital locked-in state, who died at 4 years [16]. More recently, mutations in *KLHL40* have been described in a 9-year-old female with severe nemaline myopathy patient and myastenic features, who surprisingly responded to acetylcholinesterase inhibitors [17].

Here we describe a mild nemaline myopathy case presenting a novel *KLHL40* homozygous mutation.

## 2. Case report

We present the case of an 8-year-old girl, third born to Moroccan consanguineous (the parents were first degree cousins) parents with no familial history for neuromuscular conditions. Of note, congenital cataract was found in one of her two older sisters. Pregnancy was uneventful and she was born at 39 gestational weeks with a weight of 3200 grams (25th percentile), a length of 50 cm (50th percentile) and a cranial circumference of 39 cm (97th percentile). At three days of age she was admitted in a neonatal unit due to axial hypotonia and poor sucking. She was on nasogastric feeding until the 15th day, after which she was released on oral nutrition. Her evolution slowly improved. At 7 months, hypomimia and equinus deformity of the foot were noticed. The patient was able to support her head at 6 months. Walking was achieved at around 20 months.

At 3 years, she was able to run and ride a bike but had difficulties climbing the stairs. She had a waddling gait, deficit of the orbicularis oculi and drooling.

At five years, she had a good function of upper and lower limbs but all the activities were performed very slowly. The neck flexors and extensors were weak. At six years and a half, the Gowers sign was negative. The neck extensors were stronger

than the flexors and inversely the knee extensors weaker than the flexors. From the respiratory point of view, multiple ear infections led to a mild hearing loss in the left ear. At 7 years, the patient was complaining a lot about tiredness and she was only able to walk for 10 minutes. She was using a manual wheel chair for long distances. She had predominant axial weakness. Coughing was rather inefficient and the sniff nasal inspiratory pressure was low.

Last seen at 8 years and 2 months, she weighed 20 kg (5th percentile), measured 129 cm (50th percentile), and was of normal intelligence (no formal IQ test was performed) (Fig. 1). She walked 599 meters at the 6-minute walking test. She was able to climb some steps without the rail. The Gowers sign was negative. She had been under Tyrosine treatment 500 mg b.i.d. for one year and a half, with mild and non-objective improvement; her mother found that she was doing “slightly better” with the treatment. A complete muscular testing was performed using the Medical Research Council 6-point score (MRC). Flexors and extensor of the hip, knee and foot, abductors and adductors of the hip on both sides were graded all at 4, with the exception of the right knee extensor (graded 5) and the hip adductors (graded 3) on both sides. The right upper limb strength was slightly higher for the elbow flexors, finger and wrist flexors and extensors (graded 5) compared to the left side (graded 4). The neck extensors were graded 3 compared to the flexors (graded 2).

During the first months of life, an intensive research of inborn errors of metabolism was performed (serum amino acid chromatography, carnitine, acyl-carnitine, lactic acid, vacuolated peripheral blood lymphocytes, CDG syndrome, urinary amino acid and organic acid chromatography) and no specific abnormality was detected. The cerebral neonatal MRI showed T2 hyper intensity of the periventricular white matter with nonspecific high diffusion. The karyotype was XY and methylation analysis by Southern blotting for Prader Willi



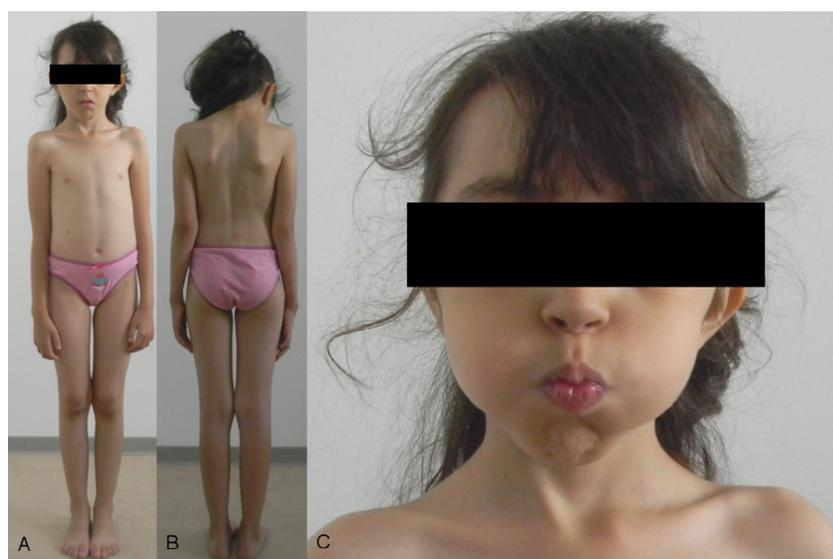

Fig. 1. Clinical presentation at 8 years: slender phenotype, hypomimia (A), scapular winging (B), facial weakness (C).

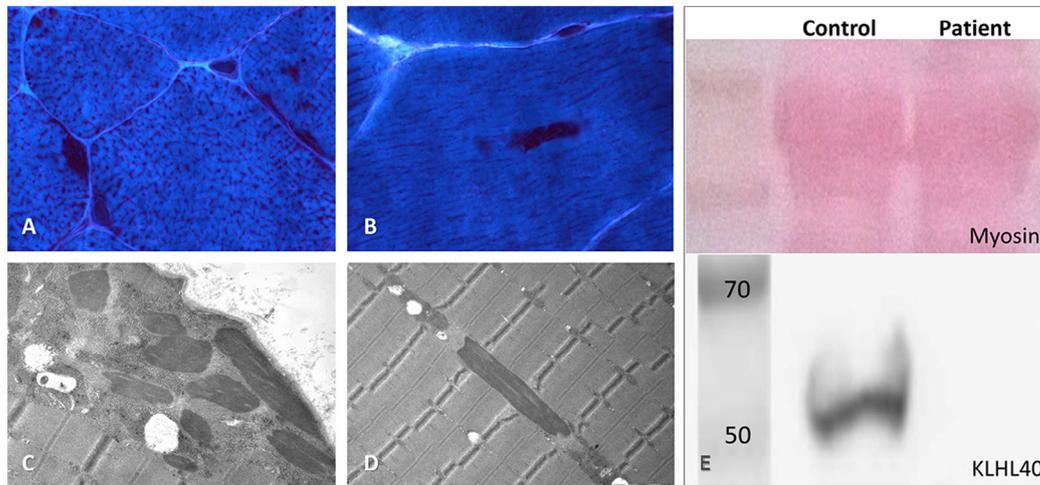

Fig. 2. Muscle biopsy from biceps brachii showing rod clusters (nemaline bodies) in the sub sarcolemmal region on trichrome Gomori (A); scarce rods in the center of the muscular fiber on trichrome Gomori (B); electronic microscopy confirmed the presence of nemaline bodies in the sub sarcolemmal region (C–D). Western blot performed on skeletal muscle protein extracts by routine methods using the anti-KLHL40 (KBTBD5) form Sigma. A 69–53 KDa band corresponding to KLHL40 in protein extracts from an age-matched control was revealed, while no signal was detectable in the patient's biopsy. Myosin heavy chain was used as a loading control (E).

syndrome and CTG sequence repeats analysis in *DMPK* gene by PCR and TP-PCR on the two strands for Steinert myotonic dystrophy were negative. The whole body 3T MRI was performed at the age of 9. It showed no particular changes of the muscles. The T2 cartography of the muscular tissue of the thighs and calves showed normal values.

A deltoid muscle biopsy performed at 3 years of age showed the presence of clusters of elongated protein inclusions found both in cytoplasmic and subsarcolemmal areas of around 30% of fibers, staining red with the Gomori thricrome (Fig. 2A,B). The inclusions corresponded to nemaline bodies. Ultrastructural analysis confirmed the presence of nemaline bodies presenting the typical Z-disk electron density and net like organization. (Fig. 2C,D).

Nemaline myopathy gene panel Sanger sequencing of *ACTA1*, *TPM2*, *TPM3*, *CFL2*, *TNNT1*, *KBTBD13*, *KLHL40*, *KLHL41* and *LMOD3* revealed a homozygous *KLHL40* gene c.1498C>T missense mutation leading to a p.Arg500Cys change at the protein level. The mutation was found only one time in the DIVAS database at an heterozygous level [18]. As the North African population was underrepresented in genetics databases, we screened an Arabic cohort present in the laboratory (100 individuals). The c.1498C>T transition was not found.

The p.Arg500Cys occurs in a conserved domain in the fourth Kelch Repeat (Fig. 3E) and is predicted to be deleterious according to prediction software (Polyphen,SIFT, CADD, Fathmm, PROVEAN) [19].

Based on KLHL40 PDB structure 4ASC, the Arg500 residue interacted with the Glu 528 inside a beta sheet by ionic interaction (Fig. 3B). The foldX software predicts an important variation of free energy [20].

The segregation was confirmed in both parents who carried the c.1498C>T at heterozygous state. One sister was a heterozygous carrier of the mutation. (Fig. 3A,C).

Western blot analysis performed using a rabbit polyclonal KLHL40 (KBTBD5) antibody from sigma (HPA024463) on protein extracted from skeletal muscle revealed absence of KLHL40 protein (Fig. 2E). RT-PCR analysis revealed that KLHL40 transcript was found overexpressed in the patient biopsy compared to a same age control biopsy (Fig. 3D).

### 3. Discussion

We report the case of an 8-year-old girl with *KLHL40* gene-related nemaline myopathy, carrying a new mutation, c.1498C>T. Her clinical phenotype is milder compared to those described in the literature.

Nemaline myopathy related to *KLHL40* varies very much in severity from neonatal death to very rare cases of survival into adolescence.

The most frequent mutation in patients with *KLHL40* NEM, c.1582G>A has been found in Japanese, Kurdish and Turkish persons. Ravenscroft et al. showed that c.1582G>A mutation suggests a milder phenotype compared to the cases where this mutation is absent. However, regardless of the genotype, the severity of the disease differs greatly, from death at 20 days to survival at adolescence. One explication could be given by modifying factors [10].

The screening of 129 probands with a milder NEM phenotype did not identify any *KLHL40* mutation, confirming that the mutations found by Ravenscroft et al. are probably restricted to severe cases [10].

Regarding the present mutation, it is noteworthy that it leads to increased transcript, but resulted to absent protein on the western blot. An explication could reside in a deep restructuring of the protein that expresses a new epitope not recognized by the antibody used in the Western blot. Another possibility is that the protein is either not produced, or it is rapidly degraded. We could assume that other proteins might

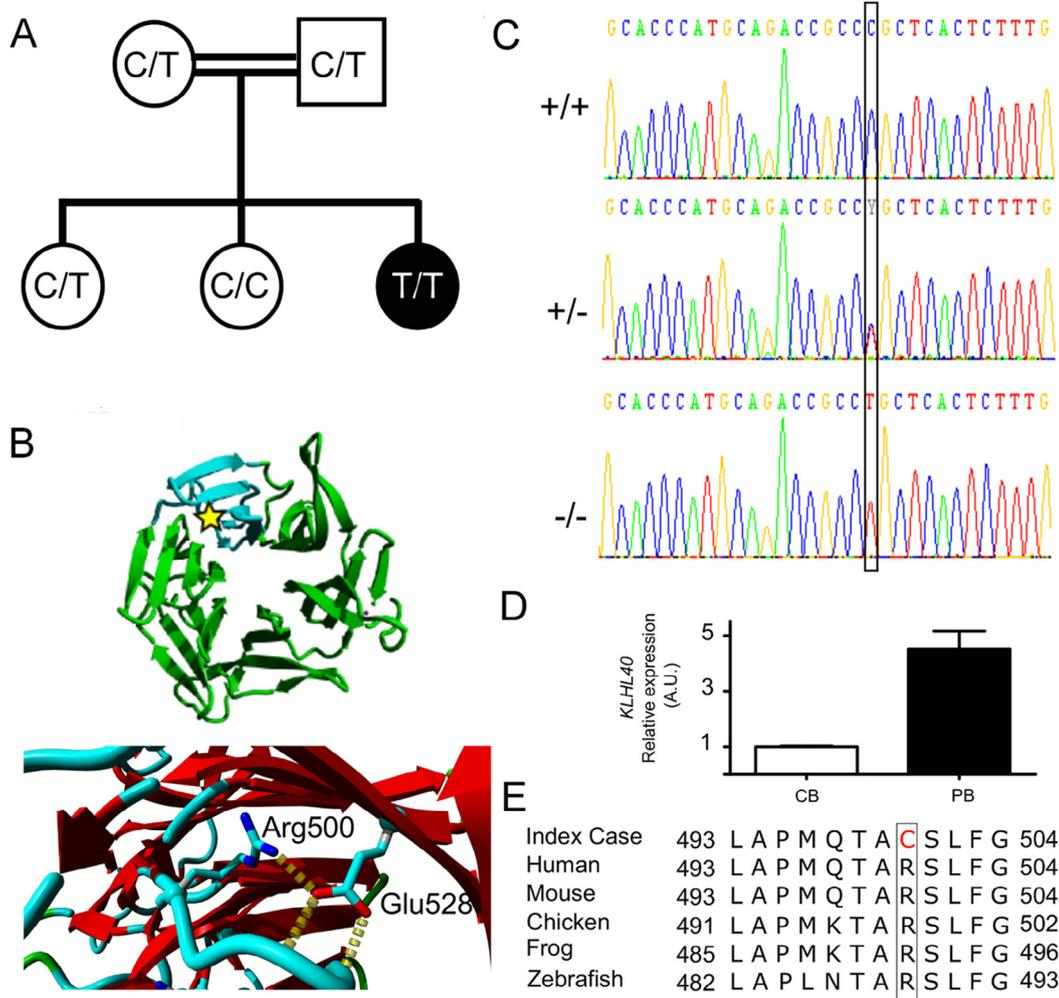

Fig. 3. (A) Pedigree of the proband's family and homozygous for the missense mutation (T/T). Unaffected parents and one sibling were both carriers (C/T) and one sibling wasn't bearer of the mutation (C/C); (B, upper part) Structural modeling of the p.Arg500Cys mutation. The crystal structures of the B Kelch domain of KLHL40. The fourth Kelch repeat is in blue. The mutation location is represented by a yellow star. (B, lower part) Focus of the Arg500 residue. The Arginine 500 (Arg500) interacts with the Glutamine 528. Hydrogen bonds are represented in yellow dotted lines; (C) Sequence chromatographs of KLHL40 fourth exon of the different family genotype. The mutation location is framed. +/+ means homozygous for the C (or reference nucleotide), +/- means heterozygous for the mutation (T) and -/- homozygous for the mutation; (D) Quantitative expression of the KLHL40 transcript extracted from muscle biopsy. CB is a control biopsy from a control patient and PB the patient biopsy. In PB, KLHL40 is overexpressed compared to CB KLHL40 expression; (E) Alignment of the corresponding region of KLHL40 containing the index case's mutation. The Arginine 500 is conserved between various species.

possibly take over KLHL40 function to compensate for its loss but this is yet to be determined. Indeed, complete absence of the protein is otherwise difficult to conciliate with the milder phenotype.

At the current time, there are insufficient MRI data to comment upon whether *KLHL40* mutations give rise to specific patterns of muscle involvement, as for *ACTA1* (proximal leg involvement) or *NEB* (predominant distal leg atrophy) [21].

A limitation of the present report is that it concerns a single case. However, *KLHL40* is a recognized cause of nemaline myopathy and other nemaline-myopathy genes have been ruled out. The mutation is predicted to be pathogenic, as it is absent from the healthy population. Finally, western blot analysis revealed the absence of KLHL40 protein expression supporting the pathogenicity of c.1498C>T.

A recent report [17] demonstrated the dramatic effect of pyridostigmine in a patient with *KLHL40* severe phenotype. Pyridostigmine or other neuromuscular junction-acting molecules were not tried in the present case for several reasons: the clinical features of our patient (myopathic facies with no ophthalmoplegia and lack of variability of muscular signs) did not determine us to start an anticholinergic treatment; another reason was that our patient was already on Tyrosine and we tried to avoid multiple therapy in order to assess Tyrosine efficacy. It is likely that other missense mutations in the *KLHL40* will be associated with such milder phenotype in the coming years. Phenotype–genotype relation is important to be recognized, not only to avoid misleading diagnosis, but also to adequately inform the parents at the time of diagnosis, or in case of prenatal counseling.

## Acknowledgments

The authors would like to thank G Brochier, A Madelaine, M Beuvin and E Lacène from 'Risler Laboratory (GHU La Pitié-Salpêtrière) for the electronic microscopy and Western blot studies respectively, P. Ray for the Arabic control cohort, and S. Gilibert for the muscular evaluation.

## References

- [1] North KN, Laing NG, Wallgren-Pettersson C. Nemaline myopathy: current concepts. The ENMC International Consortium and Nemaline Myopathy. *J Med Genet* 1997;34:705–13.
- [2] Wallgren-Pettersson C, Laing NG. Report of the 70th ENMC International Workshop: nemaline myopathy, 11–13 June 1999, Naarden, The Netherlands. *Neuromuscul Disord* 2000;10:299–306.
- [3] Nowak KJ, Wattanasirichaigoon D, Goebel HH, et al. Mutations in the skeletal muscle alpha-actin gene in patients with actin myopathy and nemaline myopathy. *Nat Genet* 1999;23:208–12.
- [4] Agrawal PB, Greenleaf RS, Tomczak KK, et al. Nemaline myopathy with minicores caused by mutation of the CFL2 gene encoding the skeletal muscle actin-binding protein, cofilin-2. *Am J Hum Genet* 2007;80:162–7.
- [5] Lehtokari VL, Pelin K, Sandbacka M, et al. Identification of 45 novel mutations in the nebulin gene associated with autosomal recessive nemaline myopathy. *Hum Mutat* 2006;27:946–56.
- [6] Johnston JJ, Kelley RI, Crawford TO, et al. A novel nemaline myopathy in the Amish caused by a mutation in troponin T1. *Am J Hum Genet* 2000;67:814–21.
- [7] Donner K, Ollikainen M, Ridanpaa M, et al. Mutations in the beta-tropomyosin (TPM2) gene – a rare cause of nemaline myopathy. *Neuromuscul Disord* 2002;12:151–8.
- [8] Laing NG, Wilton SD, Akkari PA, et al. A mutation in the alpha tropomyosin gene TPM3 associated with autosomal dominant nemaline myopathy NEM1. *Nat Genet* 1995;10:249.
- [9] Sambuughin N, Swietnicki W, Techtman S, et al. KBTBD13 interacts with Cullin 3 to form a functional ubiquitin ligase. *Biochem Biophys Res Commun* 2012;421:743–9.
- [10] Ravenscroft G, Miyatake S, Lehtokari VL, et al. Mutations in KLHL40 are a frequent cause of severe autosomal-recessive nemaline myopathy. *Am J Hum Genet* 2013;93:6–18.
- [11] Gupta VA, Ravenscroft G, Shaheen R, et al. Identification of KLHL41 Mutations Implicates BTB-Kelch-Mediated Ubiquitination as an Alternate Pathway to Myofibrillar Disruption in Nemaline Myopathy. *Am J Hum Genet* 2013;93:1108–17.
- [12] Yuen M, Sandaradura SA, Dowling JJ, et al. Leiomodlin-3 dysfunction results in thin filament disorganization and nemaline myopathy. *J Clin Invest* 2015;125:456–7.
- [13] Malfatti E, Bohm J, Lacene E, Romero N, Laporte J. A premature stop codon in MYO18B is associated with severe nemaline myopathy with cardiomyopathy. *Neuromuscul Disord* 2015;25:S186.
- [14] Prag S, Adams JC. Molecular phylogeny of the kelch-repeat superfamily reveals an expansion of BTB/kelch proteins in animals. *BMC Bioinformatics* 2003;4:42.
- [15] Gong W, Gohla RM, Bowlin KM, Koyano-Nakagawa N, Garry DJ, Shi X. Kelch repeat and BTB domain containing protein 5 (Kbtbd5) regulates skeletal muscle myogenesis through the E2F1-DP1 complex. *J Biol Chem* 2015;290:15350–61.
- [16] Kawase K, Nishino I, Sugimoto M, et al. Nemaline myopathy with KLHL40 mutation presenting as congenital totally locked-in state. *Brain Dev* 2015;37:887–90.
- [17] Natera-de Benito D, Nascimento A, Abicht A, et al. KLHL40-related nemaline myopathy with a sustained, positive response to treatment with acetylcholinesterase inhibitors. *J Neurol* 2016;263:517–23.
- [18] Cheng WY, Hakenberg J, Li SD, Chen R. DIVAS: a centralized genetic variant repository representing 150 000 individuals from multiple disease cohorts. *Bioinformatics* 2016;32:151–3.
- [19] Li MX, Gui HS, Kwan JS, Bao SY, Sham PC. A comprehensive framework for prioritizing variants in exome sequencing studies of Mendelian diseases. *Nucleic Acids Res* 2012;40:e53.
- [20] Van Durme J, Delgado J, Stricher F, Serrano L, Schymkowitz J, Rousseau F. A graphical interface for the FoldX forcefield. *Bioinformatics* 2011;27:1711–12.
- [21] Jungbluth H, Sewry CA, Counsell S, et al. Magnetic resonance imaging of muscle in nemaline myopathy. *Neuromuscul Disord* 2004;14:779–84.