

# EAE GUIDELINES

# Stress echocardiography expert consensus statement

# European Association of Echocardiography (EAE) (a registered branch of the ESC)

# Rosa Sicari<sup>1</sup>\*, Petros Nihoyannopoulos<sup>2</sup>, Arturo Evangelista<sup>3</sup>, Jaroslav Kasprzak<sup>4</sup>, Patrizio Lancellotti<sup>5</sup>, Don Poldermans<sup>6</sup>, Jen-Uwe Voigt<sup>7</sup>, and Jose Luis Zamorano<sup>8</sup> on behalf of the European Association of Echocardiography

<sup>1</sup>Institute of Clinical Physiology, Via G. Moruzzi, 1, 56124 Pisa, Italy; <sup>2</sup>Hammersmith Hospital, NHLI, Imperial College London, UK; <sup>3</sup>Hospital Vall d'Hebron, Barcelona, Spain; <sup>4</sup>Department of Cardiology, Medical University of Lodz, Lodz, Poland; <sup>5</sup>Department of Cardiology, University Hospital Sart Tilman, Liège, Belgium; <sup>6</sup>Erasmus Medical Center, Rotterdam, The Netherlands; <sup>7</sup>Instituto Cardiovascular, Catholic University, Leuven, Belgium; and <sup>8</sup>Hospital Clínico San Carlos, Madrid, Spain

Received 11 May 2008; accepted after revision 11 May 2008

KEYWORDS

Stress echocardiography

Stress echocardiography is the combination of 2D echocardiography with a physical, pharmacological or electrical stress. The diagnostic end point for the detection of myocardial ischemia is the induction of a transient worsening in regional function during stress. Stress echocardiography provides similar diagnostic and prognostic accuracy as radionuclide stress perfusion imaging, but at a substantially lower cost, without environmental impact, and with no biohazards for the patient and the physician. Among different stresses of comparable diagnostic and prognostic accuracy, semisupine exercise is the most used, dobutamine the best test for viability, and dipyridamole the safest and simplest pharmacological stress and the most suitable for combined wall motion coronary flow reserve assessment. The additional clinical benefit of myocardial perfusion contrast echocardiography and myocardial velocity imaging has been inconsistent to date, whereas the potential of adding - coronary flow reserve evaluation of left anterior descending coronary artery by transthoracic Doppler echocardiography adds another potentially important dimension to stress echocardiography. New emerging fields of application taking advantage from the versatility of the technique are Doppler stress echo in valvular heart disease and in dilated cardiomyopathy. In spite of its dependence upon operator's training, stress echocardiography is today the best (most cost-effective and risk-effective) possible imaging choice to achieve the still elusive target of sustainable cardiac imaging in the field of noninvasive diagnosis of coronary artery disease.

# Stress echo: a historical and socio-economic perspective

In 1935, Tennant and Wiggers<sup>1</sup> demonstrated that coronary occlusion immediately resulted in instantaneous abnormality of wall motion. Experimental studies conducted some 40 years later on the canine model with ultrasonic crystals and two-dimensional (2D) echocardiography proved that during acute ischaemia<sup>2</sup> and infarction,<sup>3</sup> reductions in regional flow are closely mirrored by reductions in contractile functions, and set the stage for the clinical use of ultrasonic methods in ischaemic heart disease.

Initial reports describing echocardiographic changes during ischaemia dealt with the use of M-mode techniques in exercise-induced<sup>4</sup> and vasospastic, variant angina.<sup>5</sup> These studies recognized for the first time that transient dyssynergy was an early, sensitive, specific marker of transient ischaemia, clearly more accurate than ECG changes and pain. The clinical impact of the technique became more obvious in the mid-80s with the combination of 2D echocardiography with pharmacological stress, represented by dipyridamole<sup>6</sup> or dobutamine<sup>7</sup>—both much less technically demanding than treadmill exercise commonly used in the USA.<sup>8</sup>

<sup>\*</sup> Corresponding author. Tel: +39 0503152397; fax: +39 0503152374. *E-mail address:* rosas@ifc.cnr.it

Published on behalf of the European Society of Cardiology. All rights reserved.  $\bigcirc$  The Author 2008. For permissions please email: journals.permissions@oxfordjournals.org.

Stress echocardiography has evolved in Europe in a significantly different fashion from the USA. Pharmacological stress echo has been widely accepted in clinical practice. which has enabled us to collect a tremendous amount of data from large scale, multicentre, effectiveness studies, allowing to establish the safety and prognostic value of stress echo in thousands of patients studied under 'real world conditions'.<sup>9,10</sup> In European clinical practice, stress echo has been embedded in the legal and cultural framework of the existing European laws and medical imaging referral guidelines. The use of radiation for medical examinations and tests is the greatest man-made source of radiation exposure.<sup>11</sup> Small individual risks of each test performed with ionizing radiation multiplied by a billion examinations become significant population risks. For this reason, in Europe, both the law<sup>11</sup> and the referral guidelines for medical imaging<sup>12</sup> recommend a justified, optimized, and responsible use of testing with ionizing radiation. The Euratom Directive 97/43 establishes that the indication and execution of diagnostic procedures with ionizing radiation should follow three basic principles: the justification principle (article 3: 'if an exposure cannot be justified, it should be prohibited'); the optimization principle (article 4: according to the ALARA principle, 'all doses due to medical exposures must be kept As Low As Reasonably Achievable'), and the responsibility principle (article 5: 'both the prescriber and the practitioner are responsible for the justification of the test exposing the patient to ionising radiation'). European Commission referral guidelines were released in 2001 in application of the Euratom Directive and explicitly state that a non-ionizing technique must be used whenever it will give grossly comparable information with an ionizing investigation. For instance, 'because MRI does not use ionizing radiation, MRI should be preferred when both CT and MRI would provide similar information and when both are available'.<sup>12</sup>

In this perspective of the medical, as well as socioeconomic and biological impact of medical imaging, it is imperative to increase all efforts to improve appropriateness<sup>13</sup> and minimize the radiation burden of stress imaging for the population and the individual patient.<sup>14</sup> The imperative of sustainability of medical imaging is likely to become increasingly important in the near future, from a US perspective also.<sup>15,16</sup> In the quest for sustainability, stress echocardiography has unsurpassed assets of low cost, absence of environmental impact, lack of biological effects for both the patient<sup>17</sup> and the operator compared with equally accurate, but less sustainable, competing techniques.<sup>18</sup>

### Pathophysiological mechanisms

Stress echocardiography is the combination of 2D echocardiography with a physical, pharmacological, or electrical stress.<sup>19</sup> The diagnostic endpoint for the detection of myocardial ischaemia is the induction of a transient change in regional function during stress. The stress echo sign of ischaemia is a stress-induced worsening of function in a region contracting normally at baseline. The stress echo sign of myocardial viability is a stress-induced improvement of function during low levels of stress in a region that is abnormal at rest. A transient regional imbalance between oxygen demand and supply usually results in myocardial ischaemia, the signs and symptoms of which can be used as a diagnostic tool. Myocardial ischaemia results in a typical 'cascade' of events in which the various markers are hierarchically ranked in a well-defined time sequence.<sup>20</sup> Flow heterogeneity, especially between the subendocardial and subepicardial perfusion, is the forerunner of ischaemia, followed by metabolic changes, alteration in regional mechanical function, and only at a later stage by electrocardiographic changes, global left ventricular (LV) dysfunction, and pain. The pathophysiological concept of the ischaemic cascade is translated clinically into a gradient of sensitivity of different available clinical markers of ischaemia, with chest pain being the least and regional malperfusion the most sensitive. This is the conceptual basis of the undisputed advantages of imaging techniques, such as perfusion imaging or stress echocardiography over electrocardiogram (ECG) for the noninvasive detection of coronary artery disease.<sup>21</sup> The reduction of coronary reserve is the common pathophysiological mechanism. Regardless of the stress used and the morphological substrate, ischaemia tends to propagate centrifugally with respect to the ventricular cavity:<sup>21,22</sup> it involves primarily the subendocardial layer, whereas the subepicardial layer is affected only at a later stage if the ischaemia persists. In fact, extravascular pressure is higher in the subendocardial than in the subepicardial layer; this provokes a higher metabolic demand (wall tension being among the main determinants of myocardial oxygen consumption) and an increased resistance to flow. In the absence of coronary artery disease, coronary flow reserve (CFR) can be reduced in microvascular disease (e.g. in syndrome X) or LV hypertrophy (e.g. arterial hypertension). In this condition, angina with ST segment depression can occur with regional perfusion changes, typically in the absence of any regional wall motion abnormalities during stress. Wall motion abnormalities are more specific than CFR and/or perfusion changes for the diagnosis of coronary artery disease. 23-28

Key point: Wall motion and perfusion (or CFR) changes are highly accurate, and more accurate than ECG changes, for detection and location of underlying coronary artery disease. However, wall motion is more specific and requires ischaemia; perfusion changes are more sensitive and may occur in the absence of true ischaemia.

### **Ischaemic stressors**

The three most common stressors are exercise, dobutamine, and dipyridamole. Exercise is the prototype of demanddriven ischaemic stress and the most widely used. However, out of five patients, one cannot exercise, one exercises submaximally and one has an uninterpretable ECG. Thus, the use of an exercise-independent approach allows diagnostic domain of a stress test laboratory to be expanded.<sup>29,30</sup> Pharmacological stressors minimize factors such as hyperventilation, tachycardia, hypercontraction of normal walls, and excessive chest wall movement which render the ultrasonic examination difficult during exercise. All these factors degrade image quality and—in stress echo—worse image quality dramatically leads to higher interobserver variability and lower diagnostic accuracy.

Dipyridamole (or adenosine) and dobutamine act on different receptor populations: dobutamine stimulates adrenoreceptors whereas dipyridamole (which accumulates endogenous adenosine) stimulates adenosine receptors.<sup>31</sup>

Table 1   Pharmacological stresses				
	Vasodilator	Dobutamine		
Receptor targets	A <sub>2</sub> adenosine	Alpha1; beta1; beta2 adrenoreceptors		
Haemodynamic mechanisms	Reduces supply	Increases supply		
Physiological targets	Coronary arterioles	Myocardium		
Cellular targets	Smooth muscle cells	Myocytes		
Antidote	Aminophylline	β-blockers		
Stress	Dipyridamole (adenosine)	Dobutamine		
Contraindications	Asthma, bradyarrhythmias	Tachyarrythmias, hypertension		

They induce ischaemia through different haemodynamic mechanisms: dobutamine primarily increases myocardial oxygen demand<sup>32</sup> and dipyridamole (or adenosine) mainly decreases subendocardial flow supply<sup>33</sup> (Table 1). In the presence of coronary atherosclerosis, appropriate arteriolar dilation can paradoxically exert detrimental effects on regional myocardial layers or regions already well perfused in resting conditions at the expense of regions or layers with a precarious flow balance in resting conditions.

In 'vertical steal', the anatomical requisite is the presence of an epicardial coronary artery stenosis and the subepicardium 'steals' blood from the subendocardial layers. The mechanisms underlying vertical steal is a fall in perfusion pressure across the stenosis. In the presence of a coronary stenosis, the administration of a coronary vasodilator causes a drop in post-stenotic pressure and, therefore, a critical drop in subendocardial perfusion pressure, which in turn provokes a decrease in absolute subendocardial flow, even with subepicardial overperfusion. Regional thickening is closely related to subendocardial rather than transmural flow and this explains the regional asynergy with ischaemia, despite regionally increased transmural flow. Since endocardial oxygen demands are greater than epicardial, the resistance vessels of the endocardium are more dilated than those of the subepicardium, ultimately resulting in selective subendocardial hypoperfusion. 'Horizontal steal' requires the presence of collateral circulation between two vascular beds with the victim of the steal being the myocardium fed by the more stenotic vessel. The arteriolar vasodilatory reserve must be preserved, at least partially, in the donor vessel and abolished in the vessel receiving collateral flow. After vasodilation, the flow in the collateral circulation is reduced in comparison with resting conditions. Despite the different pathophysiological mechanism, ischaemia induction when appropriately high doses with state-of-the-art protocols are used, dipyridamole and dobutamine tests show a similar diagnostic accuracy. 34-37

Key point: Exercise, dobutamine, and vasodilators (at appropriately high doses) are equally potent ischaemic stressors for inducing wall abnormalities in the presence of a critical epicardial coronary artery stenosis. Dobutamine and exercise mainly act through increased myocardial oxygen demand and dipyridamole and adenosine through reduced subendocardial flow supply subsequent to inappropriate arteriolar vasodilation and steal phenomena.

Table 2	Stress echocardiography in four equations			
Rest + Stress = Diagnosis				
	nesis + Normo-Hyperkinesis = Normal			

Normokinesis + Hypo, A, Dyskinesis = Ischaemia Akinesis + Hypo, Normokinesis = Viable A-, Dyskinesis + A-, Dyskinesis = Necrosis

### Diagnostic criteria

All stress echocardiographic diagnoses can be easily summarized into equations centred on regional wall function describing the fundamental response patterns as normal, ischaemic, viable- and necrotic myocardium. In the normal response, a segment is normokinetic at rest and normal or hyperkinetic during stress. In the ischaemic response, a segment worsens its function during stress from normokinesis to hypokinesis, akinesis, or dyskinesis (usually at least two adjacent segments for test positivity are required) (Table 2). In the necrotic response, a segment with resting dysfunction remains fixed during stress. In the viability response, a segment with resting dysfunction may show either a sustained improvement during stress indicating a non-jeopardized myocardium (stunned) or improve during early stress with subsequent deterioration at peak (biphasic response). This response would indicate a jeopardized region (hibernating myocardium) often improving after revascularization.<sup>19,38</sup> A resting akinesis which becomes dyskinesis during stress usually reflects a purely passive, mechanical consequence of increased intraventricular pressure developed by normally contracting walls and should not be considered a true active ischaemia.<sup>39</sup>

As with most imaging techniques, patient-dependent factors can limit image quality in stress echocardiography, which can adversely affect accuracy. Obesity and lung disease, for example, may lead to poor acoustic windows in  $\sim$ 10% of patients. Harmonic imaging and ultrasound contrast agents for LV opacification are now recommended to enhance endocardial border detection. Given that the interpretation of contractile function is subjective. improved image quality can reduce interreader variability.

Key point: All stress echo responses follow four basic patterns: normal (rest=stress=normal function); ischaemia (rest=normal; stress=abnormal); necrotic (rest=stress=abnormal); and viability (rest=abnormal; stress=normal or biphasic).

Clear endocardial definition is crucial for optimal interpretation and it is recommended that harmonic imaging, when available, be routinely used for optimal endocardial border detection. Contrast-enhanced endocardial border detection could be used when suboptimal imaging is present.

### Methodology

### General test protocol

During stress echo, electrocardiographic leads are placed at standard limb and precordial sites, slightly displacing (upward and downward) any leads that may interfere with the chosen acoustic windows. A 12-lead ECG is recorded in resting condition and each minute throughout the examination. An ECG lead is also continuously displayed on the echo monitor to provide the operator with a reference for ST segment changes and arrhythmias. Cuff blood pressure is measured in resting condition and each stage thereafter. Echocardiographic imaging is typically performed from the parasternal long- and short-axis, apical long-axis, and apical four- and two-chamber views. In some cases, the subxyphoidal and apical long-axis views are used. Images are recorded in resting condition from all views and captured digitally. A quad-screen format is used for comparative analysis. Recording on video tape alone is not sufficient and may be used as a back-up medium only in cases of technical failure.<sup>40</sup>

Echocardiography is then continuously monitored and intermittently stored. In the presence of obvious or suspected dyssynergy, a complete echo examination is performed and recorded from all employed approaches to allow optimal documentation of the presence and extent of myocardial ischaemia. These same projections are obtained and recorded during the recovery phase, after cessation of stress (exercise or pacing) or administration of the antidote (aminophylline for dipyridamole,  $\beta$ -blocker for dobutamine, nitroglycerine for ergometrine),<sup>40,41</sup> an ischaemic response may occasionally occur late, after cessation of drug infusion.<sup>41</sup> In this way, the transiently dyssynergic area during stress can be evaluated by a triple comparison: stress vs. resting state; stress vs. recovery phase; and at peak stress. It is critical to obtain the same views at each stage of the test. Analysis and scoring of the study are usually performed using a 16- or 17-segment model of the left ventricle<sup>42</sup> and a four-grade scale of regional wall motion analysis.

Diagnostic endpoints of stress echocardiographic testing are: maximum dose (for pharmacological) or maximum workload (for exercise testing): achievement of target heart rate; obvious echocardiographic positivity (with akinesis of  $\geq$ 2 LV segments); severe chest pain; or obvious electrocardiographic positivity (with >2 mV ST segment shift). Submaximal non-diagnostic endpoints of stress echo testing are non-tolerable symptoms or limiting asymptomatic side effects such as hypertension, with systolic blood pressure >220 mmHg or diastolic blood pressure >120 mmHg, symptomatic hypotension, with >40 mmHg drop in blood pressure; supraventricular arrhythmias, such as supraventricular tachycardia or atrial fibrillations; and complex ventricular arrhythmias, such as ventricular tachycardia or frequent, polymorphic premature ventricular beats.

Key point: Standardized protocols for stress echocardiography are required to conduct a safe study with optimal diagnostic accuracy. Careful monitoring of vital signs (clinical status, heart rate, blood pressure, and ECG beyond echo) is required during stress echocardiography, which should be done by cardiologists with Basic Life Support and Advanced Cardiac Life Support training.

### Specific test protocols

The most frequently used stressors for echocardiographic tests are exercise, dobutamine, and dipyridamole.

#### Exercise

Exercise echocardiography can be performed using either a treadmill or a bicycle protocol. When a treadmill test is performed, scanning during exercise is not feasible, so most

protocols rely on immediate post-exercise imaging. It is imperative to accomplish post-exercise imaging as soon as possible (<1 min from cessation of exercise). To accomplish this, the patient is moved immediately from the treadmill to an imaging bed and placed in the left lateral decubitus position so that imaging may be completed within 1-2 min. This technique assumes that regional wall motion abnormalities will persist long enough into recovery to be detected. When abnormalities recover rapidly, false-negative results occur. The advantages of treadmill exercise echocardiography are the widespread availability of the treadmill system and a greater feasibility due to the fact that a number of patients are unable to cycle. Information on exercise capacity, heart rate response, and rhythm and blood pressure changes are analysed and, together with wall motion analysis, become part of the final interpretation.

Bicycle exercise echocardiography is performed during either an upright or a recumbent posture. The patient pedals against an increasing workload at a constant cadence (usually 60 rpm). The workload is escalated in a stepwise fashion while imaging is performed. Successful bicycle stress testing requires co-operation of the patient (to maintain the correct cadence) and co-ordination (to perform pedalling action). The most important advantage of bicycle exercise is the chance to obtain images during the various levels of exercise (rather than relying on postexercise imaging). Although imaging can be done throughout the exercise protocol, in most cases, interpretation is based on a comparison of resting and peak exercise images. In the supine posture, it is relatively easy to record images from multiple views during graded exercise. With the development of ergometers that permit leftward tilting of the patients, the ease of image acquisition has been further improved. In the upright posture, imaging is generally limited to either apical or subcostal views. By leaning the patient forward over the handlebars and extending the arms, apical images can be obtained in the majority of patients. To record subcostal views, a more lordotic position is necessary and care must be taken to avoid foreshortening of the apex.

#### Dobutamine

The standard dobutamine stress protocol usually adopted consists of continuous intravenous infusion of dobutamine in 3 min increments, starting with 5  $\mu$ g/kg/min and increasing to 10, 20, 30, and 40  $\mu$ g /kg/min (*Figure 1*). If no endpoint is reached, atropine (in doses 0.25 mg up to a

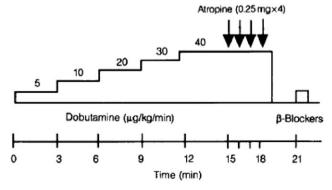



maximum of 1 mg) is added to the 40  $\mu$ g/kg/min dobutamine infusion. Other more conservative protocols—with longer duration of steps and peak dobutamine dosage of 20-30  $\mu$ g/kg/min—have been proposed but are limited by unsatisfactory sensitivity. More aggressive protocols—with higher peak dosage of dobutamine up to 50-60  $\mu$ g /kg/min and atropine sulphate up to 2 mg—have also been proposed, but safety concern remains and to date no advantages have been shown in larger studies.

#### Dipyridamole

The standard dipyridamole protocol consists of an intravenous infusion of 0.84 mg/kg over 10 min, in two separate infusions: 0.56 mg/kg over 4 min ('standard dose'), followed by 4 min of no dose and, if still negative, and additional 0.28 mg/kg over 2 min. If no endpoint is reached, atropine (doses of 0.25 mg up to a maximum of 1 mg) is added. The same overall dose of 0.84 mg/kg can be given over 6 min the shorter the infusion time, the higher the sensitivity<sup>43</sup> (*Figure 2*). Aminophylline (240 mg iv) should be available for immediate use in case an adverse dipyridamole-related event occurs and routinely infused at the end of the test independent of the result.

#### Adenosine

Adenosine can be used in a similar manner and is typically infused at a maximum dose of 140  $\mu$ g/kg/min over 6 min. Imaging is performed prior to and after starting adenosine infusion.

#### Pacing

The presence of a permanent pacemaker can be exploited to conduct a pacing stress test in a totally non-invasive manner by externally programming the pacemaker to increasing frequencies.<sup>44</sup> Pacing is started at 100 bpm and increased every 2 min by 10 bpm until the target heart rate (85% of age-predicted maximal heart rate) is achieved or until other standard endpoints are reached. The same protocol can also be followed in an accelerated fashion, with faster steps (20–30 s each), up to the target heart rate. A limiting factor is, however, that several pacemakers cannot be programmed to the target heart rate. This should be checked before the patient is scheduled for such a test. Two-

dimensional echocardiographic images are obtained before pacing and throughout the stress test with the final recording being obtained after 3 min of pacing at the highest rate reached (usually 150 bpm) or the target heart rate.

#### Test for vasospasm: ergometrine

A bolus injection of ergometrine (50 µg) is administered intravenously at 5 min intervals until a positive response is obtained or a total dose of 0.35 mg is reached. The 12-lead ECG is recorded after each ergonovine injection and LV wall motion is monitored continuously. Positive criteria for the test include the appearance of transient ST-segment elevation or depression >0.1 mV at 0.08 s after the J point (ECG criteria) or reversible wall motion abnormality by 2D echocardiography (echocardiographic criteria). The criteria for terminating the test are as follows: positive response defined as ECG or echocardiographic criteria, total cumulative dose of 0.35 mg ergonovine, or development of significant arrhythmia or changes in vital signs (systolic blood pressure >200 mmHg or <90 mmHg). An intravenous bolus injection of nitroglycerin is administered as soon as an abnormal response is detected; sublingual nifedipine (10 mg) is also recommended to counter the possible delayed effects of ergometrine.45,46 These drugs can be administered as required.

Key points: Maximal, symptom-limited tests are required to optimize accuracy of stress echo. Semi-supine exercise is the preferred option for physical exercise. Both dobutamine and dipyridamole should be performed with high-dose protocols to obtain high sensitivities, comparable with maximal exercise.

## **Diagnostic accuracy**

Exercise,  ${}^{47-66}$  high-dose dobutamine,  ${}^{30,34,58,63-110}$  and highdose (accelerated or with atropine) dipyridamole<sup>6,29,34,50,64,70,74,92-120</sup> have not only similar accuracies, but also similar sensitivities<sup>36,120</sup> (*Tables 3* and 4). Familiarity with all forms of stress is an index of the quality of the echo lab. In this way, indications in the individual patient can be optimized, thereby avoiding the relative and absolute contraindications of each test. For instance, a patient with severe hypertension and/or a history of

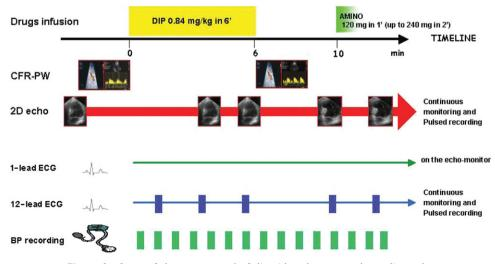

Figure 2 State-of-the art protocol of dipyridamole stress echocardiography.

	Sn (%), <i>n</i>		Sn 1 v (%), <i>n</i>		Sn multiv (%), <i>n</i>		Sp (%), n		Acc (%), n	
	Dip	Dop	Dip	Dop	Dip	Dop	Dip	Dop	Dip	Dop
Salustri <i>et al</i> . <sup>70</sup>	82, 23/28	79, 22/28	50, 5/10	40, 4/10	72, 13/18	67, 12/18	89, 16/18	78, 14/18	85, 39/46	72, 36/46
Pingitore <i>et al.</i> <sup>34</sup>	82, 75/92	84, 77/92	71, 29/41	78, 32/41	91, 46/51	87, 44/51	94, 17/18	89, 15/18	84, 92/110	84, 92/110
San Roman <i>et al</i> . <sup>115</sup>	81, 54/66	78, 52/66	68, 22/32	75, 24/32	94, 32/34	82, 28/34	94, 34/36	88, 32/36	86, 88/102	82, 82/102
Loimaala <i>et al</i> . <sup>118</sup>	93, 41/44	95, 42/44	92, 24/26	92, 24/26	94, 17/18	100, 18/18	75, 12/16	63, 10/16	87, 53/60	88, 52/60
Nedeljcovic <i>et al</i> . <sup>119</sup>	96, 66/69	93, 64/69	95, 54/57	95, 54/57	100, 12/12	100, 12/12	92, 44/48	92, 44/48	91, 107/117	94, 110/117
Total	87, 259/299	86, 257/299	81, 134/166	83, 138/166	90, 120/133	86, 114/133	90, 123/136	84, 115/136	87, 379/435	85, 372/435

Table 3 Dipyridamole-stress vs dobutamine-stress echocardiography for detection of coronary artery disease

Table 4	Dipyridamole (DIP) stre	s vs evercise (EVE) stress	c ochocardiography fo	r detection of corona	ry artory disease

Study	Sensitivity			Specificity	Accuracy	Feasibility						
	Single vessel DIP	Multivessel EXE	Global DIP	EXE	DIP	EXE	DIP	EXE	DIP	EXE	DIP	EXE
Picano <i>et al.</i> <sup>23</sup>	6/13 (46%)	8/13 (62%)	12/12 (100%)	11/12 (92%)	18/25 (72%)	19/25 (76%)	15/15 (100%)	13/15 (87%)	33/40 (83%)	32/40 (80%)	55/55 (100%)	40/55 (73%)
Deutsch et al. <sup>117</sup>	19/30 (63%)	20/30 (67%)	18/21 (86%)	18/21 (86%)	37/51 (73%)	38/51 (75%)	13/15 (87%)	12/15 (80%)	50/66 (76%)	50/66 (76%)	74/80 (95%)	66/80 (84%)
Marangelli <i>et al</i> . <sup>52</sup>	4/16 (25%)	13/16 (81%)	11/19 (58%)	18/19 (95%)	15/35 (43%)	31/35 (89%)	23/25 (92%)	22/25 (88%)	38/60 (63%)	53/60 (88%)	80/82 (92%)	84/100 (84%)
Beleslin <i>et al.</i> <sup>51</sup>	78/108 (72%)	95/108 (88%)	10/11 (91%)	10/11 (91%)	88/119 (74%)	105/119 (88%)	16/17 (94%)	14/17 (82%)	105/136 (77%)	118/136 (87%)		
Dagianti <i>et al.</i> <sup>64</sup>	3/10 (30%)	7/10 (70%)	10/15 (70%)	12/15 (80%)	13/25 (52%)	19/25 (76%)	34/35 (97%)	33/35 (94%)	47/60 (78%)	52/60 (87%)	60/60 (100%)	57/60 (95%)
Bjornstad et al. <sup>59</sup>					21/31 (68%)	26/31 (84%)	6/6 (100%)	4/6 (67%)	27/37 (73%)	30/37 (81%)		
Schroder et al. <sup>95</sup>					50/65 (77%)	35/65 (53%)	8/9 (89%)	8/9 (89%)	58/74 (78%)	43/74 (58%)	119/121 (98%)	74/83 (89%)
Loimaala <i>et al</i> . <sup>118</sup>	24/26 (92%)	23/26 (88%)	17/18 (94%)	17/18 (94%)	41/44 (93%)	40/44 (91%)	12/16 (75%)	7/16 (44%)	53/60 (88%)	47/60 (78%)		
Total	134/203 (66%)	166/203 (72%)	78/96 (81%)	86/96 (90%)	283/395(72%)	313/395 (79%)	127/138 (92%)	113/138 (82%)	411/533 (77%)	425/533 (80%)	388/398 (97%)	321/398 (81%)

Downloaded from http://ehjcimaging.oxfordjournals.org/ by guest on May 20, 2014

significant atrial or ventricular arrhythmias can more reasonably undergo to the dipyridamole stress test which, unlike dobutamine, has no arrhythmogenic or hypertensive effect. In contrast, a patient with severe conduction disturbances or advanced asthmatic disease should undergo the dobutamine stress test, since adenosine has a negative chronotropic and dromotropic effect, as well as a documented bronchoconstrictor activity. Patients either taking xanthine medication or under the effect of caffeine contained in drinks (tea, coffee, and cola) should undergo the dobutamine test. Both dipyridamole and dobutamine have overall tolerance and feasibility. The choice of one test over the other depends on patient characteristics, local drug cost, and the physician's preference. It is important for all stress echocardiography laboratories to become familiar with all stresses to achieve a flexible and versatile diagnostic approach that enables the best stress to be tailored to individual patient needs. Antianginal medical therapy (in particular, beta-blocking agents) significantly affects the diagnostic accuracy of all forms of stress; therefore, it is recommended, whenever possible, to withhold medical therapy at the time of testing to avoid a false-negative result.

Key point: Physical or pharmacological (inotropic or vasodilator) stress echocardiography have comparable diagnostic accuracies. The choice of one test over the other will depend on relative contraindications. Largevolume laboratories should be fully acquainted with all the three main forms of stress in order to apply the test in all patients. In the presence of a submaximal first-line stress for limiting side effects, the second choice should be applied, since submaximal (physical or pharmacological) stresses have suboptimal diagnostic value.

# Prognostic value of inducible myocardial ischaemia

The presence (or absence) of inducible wall motion abnormalities separates patients with different prognoses. Information has been obtained from data banks of thousands of patients-also with multicentre design-for exercise,<sup>121-</sup> dobutamine,<sup>83,138-191</sup> and dipyridamole.<sup>34,158,159,164,167-</sup> 137 <sup>169,188,192-222</sup> A normal stress echocardiogram yields an annual risk of 0.4-0.9% based on a total of 9000 patients, <sup>137</sup> the same as for a normal stress myocardial perfusion scan. Thus in patients with suspected coronary artery disease, a normal stress echocardiogram implies excellent prognosis and coronary angiography can safely be avoided. The positive and the negative response can be further stratified with interactions with clinical parameters (diabetes, renal dysfunction, and therapy at the time of test), resting echo (global LV function), and additive stress echo parameters (LV cavity dilatation, CFR, and previous revascularization).223-229

The established prognostic stress echo parameters with their relative event rate are shown in *Tables 5* and *6*.

Key point: Physical or pharmacological (inotropic or vasodilator) stress echocardiography have a comparable prognostic power of stratification. The most extensive evidence is available with dipyridamole, dobutamine, and exercise tests. A normal baseline and stress echocardiogram gives an annual risk for death of 0.4–0.9%, the same as for a normal stress myocardial perfusion scan. Thus, in patients with suspected coronary artery

Table 5	Stress echo risk titration of a positive test	

1-year risk (hard events)	Intermediate (1-3% year)	High (>10% year)
Dose/workload Resting EF Anti-ischaemic therapy Coronary territory Peak WMSI Recovery Positivity or baseline dyssynergy	High >50% Off LCx/RCA Low Fast Homozonal	Low <40% On LAD High Slow Heterozonal
CFR	>2.0	<2.0

LAD, left anterior descending artery; LCx, left circumflex; RCA, right coronary artery.

disease, a normal stress echocardiogram implies an excellent prognosis and coronary angiography can safely be avoided.

# Indications and prognostic value of myocardial viability assessment

By far, the widest experience is available with low-dose dobutamine stress echocardiography,  $^{7,230-266}$  the preferred stressor for assessing myocardial viability. However, it is also possible to assess the presence of myocardial viability using low-dose dipyridamole or low-level exercise or enoximone.  $^{267-272}$ 

In the setting of ischaemia, loss of myocardial contractile function may be due to myocardial necrosis, stunning, or hibernation. Whereas myocardial necrosis usually alludes to irreversible myocardial dysfunction, stunning and hibernation reflect reversibility of myocardial function. Revascularization of chronically, but reversibly, dysfunctional myocardium, often referred to as hibernating or viable, has emerged as an important alternative in the treatment of heart failure secondary to coronary artery disease. Observational studies have indeed suggested that patients with ischaemic LV dysfunction and a significant amount of viable myocardium (at least five segments or a  $WMSI > 0.25)^{250-266}$  have lower perioperative mortality, greater improvements in regional and global LV function, fewer heart failure symptoms, and improved long-term survival after revascularization than patients with large areas of non-viable myocardium.

Table 6         Stress echo risk tit	ration of a negative	test
1-year risk	Very low	Low
(hard events)	(<0.5% year)	(1-3% year)
Stress	Maximal	Submaximal
Resting EF	>50%	<40%
Anti-ischaemic therapy	Off	On
CFR	>2.0	<2.0

CFR, coronary flow reserve.

The protocol in most stress echocardiography laboratories uses dobutamine infusion at two low-dose stages (5 and  $10 \mu g/kg/min$ ), with each stage lasting 3 min. Some advocate using an even lower starting dose of 2.5 µg/kg/min since in patients with critical coronary stenosis, myocardial ischaemia may be precipitated even with doses as low as  $5 \mu g/kg/min$ . The benefit of proceeding to higher doses of dobutamine, even if contractile reserve is demonstrated at lower doses, is to observe a 'biphasic response'. It is not surprising that the biphasic response has the best predictive value of all the possible responses to dobutamine in determining improvement in LV function following revascularization. In a recent study, <15% of myocardial segments demonstrating either no change or sustained improvement with low- and high-dose dobutamine had functional recovery with revascularization, whereas 72% of segments with a biphasic response recovered function.<sup>266</sup> Thus, the combined low- and high-dose approach in all patients who do not have contraindications should be recommended.

Key point: Dobutamine stress echocardiography is by far the most widely used method for assessing viable myocardium. This is mandatory in patients with LV dysfunction who may benefit from coronary revascularization. When dobutamine is contraindicated or not well tolerated, several other stresses (low-level exercise, adenosine, dipyridamole, and enoximone) can be used to elicit a regional inotropic reserve in viable myocardium.

# The diagnostic and prognostic value of CFR during vasodilator stress testing

Stress testing of CFR introduces a change in the choice of stress, the use of transducers, and the methodology of testing.<sup>273-275</sup> Besides the classic projections for stress echocardiography testing, specific projection for left anterior descending (LAD) coronary artery imaging should be integrated into the cardiac imaging sequence. The posterior descending artery and the left circumflex artery can be imaged with dedicated imaging projections, but with greater difficulty and a lower success rate. The use of CFR as a 'stand-alone' diagnostic criterion suffers from so many structural limitations that render it little more than an academic assumption: first, only the LAD is sampled; and secondly, the CFR cannot distinguish between microvascular and macrovascular coronary disease.<sup>276</sup> Therefore, it is much more interesting (and clinically realistic) to evaluate the additive value over conventional wall motion for LAD detection. The assessment of CFR adds sensitivity for LAD disease-with a modest loss in specificity. Coronary flow reserve and wall motion analysis offer, under many aspects, complementary information during stress echo. From the pathophysiological viewpoint, wall motion positivity requires ischaemia as a necessary pre-requisite, whereas CFR can be impaired in the absence of induced ischaemia. A normal CFR has a higher negative predictive value. Therefore, the two pieces of information on flow and function can complement each other, since a wall motion abnormality is more efficient to include coronary artery disease and a normal CFR is more efficient to exclude it.<sup>273-275</sup> In patients with idiopathic dilated cardiomyopathy,<sup>277,278</sup> an abnormal CFR during dipyridamole infusion identifies a subgroup at high risk of developing progressive ventricular deterioration and heart failure. In the same subset of patients, the combination of the two parameters has an added value and is complementary in its power of prognostication.<sup>278</sup> The combination of conventional wall motion analysis with 2D-echo and CFR with pulsed Doppler flowmetry of mid-distal LAD artery has been shown to provide an added and complementary power of prognostication in patients with known or suspected coronary artery disease.<sup>279,280</sup> A reduced CFR is an additional parameter of ischaemia severity in the risk stratification of the stress echocardiographic response whereas patients with a negative test for wall motion criteria and normal CFR have a favourable outcome during dipyridamole stress echocardiography.

Key point: Whenever suitable technology and dedicated expertise are available, it is recommended to perform dual imaging vasodilator stress echocardiography for diagnostic and prognostic purposes. Coronary flow reserve on LAD territory is highly feasible in expert hands, and is not useful as a stand-alone diagnostic criterion due to low specificity and LAD-limited information; however, it does add critical prognostic value when added to conventional wall motion analysis exploring all LV territories.

# Safety of pharmacological stress echocardiography

Minor, but limiting, side effects preclude the achievement of maximal pharmacological stress in <10% of patients with dobutamine<sup>9</sup> and <5% in patients with dipyridamole stress.<sup>281-295</sup> The most frequent minor and major complications during stress echo and their frequencies are shown in *Tables 7-9*. The data emphasize some obvious, albeit sometimes neglected, points. First, pharmacological stress tests should always be performed with an attending

Table 7Life-threatening complications in single-centerexperience (>1000 patients), multicenter studies (EDIC), andmulticenter registries for dobutamine stress echocardiography

Study	Patients	Complication(s)				
Single institution experience						
Mertes <i>et al.</i> <sup>283</sup>	1118	None <sup>a</sup>				
Pellikka <i>et al</i> . <sup>284</sup>	1000	1 AMI, 4 VT, 1 prol ischaemia				
Zahn <i>et al.</i> <sup>285</sup>	1000	1 VF, 1LVF, 1 seizure				
Seknus and Marwick <sup>286</sup>	3011	5 VT, 1 AMI, 1 prol ischaemia, 1 hypo				
Elhendy <i>et al</i> . <sup>287</sup>	1164	7 VT				
Bremer et al. <sup>288</sup>	1035	1 VF, 1 VT				
Poldermans <i>et al</i> . <sup>289</sup>	1734	3 VF, 13 VT, 6 hypo				
Mathias <i>et al</i> . <sup>290</sup>	4033	1 VFm 8 VT, 1 MI; 5 atropine intoxications				
Multicenter registry						
Picano <i>et al.</i> <sup>9</sup>	2949	2 VF, 2 VT, 2 AMI, 1 prol ischaemia, 1 hypo				
Pezzano <i>et al</i> . (RITED) 1994	3041	2 VF, 1 asystole				
Beckmann <i>et al</i> . <sup>292</sup>	9354	324 (2 VF)				
Varga <i>et al</i> . <sup>295</sup>	35 103	63 (5 deaths)				
Total	64 542	461				

<sup>a</sup>No life-threatening complications reported; however, minor and selflimiting adverse effects were documented.

Table 8Life-threatening complications in multicenter studies(EPIC) and multicenter registries for Dipyridamole stressechocardiography

Study	Patients	Complications
Multicenter registry		
Picano <i>et al</i> . <sup>281</sup>	10 451	1 cardiac death, 1 asystole, 2 AMI, 1 pulmonary oedema, 1 sustained VT
Varga <i>et al</i> . <sup>295</sup>	24 599	19 (1 death)
Total	35 050	25

Table 9	Safety profile of pharmacologic stress
echocarc	liography

	Dobutamine	Dipyridamole
% submaximal tests	10	5
Side effects	1/300 exams	1/1000
TV, FV	++	+
High grade AV block	+	++
Death	1/5000	1/10 000

physician present. Secondly, every test carries a definite, albeit minor risk. Thirdly, not all stress tests carry the same risk of major adverse reactions and dobutamine stress testing may be more dangerous than other forms of pharmacological stress, such as those produced by dipyridamole or adenosine. These conclusions come convergently from multicenter trials, meta-analyses of published literature and the Registry of Complications based on prospective data acquisition (German Registry) and retrospective data retrieval. Physical stress with exercise is probably safer than pharmacological testing.<sup>294,295</sup>

Key point: Exercise is safer than pharmacological stress. Among pharmacological stresses, dipyridamole is safer than dobutamine. Both the doctor and the patient should be aware of the rate of complications—and the rate of complications (derived from literature and from the lab experience) should be spelled out in the informed consent.

### Indication to stress echo

Indications for stress echocardiography can also be grouped in very broad categories, which could eventually encompass the overwhelming majority of patients:

- (i) coronary artery disease diagnosis;
- (ii) prognosis and risk stratification in patients with established diagnosis (e.g. after myocardial infarction);
- (iii) preoperative risk assessment;
- (iv) evaluation for cardiac aetiology of exertional dyspnoea;
- (v) evaluation after revascularization;
- (vi) ischaemia location;<sup>296</sup>
- (vii) evaluation of heart valve stenosis severity.

As a rule, the less informative the exercise ECG test is, the stricter the indication for stress echocardiography will be. The three main specific indications for stress echocardiography can be summarized as follows:

- (i) patients in whom the exercise stress test is contraindicated (e.g. patients with severe arterial hypertension);
- (ii) patients in whom the exercise stress test is not feasible (e.g. those with intermittent claudication);
- (iii) patients in whom the exercise stress test was nondiagnostic or yielded ambiguous results:
- (iv) left bundle branch block or significant resting ECG changes that makes any ECG interpretation during stress difficult;
- (v) submaximal stress ECG.

Stress echocardiography yields the greatest incremental diagnostic and prognostic value in patients in whom exercise electrocardiography is a non-diagnostic, ambiguous, or inconclusive. Pharmacological stress echocardiography is the choice for patients in whom exercise is unfeasible or contraindicated. The results of physical and pharmacological stress echo should be used in both in- and out-patients as 'a gatekeeper' to coronary angiography. In fact, for any given coronary anatomy, the prognostic benefit of recanalization is much higher with documented ischaemia on stress testing. Patients with stress echo positivity, especially those with a 'high-risk' positivity pattern (occurring at low dose or workload, with slow recovery and/or antidote resistance, with akinesis or dyskinesis of more than five segments of the left ventricle), should be referred to coronary angiography. In Table 10, several clinical targets of stress echocardiography are reported.

Key point: Stress echocardiography should not be used as a first-line imaging technique for diagnostic and prognostic purposes in patients with known or suspected coronary artery disease but only when exercise ECG stress test is either non-diagnostic or non-interpretable (e.g. for left

 Table 10
 Clinical targets: CAD, DCM, valvular disease, and pulmonary hypertension

Clinical condition	Pathophysiologic target	Stress of choice	Echo variable
CAD	Myocardial ischaemia	Ex, dob, dip	WM
DC	Contractile reserve	Dob (ex, dip)	WM
Diabetes, hypertension, HCM	Coronary flow reserve	Dip (dob, ex)	PW LAD
Transmitral gradient	Increase in cardiac output	Ex, dob	PW mitral
Transaortic gradient	Increase in cardiac output	Ex, dob	CW aortic
Pulmonary hypertension	Pulmonary congestion/ vasoconstriction	Ex	CW TR

CW, continuous wave Doppler; DC, dilated cardiomyopathy; DOB, dobutamine; DIP, dipyridamole; EX, exercise; HCM, hypertrophic cardiomyopathy; Hyperv, hyperventilation; LAD, left anterior descending coronary artery; PW, pulsed wave Doppler; TR, tricuspid regurgitation; WM, wall motion. bundle branch block or pacemaker). The less informative and/or interpretable exercise electrocardiography is the higher is the level of appropriateness to stress echocardiography.

### Special subsets

### Valvular heart disease

The application of stress echocardiography to valvular heart disease is still a moving target and not all guidelines<sup>297,298</sup> recognize a specific role for this technique in the work-up of patients. In fact, the ESC document does not recognize any role for stress echocardiography in this set of patients, whereas the AHA/ACC document defines particular subsets in which stress echocardiographic parameters are used in surgical decision-making.

Role of stress Doppler echocardiography in the evaluation of aortic stenosis severity in patients with low-transvalvular rates and gradients and left ventricular dysfunction and in asymptomatic patients with severe aortic stenosis

In several specific cases, such as in patients with lowgradient aortic stenosis, the use of stress echocardiography in the decision-making process has significantly modified the outcome of patients. In selected patients with low-flow/ low-gradient aortic stenosis and LV dysfunction, it may be useful to determine the transvalvular pressure gradient and to calculate valve area during a baseline state and again during exercise or low-dose pharmacological (i.e. dobutamine infusion) stress, with the goal of determining whether stenosis is severe or only moderate in severity.<sup>299-310</sup> This approach is based on the notion that patients who do not have true anatomically severe stenosis will exhibit an increase in the valve area and little change in gradient during an increase in stroke volume.<sup>300–303</sup> Thus, if a dobutamine infusion produces an increase in stroke volume and an increase in valve area >0.2 cm<sup>2</sup> and little change in gradient, it is likely that baseline evaluation overestimated the severity of stenosis. In contrast, patients with severe aortic stenosis will have a fixed valve area with an increase in stroke volume and an increase in gradient. These patients are likely to respond favourably to surgery. Patients who fail to show an increase in stroke volume with dobutamine (<20%), referred to as 'lack of contractile reserve', appear to have a very poor prognosis with either medical or surgical therapy.<sup>305,309</sup> Although patients with low-output severe aortic stenosis have a poor prognosis, in those with contractile reserve, outcome is still better with aortic valve replacement than with medical therapy. The management decisions in patients with low-gradient aortic stenosis should therefore take into account the results of dobutamine echocardiograms (Table 11). The management of asymptomatic patients with aortic stenosis remains a source of debate. The wide variation in their individual outcome has recently raised the question of early elective surgery. In this respect, exercise testing is an interesting tool, and several studies have shown its prognostic value. When combined with pre-exercise imaging, it seems to provide incremental prognostic value when compared with either resting echo data or exercise ECG results. A reduced exercise tolerance, with development of dyspnoea or ST segment depression, is associated with a worse outcome. On top of this conventional, established information, a mean pressure gradient rise >20 mmHg may contribute to a worse

	Severe AS	Pseudostenosis	Indeterminate
Aortic valve area	No change	Increase $\geq 0.3 \text{ cm}^2$	No change
Mean pressure gradient	Markedly increased	No change	No change
Stroke volume >20%	Yes	Yes	No

prognostic outcome and possibly favour early replacement in borderline cases.<sup>311</sup> More confirmatory, data are required to incorporate this parameter into the daily work-up of the asymptomatic aortic stenosis patients with high gradients.

Key point: In the presence of LV dysfunction and low-gradient aortic stenosis, low-dose dobutamine stress echocardiography is recommended to assess stenosis severity. In asymptomatic patients with severe aortic stenosis, exercise echo may play a role in decision-making.

Role of stress Doppler echocardiography in the evaluation of patients with mitral stenosis and discordant symptoms and stenosis severity.

A baseline resting transthoracic echocardiography examination usually suffices for dictating management in asymptomatic patients with mild stenosis (who are left on medical therapy) and in symptomatic patients with moderate-tosevere stenosis, who are candidates for either percutaneous or surgical mitral valve repair. In a few patients, there may nonetheless be a need for a more detailed evaluation of the haemodynamic consequences of the stenosis, whenever the symptomatic status does not fit with stenosis severity. In asymptomatic patients with severe stenosis (mean gradient >10 mmHg and mitral valve area below 1.0 cm<sup>2</sup>), or symptomatic patients with moderate stenosis (with mean gradient between 5 and 10 mmHg and mitral valve area between 1.0 and  $1.5 \text{ cm}^2$ ), the measurement of pulmonary pressures during exercise (or dobutamine) may help distinguish those who could benefit from surgery from those who should continue on medical treatment.<sup>312-314</sup> In these patients, measurement of systolic pulmonary pressure (from the tricuspid regurgitant flow velocity) and transmitral pressure gradient during exercise may be used as surrogates to the invasive measurements, thus avoiding cardiac catheterization.

Key point: Exercise (or dobutamine) echocardiography with focus on transmitral pressure gradient and pulmonary pressure is useful in assessing the nature of symptoms in patients with mitral stenosis still in the grey zone between valve repair and medical treatment after rest evaluation.

Stress Doppler echocardiography for the evaluation of patients with regurgitant lesions.

In very selected cases, when symptoms are discrepant with the severity of the regurgitant lesion, stress echocardiography may prove to be a useful tool for identifying patients with a worse prognosis. Indeed the lack of contractile reserve—failure to increase LV ejection fraction during exercise—unmasks patients with latent LV dysfunction who might be referred for surgery.<sup>315–320</sup> The lack of contractile reserve and a rise in pulmonary artery systolic pressure during exercise >60 mmHg unmasks patients with latent LV dysfunction who might be referred for surgery.<sup>298</sup> Exercise echocardiography has been used to reveal the presence of severe mitral regurgitation with exercise in patients with rheumatic mitral valve disease and only mild mitral stenosis and regurgitation at rest.<sup>315</sup> Similarly, exercise echocardiography is of value in identifying haemodynamically significant dynamic mitral regurgitation in patients with LV systolic dysfunction. In some patients, dynamic mitral regurgitation can account for acute pulmonary oedema and predicts poor outcome. Patients who presented an increase in the effective regurgitant orifice or systolic pulmonary pressure at peak exercise had a higher incidence of morbidity and mortality.<sup>317</sup> As in patients with chronic mitral regurgitation, the development of irreversible LV dysfunction is a major concern in the management of asymptomatic patients with severe aortic regurgitation. In patients with normal function at rest, a stress-induced increase in contractile reserve, following exercise or dobutamine, before surgery predicts improvement in LV function after valve replacement surgery. The usefulness of contractile reserve can be extended to the evaluation of aortic regurgitation patients who have developed LV dysfunction. Any increase in ejection fraction during dobutamine stress echocardiography predicted favourable outcome after surgery and a return to systolic function. Despite these data, the role of stress testing is less well established in patients with aortic regurgitation than in those with mitral regurgitation.

Key point: Stress echocardiography has been shown to be useful for the assessment of regurgitant valve lesions when symptoms do not fit with severity at rest echocardiography.

#### Non-cardiac surgery

Patients undergoing non-cardiac surgery are at significant risk of cardiovascular morbidity and mortality. Perioperative myocardial infarction is the most frequent complication in this respect. Evidence exists that coronary plague rupture, leading to thrombus formation and subsequent vessel occlusion, is the dominant causative mechanism behind such an event, similar to myocardial infarctions occurring in nonsurgical settings. The incidence of plaque rupture is triggered by the perioperative stress response, which includes a cytokine response, catecholamine surge with associated haemodynamic stress, vasospasm, reduced fibrinolytic activity, platelet activation, and consequent hypercoagulability. This mechanism is responsible for half of all adverse perioperative cardiac events. In patients with established coronary artery disease, perioperative infarction may also be caused by a sustained myocardial supply/ demand imbalance due to prolonged tachycardia and increased myocardial contractility. From the epidemiological viewpoint, coronary disease is known to be the leading cause of perioperative mortality and morbidity following vascular and general surgery.<sup>321</sup> The diagnostic/therapeutic corollary of these considerations is that coronary artery disease-and therefore the perioperative risk-in these patients has to be effectively identified preoperatively. In low and intermediate risk patients, with an estimated perioperative cardiac risk of <5%, this can be accurately done with clinical scores (such as Detsky's or Goldman's score), electrocardiography, and rest echocardiography. However,

in patients with an estimated cardiac risk of more than 5% additional ischaemic-provocative tests are recommended. Pharmacological stress echocardiography appears to be the first choice as it combines information on valve abnormalities and myocardial ischaemia. Exercise stress has limitations, due to the limited exercise capacity, mainly related to the indication of surgery such as arthritis and vascular disease. Nuclear scintigraphy has comparable prognostic value with pharmacological stress echocardiography for the identification of stress-induced ischaemia.<sup>322</sup> Experience either with dipyridamole<sup>201-206</sup> or dobutamine<sup>154,160,323-326</sup> unequivocally indicates that these tests have a very high negative predictive value (between 90 and 100%); a negative test is associated with a very low incidence of cardiac events and permits a safe surgical procedure. Usefulness in the risk stratification is high for perioperative events and remains excellent also for long-term follow-up.<sup>156,327</sup> To date, it does not appear reasonable to perform coronary revascularization prior to peripheral vascular surgery in patients with a positive stress echocardiography result, with the exception of those with test results suggestive of left main disease or an equivalent such as two-vessel disease with proximal stenosis in the LAD.<sup>328-330</sup> A more conservative approach—with watchful cardiological surveillance coupled with pharmacological cardioprotection with cardioselective  $\beta$ -blockers and statins-can be adopted in patients with less severe ischaemic responses during stress.<sup>331,332</sup> Risk stratification with pharmacological stress echocardiography should probably be targeted at patients over 70 years of age, with current or previous angina pectoris, and previous myocardial infarction and heart failure. In other patients, the event rate using β-blocker therapy is so low that an indiscriminate risk stratification policy with stress echocardiography is probably untenable.333

Key point: Stress echocardiography is recommended in high-risk patients with a previous history of CAD scheduled for elective high-risk surgical procedures. The test is not recommended in low-to-medium-risk patients.

Stress echocardiography in the emergency department

Stress echo has been performed in the ED with several forms of testing,<sup>172,221,334-341</sup> including exercise,<sup>338-340</sup> dobutamine,<sup>172</sup> and dipyridamole.<sup>221</sup> Studies unanimously show a very high feasibility of stress echo, higher with pharmacologic means than with exercise, with an excellent safety profile, and with very high negative predictive value of stress echo results. One study reported the similar prognostic accuracy of stress echo and stress SPECT scintigraphy performed simultaneously in the same patient.<sup>339</sup> It is important to note that the rate of positivity in the screened population varied considerably, from 3 to 45%. When the selection criterion is any form of 'chest pain', typical or atypical, a very low positivity rate may be expected. If only patients with high-to-intermediate clinical risk are screened, the rate of positivity may be substantially higher.<sup>340</sup> Patients with positive stress echo have underlying coronary artery disease and should be admitted to the CCU. The efficacy of this algorithm has been shown not only in single-center experiences but also in large-scale, multicentre validation of the SPEED trial, which analysed more than 500 patients recruited from six centres from three different countries.<sup>221</sup> The negative predictive value of a negative algorithm is very high (99%). However, there are

occasional patients with a negative stress test and early readmission for acute coronary syndromes. The used algorithms currently in the ED certainly minimize the causes of error, but cannot unmask every substrate of myocardial ischaemia. The quest for the 'optimal' algorithm in the ED will certainly continue in the coming years, but rest and stress echo in the ED are here to stay.

Key point: Stress echocardiography is recommended in patients with chest pain admitted to the ER for risk stratification purposes—especially when ECG stress test is submaximal, not feasible, or non-diagnostic.

## Contraindications

A poor acoustic window makes any form of stress echocardiography unfeasible to perform. However, a difficult resting echocardiography greatly increases the probability of obtaining no interpretable study results during exercise and should be an indication for the less technically demanding pharmacological stress echocardiography. However, this limitation of stress echocardiography today should not exceed 5% of all referrals. With new transducer technology using harmonic imaging and the use of intravenous contrast agents for LV opacification (discussed later), optimal endocardial border delineation is achievable in the vast majority of patients and should be available in every stress echo laboratory. Specific contraindications to dipyridamole (or adenosine) echocardiography include the presence of severe conduction disturbances, since adenosine can cause transient block at the atrio-ventricular node and severe bronchopneumopathic disease requiring chronic xantine therapy, since adenosine is a powerful bronchoconstrictor. Patients with resting systolic blood pressure under 100 mmHg generally should not receive dipyridamole and caution should be taken with dobutamine. In fact, dobutamine causes an increase in systolic blood pressure in the majority of patients but can also cause a decrease in systolic blood pressure in some patients. Dipyridamole usually causes a modest decrease in systolic blood pressure of 10-20 mmHg, but occasionally causes more severe decrease. Adenosine is the preferred option because of its rapid halflife (<10 s) in patients with unstable carotid artery disease. Significant hypertension and prolonged hypotension should be avoided in these patients, rendering adenosine the agent of choice. Patients who do not achieve the target heart rate with dobutamine alone or inducible ischaemia with dipyridamole alone are commonly administered atropine. Atropine in this setting is a risk only for closed-angle glaucoma patients, a minority of those with glaucoma. Severe prostatic disease is also a contraindication to atropine use.

# New technologies applied to stress echocardiography

The state-of-the art diagnosis of ischaemia in stress echocardiography remains the eyeballing interpretation of regional wall motion in black and white cine-loops. Many new signs have been proposed but not fully validated in their clinical meaning: reduced coronary regional perfusion defect by contrast echo, reduced coronary flow reserve, increased echodensity and reduced regional cyclic variation by tissue characterization, altered tissue Doppler imaging and its derivatives and colour-kinesis, and anatomical M-Mode and 3D echo. These techniques have exciting potential to clinically describe pathophysiological parameters located upstream in the ischaemic cascade when compared with regional wall motion abnormalities and to establish the diagnosis of myocardial ischaemia in a more quantitative basis.

At present, there is no easy solution to the need to quantify regional function as the problem is complicated by issues of translational motion, tethering, torsional movement, image quality, and so on.<sup>342</sup> With new technologies, like new drugs, large-scale experience should be gathered before accepting a catchy description promoted by the marketing offices as proven. Like new tests, new technologies should be viewed critically in the present era of cost-effectiveness.

### Contrast-enhanced echocardiography

The development of contrast media in echocardiography has been slow. In the past decade, transpulmonary contrast agents have become commercially available for clinical use. The approved indication for the use of contrast echocardiography currently lies in improving endocardial border delineation in patients in whom adequate imaging is difficult or suboptimal.<sup>343</sup> In coronary artery disease patients, in whom particular attention should be focused on regional myocardial contraction, clear endocardial definition is crucial. Intravenous contrast agents can improve endocardial delineation at rest<sup>343</sup> and with stress.<sup>344</sup> Training is needed to ensure accurate interpretation of the contrast-enhanced images. When ultrasound contrast agents are used, contrast-specific imaging modalities should be used. The ability of contrast echocardiography to supplement wall motion information by providing information on perfusion can add additional diagnostic value to stress echocardiography.

### Real-time three-dimensional imaging

Technological advances in transducer and computer technology have led to the recent introduction of real-time 3D echocardiography. Similar to 2D echocardiography, contrast echocardiography can be used for enhancement of endocardial border definition and possibly for myocardial perfusion. Initial studies with 3D echocardiography during stress echocardiography have been encouraging;<sup>345,346</sup> however, no data are available on the additional value of this technique over conventional wall motion interpretation. Matrix probes used for real-time 3D echocardiography offer the unique feature of recording all LV segments simultaneously, which may be advantageous for stress studies.

### TDI and derivatives

Tissue Doppler imaging permits the quantitative and reproducible assessment of myocardial velocity and deformation. Limited signal quality and a learning curve require special expertise from the user. Although velocity measurements need regional normal values or complex models for interpretation, it could be shown that the newly occurring post-systolic shortening—a known sign of regional ischaemia—can be recognizable with deformation imaging and used for diagnosing ischaemia. No data currently demonstrate the superiority of quantitative techniques over conventional wall motion analysis for the assessment of viable and ischaemic myocardium.<sup>347-351</sup>

Key point: No new technology application to stress echocardiography is routinely recommended except for contrast for endocardial border enhancement, which should be used whenever there are suboptimal resting or peak stress images. Intravenous contrast for LV opacification improves endocardial border definition and may salvage an otherwise suboptimal study.

# Comparison with competing techniques: cost and risk assessment

Given the many factors affecting the value of diagnostic accuracy, reliable information on the relative value of different tests can only be gained by studying an adequate number of patients in head-to-head comparison under the same conditions. When compared with standard exercise electrocardiography testing, stress echocardiography has an advantage in terms of sensitivity and a particularly impressive advantage in terms of specificity.

In recent guidelines, the advantages of stress echocardiography over perfusion scintigraphy include higher specificity, greater versatility, greater convenience, and lower cost.352 The advantages of stress perfusion imaging include a higher technical success rate, higher sensitivity (especially for single-vessel disease involving the left circumflex), better accuracy when multiple resting LV wall motion abnormalities are present, and a more extensive database for the evaluation of prognosis.<sup>352,353</sup> The ESC Guidelines on stable angina conclude that 'On the whole, stress echo and stress perfusion scintigraphy, whether using exercise or pharmacological stress (inotropic or vasodilator), have very similar applications. The choice as to which is employed depends largely on local facilities and expertise'.<sup>296</sup> Cardiac magnetic resonance (CMR) is the latest technique to enter the field of cardiac imaging.354-358 The advantages of the technique are related to the absence of ionizing radiation, at the price of higher costs and lower availability when compared with echocardiography. Despite the high costs, the time of image acquistion, safety profile, and low availability makes CMR an excellent option only when stress echocardiography is inconclusive or not feasible.359

The high cost of stress imaging procedures warrants some financial justification, and three arguments have been proposed. First, a negative stress imaging test implies such a low risk of an event that revascularization could not be justified on prognostic grounds. Secondly, compared with simple stress testing, the use of imaging tests in particular situations has been shown to reduce downstream costs (both diagnostic and therapeutic). Thirdly, several studies have shown that in comparison with coronary angiography (where the detection of coronary stenoses seems to lead inexorably to coronary intervention), decision-making based on functional testing is associated with similar outcomes at lower levels of downstream cost. On the basis of this large body of evidence assessing the comparable accuracy of stress echo and perfusion scintigraphy, the choice of one test over the other will depend on the overall biological risk related to the use of radiations. This is recommended by the executive European Law (1997) and the European Commission Medical Imaging Guidelines (2001).

EU Medical Imaging Guidelines and the European law (Euratom directive 97/43) state that a radiological (and medico-nuclear) examination can be performed only 'when it cannot be replaced by other techniques that do not employ ionising radiation' and it should always be justified (article 3: 'if an exposure cannot be justified it should be prohibited'). At patient level, the effective dose of a single nuclear cardiology stress imaging scan ranges from 10 to 27 mSv (with dual isotope imaging protocol). The corresponding equivalent dose exposure is 500 chest X-rays (sestamibi), 1200 chest X-rays (Thallium), and 1300 chest X-rays (dual isotope protocol). According to the latest and most authoritative estimates of BEIR VII, the estimated risk of cancer for a middle-aged patient ranges from 1 in 1000 (for a sestamibi) to 1 in 400 (for a dual isotope scan). Therefore, in an integrated risk-benefit balance, stress echo has shown advantages when compared with imaging techniques such as scintigraphy. 360-363

Key point: Stress echocardiography should be preferred due to it lower cost, wider availability and—most importantly—for the radiation-free nature. Stress scintigraphy offers similar information to stress echocardiography, but with a radiation burden between 600 and 1300 chest X-rays for every single stress scintigraphy. This poses a significant biological risk both for the individual and for the society, since small individual risks multiplied by millions stress tests per year become a significant population burden.

### The training issue

It is not reasonable to begin using stress echocardiography without a complete training in transthoracic echocardiography, and the EAE accreditation exam is highly recommended. The basic skills required for imaging the heart under resting conditions do not differ substantially from those required for imaging the same heart from the same projections during stress. The diagnostic accuracy of an experienced echocardiographer who is an absolute beginner in stress echocardiography is more or less equivalent to that achieved by tossing a coin. However, 100 stress echocardiographic studies are more than adequate to build the individual learning curve and reach the plateau of diagnostic accuracy.<sup>364</sup> It is wise to do the following: start with low-dose tests for viability and later progress to tests for ischaemia; start with safer and easier vasodilator tests and later progress to adrenergic stresses; and start with pharmacological, and then progress to physical exercise stress echocardiography. In the case of a patient with a known or suspected infarction, no echocardiographer would make the diagnosis of presence, site, and extension of dyssynergy on the basis of a single cardiac cycle in one view from only one approach: the dyssynergy can be highly localized, and some regions can be adequately visualized only in some projections. An important general rule of stress echocardiography stems from an obvious fact: all views that can be obtained should be obtained both in resting conditions and during stress. It is also evident that the temporal sampling must be continuous so that the exact ischaemia-free stress time can be determined and the stress immediately stopped as soon as an obvious dyssynergy develops. Today, the interpretation of stress echocardiography is by necessity qualitative and subjective. Diagnostic accuracy is not only a function of experience; for a given diagnostic

accuracy, every observer has his/her own sensitivity-specificity curve: there are 'over-readers' (high sensitivity, low specificity) and 'underreaders' (low sensitivity, high specificity), depending on whether images are aggressively or conservatively interpreted as abnormal. Many studies are unquestionably negative or positive; still, there is a 'grey zone' of interpretable tests in which the visualization of some regions can be suboptimal and the cardiologist's level of experience in interpreting the test is critical for a correct reading. Interobserver variability is certainly a common problem in medicine, and in cardiology variability can be substantial with almost all diagnostic methods, including resting electrocardiography, <sup>365</sup> exercise electrocardiography, <sup>366</sup> per-fusion scintigraphy, <sup>367</sup> and coronary angiography. <sup>368</sup> There are many precautions that may minimize variability, providing not only high accuracy but also better reproducibility. These parameters are related to the physician interpreting the study, the technology used, the stress employed, and the patient under study. Variability will be substantially reduced if one agrees in advance not to consider minor degrees of hypokinesis, since mild hypokinesis is a normal variant under most stresses and a finding widely overlapping between a normal and a diseased population.<sup>369-372</sup> The inclusion among positivity criteria of isolated asynergy of basal-infero-lateral or basal-infero-septal segments will also inflate variability. Obviously, the inclusion of patients with resting images of borderline quality or the use of stresses degrading image quality will also dilate variability, which is tightly linked to the quality of the images. Other factors, including new technologies such as tissue Doppler have a potential to reduce variability.<sup>373</sup> Digital acquisition may improve reproducibility.<sup>371</sup> In patients with a difficult acoustic window, native second harmonic imaging and the use of contrast agents help to improve accuracy and reduce variability.<sup>375,376</sup> Finally, the single most important factor deflating variability is a specific course of training in a large-volume stress echocardiography lab with exposure to joint reading<sup>376</sup> and *a priori* development of standardized<sup>377</sup> and conservative<sup>378</sup> reading criteria.

Key point: It is recommended to perform at least 100 exams under the supervision of an expert reader in a high-volume laboratory, and ideally with the possibility of angiographic verification, before starting stress echocardiography on a routine basis. Maintenance of competence requires at least 100 stress echo exams per year.

Conflict of interest: none declared

### Funding

Funding has been provided by the European Association of Echocardiography.

## References

- Tennant R, Wiggers CJ. The effects of coronary occlusion on myocardial contraction. Am J Physiol 1935;112:351–61.
- Theroux P, Franklin D, Ross J Jr, Lemper WS. Regional myocardial function during acute coronary artery occlusion and its modification by pharmacologic agents in the dog. *Circ Res* 1974;34:896–908.
- Kerber RE, Abboud FM. Echocardiographic detection of regional myocardial infarction. An experimental study. *Circulation* 1973;47:997-1005.
- Sugishita Y, Koseki S, Matsuda M, Tamura T, Yamaguchi I, Ito I. Dissociation between regional myocardial dysfunction and ECG changes during myocardial ischaemia induced by exercise in patients with angina pectoris. *Am Heart J* 1983;106:1–8.

- Distante A, Rovai D, Picano E, Moscarelli E, Palombo C, Morales MA *et al.* Transient changes in left ventricular mechanics during attacks of Prinzmetal's angina: an M-mode echocardiographic study. *Am Heart J* 1984; 107:465–70.
- Picano E, Distante A, Masini M, Morales MA, Lattanzi F, L'Abbate A. Dipyridamole-echocardiography test in effort angina pectoris. Am J Cardiol 1985;56:452–6.
- Pierard LA, De Landsheere CM, Berthe C, Rigo P, Kulbertus HE. Identification of viable myocardium by echocardiography during dobutamine infusion in patients with myocardial infarction after thrombolytic therapy: comparison with positron emission tomography. J Am Coll Cardiol 1990;15:1021–31.
- Wann LS, Faris JV, Childress RH, Dillon JC, Weyman AE, Feigenbaum H. Exercise cross-sectional echocardiography in ischaemic heart disease. *Circulation* 1979;60:1300–8.
- Picano E, Mathias W Jr, Pingitore A, Bigi R, Previtali M. Safety and tolerability of dobutamine-atropine stress echocardiography: a prospective, multicentre study. Echo Dobutamine International Cooperative Study Group. Lancet 1994;344:1190-2.
- Picano E, Sicari R, Landi P, Cortigiani L, Bigi R, Coletta C *et al.* Prognostic value of myocardial viability in medically treated patients with global left ventricular dysfunction early after an acute uncomplicated myocardial infarction: a dobutamine stress echocardiographic study. *Circulation* 1998;98:1078-84.
- Council Directive 97/43/Euratom of 30 June 1997 on health protection of individuals against the dangers of ionising radiation in relation to medical exposure, and repealing Directive 84/466/Euratom. Official Journal L 1997;180:22-7.
- European Commission Referral Guidelines for imaging. Radiat Prot 2001; 118:1-125. http://europa.eu.int/comm/environment/radprot/118/rp-118-en.pdf (28 July 2007).
- Picano E. Sustainability of medical imaging. Education and debate. BMJ 2004;328:578-80.
- Picano E, Pasanisi E, Brown J, Marwick TH. A gatekeeper for the gatekeeper; inappropriate referrals to stress echocardiography. Am Heart J 2007;154:126-32.
- Amis ES Jr, Butler PF, Applegate KE, Birnbaum SB, Brateman LF, Hevezi JM *et al.* American College of Radiology white paper on radiation dose in medicine. J Am Coll Radiol 2007;4:272–84.
- Gibbons RJ. Leading the elephant out of the corner: the future of health care: presidential address at the American Heart Association 2006 scientific sessions. *Circulation* 2007;115:2221–30.
- Picano E. Informed consent in radiological and nuclear medicine examinations. How to escape from a communication Inferno. Education and debate. *BMJ* 2004;**329**:578–80.
- Picano E. Stress echocardiography: a historical perspective. Special article. Am J Med 2003;114:126–30.
- 19. Picano E. *Stress Echocardiography.* 4th ed. Heidelberg, Germany: Springer Verlag; 2003.
- Picano E. Dipyridamole-echocardiography test: historical background and physiologic basis. *Eur Heart J* 1989;10:365–76.
- 21. Ross J Jr. Mechanisms of regional ischaemia and antianginal drug action during exercise. *Prog Cardiovasc Dis* 1989;31:455–66.
- Gallagher KP, Matsuzaki M, Koziol JA, Kemper WS, Ross J Jr. Regional myocardial perfusion and wall thickening during ischaemia in conscious dogs. *Am J Physiol* 1984;247:H727–38.
- Picano E, Lattanzi F, Masini M, Distante A, L'Abbate A. Usefulness of a high-dose dipyridamole-echocardiography test for diagnosis of syndrome X. Am J Cardiol 1987;60:508–12.
- Kaski JC, Rosano GM, Collins P, Nihoyannopoulos P, Maseri A, Poole-Wilson PA. Cardiac syndrome X: clinical characteristics and left ventricular function. Long-term follow-up study. J Am Coll Cardiol 1995;25:807–14.
- Palinkas A, Toth E, Amyot R, Rigo F, Venneri L, Picano E. The value of ECG and echocardiography during stress testing for identifying systemic endothelial dysfunction and epicardial artery stenosis. *Eur Heart J* 2002; 23:1587–95.
- Camici PG, Gistri R, Lorenzoni R, Sorace O, Michelassi C, Bongiorni MG et al. Coronary reserve and exercise ECG in patients with chest pain and normal coronary angiograms. *Circulation* 1992;86:179-86.
- Nihoyannopoulos P, Kaski J-C, Crake T, Maseri A. Absence of myocardial dysfunction during stress in patients with syndrome X. J Am Coll Cardiol 1991;18:1463–70.
- Picano E, Palinkas A, Amyot R. Diagnosis of myocardial ischaemia in hypertensive patients. J Hypertens 2001;19:1177–83.

- Picano E, Lattanzi F, Masini M, Distante A, L'Abbate A. High dose dipyridamole echocardiography test in effort angina pectoris. J Am Coll Cardiol 1986;8:848–54.
- Berthe C, Pierard LA, Hiernaux M, Trotteur G, Lempereur P, Carlier J et al. Predicting the extent and location of coronary artery disease in acute myocardial infarction by echocardiography during dobutamine infusion. Am J Cardiol 1986;58:1167-72.
- Mazeika P, Nihoyannopoulos P, Joshi J, Oakley CM. Evaluation of dipyridamole-Doppler echocardiography for detection of myocardial ischaemia and coronary artery disease. Am J Cardiol 1991;68:478–84.
- Geleijnse ML, Fioretti PM, Roelandt JR. Methodology, feasibility, safety and diagnostic accuracy of dobutamine stress echocardiography. J Am Coll Cardiol 1997;30:595–606.
- Picano E. Stress echocardiography. From pathophysiologic toy to diagnostic tool. *Circulation* 1992;85:1604–12.
- 34. Pingitore A, Picano E, Colosso MQ, Reisenhofer B, Gigli G, Lucarini AR et al. The atropine factor in pharmacologic stress echocardiography. Echo Persantine (EPIC) and Echo Dobutamine International Cooperative (EDIC) Study Groups. J Am Coll Cardiol 1996;27:1164–70.
- 35. Picano E, Bedetti G, Varga A, Cseh E. The comparable diagnostic accuracies of dobutamine-stress and dipyridamole-stress echocardiographies: a meta-analysis. *Coron Artery Dis* 2000;11:151–9.
- Picano E, Molinaro S, Pasanisi E. The diagnostic accuracy of pharmacological stress echo: a meta-analysis. *Cardiovasc Ultrasound* 2008;6:30.
- Mazeika P, Nihoyannopoulos P, Joshi J, Oakley CM. Uses and limitations of high-dose dipyridamole stress echocardiography for evaluation of coronary artery disease. Br Heart J 1992;67:144–9.
- Senior R, Lahiri A. Enhanced detection of myocardial ischaemia by stress dobutamine echocardiography utilizing the 'biphasic' response of wall thickening during low and high dose dobutamine infusion. J Am Coll Cardiol 1995;26:26–32.
- Arnese M, Fioretti PM, Cornel JH, Postma-Tjoa J, Reijs AE, Roelandt JR. Akinesis becoming dyskinesis during high-dose dobutamine stress echocardiography: a marker of myocardial ischaemia or a mechanical phenomenon? Am J Cardiol 1994;73:896–9.
- Senior R, Kenny A, Nihoyannopoulos P. Stress echocardiography for assessing myocardial ischaemia and viable myocardium. *Heart* 1997; 78:12–8.
- Tsoukas A, Ikonomidis I, Cokkinos P, Nihoyannopoulos P. Significance of persistent left ventricular dysfunction during recovery after dobutamine stress echocardiography. J Am Coll Cardiol 1997;30:621–6.
- 42. Cerqueira MD, Weissman NJ, Dilsizian V, Jacobs AK, Kaul S, Laskey WK et al. American Heart Association Writing Group on Myocardial Segmentation and Registration for Cardiac Imaging. Standardized myocardial segmentation and nomenclature for tomographic imaging of the heart: a statement for healthcare professionals from the Cardiac Imaging Committee of the Council on Clinical Cardiology of the American Heart Association. *Circulation* 2002;**105**:539–42.
- Dal Porto R, Faletra F, Picano E, Pirelli S, Moreo A, Varga A. Safety, feasibility, and diagnostic accuracy of accelerated high-dose dipyridamole stress echocardiography. *Am J Cardiol* 2001;87:520–4.
- 44. Picano E, Alaimo A, Chubuchny V, Plonska E, Baldo V, Baldini U et al. Noninvasive pacemaker stress echocardiography for diagnosis of coronary artery disease: a multicenter study. J Am Coll Cardiol 2002;40: 1305–10.
- Song JK, Park SW, Kim JJ, Doo YC, Kim WH, Park SJ et al. Values of intravenous ergonovine test with two-dimensional echocardiography for diagnosis of coronary artery spasm. J Am Soc Echocardiogr 1994;7: 607–15.
- Song JK, Lee SJ, Kang DH, Cheong SS, Hong MK, Kim JJ et al. Ergonovine echocardiography as a screening test for diagnosis of vasospastic angina before coronary angiography. J Am Coll Cardiol 1996;27:1156–61.
- Armstrong WF, O'Donnell J, Ryan T, Feigenbaum H. Effect of prior myocardial infarction and extent and location of coronary artery disease on accuracy of exercise echocardiography. J Am Coll Cardiol 1987;10: 531–8.
- Crouse LJ, Harbrecht JJ, Vacek JL, Rosamond TL, Kramer PH. Exercise echocardiography as a screening test for coronary artery disease and correlation with coronary angiography. *Am J Cardiol* 1991;67:1213–8.
- 49. Quinones MA, Verani MS, Haichin RM, Mahmarian JJ, Suarez J, Zoghbi WA. Exercise echocardiography versus thallium-201 singlephoton emission computed tomography in evaluation of coronary artery disease: analysis of 292 patients. *Circulation* 1992;85:1026–31.
- Marwick TH, Nemec JJ, Pashkow FJ, Stewart WJ, Salcedo EE. Accuracy and limitations of exercise echocardiography in a routine clinical setting. J Am Coll Cardiol 1992;19:74–81.

- Beleslin BD, Ostojic M, Stepanovic J, Djordjevic-Dikic A, Stojkovic S, Nedeljkovic M et al. Stress echocardiography in the detection of myocardial ischaemia. Head-to-head comparison of exercise, dobutamine, and dipyridamole tests. *Circulation* 1994;90:1168–76.
- Marangelli V, Iliceto S, Piccinni G, De Martino G, Sorgente L, Rizzon P. Detection of coronary artery disease by digital stress echocardiography: comparison of exercise, transesophageal atrial pacing and dipyridamole echocardiography. J Am Coll Cardiol 1994;24:117–24.
- 53. Marwick TH, Anderson T, Williams MJ, Haluska B, Melin JA, Pashkow F *et al.* Exercise echocardiography is an accurate and cost-efficient technique for detection of coronary artery disease in women. *J Am Coll Cardiol* 1995;26:335-41.
- 54. Tawa CB, Baker WB, Kleiman NS, Trakhtenbroit A, Desir R, Zoghbi WA. Comparison of adenosine echocardiography, with and without isometric handgrip, to exercise echocardiography in the detection of ischaemia in patients with coronary artery disease. J Am Soc Echocardiogr 1996;9: 33-43.
- Roger VL, Pellikka PA, Bell MR, Chow CW, Bailey KR, Seward JB. Sex and test verification bias. Impact on the diagnostic value of exercise echocardiography. *Circulation* 1997;95:405–10.
- 56. Galanti G, Sciagra R, Comeglio M, Taddei T, Bonechi F, Giusti F et al. Diagnostic accuracy of peak exercise echocardiography in coronary artery disease: comparison with thallium-201 myocardial scintigraphy. Am Heart J 1991;122:1609–16.
- Pozzoli MM, Salustri A, Sutherland GR, Tuccillo B, Tijssen JG, Roelandt JR *et al.* The comparative value of exercise echocardiography and 99 m Tc MIBI single photon emission computed tomography in the diagnosis and localization of myocardial ischaemia. *Eur Heart J* 1991; 12:1293–9.
- Hoffmann R, Lethen H, Kleinhans E, Weiss M, Flachskampf FA, Hanrath P. Comparative evaluation of bicycle and dobutamine stress echocardiography with perfusion scintigraphy and bicycle exercise for identification of coronary artery disease. *Am J Cardiol* 1993;72:555–9.
- Bjornstad K, Aakhus S, Hatle L. Comparison of digital dipyridamole stress echocardiography and upright bicycle stress echocardiography for identification of coronary artery stenosis. *Cardiology* 1995;86: 514–20.
- Hecht HS, DeBord L, Sotomayor N, Shaw R, Dunlap R, Ryan C. Supine bicycle stress echocardiography: peak exercise imaging is superior to postexercise imaging. J Am Soc Echocardiogr 1993;6:265–71.
- Luotolahti M, Saraste M, Hartiala J. Exercise echocardiography in the diagnosis of coronary artery disease. Ann Med 1996;28:73-7.
- Picano E, Lattanzi F, Masini M, Distante A, L'Abbate A. Comparison of high-dose dipyridamole-echocardiography test and exercise 2-D echocardiography for diagnosis of coronary artery disease. *Am J Cardiol* 1987;59:539-42.
- Cohen JL, Ottenweller JE, George AK, Duvvuri S. Comparison of dobutamine and exercise echocardiography for detecting coronary artery disease. *Am J Cardiol* 1993;72:1226–31.
- 64. Dagianti A, Penco M, Agati L, Sciomer S, Dagianti A, Rosanio S et al. Stress echocardiography: comparison of exercise, dipyridamole and dobutamine in detecting and predicting the extent of coronary artery disease. J Am Coll Cardiol 1995;26:18–25.
- 65. Badruddin SM, Ahmad A, Mickelson J, Abukhalil J, Winters WL, Nagueh SF et al. Supine bicycle versus posttreadmill exercise echocardiography in the detection of myocardial ischaemia: a randomized single-blind crossover trial. J Am Coll Cardiol 1999;33:1485–90.
- 66. Lancellotti P, Hoffer EP, Pierard LA. Detection and clinical usefulness of a biphasic response during exercise echocardiography early after myocardial infarction. J Am Coll Cardiol 2003;41:1142–7.
- Cohen JL, Greene TO, Ottenweller J, Binenbaum SZ, Wilchfort SD, Kim CS. Dobutamine digital echocardiography for detecting coronary artery disease. *Am J Cardiol* 1991;67:1311–8.
- Sawada SG, Segar DS, Ryan T, Brown SE, Dohan AM, Williams R et al. Echocardiographic detection of coronary artery disease during dobutamine infusion. *Circulation* 1991;83:1605–11.
- McNeill AJ, Fioretti PM, el-Said SM, Salustri A, Forster T, Roelandt JR. Enhanced sensitivity for detection of coronary artery disease by addition of atropine to dobutamine stress echocardiography. *Am J Cardiol* 1992; 70:41–6.
- Salustri A, Fioretti PM, McNeill AJ, Pozzoli MM, Roelandt JR. Pharmacological stress echocardiography in the diagnosis of coronary artery disease and myocardial ischaemia: a comparison between dobutamine and dipyridamole. *Eur Heart J* 1992;13:1356–62.

- Mazeika PK, Nadazdin A, Oakley CM. Dobutamine stress echocardiography for detection and assessment of coronary artery disease. J Am Coll Cardiol 1992;19:1203–119.
- Marcovitz P, Armstrong WF. Accuracy of dobutamine stress echocardiography in detecting coronary artery disease. Am J Cardiol 1992;69: 1269–72.
- Epstein M, Gin K, Sterns L, Pollick C. Dobutamine stress echocardiography: initial experience of a Canadian center. *Can J Cardiogr* 1992;8: 273–9.
- Martin TW, Seaworth JF, Johns JP, Pupa LE, Condos WR. Comparison of adenosine, dipyridamole and dobutamine in stress echocardiography. *Ann Intern Med* 1992;116:190–6.
- Segar DS, Brown SE, Sawada SG, Ryan T, Feigenbaum H. Dobutamine stress echocardiography: correlation with coronary lesion severity as determined by quantitative angiography. J Am Coll Cardiol 1992;19: 1197–202.
- 76. Gunalp B, Dokumaci B, Uyan C, Vardareli E, Isik E, Bayhan H *et al.* Value of dobutamine technetium-99 m-sestamibi SPECT and echocardiography in the detection of coronary artery disease compared with coronary angiography. *J Nucl Med* 1993;34:889–94.
- 77. Forster T, McNeill AJ, Salustri A, Reijs AE, el-Said ES, Roelandt JR et al. Simultaneous dobutamine stress echocardiography and technetium-99 m isonitrile single-photon emission computed tomography in patients with suspected coronary artery disease. J Am Coll Cardiol 1993;21: 1591–6.
- Takeuchi M, Araki M, Nakashima Y, Kuroiwa A. Comparison of dobutamine stress echocardiography and stress thallium-201 single-photon emission computed tomography for detecting coronary artery disease. J Am Soc Echocardiogr 1993;6:593–602.
- Baudhuin T, Marwick T, Melin J, Wijns W, D'Hondt AM, Detry JM. Diagnosis of coronary artery disease in elderly patients: safety and efficacy of dobutamine echocardiography. *Eur Heart J* 1993;14:799–803.
- Marwick T, D'Hondt AM, Baudhuin T, Willemart B, Wijns W, Detry JM et al. Optimal use of dobutamine stress for the detection and evaluation of coronary artery disease: combination with echocardiography scintigraphy or both? J Am Coll Cardiol 1993;22:159-67.
- Marwick T, Willemart B, D'Hondt AM, Baudhuin T, Wijns W, Detry JM et al. Selection of the optimal nonexercise stress for the evaluation of ischaemic regional myocardial dysfunction and malperfusion. Comparison of dobutamine and adenosine using echocardiography and 99mTc-MIBI single photon emission computed tomography. *Circulation* 1993;87:345–35.
- Sharp SM, Sawada SG, Segar DS, Ryan T, Kovacs R, Fineberg NS *et al.* Dobutamine stress echocardiography: detection of coronary artery disease in patients with dilated cardiomyopathy. *J Am Coll Cardiol* 1994;24:934–9.
- Afridi I, Quinones MA, Zoghbi WA, Cheirif J. Dobutamine stress echocardiography: sensitivity, specificity, and predictive value for future cardiac events. *Am Heart J* 1994;**127**:1510–5.
- Marwick TH, D'Hondt AM, Mairesse GH, Baudhuin T, Wijns W, Detry JM et al. Comparative ability of dobutamine and exercise stress in inducing myocardial ischaemia in active patients. Br Heart J 1994;72:31–8.
- Mairesse GH, Marwick TH, Vanoverschelde JL, Baudhuin T, Wijns W, Melin JA *et al.* How accurate is dobutamine stress electrocardiography for detection of coronary artery disease? Comparison with twodimensional echocardiography and technetium-99 m methoxyl isobutyl isonitrile (MIBI) perfusion scintigraphy. J Am Coll Cardiol 1994;24: 920-7.
- Sahin M, Karakelleoglu S, Alp N, Atesal S, Senocak H. Diagnostic value of dobutamine stress echocardiography in coronary artery disease. *Thorac Cardiovasc Surg* 1994;42:285–9.
- Senior R, Sridhara BS, Anagnostou E, Handler C, Raftery EB, Lahiri A. Synergistic value of simultaneous stress dobutamine sestamibi single-photon-emission computerized tomography and echocardiography in the detection of coronary artery disease. *Am Heart J* 1994; 128:713–8.
- Reis G, Marcovitz PA, Leichtman AB, Merion RM, Fay WP, Werns SW et al. Usefulness of dobutamine stress echocardiography in detecting coronary artery disease in end-stage renal disease. Am J Cardiol 1995;75:707–10.
- Mairesse GH, Marwick TH, Arnese M, Vanoverschelde JL, Cornel JH, Detry JM *et al.* Improved identification of coronary artery disease in patients with left bundle branch block by use of dobutamine stress echocardiography and comparison with myocardial perfusion tomography. *Am J Cardiol* 1995;76:321–5.
- 90. Ho FM, Huang PJ, Liau CS, Lee FK, Chieng PU, Su CT *et al.* Dobutamine stress echocardiography compared with dipyridamole thallium-201

single-photon emission computed tomography in detecting coronary artery disease. *Eur Heart J* 1995;16:570–5.

- Daoud EG, Pitt A, Armstrong WF. Electrocardiographic response during dobutamine stress echocardiography. Am Heart J 1995;129:672-7.
- Derumeaux G, Redonnet M, Mouton-Schleifer D, Bessou JP, Cribier A, Saoudi N et al. Dobutamine stress echocardiography in orthotopic heart transplant recipients. VACOMED Research Group. J Am Coll Cardiol 1995;25:1665–72.
- 93. Schroder K, Voller H, Dingerkus H, Munzberg H, Dissmann R, Linderer T et al. Comparison of the diagnostic potential of four echocardiographic stress tests shortly after acute myocardial infarction: submaximal exercise, transesophageal atrial pacing, dipyridamole, and dobutamineatropine. Am J Cardiol 1996;77:909-14.
- Hoffmann R, Lethen H, Falter F, Flachskampf FA, Hanrath P. Dobutamine stress echocardiography after coronary artery bypass grafting. Transthoracic vs biplane transoesophageal imaging. *Eur Heart J* 1996;17:222–9.
- 95. Kisacik HL, Ozdemir K, Altinyay E, Oguzhan A, Kural T, Kir M *et al.* Comparison of exercise stress testing with simultaneous dobutamine stress echocardiography and technetium-99 m isonitrile single-photon emission computerized tomography for diagnosis of coronary artery disease. *Eur Heart J* 1996;17:113–9.
- 96. Elhendy A, yan Domburg RT, Roelandt JR, Geleijnse ML, Cornel JH, el-Said GM et al. Accuracy of dobutamine stress echocardiography for the diagnosis of coronary artery stenosis in patients with myocardial infarction: the impact of extent and severity of left ventricular dysfunction. *Heart* 1996;**76**:123-8.
- Ling LH, Pellikka PA, Mahoney DW, Oh JK, McCully RB, Roger VL et al. Atropine augmentation in dobutamine stress echocardiography: role and incremental value in a clinical practice setting. J Am Coll Cardiol 1996;28:551–7.
- Takeuchi M, Sonoda S, Miura Y, Kuroiwa A. Comparative diagnostic value of dobutamine stress echocardiography and stress thallium-201 single-photon-emission computed tomography for detecting coronary artery disease in women. *Coron Artery Dis* 1996;7:831–5.
- Wu CC, Ho YL, Kao SL, Chen WJ, Lee CM, Chen MF *et al*. Dobutamine stress echocardiography for detecting coronary artery disease. *Cardiology* 1996;87:244–9.
- 100. Ethendy A, Geleijnse ML, Roelandt JR, van Domburg RT, Ten Cate FJ, Nierop PR *et al.* Comparison of dobutamine stress echocardiography and 99 m-technetium sestamibi SPECT myocardial perfusion scintigraphy for predicting extent of coronary artery disease in patients with healed myocardial infarction. *Am J Cardiol* 1997;**79**:7–12.
- Hennessy TG, Codd MB, McCarthy C, Kane G, McCann HA, Sugrue DD. Dobutamine stress echocardiography in the detection of coronary artery disease in a clinical practice setting. *Int J Cardiol* 1997;62:55–62.
- 102. Bigi R, Galati A, Curti G, Coletta C, Barlera S, Partesana N et al. Prognostic value of residual ischaemia assessed by exercise electrocardiography and dobutamine stress echocardiography in low-risk patients following acute myocardial infarction. Eur Heart J 1997;18:1873-81.
- 103. Hennessy TG, Codd MB, Kane G, McCarthy C, McCann HA, Sugrue DD. Dobutamine stress echocardiography in the detection of coronary artery disease: importance of the pretest likelihood of disease. Am Heart J 1997;134:685–92.
- Hennessy TG, Codd MB, Kane G, McCarthy C, McCann HA, Sugrue DD. Evaluation of patients with diabetes mellitus for coronary artery disease using dobutamine stress echocardiography. *Coron Artery Dis* 1997;8:171-4.
- 105. Smart SC, Knickelbine T, Stoiber TR, Carlos M, Wynsen JC, Sagar KB. Safety and accuracy of dobutamine-atropine stress echocardiography for the detection of residual stenosis of the infarct-related artery and multivessel disease during the first week after acute myocardial infarction. *Circulation* 1997;95:1394-401.
- 106. Elhendy A, Geleijnse ML, van Domburg RT, Nierop PR, Poldermans D, Bax JJ *et al.* Gender differences in the accuracy of dobutamine stress echocardiography for the diagnosis of coronary artery disease. *Am J Cardiol* 1997;**80**:1414–8.
- 107. Hennessy TG, Codd MB, Hennessy MS, Kane G, McCarthy C, McCann HA et al. Comparison of dobutamine stress echocardiography and treadmill exercise electrocardiography for detection of coronary artery disease. *Coron Artery Dis* 1997;8:689–95.
- Huang PJ, Ho YL, Wu CC, Chao CL, Chen MF, Chieng PU *et al.* Simultaneous dobutamine stress echocardiography and thallium-201 perfusion imaging for the detection of coronary artery disease. *Cardiology* 1997;88:556-62.
- 109. Ho YL, Wu CC, Huang PJ, Lin LC, Chieng PU, Chen WJ et al. Assessment of coronary artery disease in women by dobutamine stress echocardiography: comparison with stress thallium-201 single-photon emission

computed tomography and exercise electrocardiography. *Am Heart J* 1998;135:655-62.

- 110. Elhendy A, Geleijnse ML, van Domburg RT, Bax JJ, Nierop PR, Beerens SA *et al.* Comparison of dobutamine stress echocardiography and technetium-99 m sestamibi single-photon emission tomography for the diagnosis of coronary artery disease in hypertensive patients with and without left ventricular hypertrophy. *Eur J Nucl Med* 1998;25:69–78.
- 111. Picano E, Pingitore A, Conti U, Kozakova M, Boem A, Cabani E *et al.* Enhanced sensitivity for detection of coronary artery disease by addition of atropine to dipyridamole echocardiography. *Eur Heart J* 1993;14:1216-22.
- 112. Previtali M, Lanzarini L, Fetiveau R, Poli A, Ferrario M, Falcone C *et al*. Comparison of dobutamine stress echocardiography, dipyridamole stress echocardiography and exercise stress testing for diagnosis of coronary artery disease. *Am J Cardiol* 1993;**72**:865-70.
- 113. Gruber N, Varga A, Forster T, Varga L, Borthaiser A, Csanady M. Comparative evaluation of dipyridamole and dobutamine 2-dimensional echocardiography in ischaemic heart disease. Orv Hetil 1994;135:67-70.
- 114. Sochowski RA, Yvorchuk KJ, Yang Y, Rattes MF, Chan KL. Dobutamine and dipyridamole stress echocardiography in patients with a low incidence of severe coronary artery disease. J Am Soc Echocardiogr 1995;8:482–7.
- 115. San Roman JA, Vilacosta I, Castillo JA, Rollan MJ, Peral V, Sanchez-Harguindey L et al. Dipyridamole and dobutamine-atropine stress echocardiography in the diagnosis of coronary artery disease. Comparison with exercise stress test, analysis of agreement, and impact of antianginal treatment. Chest 1996; 110:1248-54.
- 116. Minardi G, Di Segni M, Manzara CC, Pulignano G, Chiantera A, De Santis F et al. Diagnostic and prognostic value of dipyridamole and dobutamine stress echocardiography in patients with acute myocardial infarction. Am J Cardiol 1997;80:847–51.
- Deutsch HJ, Schenkel C, Klaer R, Curtius JM. Comparison of ergometer and dipyridamole echocardiography in patients with suspected coronary heart disease. Z Kardiol 1994;83:446–53.
- Loimaala A, Groundstroem K, Pasanen M, Oja P, Vuori I. Comparison of bicycle, heavy isometric, dipyridamole-atropine and dobutamine stress echocardiography for diagnosis of myocardial ischaemia. *Am J Cardiol* 1999;84:1396-400.
- 119. Nedelikovic I, Ostojic M, Beleslin B, Djordjevic-Dikic A, Stepanovic J, Nedelikovic M *et al.* Comparison of exercise, dobutamine-atropine and dipyridamole-atropine stress echocardiography in detecting coronary artery disease. *Cardiovasc Ultrasound* 2006;4:22.
- De Albuquerque Fonseca L, Picano E. Comparison of dipyridamole and exercise stress echocardiography for detection of coronary artery disease (a meta-analysis). *Am J Cardiol* 2001;87:1193–6.
- 121. Sawada SG, Ryan T, Conley M, Corya BC, Feigenbaum H, Armstrong W. Prognostic value of a normal exercise echocardiogram. *Am Heart J* 1990;**120**:49–55.
- 122. Elhendy A, Shub C, McCully RB, Mahoney DW, Burger KN, Pellikka PA. Exercise echocardiography for the prognostic stratification of patients with low pretest probability of coronary artery disease. Am J Med 2001;111:18–23.
- 123. Marwick TH, Case C, Vasey C, Allen S, Short L, Thomas JD. Prediction of mortality by exercise echocardiography: a strategy for combination with the duke treadmill score. *Circulation* 2001;103:2566-71.
- 124. Arruda-Olson AM, Juracan EM, Mahoney DW, McCully RB, Roger VL, Pellikka PA. Prognostic value of exercise echocardiography in 5,798 patients: is there a gender difference? J Am Coll Cardiol 2002;39:625–31.
- 125. McCully RB, Roger VL, Mahoney DW, Burger KN, Click RL, Seward JB *et al.* Outcome after abnormal exercise echocardiography for patients with good exercise capacity: prognostic importance of the extent and severity of exercise-related left ventricular dysfunction. *J Am Coll Cardiol* 2002;**39**:1345–52.
- Jaarsma W, Visser C, Funke Kupper A. Usefulness of two-dimensional exercise echocardiography shortly after myocardial infarction. *Am J Cardiol* 1986;57:86–90.
- 127. Applegate RJ, Dell'Italia LJ, Crawford MH. Usefulness of twodimensional echocardiography during low-level exercise testing early after uncomplicated myocardial infarction. Am J Cardiol 1987;60:10-4.
- Ryan T, Armstrong WF, O'Donnel JA, Feigenbaum H. Risk stratification following acute myocardial infarction during exercise two-dimensional echocardiography. *Am Heart J* 1987;114:1305–16.
- Quintana M, Lindvall K, Ryden L, Brolund F. Prognostic value of predischarge exercise stress echocardiography after acute myocardial infarction. Am J Cardiol 1995;76:1115–21.
- Hoque A, Maaieh M, Longaker RA, Stoddard MF. Exercise echocardiography and thallium-201 single-photon emission computed tomography

stress test for 5- and 10-year prognosis of mortality and specific cardiac events. *J Am Soc Echocardiogr* 2002;**15**:1326–34.

- Elhendy A, Mahoney DW, Khandheria BK, Paterick TE, Burger KN, Pellikka PA. Prognostic significance of the location of wall motion abnormalities during exercise echocardiography. J Am Coll Cardiol 2002;40:1623-9.
- 132. Mazur W, Rivera JM, Khoury AF, Basu AG, Perez-Verdia A, Marks GF et al. Prognostic value of exercise echocardiography: validation of a new risk index combining echocardiographic, treadmill, and exercise electrocardiographic parameters. J Am Soc Echocardiogr 2003;16:318-25.
- 133. Marwick TH, Case C, Short L, Thomas JD. Prediction of mortality in patients without angina: use of an exercise score and exercise echocardiography. *Eur Heart J* 2003;24:1223–30.
- 134. Peteiro J, Monserrat L, Vazquez E, Perez R, Garrido I, Vazquez N et al. Comparison of exercise echocardiography to exercise electrocardiographic testing added to echocardiography at rest for risk stratification after uncomplicated acute myocardial infarction. Am J Cardiol 2003;92: 373-6.
- Elhendy A, Mahoney DW, Burger KN, McCully RB, Pellikka PA. Prognostic value of exercise echocardiography in patients with classic angina pectoris. Am J Cardiol 2004;94:559-63.
- 136. Garrido IP, Peteiro J, Garcia-Lara J, Montserrat L, Aldama G, Vazquez-Rodriguez JM *et al.* Prognostic value of exercise echocardiography in patients with diabetes mellitus and known or suspected coronary artery disease. *Am J Cardiol* 2005;**96**:9–12.
- 137. Metz LD, Beattie M, Hom R, Redberg RF, Grady D, Fleischmann KE. The prognostic value of normal exercise myocardial perfusion imaging and exercise echocardiography: a meta-analysis. J Am Coll Cardiol 2007; 49:227-37.
- Mazeika PK, Nadazdin A, Oakley CM. Prognostic value of dobutamine echocardiography in patients with high pretest likelihood of coronary artery disease. Am J Cardiol 1993;71:33–9.
- 139. Poldermans D, Fioretti PM, Boersma E, Cornel JH, Borst F, Vermeulen EG et al. Dobutamine-atropine stress echocardiography and clinical data for predicting late cardiac events in patients with suspected coronary artery disease. Am J Med 1994;97:119-25.
- 140. Marcovitz PA, Shayna V, Horn RA, Hepner A, Armstrong WF. Value of dobutamine stress echocardiography in determining the prognosis in patients with known or suspected coronary artery disease. *Am J Cardiol* 1996;**78**:404–8.
- 141. Geleijnse ML, Elhendy A, van Domburg RT, Cornel JH, Rambaldi R, Salustri A et al. Cardiac imaging for risk stratification with dobutamine-atropine stress testing in patients with chest pain. Echocardiography, perfusion scintigraphy, or both? Circulation 1997;96:137-47.
- 142. Steinberg EH, Madmon L, Patel CP, Sedlis SP, Kronzon I, Cohen JL. Longterm prognostic significance of dobutamine echocardiography in patients with suspected coronary artery disease: results of a 5-year follow-up study. J Am Coll Cardiol 1997;29:269–73.
- 143. Chuah SC, Pellikka PA, Roger VL, McCully RB, Seward JB. Role of dobutamine stress echocardiography in predicting outcome in 860 patients with known or suspected coronary artery disease. *Circulation* 1998; 97:1474–80.
- 144. Krivokapich J, Child JS, Walter DO, Garfinkel A. Prognostic value of dobutamine stress echocardiography in predicting cardiac events in patients with known or suspected coronary artery disease. J Am Coll Cardiol 1999;33:708–16.
- 145. Poldermans D, Fioretti PM, Boersma E, Bax JJ, Thomson IR, Roelandt JR et al. Long-term prognostic value of dobutamine-atropine stress echocardiography in 1737 patients with known or suspected coronary artery disease: a single-center experience. *Circulation* 1999;**99**:757-62.
- 146. Marwick TH, Case C, Sawada S, Rimmerman C, Brenneman P, Kovacs R et al. Prediction of mortality using dobutamine echocardiography. J Am Coll Cardiol 2001;37:754–60.
- 147. Sicari R, Pasanisi E, Venneri L, Landi P, Cortigiani L, Picano E. Echo Persantine International Cooperative (EPIC) Study Group; Echo Dobutamine International Cooperative (EDIC) Study Group. Stress echo results predict mortality: a large scale multicenter prospective international study. J Am Coll Cardiol 2003;41:589–95.
- Carlos ME, Smart SC, Wynsen JC, Sagar KB. Dobutamine stress echocardiography for risk stratication after myocardial infarction. *Circulation* 1997;18:1402–10.
- 149. Greco CA, Salustri A, Seccareccia F, Ciavatti M, Biferali F, Valtorta C et al. Prognostic value of dobutamine echocardiography early after uncomplicated acute myocardial infarction: a comparison with exercise electrocardiography. J Am Coll Cardiol 1997;29:261–7.

- 150. Sicari R, Picano E, Landi P, Pingitore A, Bigi R, Coletta C et al. Prognostic value of dobutamine-atropine stress echocardiography early after acute myocardial infarction. Echo Dobutamine International Cooperative (EDIC) Study. J Am Coll Cardiol 1997;29:254-60.
- 151. Previtali M, Fetiveau R, Lanzarini L, Cavalotti C, Klersy C. Prognostic value of myocardial viability and ischaemia detected by dobutamine stress echocardiography early after acute myocardial infarction treated with thrombolysis. *J Am Coll Cardiol* 1998;**32**:380–6.
- 152. Sicari R, Landi P, Picano E, Pirelli S, Chiaranda G, Previtali M et al. EPIC (Echo Persantine International Cooperative); EDIC (Echo Dobutamine International Cooperative) Study Group. Exercise-electrocardiography and/or pharmacological stress echocardiography for non-invasive risk stratication early after uncomplicated myocardial infarction. A prospective international large scale multicentre study. *Eur Heart J* 2002;23: 1030–7.
- Eichelberger JP, Schwarz KQ, Black ER, Green RM, Ouriel K. Predictive value of dobutamine echocardiography just before noncardiac vascular surgery. Am J Cardiol 1993;72:602–7.
- 154. Davila-Roman VG, Waggoner AD, Sicard GA, Geltman EM, Schechtman KB, Perez JE. Dobutamine stress echocardiography predicts surgical outcome in patients with an aortic aneurysm and peripheral vascular disease. J Am Coll Cardiol 1993;21:957–63.
- 155. Poldermans D, Arnese M, Fioretti PM, Salustri A, Boersma E, Thomson IR et al. Improved cardiac risk stratification in major vascular surgery with dobutamine-atropine stress echocardiography. J Am Coll Cardiol 1993; 26:648-53.
- 156. Poldermans D, Arnese M, Fioretti PM, Boersma E, Thomson IR, Rambaldi R *et al.* Sustained prognostic value of dobutamine stress echocardiography for late cardiac events after major noncardiac vascular surgery. *Circulation* 1997;195:53-8.
- 157. Previtali M, Scelsi L, Sebastiani R, Lanzarini L, Raisaro A, Klersy C. Feasibility, safety, and prognostic value of dobutamine stress echocardiography in patients > or = 70 years of age early after acute myocardial infarction. *Am J Cardiol* 2002;**90**:792–5.
- 158. Kertai MD, Boersma E, Sicari R, L'Italien GJ, Bax JJ, Roelandt JR et al. Which stress test is superior for perioperative cardiac risk stratification in patients undergoing major vascular surgery? Eur J Vasc Endovasc Surg 2002;24:222-9.
- 159. Kertai MD, Boersma E, Bax JJ, Heijenbrok-Kal MH, Hunink MG, L'talien GJ *et al*. A meta-analysis comparing the prognostic accuracy of six diagnostic tests for predicting perioperative cardiac risk in patients undergoing major vascular surgery. *Heart* 2003;89:1327–34.
- 160. Wang CH, Cherng WJ, Meng HC, Hong MJ, Kuo LT. Relationship between dobutamine echocardiography and the elevation of cardiac troponin l in patients with acute coronary syndromes. *Echocardiography* 2001;18: 573–9.
- 161. Bonou M, Benroubis A, Kranidis A, Antonellis I, Papakyriakos I, Harbis P et al. Functional and prognostic significance of silent ischaemia during dobutamine stress echocardiography in the elderly. Coron Artery Dis 2001;12:499–506.
- 162. Hung MJ, Wang CH, Cherng WJ. Can dobutamine stress echocardiography predict cardiac events in nonrevascularized diabetic patients following acute myocardial infarction? *Chest* 1999;116:1224-32.
- Marwick TH, Case C, Sawada S, Vasey C, Thomas JD. Prediction of outcomes in hypertensive patients with suspected coronary disease. *Hypertension* 2002;39:1113–8.
- 164. Cortigiani L, Dodi C, Paolini EA, Bernardi D, Bruno G, Nannini E. Prognostic value of pharmacological stress echocardiography in women with chest pain and unknown coronary artery disease. J Am Coll Cardiol 1998;32:1975–81.
- 165. Shaw L, Vasey C, Sawada S, Rimmerman C, Marwick TH. Impact of gender on risk stratification by exercise and dobutamine stress echocardiography: long-term mortality in 4234 women and 6898 men. *Eur Heart* J 2005;26:447–56.
- 166. Mesa A, Falcone M, Hernandez A, Stainback RF, Wilansky S. Long-term prognosis in women with normal dobutamine stress echocardiography. *Am J Cardiol* 1999;83:1127–9.
- 167. Cortigiani L, Picano E, Vigna C, Lattanzi F, Coletta C, Mariotti E et al., EPIC (Echo Persantine International Cooperative) EDIC (Echo Dobutamine International Cooperative) Study Groups. Prognostic value of pharmacologic stress echocardiography in patients with left bundle branch block. Am J Med 2001;110:361-9.
- 168. Cortigiani L, Bigi R, Gigli G, Coletta C, Mariotti E, Dodi C et al., on behalf of the EPIC (Echo Persantine International Cooperative) EDIC (Echo Dobutamine International Cooperative) Study Groups. Prognostic significance of intraventricular conduction defects in patients

undergoing stress echocardiography for suspected coronary artery disease. *Am J Med* 2003;**15**:126-32.

- 169. Cortigiani L, Picano E, Coletta C, Chiarella F, Mathias W, Gandolfo N et al. Echo Persantine International Cooperative (EPIC) Study Group; Echo Dobutamine International Cooperative (EDIC) Study Group. Safety, feasibility, and prognostic implications of pharmacologic stress echocardiography in 1482 patients evaluated in an ambulatory setting. Am Heart J 2001;141:621-9.
- 170. Lanzarini L, Scelsi L, Canosi U, Klersy C, Sebastiani R, Previtali M. Dobutamine-induced ST-segment elevation associated with a biphasic response of wall motion in patients with a recent myocardial infarction is caused by myocardial ischaemia and is abolished by revascularization of the infarct-related artery. *Acta Cardiol* 2003;**58**:527-33.
- 171. Sozzi FB, Elhendy A, Roelandt JR, van Domburg RT, Schinkel AF, Vourvouri EC *et al*. Long-term prognosis after normal dobutamine stress echocardiography. *Am J Cardiol* 2003;**92**:1267–70.
- 172. Bholasingh R, Cornel JH, Kamp O, van Straalen JP, Sanders GT, Tijssen JG *et al.* Prognostic value of predischarge dobutamine stress echocardiography in chest pain patients with a negative cardiac troponin T. *J Am Coll Cardiol* 2003;41:596-602.
- 173. Chung G, Krishnamani R, Senior R. Prognostic value of normal stress echocardiogram in patients with suspected coronary artery disease—a British general hospital experience. *Int J Cardiol* 2004;**94**:181-6.
- 174. Schinkel AF, Bax JJ, Elhendy A, van Domburg RT, Valkema R, Vourvouri E *et al*. Long-term prognostic value of dobutamine stress echocardiography compared with myocardial perfusion scanning in patients unable to perform exercise tests. *Am J Med* 2004;**117**:1-9.
- 175. Elhendy A, Schinkel AF, Bax JJ, Van Domburg RT, Poldermans D. Prognostic value of dobutamine stress echocardiography in patients with normal left ventricular systolic function. J Am Soc Echocardiogr 2004;17: 739–43.
- 176. Sozzi FB, Elhendy A, Rizzello V, van Domburg RT, Kertai M, Vourvouri E *et al.* Prognostic value of dobutamine stress echocardiography in patients with systemic hypertension and known or suspected coronary artery disease. *Am J Cardiol* 2004;**94**:733–9.
- 177. Labib SB, Goldstein M, Kinnunen PM, Schick EC. Cardiac events in patients with negative maximal versus negative submaximal dobutamine echocardiograms undergoing noncardiac surgery: importance of resting wall motion abnormalities. J Am Coll Cardiol 2004;44:82–7.
- Biagini E, Elhendy A, Schinkel AF, Nelwan S, Rizzello V, van Domburg RT et al. Prognostic significance of left anterior hemiblock in patients with suspected coronary artery disease. J Am Coll Cardiol 2005;46:858–63.
- 179. Sanfilippo AJ, Abdollah H, Knott TC, Link C, Hopman W. Stress echocardiography in the evaluation of women presenting with chest pain syndrome: a randomized, prospective comparison with electrocardiographic stress testing. *Can J Cardiol* 2005;**21**:405–12.
- Biagini E, Elhendy A, Bax JJ, Rizzello V, Schinkel AF, van Domburg RT et al. Seven-year follow-up after dobutamine stress echocardiography: impact of gender on prognosis. J Am Coll Cardiol 2005;45:93-7.
- 181. Acampa W, Spinelli L, Petretta M, De Lauro F, Ibello F, Cuocolo A. Prognostic value of myocardial ischaemia in patients with uncomplicated acute myocardial infarction: direct comparison of stress echocardiography and myocardial perfusion imaging. J Nucl Med 2005;46:417-23.
- 182. Rizzello V, Poldermans D, Schinkel AF, Biagini E, Boersma E, Elhendy A et al. Long term prognostic value of myocardial viability and ischaemia during dobutamine stress echocardiography in patients with ischaemic cardiomyopathy undergoing coronary revascularisation. *Heart* 2006; 92:239-44.
- 183. Biagini E, Elhendy A, Schinkel AF, Rizzello V, van Domburg RT, Krenning BJ et al. Comparison of all-cause mortality in women with known or suspected coronary artery disease referred for dobutamine stress echocardiography with normal versus abnormal test results. Am J Cardiol 2005;95:1072-5.
- 184. Elhendy A, Sozzi F, van Domburg RT, Bax JJ, Schinkel AF, Roelandt JR *et al.* Effect of myocardial ischaemia during dobutamine stress echocardiography on cardiac mortality in patients with heart failure secondary to ischaemic cardiomyopathy. *Am J Cardiol* 2005;**96**:469–73.
- 185. Bigi R, Bax JJ, van Domburg RT, Elhendy A, Cortigiani L, Schinkel AF *et al.* Simultaneous echocardiography and myocardial perfusion single photon emission computed tomography associated with dobutamine stress to predict long-term cardiac mortality in normotensive and hypertensive patients. *J Hypertens* 2005;23:1409–15.
- 186. Chaowalit N, McCully RB, Callahan MJ, Mookadam F, Bailey KR, Pellikka PA. Outcomes after normal dobutamine stress echocardiography and predictors of adverse events: long-term follow-up of 3014 patients. *Eur Heart J* 2006;27:3039-44.

- 187. Chaowalit N, Arruda AL, McCully RB, Bailey KR, Pellikka PA. Dobutamine stress echocardiography in patients with diabetes mellitus: enhanced prognostic prediction using a simple risk score. J Am Coll Cardiol 2006;47:1029-36.
- 188. Cortigiani L, Bigi R, Sicari R, Landi P, Bovenzi F, Picano E. Prognostic value of pharmacological stress echocardiography in diabetic and nondiabetic patients with known or suspected coronary artery disease. J Am Coll Cardiol 2006;47:605–10.
- 189. D'Andrea A, Severino S, Caso P, De Simone L, Liccardo B, Forni A et al. Prognostic value of pharmacological stress echocardiography in diabetic patients. Eur J Echocardiogr 2003;4:202–8.
- 190. Cortigiani L, Bigi R, Sicari R, Rigo F, Bovenzi F, Picano E. Comparison of prognostic value of pharmacologic stress echocardiography in chest pain patients with versus without diabetes mellitus and positive exercise electrocardiography. *Am J Cardiol* 2007;100:1744–9.
- 191. Sozzi FB, Elhendy A, Rizzello V, Biagini E, van Domburg RT, Schinkel AF et al. Prognostic significance of myocardial ischaemia during dobutamine stress echocardiography in asymptomatic patients with diabetes mellitus and no prior history of coronary events. Am J Cardiol 2007; 99:1193-5.
- 192. Picano E, Severi S, Michelassi C, Lattanzi F, Masini M, Orsini E et al. Prognostic importance of dipyridamole-echocardiography test in coronary artery disease. Circulation 1989;80:450-7.
- 193. Severi S, Picano E, Michelassi C, Lattanzi F, Landi P, Distante A et al. Diagnostic and prognostic value of dipyridamole echocardiography in patients with suspected coronary artery disease. Comparison with exercise electrocardiography. *Circulation* 1994;89:1160–73.
- 194. Coletta C, Galati A, Greco G, Burattini M, Ricci R, Carunchio A et al. Prognostic value of high dose dipyridamole echocardiography in patients with chronic coronary artery disease and preserved left ventricular function. J Am Coll Cardiol 1995;26:887–94.
- 195. Bolognese L, Rossi L, Sarasso G, Prando MD, Bongo AS, Dellavesa P et al. Silent versus symptomatic dipyridamole-induced ischaemia after myocardial infarction: clinical and prognostic significance. J Am Coll Cardiol 1992;19:953-9.
- 196. Sclavo MG, Noussan P, Pallisco O, Presbitero P. Usefulness of dipyridamole-echocardiographic test to identify jeopardized myocardium after thrombolysis. Limited clinical predictivity of dipyridamoleechocardiographic test in convalescing acute myocardial infarction: correlation with coronary angiography. Eur Heart J 1992;13:1348-55.
- 197. Picano E, Landi P, Bolognese L, Chiaranda G, Chiarella F, Seveso G et al. Prognostic value of dipyridamole echocardiography early after uncomplicated myocardial infarction: a large-scale, multicenter trial. The EPIC Study Group. Am J Med 1993;95:608-18.
- 198. Chiarella F, Domenicucci S, Bellotti P, Bellone P, Scarsi G, Vecchio C. Dipyridamole echocardiographic test performed 3 days after an acute myocardial infarction: feasibility, tolerability, safety and in-hospital prognostic value. *Eur Heart J* 1994;15:842–50.
- 199. van Daele ME, McNeill AJ, Fioretti PM, Salustri A, Pozzoli MM, el-Said ES et al. Prognostic value of dipyridamole sestamibi single-photon emission computed tomography and dipyridamole stress echocardiography for new cardiac events after an uncomplicated myocardial infarction. J Am Soc Echocardiogr 1994;7:370-80.
- Neskovic AN, Popovic AD, Babic R, Marinkovic J, Obradovic V. Positive high-dose dipyridamole echocardiography test after acute myocardial infarction is an excellent predictor of cardiac events. *Am Heart J* 1995;**129**:31–9.
- Tischler MD, Lee TH, Hirsch AT, Lord CP, Goldman L, Creager MA et al. Prediction of major cardiac events after peripheral vascular surgery using dipyridamole echocardiography. Am J Cardiol 1991;68:593-7.
- 202. Sicari R, Picano E, Lusa AM, Salustri A, Ciavatti M, Del Rosso G et al. The value of dipyridamole echocardiography in risk stratification before vascular surgery. A multicenter study. The EPIC (Echo Persantine International Study) Group—Subproject: risk stratification before major vascular surgery. Eur Heart J 1995;16:842–7.
- 203. Rossi E, Citterio F, Vescio MF, Pennestri F, Lombardo A, Loperfido F et al. Risk stratification of patients undergoing peripheral vascular revascularization by combined resting and dipyridamole echocardiography. Am J Cardiol 1998;82:306–10.
- 204. Pasquet A, D'Hondt AM, Verhelst R, Vanoverschelde JL, Melin J, Marwick TH. Comparison of dipyridamole stress echocardiography and perfusion scintigraphy for cardiac risk stratification in vascular surgery patients. Am J Cardiol 1998;82:1468–74.
- 205. Sicari R, Ripoli A, Picano E, Djordjevic-Dikic A, Di Giovanbattista R, Minardi G *et al.*, on behalf of the EPIC study group. Perioperative

prognostic value of dipyridamole echocardiography in vascular surgery: a large scale multicenter study on 509 patients. *Circulation* 1999;100: II269-74.

- 206. Zamorano J, Duque A, Baquero M, Moreno R, Almeria C, Rodrigo JL et al. Stress echocardiography in the pre-operative evaluation of patients undergoing major vascular surgery. Are results comparable with dypiridamole versus dobutamine stress echo? Rev Esp Cardiol 2002;55:121-6.
- Cortigiani L, Paolini EA, Nannini E. Dipyridamole stress echocardiography for risk stratification in hypertensive patients with chest pain. *Circulation* 1998;98:2855-9.
- 208. Mondillo S, Agricola E, Ammaturo T, Guerrini F, Barbati R, Focardi M *et al.* Prognostic value of dipyridamole stress echocardiography in hypertensive patients with left ventricular hypertrophy, chest pain and resting electrocardiographic repolarization abnormalities. *Can J Cardiol* 2001;**17**:571–7.
- 209. Camerieri A, Picano E, Landi P, Michelassi C, Pingitore A, Minardi G et al. Prognostic value of dipyridamole echocardiography early after myocardial infarction in elderly patients. Echo Persantine Italian Cooperative (EPIC) Study Group. J Am Coll Cardiol 1993;22:1809–15.
- 210. Cortigiani L, Bigi R, Sicari R, Landi P, Bovenzi F, Picano E. Prognostic implications of dipyridamole or dobutamine stress echocardiography for evaluation of patients > or = 65 years of age with known or suspected coronary heart disease. *Am J Cardiol* 2007;**99**:1491–5.
- 211. Cortigiani L, Bigi R, Gigli G, Dodi C, Mariotti E, Coletta C *et al.* EPIC (Echo Persantine International Cooperative) Study Group; EDIC (Echo Dobutamine International Cooperative) Study Group. Prediction of mortality in patients with right bundle branch block referred for pharmacologic stress echocardiography. *Am J Cardiol* 2003;**92**:1429–33.
- 212. Cortigiani L, Picano E, Landi P, Previtali M, Pirelli S, Bellotti P et al. Value of pharmacologic stress echocardiography in risk stratification of patients with single-vessel disease: a report from the Echo-Persantine and Echo-Dobutamine International Cooperative Studies. J Am Coll Cardiol 1998;32:69-74.
- 213. Bigi R, Cortigiani L, Mariani PR, Bax JJ. Sustained favorable long-term prognosis of negative stress echocardiography following uncomplicated myocardial infarction. *Am J Cardiol* 2002;**90**:149–52.
- Cortigiani L, Zanetti L, Bigi R, Desideri A, Fiorentini C, Nannini E. Safety and feasibility of dobutamine and dipyridamole stress echocardiography in hypertensive patients. J Hypertens 2002;20:1423–9.
- 215. Bigi R, Cortigiani L, Bax JJ, Colombo P, Desideri A, Sponzilli C *et al.* Stress echocardiography for risk stratification of patients with chest pain and normal or slightly narrowed coronary arteries. *J Am Soc Echocardiogr* 2002;15:1285–9.
- 216. Cortigiani L, Coletta C, Bigi R, Amici E, Desideri A, Odoguardi L. Clinical, exercise electrocardiographic, and pharmacologic stress echocardiographic findings for risk stratification of hypertensive patients with chest pain. Am J Cardiol 2003;91:941–5.
- 217. Sicari R, Picano E, Landi P, Pasanisi E, Venneri L, Echo-Persantine International Cooperative (EPIC) Study Group; Echo-Dobutamine International Cooperative (EDIC) Study Group. Pharmacologic stress echocardiography predicts total mortality early after acute myocardial infarction. J Am Soc Echocardiogr 2004; 17:114–20.
- 218. Desideri A, Bigi R, Cortigiani L, Rambaldi R, Sabbadin D, Curti G et al. Predischarge exercise electrocardiogram and stress echocardiography can predict long-term clinically driven revascularization following acute myocardial infarction. *Clin Cardiol* 2003;26:67–70.
- Cortigiani L, Bigi R, Gregori D, Sicari R, Picano E. Prognostic value of a multiparametric risk score in patients undergoing dipyridamole stress echocardiography. Am J Cardiol 2005;96:529–32.
- 220. Sicari R, Palinkas A, Pasanisi EG, Venneri L, Picano E. Long-term survival of patients with chest pain syndrome and angiographically normal or near-normal coronary arteries: the additional prognostic value of dipyridamole echocardiography test (DET). Eur Heart J 2005;26:2136-41.
- 221. Bedetti G, Pasanisi EM, Tintori G, Fonseca L, Tresoldi S, Minneci C *et al.* Stress echo in chest pain unit: the SPEED trial. *Int J Cardiol* 2005;**102**: 461–7.
- 222. Sicari R, Cortigiani L, Bigi R, Landi P, Raciti M, Picano E. The prognostic value of pharmacological stress echo is affected by concomitant antiischaemic therapy at the time of testing. *Circulation* 2004;**109**:2428–31.
- 223. Bombardini T, Galderisi M, Agricola E, Coppola V, Mottola G, Picano E. Negative stress echo: further prognostic stratification with assessment of pressure-volume relation. *Int J Cardiol* 2008;**126**:258–67.
- 224. Marwick TTH, Visser C, Vasey C, Allen S, Short L, Thomas JD *et al*. Prediction of mortality by exercise echocardiography. A strategy for combination with the Duke treadmill score. *Circulation* 2001;**29**:2566–71.

- 225. McCully RB, Roger VL, Mahoney DW, Karon BL, Oh JK, Miller FA Jr, Seward JB *et al*. Outcome after a normal exercise echocardiography and predictors of subsequent cardiac events: follow-up of 1325 patients. J Am J Cardiol 1998;31:144–9.
- 226. Picano E, Sicari R. Risk stratification by stress echocardiography: a whiter shade of pale? *Eur J Echocardiogr* 2004;5:162-4.
- 227. Kamalesh M, Matorin R, Sawada S. Prognostic value of a negative stress echocardiographic study in diabetic patients. Am Heart J 2002;143:163–8.
- 228. Moreno R, Villate A, Zamorano JL, Almeria C, Pérez-González JA, Rodrigo JL *et al.* Identifying patients without favourable long-term outcome among those with medically stabilized unstable angina and a negative dipyridamole stress echocardiogram. *Eur J Echocardiogr* 2004;5:205–11.
- 229. Rigo F, Cortigiani L, Pasanisi E, Richieri M, Cutaia V, Celestre M et al. The additional prognostic value of coronary flow reserve on left anterior descending artery in patients with negative stress echo by wall motion criteria. A transthoracic vasodilator stress echo study. Am Heart J 2005;149:684-9.
- 230. Smart SC, Sawada S, Ryan T, Segar D, Atherton L, Berkovitz K et al. Low-dose dobutamine echocardiography detects reversible dysfunction after thrombolytic therapy of acute myocardial infarction. *Circulation* 1993;88:405–15.
- 231. Watada H, Ito H, Oh H, Masuyama T, Aburaya M, Hori M *et al*. Dobutamine stress echocardiography predicts reversible dysfunction and quantitates the extent of irreversibly damaged myocardium after reperfusion of anterior myocardial infarction. *J Am Coll Cardiol* 1994; 24:624–30.
- 232. Poli A, Previtali M, Lanzarini L, Fetiveau R, Diotallevi P, Ferrario M et al. Comparison of dobutamine stress echocardiography with dipyridamole stress echocardiography for detection of viable myocardium after myocardial infarction treated with thrombolysis. *Heart* 1996;75:240-6.
- 233. Barilla F, Gheorghiade M, Alam M, Khaja F, Goldstein S. Low-dose dobutamine in patients with acute myocardial infarction identifies viable but not contractile myocardium and predicts the magnitude of improvement in wall motion abnormalities in response to coronary revascularization. Am Heart J 1991;51:1312–6.
- 234. La Canna G, Alfieri O, Giubbini R, Gargano M, Ferrari R, Visioli O. Echocardiography during infusion of dobutamine for identification of reversibly dysfunction in patients with chronic coronary artery disease. J Am Coll Cardiol 1994;23:617–26.
- 235. Cigarroa CG, deFilippi CR, Brickner ME, Alvarez LG, Wait MA, Grayburn PA. Dobutamine stress echocardiography identifies hibernating myocardium and predicts recovery of left ventricular function after coronary revascularization. *Circulation* 1993;88:433-6.
- 236. deFilippi CR, Willett DL, Irani WN, Eichhorn EJ, Velasco CE, Grayburn PA. Comparison of myocardial contrast echocardiography and low-dose dobutamine stress echocardiography in predicting recovery of left ventricular function after coronary revascularization in chronic ischaemic heart disease. *Circulation* 1995;92:2863–8.
- 237. Perrone Filardi P, Pace L, Prastaro M, Piscione F, Betocchi S, Squame F et al. Dobutamine echocardiography predicts improvement of hypoperfused dysfunctional myocardium after revascularization in patients with coronary artery disease. *Circulation* 1995;91:2556–65.
- Arnese M, Cornel JH, Salustri A, Maat A, Elhendy A, Reijs AE *et al*. Prediction of improvement of regional left ventricular function after surgical revascularization. A comparison of low-dose dobutamine echocardiography with 201Tl single-photon emission computed tomography. *Circulation* 1995;91:2748-52.
- Haque T, Furukawa T, Takahashi M, Kinoshita M. Identification of hibernating myocardium by dobutamine stress echocardiography: comparison with thallium-201 reinjection imaging. *Am Heart J* 1995;130:553-63.
- 240. Panza JA, Dilsizian V, Laurienzo JM, Curiel RV, Katsiyiannis PT. Relation between thallium uptake and contractile response to dobutamine. Implications regarding myocardial viability in patients with chronic coronary artery disease and left ventricular dysfunction. *Circulation* 1995; 91:990–8.
- 241. Bax JJ, Cornel JH, Visser FC, Fioretti PM, van Lingen A, Reijs AE et al. Prediction of recovery of myocardial dysfunction after revascularization. Comparison of fluorine-18 fluorodeoxyglucose/thallium-201 SPECT, thallium-201 stress-reinjection SPECT and dobutamine echocardiography. J Am Coll Cardiol 1996;28:558-64.
- 242. Perrone-Filardi P, Pace L, Prastaro M, Squame F, Betocchi S, Soricelli A *et al.* Assessment of myocardial viability in patients with chronic coronary artery disease. Rest-4-hour-24-hour 201Tl tomography versus dobutamine echocardiography. *Circulation* 1996;**94**:2712–9.

- 243. Pagano D, Bonser RS, Townend JN, Ordoubadi F, Lorenzoni R, Camici PG. Predictive value of dobutamine echocardiography and positron emission tomography in identifying hibernating myocardium in patients with postischaemic heart failure. *Heart* 1998;79:281–8.
- 244. Sicari R, Varga A, Picano E, Borges AC, Gimelli A, Marzullo P. Comparison of combination of dipyridamole and dobutamine during echocardiography with thallium scintigraphy to improve viability detection. *Am J Cardiol* 1994;83:6–10.
- Bax JJ, Poldermans D, Elhendy A, Boersma E, Rahimtoola SH. Sensitivity, specificity, and predictive accuracies of various noninvasive techniques for detecting hibernating myocardium. *Curr Probl Cardiol* 2001;26:147–86.
- 246. Charney R, Schwinger ME, Chun J, Cohen MV, Nanna M, Menegus MA et al. Dobutamine echocardiography and resting redistribution thallium-201 scintigraphy predicts recovery of hibernating myocardium after coronary revascularization. Am Heart J 1994;128:864–9.
- 247. Lee SK, Marwick TH, Cook SA, Go RT, Fix JS, James KB *et al.* Prognosis of patients with left ventricular dysfunction, with and without viable myocardium after myocardial infarction. Relative efficacy of medical therapy and revascularization. *Circulation* 1994;**90**:2687–94.
- Afridi I, Qureshi U, Kopelen HA, Winters WL, Zoghbi WA. Serial changes in response of hibernating myocardium to inotropic stimulation after revascularization: a dobutamine echocardiographic study. J Am Coll Cardiol 1997;30:1233-40.
- 249. Bax JJ, Wijns W, Cornel JH, Visser FC, Boersma E, Fioretti PM. Accuracy of currently available techniques for prediction of functional recovery after revascularization in patients with left ventricular dysfunction due to chronic coronary artery disease. J Am Coll Cardiol 1997;30: 1451-60.
- Williams MJ, Odabashian J, Lauer MS, Thomas JD, Marwick TH. Prognostic value of dobutamine echocardiography in patients with left ventricular dysfunction. J Am Coll Cardiol 1996;27:132–9.
- 251. Bax JJ, Poldermans D, Elhendy A, Cornel JH, Boersma E, Rambaldi R et al. Improvement of left ventricular ejection fraction, heart failure symptoms and prognosis after revascularization in patients with chronic coronary artery disease and viable myocardium detected by dobutamine stress echocardiography. J Am Coll Cardiol 1999;34:163-9.
- 252. Meluzin J, Cerny J, Frelich M, Stetka F, Spinarova L, Popelova J et al. Prognostic value of the amount of dysfunctional but viable myocardium in revascularized patients with coronary artery disease and left ventricular dysfunction. J Am Coll Cardiol 1998;32:912–20.
- 253. Marwick TH, Zuchowski C, Lauer MS, Secknus MA, Williams J, Lytle BW. Functional status and quality of life in patients with heart failure undergoing coronary bypass surgery after assessment of myocardial viability. J Am Coll Cardiol 1999;33:750–8.
- 254. Chaudry FA, Tauke JT, Alessandrini RS, Vardi G, Parker MA, Bonow RO. Prognostic implications of myocardial contractile reserve in patients with coronary artery disease and left ventricular dysfunction. *J Am Coll Cardiol* 1999;34:730–8.
- 255. Sicari R, Ripoli A, Picano E, Borges AC, Varga A, Mathias W et al., VIDA (Viability Identification with Dipyridamole Administration) Study Group. The prognostic value of myocardial viability recognized by low dose dipyridamole echocardiography in patients with chronic ischaemic left ventricular dysfunction. Eur Heart J 2001;22:837-44.
- 256. Sicari R, Picano E, Cortigiani L, Borges AC, Varga A, Palagi C *et al.*, VIDA (Viability Identification with Dobutamine Administration) Study Group. Prognostic value of myocardial viability recognized by low-dose dobutamine echocardiography in chronic ischaemic left ventricular dysfunction. *Am J Cardiol* 2003;**92**:1263–6.
- 257. Meluzin J, Cerny J, Spinarova L, Toman J, Groch L, Stetka F et al. Prognosis of patients with chronic coronary artery disease and severe left ventricular dysfunction. The importance of myocardial viability. Eur J Heart Fail 2003;5:85-93.
- Bax JJ, Schinkel AF, Boersma E, Rizzello V, Elhendy A, Maat A *et al*. Early versus delayed revascularization in patients with ischaemic cardiomyopathy and substantial viability: impact on outcome. *Circulation* 2003; 108:II39–42.
- Senior R, Kaul S, Lahiri A. Myocardial viability on echocardiography predicts long-term survival after revascularization in patients with ischaemic congestive heart failure. J Am Coll Cardiol 1999;33:1848–54.
- 260. Pasquet A, Robert A, D'Hondt AM, Dion R, Melin JA, Vanoverschelde JL. Prognostic value of myocardial ischaemia and viability in patients with chronic left ventricular ischaemic dysfunction. *Circulation* 1999;100: 141–8.
- Senior R, Lahiri A, Kaul S. Effect of revascularization on left ventricular remodeling in patients with heart failure from severe chronic ischaemic left ventricular dysfunction. *Am J Cardiol* 2001;88:624–9.

- 262. Afridi I, Grayburn PA, Panza JA, Oh JK, Zoghbi WA, Marwick TH. Myocardial viability during dobutamine echocardiography predicts survival in patients with coronary artery disease and severe left ventricular systolic dysfunction. J Am Coll Cardiol 1998;32:921–6.
- 263. Allman KC, Shaw LJ, Hachamovitch R, Udelson JE. Myocardial viability testing and impact of revascularization on prognosis inpatients with coronary artery disease and left ventricular dysfunction: a meta-analysis. J Am Coll Cardiol 2002;39:1151–8.
- 264. Sawada S, Bapat A, Vaz D, Weksler J, Fineberg N, Greene A et al. Incremental value of myocardial viability for prediction of long-term prognosis in surgically revascularized patients with left ventricular dysfunction. J Am Coll Cardiol 2003;42:2099–105.
- 265. Rizzello V, Poldermans D, Schinkel AF, Biagini E, Boersma E, Elhendy A et al. Outcome after redo coronary artery bypass grafting in patients with ischaemic cardiomyopathy and viable myocardium. *Heart* 2007; 93:221–5.
- 266. Rizzello V, Poldermans D, Schinkel AF, Biagini E, Boersma E, Elhendy A et al. Long term prognostic value of myocardial viability and ischaemia during dobutamine stress echocardiography in patients with ischaemic cardiomyopathy undergoing coronary revascularisation. *Heart* 2006; 92:239-44.
- 267. Picano E, Marzullo P, Gigli G, Reisenhofer B, Parodi O, Distante A *et al.* Identification of viable myocardium by dipyridamole-induced improvement in regional left ventricular function assessed by echocardiography in myocardial infarction and comparison with thallium scintigraphy at rest. *Am J Cardiol* 1992;70:703–10.
- 268. Varga A, Ostojic M, Djordjevic-Dikic A, Sicari R, Pingitore A, Nedeljkovic I *et al.* Infra-low dose dipyridamole test. A novel dose regimen for selective assessment of myocardial viability by vasodilator stress echocardiography. *Eur Heart J* 1996;17:629–34.
- 269. Picano E, Ostojic M, Varga A, Sicari R, Djordjevic-Dikic A, Nedeljkovic I et al. Combined low dose dipyridamole-dobutamine stress echocardiography to identify myocardial viability. J Am Coll Cardiol 1996;27: 1422–8.
- 270. Hoffer EP, Dewe W, Celentano C, Pierard LA. Low-level exercise echocardiography detects contractile reserve and predicts reversible dysfunction after acute myocardial infarction: comparison with low-dose dobutamine echocardiography. J Am Coll Cardiol 1999;34:989-97.
- 271. Lu C, Carlino M, Fragasso G, Maisano F, Margonato A, Cappelletti A *et al*. Enoximone echocardiography for predicting recovery of left ventricular dysfunction after revascularization: a novel test for detecting myocardial viability. *Circulation* 2000;101:1255–60.
- 272. Ghio S, Constantin C, Raineri C, Fontana A, Klersy C, Campana C *et al*. Enoximone echocardiography: a novel test to evaluate left ventricular contractile reserve in patients with heart failure on chronic betablocker therapy. *Cardiovasc Ultrasound* 2003;1:13.
- 273. Rigo F, Richieri M, Pasanisi E, Cutaia V, Zanella C, Della Valentina P et al. Usefulness of coronary flow reserve over regional wall motion when added to dual-imaging dipyridamole echocardiography. Am J Cardiol 2003;91:269–73.
- 274. Nohtomi Y, Takeuchi M, Nagasawa K, Arimura K, Miyata K, Kuwata K et al. Simultaneous assessment of wall motion and coronary flow velocity in the left anterior descending coronary artery during dipyridamole stress echocardiography. J Am Soc Echo 2003;17:457-63.
- 275. Lowenstein J, Tiano C, Marquez G, Presti C, Quiroz C. Simultaneous analysis of wall motion and coronary flow reserve of the left anterior descending coronary artery by transthoracic Doppler echocardiography during dipyridamole stress. J Am Soc Echo 2003;17:735–44.
- Caiati C, Montaldo C, Zedda N, Bina A, Iliceto S. New noninvasive method for coronary flow reserve assessment: contrast-enhanced transthoracic second harmonic echo Doppler. *Circulation* 1999;99:771–8.
- 277. Rigo F, Gherardi S, Galderisi M, Pratali L, Cortigiani L, Sicari R et al. The prognostic impact of coronary flow-reserve assessed by Doppler echocardiography in non-ischaemic dilated cardiomyopathy. Eur Heart J 2006;27:1319-23.
- 278. Rigo F, Gherardi S, Galderisi M, Sicari R, Picano E. The independent prognostic value of contractile and coronary flow reserve determined by dipyridamole stress echocardiography in patients with idiopathic dilated cardiomyopathy. *Am J Cardiol* 2007;**99**:1154–8.
- 279. Cortigiani L, Rigo F, Gherardi S, Sicari R, Galderisi M, Bovenzi F et al. Additional prognostic value of coronary flow reserve in diabetic and nondiabetic patients with negative dipyridamole stress echocardiography by wall motion criteria. J Am Coll Cardiol 2007;50:1354-61.
- 280. Rigo F, Sicari R, Gherardi S, Djordjevic-Dikic A, Cortigiani L, Picano E. The additive prognostic value of wall motion abnormalities and coronary

flow reserve during dipyridamole stress echo. *Eur Heart J* 2008;29: 79-88.

- 281. Picano E, Marini C, Pirelli S, Maffei S, Bolognese L, Chiriatti G et al. Safety of intravenous high-dose dipyridamole echocardiography. The Echo-Persantine International Cooperative Study Group. Am J Cardiol 1992;70:252–8.
- 282. Lette J, Tatum JL, Fraser S, Miller DD, Waters DD, Heller G *et al.* Safety of dipyridamole testing in 73,806 patients: the Multicenter Dipyridamole Safety Study. *J Nucl Cardiol* 1995;2:3-17.
- 283. Mertes H, Sawada SG, Ryan T, Segar DS, Kovacs R, Foltz J et al. Symptoms, adverse effects, and complications associated with dobutamine stress echocardiography. Experience in 1118 patients. Circulation 1993;88:15-9
- Pellikka PA, Roger VL, Oh JK, Miller FA, Seward JB, Tajik AJ. Stress echocardiography. Part II. Dobutamine stress echocardiography: techniques, implementation, clinical applications, and correlations. *Mayo Clin Proc* 1995;**70**:16–27
- 285. Zahn R, Lotter R, Nohl H, Schiele R, Bergmeier C, Zander M et al. [Feasibility and safety of dobutamine stress echocardiography: experiences with 1,000 studies]. Z Kardiol 1996;85:28–34
- 286. Secknus MA, Marwick TH. Evolution of dobutamine echocardiography protocols and indications: safety and side effects in 3,011 studies over 5 years. J Am Coll Cardiol 1997;29:1234-40
- 287. Elhendy A, van Domburg RT, Poldermans D, Bax JJ, Nierop PR, Geleijnse ML *et al.* Safety and feasibility of dobutamine-atropine stress echocardiography for the diagnosis of coronary artery disease in diabetic patients unable to perform an exercise stress test. *Diabetes Care* 1998;21:1797-802
- Bremer ML, Monahan KH, Stussy VL, Miller FA Jr, Seward JB, Pellikka PA. Safety of dobutamine stress echocardiography supervised by registered nurse sonographers. J Am Soc Echocardiogr 1998;11:601–5
- 289. Poldermans D, Fioretti PM, Boersma E, Forster T, van Urk H, Cornel JH et al. Safety of dobutamine-atropine stress echocardiography in patients with suspected or proven coronary artery disease. Am J Cardiol 1994;73:456-9
- 290. Mathias W Jr, Arruda A, Santos FC, Arruda AL, Mattos E, Osório A et al. Safety of dobutamine-atropine stress echocardiography: A prospective experience of 4,033 consecutive studies. J Am Soc Echocardiogr 1999; 12:785–91
- 291. Pezzano A, Gentile F, Mantero A, Morabito A, Ravizza P. RITED (Registro Italiano Test Eco-Dobutamina): side effects and complications of echodobutamine stress test in 3041 examinations. *G Ital Cardiol* 1998;28: 102-11
- 292. Beckmann SH, Haug G. National Registry 1995–1998 on 150.000 stress echo examinations: side effects and complications in 60.448 examinations of the registry 1997–1998. *Circulation* 1999;100:3401 (abstract supplement)
- 293. Rodríguez García MA, Iglesias-Garriz I, Corral Fernández F, Garrote Coloma C, Alonso-Orcajo N *et al.* [Evaluation of the safety of stress echocardiography in Spain and Portugal]. *Rev Esp Cardiol* 2001;54: 941-8
- Lattanzi F, Picano E, Adamo E, Varga A. Dobutamine stress echocardiography: safety in diagnosing coronary artery disease. *Drug Saf* 2000; 22:251–62.
- 295. Varga A, Garcia MA, Picano E. International Stress Echo Complication Registry. Safety of stress echocardiography (from the International Stress Echo Complication Registry). Am J Cardiol 2006;98:541–3.
- 296. Fox K, Garcia MA, Ardissino D, Buszman P, Camici PG, Crea F *et al.* Task Force on the Management of Stable Angina Pectoris of the European Society of Cardiology; ESC Committee for Practice Guidelines (CPG). Guidelines on the management of stable angina pectoris: executive summary. The Task Force on the Management of Stable Angina Pectoris of the European Society of Cardiology. *Eur Heart J* 2006;**27**:1341–81.
- 297. Vahanian A, Baumgartner H, Bax J, Butchart E, Dion R, Filippatos G *et al.* Guidelines on the management of valvular heart disease: The Task Force on the Management of Valvular Heart Disease of the European Society of Cardiology. *Eur Heart J* 2007;**28**:230–68.
- 298. American College of Cardiology. American Heart Association Task Force on Practice Guidelines (Writing Committee to revise the 1998 guidelines for the management of patients with valvular heart disease); Society of Cardiovascular Anesthesiologists, Bonow RO, Carabello BA, Chatterjee K, de Leon AC Jr, Faxon DP, Freed MD *et al.* ACC/AHA 2006 guidelines for the management of patients with valvular heart disease: a report of the American College of Cardiology/American Heart Association Task Force on Practice Guidelines (writing Committee to Revise the 1998 guidelines for the management of patients with

valvular heart disease) developed in collaboration with the Society of Cardiovascular Anesthesiologists endorsed by the Society for Cardiovascular Angiography and Interventions and the Society of Thoracic Surgeons. *J Am Coll Cardiol* 2006;**48**:e1–148.

- 299. Otto CM, Pearlman AS, Kraft CD, Miyake-Hull CY, Burwash IG, Gardner CJ. Physiologic changes with maximal exercise in asymptomatic valvular aortic stenosis assessed by Doppler echocardiography. J Am Coll Cardiol 1992;20:1160-7.
- 300. Bache RJ, Wang Y, Jorgensen CR. Hemodynamic effects of exercise in isolated valvular aortic stenosis. *Circulation* 1971;44:1003-13.
- Lancellotti P, Karsera D, Tumminello G, Lebois F, Piérard LA. Determinants of an abnormal response to exercise in patients with asymptomatic valvular aortic stenosis. *Eur J Echocardiogr* 2008;9:338–43.
- 302. de Filippi CR, Willett DL, Brickner ME, Appleton CP, Yancy CW, Eichhorn EJ et al. Usefulness of dobutamine echocardiography in distinguishing severe from nonsevere valvular aortic stenosis in patients with depressed left ventricular function and low transvalvular gradients. Am J Cardiol 1995;75:191–4.
- 303. Bermejo J, García-Fernández MA, Torrecilla EG, Bueno H, Moreno MM, San Román D et al. Effects of dobutamine on Doppler echocardiographic indexes of aortic stenosis. J Am Coll Cardiol 1996;28:1206–13.
- Lin SS, Roger VL, Pascoe R, Seward JB, Pellikka PA. Dobutamine stress Doppler hemodynamics in patients with aortic stenosis: feasibility, safety, and surgical correlations. *Am Heart J* 1998;136:1010-6.
- 305. Monin JL, Monchi M, Gest V, Duval-Moulin AM, Dubois-Rande JL, Gueret P. Aortic stenosis with severe left ventricular dysfunction and low transvalvular pressure gradients: risk stratification by low dose dobutamine echocardiography. J Am Coll Cardiol 2001;37:2101-7.
- 306. Schwammenthal E, Vered Z, Moshkowitz Y, Rabinowitz B, Ziskind Z, Smolinski Ak *et al.* Dobutamine echocardiography in patients with aortic stenosis and left ventricular dysfunction: predicting outcome as a function of management strategy. *Chest* 2001;**119**:1766–77.
- 307. Nishimura RA, Grantham JA, Connolly HM, Schaff HV, Higano ST, Holmes DR Jr. Low-output, low-gradient aortic stenosis in patients with depressed left ventricular systolic function: the clinical utility of the dobutamine challenge in the catheterization laboratory. *Circulation* 2002;**106**:809-13.
- 308. Monin JL, Quéré JP, Monchi M, Petit H, Baleynaud S, Chauvel C *et al*. Low-gradient aortic stenosis: operative risk stratification and predictors for long-term outcome: a multicenter study using dobutamine stress hemodynamics. *Circulation* 2003;**108**:319–24.
- Quere JP, Monin JL, Levy F, Petit H, Baleynaud S, Chauvel C *et al.* Influence of preoperative left ventricular contractile reserve on postoperative ejection fraction in low-gradient aortic stenosis. *Circulation* 2006; 113:1738–44.
- Burwash IG. Low-flow, low-gradient aortic stenosis: from evaluation to treatment. Curr Opin Cardiol 2007;22:84–91.
- 311. Lancellotti P, Lebois F, Simon M, Tombeux C, Chauvel C, Pierard LA. Prognostic importance of quantitative exercise Doppler echocardiography in asymptomatic valvular aortic stenosis. *Circulation* 2005;112: 1377-82.
- Hecker SL, Zabalgoitia M, Ashline P, Oneschuk L, O'Rourke RA, Herrera CJ. Comparison of exercise and dobutamine stress echocardiography in assessing mitral stenosis. *Am J Cardiol* 1997;80:1374–7.
- 313. Schwammenthal E, Vered Z, Agranat O, Kaplinsky E, Rabinowitz B, Feinberg MS. Impact of atrioventricular compliance on pulmonary artery pressure in mitral stenosis: an exercise echocardiographic study. *Circulation* 2000;102:2378–84.
- 314. Reis G, Motta MS, Barbosa MM, Esteves WA, Souza SF, Bocchi EA. Dobutamine stress echocardiography for noninvasive assessment and risk stratification of patients with rheumatic mitral stenosis. J Am Coll Cardiol 2004;43:393-401.
- 315. Tischler MD, Battle RW, Saha M, Niggel J, LeWinter MM. Observations suggesting a high incidence of exercise-induced severe mitral regurgitation in patients with mild rheumatic mitral valve disease at rest. J Am Coll Cardiol 1995;25:128-33.
- 316. Lapu-Bula R, Robert A, Van Craeynest D, D'Hondt AM, Gerber BL, Pasquet A *et al*. Contribution of exercise-induced mitral regurgitation to exercise stroke volume and exercise capacity in patients with dilated cardiomyopathy. *Circulation* 2002;**106**:1342–8.
- Lancellotti P, Gerard PL, Pierard LA. Long-term outcome of patients with heart failure and dynamic functional mitral regurgitation. *Eur Heart J* 2005;26:1528–32.
- Pierard LA, Lancellotti P. The role of ischaemic mitral regurgitation in the pathogenesis of acute pulmonary edema. N Engl J Med 2004;351: 1627-34.

- Agricola E, Oppizzi M, Pisani M, Meris A, Maisano F, Margonato A. Ischaemic mitral regurgitation: mechanisms and echocardiographic classification. *Eur J Echocardiogr* 2008;9:207–21.
- 320. Lancellotti P, Donal E, Cosyns B, Van Camp G, Monin JL, Brochet E et al. Effects of surgery on ischaemic mitral regurgitation: a prospective multicenter registry (SIMRAM registry). Eur J Echocardiogr 2008;9:26–30.
- 321. Boersma E, Poldermans D, Bax JJ *et al.*, DECREASE Study Group (Dutch Echocardiographic Cardiac Risk Evaluation Applying Stress Echocardiography). Predictors of cardiac events after major vascular surgery: role of clinical characteristics, dobutamine echocardiography, and beta-blocker therapy. *JAMA* 2001;**285**:1865–73.
- 322. Shaw LJ, Eagle KA, Gersh BJ, Miller DD. Meta-analysis of intravenous dipyridamole-thallium-201 imaging (1985 to 1994) and dobutamine echocardiography (1991 to 1994) for risk stratification before vascular imaging. *J Am Coll Cardiol* 1996;**27**:787–98.
- 323. Lane RT, Sawada SG, Segar DS, Ryan T, Lalka SG, Williams R et al. Dobutamine stress echocardiography for assessment of cardiac risk before noncardiac surgery. Am J Cardiol 1991;68:976–7.
- 324. Lalka SG, Sawada SG, Dalsing MC, Cikrit DF, Sawchuk AP, Kovacs RL et al. Dobutamine stress echocardiography as a predictor of cardiac events associated with aortic surgery. J Vasc Surg 1992;15:831-42.
- 325. Eichelberger JP, Schwarz KQ, Black ER, Green RM, Ouriel K. Predictive value of dobutamine echocardiography just before noncardiac vascular surgery. Am J Cardiol 1993;72:602–7.
- 326. Poldermans D, Fioretti PM, Forster T, Thomson IR, Boersma E, el-Said EM et al. Dobutamine stress echocardiography for assessment of perioperative cardiac risk in patients undergoing major vascular surgery. *Circulation* 1993;87:1506–12.
- 327. Sicari R, Ripoli A, Picano E, Pulignano G, Minardi G, Rossi E et al., EPIC (Echo Persantine International Cooperative) Study Group. Long-term prognostic value of dipyridamole echocardiography in vascular surgery: a large-scale multicenter study. Coron Artery Dis 2002;13: 49-55.
- McFalls EO, Ward HB, Moritz TE, Goldman S, Krupski WC, Littooy F et al. Coronary-artery revascularization before elective major vascular surgery. N Engl J Med 2004;351:2795-804.
- 329. Schouten O, van Domburg RT, Bax JJ, de Jaegere PJ, Dunkelgrun M, Feringa HH et al. Noncardiac surgery after coronary stenting: early surgery and interruption of antiplatelet therapy are associated with an increase in major adverse cardiac events. J Am Coll Cardiol 2007; 49:122-4.
- 330. Poldermans D, Schouten O, Vidakovic R, Bax JJ, Thomson IR, Hoeks SE et al., DECREASE Study Group. A clinical randomized trial to evaluate the safety of a noninvasive approach in high-risk patients undergoing major vascular surgery: the DECREASE-V Pilot Study. J Am Coll Cardiol 2007;49:1763–9.
- 331. Fleisher LA, Beckman JA, Brown KA, Calkins H, Chaikof E, Fleischmann KE et al., American College of Cardiology/American Heart Association Task Force on Practice Guidelines Writing Committee to Update the 2002 Guidelines on Perioperative Cardiovascular Evaluation for Noncardiac Surgery; American Society of Echocardiography; American Society of Nuclear Cardiology; Heart Rhythm Society; Society of Cardiovascular Anesthesiologists; Society for Cardiovascular Angiography Interventions; Society for Vascular Medicine, Biology. ACC/AHA 2006 guideline update on perioperative cardiovascular evaluation for noncardiac surgery: focused update on perioperative betablocker therapy: a report of the American College of Cardiology/ American Heart Association Task Force on Practice Guidelines (Writing Committee to Update the 2002 Guidelines on Perioperative Cardiovascular Evaluation for Noncardiac Surgery): developed in collaboration with the American Society of Echocardiography, American Society of Nuclear Cardiology, Heart Rhythm Society, Society of Cardiovascular Anesthesiologists, Society for Cardiovascular Angiography and Interventions, and Society for Vascular Medicine and Biology. Circulation 2006; 113:2662-74.
- 332. Poldermans D, Boersma E, Bax JJ, Thomson IR, van de Ven LL, Blankensteijn JD et al. The effect of bisoprolol on perioperative mortality and myocardial infarction in high-risk patients undergoing vascular surgery. Dutch Echocardiographic Cardiac Risk Evaluation Applying Stress Echocardiography Study Group. N Engl J Med 1999;341:1789–94.
- 333. Poldermans D, Bax JJ, Schouten O, Neskovic AN, Paelinck B, Rocci G et al., Dutch Echocardiographic Cardiac Risk Evaluation Applying Stress Echo Study Group. Should major vascular surgery be delayed because of preoperative cardiac testing in intermediate-risk patients receiving beta-blocker therapy with tight heart rate control? J Am Coll Cardiol 2006;48:964-9.

- 334. Trippi JA, Lee KS, Kopp G, Nelson DR, Yee KG, Cordell WH. Dobutamine stress tele-echocardiography for evaluation of emergency department patients with chest pain. J Am Coll Cardiol 1997;30:627-32.
- 335. Colon PJ 3rd, Guarisco JS, Murgo J, Cheirif J. Utility of stress echocardiography in the triage of patients with atypical chest pain from the emergency department. Am J Cardiol 1998;82:1282-4.
- 336. Geleijnse ML, Elhendy A, Kasprzak JD, Rambaldi R, van Domburg RT, Cornel JH et al. Safety and prognostic value of early dobutamine-atropine stress echocardiography in patients with spontaneous chest pain and a non-diagnostic electrocardiogram. Eur Heart J 2000;21:397–406.
- Orlandini A, Tuero E, Paolasso E, Vilamajo OG, Diaz R. Usefulness of pharmacologic stress echocardiography in a chest pain center. *Am J Cardiol* 2000;86:1247–50.
- Buchsbaum M, Marshall E, Levine B, Bennett M, DiSabatino A, O'Connor R et al. Emergency department evaluation of chest pain using exercise stress echocardiography. Acad Emerg Med 2001;8:196–9.
- 339. Conti A, Paladini B, Toccafondi S, Magazzini S, Olivotto I, Galassi F et al. Effectiveness of a multidisciplinary chest pain unit for the assessment of coronary syndromes and risk stratification in the Florence area. Am Heart J 2002;144:630–5.
- 340. Conti A, Sammicheli L, Gallini C, Costanzo EN, Antoniucci D, Barletta G. Assessment of patients with low-risk chest pain in the emergency department: head-to-head comparison of exercise stress echocardiography and exercise myocardial SPECT. Am Heart J 2005;149:894–901.
- 341. Jeetley P, Burden L, Senior R. Stress echocardiography is superior to exercise ECG in the risk stratification of patients presenting with acute chest pain with negative troponin. *Eur J Echocardiogr* 2006;7:155-64.
- 342. Sicari R. Relevance of tissue Doppler in the quantification of stress echocardiography for the detection of myocardial ischaemia in clinical practice. *Cardiovasc Ultrasound* 2005;**3**:2.
- 343. Crouse LJ, Cheirif J, Hanly DE, Kisslo JA, Labovitz AJ, Raichlen JS et al. Opacification and border delineation improvement in patients with suboptimal endocardial border definition in routine echocardiography: results of phase III Albunex multicenter trial. J Am Coll Cardiol 1993; 22:1494–500.
- 344. Ikonomidis I, Holmes E, Narbuvold H, Bolstad B, Muan B, Nihoyannopoulos P. Left ventricular wall motion assessment and endocardial border delineation after intravenous injection of Infoson<sup>™</sup> during dobutamine stress echocardiography. *Coron Artery Dis* 1998;9: 567–76.
- 345. Ahmad M, Xie T, McCulloch M, Abreo G, Runge M. Real-time threedimensional dobutamine stress echocardiography in assessment stress echocardiography in assessment of ischaemia: comparison with twodimensional dobutamine stress echocardiography. J Am Coll Cardiol 2001;37:1303-9.
- 346. Hung J, Lang R, Flachskampf F, Shernan SK, McCulloch ML, Adams DB et al. ASE. 3D echocardiography: a review of the current status future directions. J Am Soc Echocardiogr 2007;20:213–33.
- 347. Hoffmann R, Altiok E, Nowak B, Heussen N, Kuhl H, Kaiser HJ et al. Strain rate measurement by Doppler echocardiography allows improved assessment of myocardial viability inpatients with depressed left ventricular function. J Am Coll Cardiol 2002;39:443-9.
- 348. Madler CF, Payne N, Wilkenshoff U, Cohen A, Derumeaux GA, Pierard LA et al., Myocardial Doppler in Stress Echocardiography (MYDISE) Study Investigators. Non-invasive diagnosis of coronary artery disease by quantitative stress echocardiography: optimal diagnostic models using offline tissue Doppler in the MYDISE study. Eur Heart J 2003;24:1584–94.
- Voigt JU, Exner B, Schmiedehausen K, Huchzermeyer C, Reulbach U, Nixdorff U et al. Strain-rate imaging during dobutamine stress echocardiography provides objective evidence of inducible ischaemia. Circulation 2003;107:2120-6.
- 350. Voigt JU, Nixdorff U, Bogdan R, Exner B, Schmiedehausen K, Platsch G et al. Comparison of deformation imaging and velocity imaging for detecting regional inducible ischaemia during dobutamine stress echocardiography. Eur Heart J 2004;25:1517–25.
- 351. Ingul CB, Stoylen A, Slordahl SA, Wiseth R, Burgess M, Marwick TH. Automated analysis of myocardial deformation at dobutamine stress echocardiography: an angiographic validation. J Am Coll Cardiol 2007; 49:1651–9.
- 352. Gibbons RJ, Abrams J, Chatterjee K, Daley J, Deedwania PC, Douglas JS et al., American College of Cardiology; American Heart Association Task Force on Practice Guidelines. Committee on the Management of Patients With Chronic Stable Angina. ACC/AHA 2002 guideline update for the management of patients with chronic stable angina: a report of the American College of Cardiology/American Heart Association Task Force on Practice Guidelines (Committee to Update the 1999 Guidelines for the management of Patients With Chronic Stable Angina). Circulation 2003;107:149-58.

- 353. Geleijnse ML, Elhendy A. Can stress echocardiography compete with perfusion scintigraphy in the detection of coronary artery disease and cardiac risk assessment? *Eur J Echocardiogr* 2000;1:12–21.
- 354. Kim WY, Danias PG, Stuber M, Flamm SD, Plein S, Nagel E et al. Coronary magnetic resonance angiography for the detection of coronary stenoses. N Engl J Med 2001;345:1863–9.
- 355. Kim RJ, Wu E, Rafael A, Chen EL, Parker MA, Simonetti O *et al*. The use of contrast-enhanced magnetic resonance imaging to identify reversible myocardial dysfunction. *N Engl J Med* 2000;**343**:1445–53.
- 356. Nagel E, Lehmkuhl HB, Bocksch W, Klein C, Vogel U, Frantz E et al. Noninvasive diagnosis of ischaemia-induced wall motion abnormalities with the use of high-dose dobutamine stress MRI: comparison with dobutamine stress echocardiography. *Circulation* 1999;99:763–70.
- 357. Pingitore A, Lombardi M, Scattini B, De Marchi D, Aquaro GD, Positano V, Picano E. Head to head comparison between perfusion and function during accelerated high-dose dipyridamole magnetic resonance stress for the detection of coronary artery disease. *Am J Cardiol* 101:8–14.
- Paetsch I, Jahnke C, Fleck E, Nagel E. Current clinical applications of stress wall motion analysis with cardiac magnetic resonance imaging. *Eur J Echocardiogr* 2005;6:317–26.
- 359. Sicari R, Pingitore A, Aquaro G, Pasanisi E, Lombardi M, Picano E. Cardiac functional stress imaging: a sequential approach with stress echo and cardiovascular magnetic resonance. *Cardiovasc Ultrasound* 2007;5:47.
- 360. Picano E. Sustainability of medical imaging. *BMJ* 2004;**328**:578-80.
- Picano E. Informed consent and communication of risk from radiological and nuclear medicine examinations: how to escape from a communication inferno. *BMJ* 2004;329:849–51.
- 362. Picano E. Economic and biological costs of cardiac imaging. *Cardiovasc Ultrasound* 2005;3:13.
- 363. Marwick TH. Cost-effectiveness of stress echocardiography for assessment of coronary artery disease: what we know and what we need to know. Eur J Echocardiogr 2000;1:22–31.
- 364. Picano E, Lattanzi F, Orlandini A, Marini C, L'Abbate A. Stress echocardiography and the human factor: the importance of being expert. J Am Coll Cardiol 1991;17:666-9.
- 365. Segall HN. The electrocardiogram and its interpretation: a study of reports by 20 physicians on a set of 100 electrocardiograms. Can Med Assoc 1960;82:2-6.
- Blackburn H. The exercise electrocardiogram: differences in interpretation. Am J Cardiol 1968;21:871–80.
- 367. Atwood JE, Jensen D, Froelicher V, Witztum K, Gerber K, Gilpin E et al. Agreement in human interpretation of analog thallium myocardial perfusion images. *Circulation* 1981;64:601–9.
- Zir LM, Miller SW, Dinsmore RE, Gilbert JP, Harthorne JW. Interobserver variability in coronary angiography. *Circulation* 1976;53:627–32.
- 369. Borges AC, Pingitore A, Cordovil A, Sicari R, Baumann G, Picano E. Heterogeneity of left ventricular regional wall thickening following dobutamine infusion in normal human subjects. *Eur Heart J* 1995; 16:1726–30.
- 370. Carstensen S, Ali SM, Stensgaard-Hansen FV, Toft J, Haunso S, Kelbaek H et al. Dobutamine-atropine stress echocardiography in asymptomatic healthy individuals. The relativity of stress-induced hyperkinesia. Circulation 1995;92:3453-63.
- Castini D, Gentile F, Ornaghi M, Montani E, Lippolis A, Mangiarotti E et al. Dobutamine echocardiography: usefulness of digital image processing. Eur Heart J 1995;16:1420-4.
- 372. Hoffmann R, Marwick TH, Poldermans D, Lethen H, Ciani R, van der Meer P et al. Refinements in stress echocardiographic techniques improve inter-institutional agreement in interpretation of dobutamine stress echocardiograms. Eur Heart J 2002;23:821–9.
- 373. Bjork Ingul C, Stoylen A, Slordahl SA, Wiseth R, Burgess M, Marwick TH. Automated analysis of myocardial deformation at dobutamine stress echocardiography. An angiographic validation. J Am Coll Cardiol 2007; 49:1651–9.
- 374. Franke A, Hoffmann R, Kuhl HP et al. Non-contrast second harmonic imaging improves interobserver agreement and accuracy of dobutamine stress echocardiography in patients with impaired image quality. *Heart* 2000;83:133-40.
- 375. Zamorano J, Sánchez V, Moreno R, Almería C, Rodrigo J, Serra V et al. Contrast agents provide a faster learning curve in dipyridamole stress echocardiography. Int J Cardiovasc Imaging 2002;18:415–9.
- Varga A, Picano E, Dodi C, Barbieri A, Pratali L, Gaddi O. Madness and method in stress echo reading. *Eur Heart J* 1999;20:1271-5.
- 377. Hoffmann R, Lethen H, Marwick T, Rambaldi R, Fioretti P, Pingitore A et al. Standardized guidelines for the interpretation of dobutamine echocardiography reduce interinstitutional variance in interpretation. Am J Cardiol 1998;82:1520-4.
- Imran MB, Palinkas A, Pasanisi EM, De Nes M, Picano E. Optimal reading criteria in stress echocardiography. *Am J Cardiol* 2002;90:444–5.