

Role of multimodality cardiac imaging in the management of patients with hypertrophic cardiomyopathy: an expert consensus of the European Association of Cardiovascular Imaging Endorsed by the Saudi Heart Association

Nuno Cardim^{1*}, (Chair), Maurizio Galderisi², (Co-chair), Thor Edvardsen³, Sven Plein⁴, Bogdan A. Popescu⁵, Antonello D'Andrea⁶, Oliver Bruder⁷, Bernard Cosyns⁸, Laurent Davin⁹, Erwan Donal^{10,11}, Antonio Freitas¹², Gilbert Habib^{13,14}, Anastasia Kitsiou¹⁵, Steffen E. Petersen¹⁶, Stephen Schroeder¹⁷, and Patrizio Lancellotti^{18,19}

Document Reviewers: Paolo Camici (Italy), Raluca Dulgheru (Belgium), Andreas Hagendorff (Germany), Massimo Lombardi (Italy), Denisa Muraru (Italy), Rosa Sicari (Italy)

¹Cardiac Imaging Department, Hospital da Luz, Lisbon, Portugal; ²Department of Advanced Biomedical Sciences, Federico II University Hospital, Naples, Italy; ³Department of Cardiology, Center of Cardiological Innovation, Oslo University Hospital & University of Oslo, Oslo, Norway; ⁴Multidisciplinary Cardiovascular Research Centre & Leeds Institute of Cardiovascular and Metabolic Medicine, University of Leeds, Leeds, LS2 9JT, UK; ⁵University of Medicine and Pharmacy 'Carol Davila' — Eurocolab, Institute of Cardiovascular Diseases, Bucharest, Romania; ⁶Second University of Naples, AORN dei Colli, Monaldi Hospital, Naples, Italy; ⁷Department of Cardiology and Angiology, Contilia Heart and Vascular Center, Elisabeth Hospital Essen, Essen, Germany; ⁸Department of Cardiology, Universtair Ziekenhuis Brussel, Centrum Voor Hart-en Vaatziekten and CHIREC, Brussels, Belgium; ⁹Department of Cardiology, Interventional and Cardiovascular Imaging, University of Liège Hospital, Liège, Belgium; ¹⁰Department of Cardiology, Hospital Pontchaillou-University Medical Center, Rennes, France; ¹¹LTSI, INSERM 1099, Université Rennes-1, Rennes, France; ¹²Cardiology Department, Hospital Fernando Fonseca, Amadora, Portugal; ¹³Aix-Marseille Université, Marseille France; ¹⁴Cardiology Department, APHM, La Timone Hospital, Marseille, France; ¹⁵Cardiology Department, Sismanoglio Hospital, Athens, Greece; ¹⁶NIHR Cardiovascular Biomedical Research Unit at Barts, William Harvey Research Institute, Queen Mary University of London, London, UK; ¹⁷Department of Cardiology, Alb-Fils-Kliniken Goeppingen, Germany; ¹⁸Department of Cardiology, University of Liège Hospital, GIGA Cardiovascular Sciences, Heart Valve Clinic, CHU Sart Tilman, Belgium; and ¹⁹GVM Care and Research, Italy

Received 19 November 2014; accepted after revision 21 November 2014; online publish-ahead-of-print 3 February 2015

Taking into account the complexity and limitations of clinical assessment in hypertrophic cardiomyopathy (HCM), imaging techniques play an essential role in the evaluation of patients with this disease. Thus, in HCM patients, imaging provides solutions for most clinical needs, from diagnosis to prognosis and risk stratification, from anatomical and functional assessment to ischaemia detection, from metabolic evaluation to monitoring of treatment modalities, from staging and clinical profiles to follow-up, and from family screening and preclinical diagnosis to differential diagnosis. Accordingly, a multimodality imaging (MMI) approach (including echocardiography, cardiac magnetic resonance, cardiac computed tomography, and cardiac nuclear imaging) is encouraged in the assessment of these patients. The choice of which technique to use should be based on a broad perspective and expert knowledge of what each technique has to offer, including its specific advantages and disadvantages. Experts in different imaging techniques should collaborate and the different methods should be seen as complementary, not as competitors. Each test must be selected in an integrated and rational way in order to provide clear answers to specific clinical questions and problems, trying to avoid redundant and duplicated information, taking into account its availability, benefits, risks, and cost.

Keywords

Hypertrophic cardiomyopathy • Left ventricular hypertrophy • Echocardiography • Cardiac magnetic resonance • Cardiac computed tomography • Cardiac nuclear imaging • Multimodality imaging

* Corresponding author. Tel: +351 217 970 987; Email: ncardim@hospitaldalu.pt

Published on behalf of the European Society of Cardiology. All rights reserved. © The Author 2015. For permissions please email: journals.permissions@oup.com.

Introduction

Definitions, epidemiology, and pathology

To clinical cardiologists and cardiac imagers, the expression 'left ventricular hypertrophy' (LVH) describes a specific phenotype of increased wall thickness (WT) and/or LV mass. However, the hypertrophic phenotype is a common final pathway of multiple different genetic and acquired conditions, including abnormal load conditions, sarcomeric abnormalities (hyperplasia, hypertrophy, and disarray), and intracellular and interstitial accumulation of different materials (fibrosis, infiltration, etc.).¹

Sarcomeric hypertrophic cardiomyopathy (HCM) is the major cause of unexplained LVH. It is a primary myocardial disease, defined by inappropriate LV hypertrophy, disproportionate to the degree of LV loading conditions, occurring in the absence of another cardiac or systemic disease, metabolic or multiorgan syndrome associated with LVH. HCM also affects other cardiac structures such as the mitral valve apparatus, the small coronary arteries, and the cardiac interstitium.^{2,3}

HCM is the most common genetic heart disease, phenotypically affecting at least 0.2% (1 : 500) of general adult populations of different genders, ethnicities, and races.^{4,5} It usually results from mutations in genes encoding sarcomeric proteins, transmitted in an autosomal dominant inherited pattern, with incomplete penetrance and variable expression.^{6,7}

The classical clinical diagnosis of HCM is based on unexplained LVH by imaging techniques, though in the last decades the role of genetic diagnosis has increased.^{2,3,6–12}

The typical pathological findings of the disease are myocyte hypertrophy and hyperplasia, myocyte disarray, small vessel disease, and fibrosis.^{13,14} Two major types of fibrosis are seen: interstitial fibrosis (increased collagen, without evidence of cardiomyocyte loss) and replacement fibrosis (increased collagen with evidence of cardiomyocyte loss).^{15–18}

Natural history and clinical course

HCM is often a benign condition, asymptomatic, and with normal life expectancy,¹⁹ but some patients have adverse clinical profiles and serious complications. Although symptoms can occur at any age, they are more common between the ages of 20 and 40 and later presentation is generally associated with less severe forms of the disease.

Sudden cardiac death (SCD) is the most devastating presentation, and HCM represents the most frequent cause of SCD in the young and in athletes under 35 years old in countries without systematic sport screening programmes.²⁰

Heart failure (HF) and atrial fibrillation (AF), especially when cardioembolic events occur, are other clinical presentation modalities and represent important causes of disability in middle and older age groups. Intraventricular obstruction is a common associated finding that often alters the natural history of HCM. The overall mortality of untreated HCM patients is about 1.3% per year (0.8% in the general population), but the absolute individual risk is highly variable.²¹

While some HCM topics (SCD and intraventricular obstruction) have been extensively studied, others (myocardial ischaemia and the natural history of the disease) remain relatively 'forgotten' and are research priorities in disease investigation.²²

Determinants of HF, arrhythmias, and myocardial ischaemia

HF, arrhythmias, and ischaemia represent some of the major consequences of HCM.¹²

Heart failure

HF in HCM may result from LV systolic and/or diastolic dysfunction and from intraventricular obstruction. All phases of diastole are affected in HCM. Abnormal relaxation occurs as a consequence of disturbed calcium kinetics, ischaemia, LVH, and fibrosis. Abnormal stiffness and compliance result from abnormal LV geometry, impaired sarcomeric properties, myocyte disarray, and fibrosis.^{23–26}

In some patients, during the natural history of the disease, bursts of silent, asymptomatic microvascular ischaemia lead to progressive cell death, with replacement fibrosis that predicts LV adverse remodeling with evolution to LV systolic dysfunction.^{27,28}

In the advanced stages of LV systolic dysfunction,²⁹ additional features such as functional mitral regurgitation (MR), pulmonary arterial hypertension (PHT), and right ventricular (RV) systolic dysfunction may also contribute to HF symptoms and prognosis.

Arrhythmias

The arrhythmogenic substrate for ventricular arrhythmias in HCM is multifactorial. Myocyte disarray and fibrosis play important roles,³⁰ but microvascular dysfunction and ischaemia can also be determinants. In the advanced stages, ventricular arrhythmias are also associated with LV systolic dysfunction.²⁹

AF results from left atrial (LA) dilation and dysfunction³¹ partially caused by haemodynamic factors, mainly LV diastolic dysfunction and MR.

Myocardial ischaemia

Myocardial ischaemia in HCM is mainly due to increased oxygen demand (LVH, diastolic dysfunction, and obstruction) and to

Table 1 Imaging in HCM: imaging solutions for clinical needs

1. Diagnosis
2. Anatomy: confirmation and characterization of LVH, mitral valve apparatus, intraventricular obstruction, and tissue characterization
3. Myocardial function: systolic and diastolic function
4. Ischaemia (macro and microvascular)—functional and anatomical imaging
5. Metabolism, myocardial receptors, and innervation
6. Monitoring of different treatment modalities: medical treatment, surgery, ASA, and pacing
7. Staging and natural history: G+, P–, non-hypertrophic stage and early phenotype, classical phenotype, adverse remodelling, and overt dysfunction
8. Clinical profiles: SCD profile, HF profile, AF—stroke profile
9. Follow-up
10. Prognosis/risk stratification
11. Family screening and preclinical diagnosis
12. Differential diagnoses with phenocopies

G+, genotype positive; P–, phenotype negative; ASA, alcohol septal ablation.

decreased perfusion (small vessel disease, abnormal vascular response, increased resistance, and myocardial bridging).^{27,30–33} Among these mechanisms, the major cause of myocardial ischaemia in HCM is arteriolar remodelling with coronary microvascular dysfunction. Recent studies showed an association between ischaemia, fibrosis, and LV remodelling, providing support that microvascular dysfunction is responsible for myocardial ischaemia-mediated myocyte death, and thus replacement fibrosis.^{34,35}

The role of imaging in HCM: diagnosis, clinical profiles, and follow-up

On account of the complexity and the limitations of clinical assessment in HCM, multimodality imaging (MMI) techniques—

echocardiography (echo), cardiac magnetic resonance (CMR), cardiac computed tomography (CCT), and cardiac nuclear imaging (CNI)—provide a broad spectrum of information, from diagnosis to clinical management of the major clinical profiles of the disease (SCD, HF, and AF/stroke;³⁶ Tables 1 and 2; Figure 1).

Patients with HCM usually require lifelong follow-up. Though the approach remains individualized we suggest that transthoracic echo (TTE) should be performed every 1–2 years in clinically stable patients (Table 3) and CMR at least once after the diagnosis of HCM (Table 4) if local resources and expertise permit, being repeated during follow-up when clinically indicated.

The role of imaging in HCM: preventive and therapeutic strategies

Imaging plays an essential role in the estimation of risk of SCD and in the monitoring of therapy in HCM patients.

The risk of SCD in HCM is ~1% per year and implantable cardioverter defibrillator (ICD) therapy is effective in its prevention.

In the classical strategy,³⁷ the risk increases proportionally to the number of five risk factors (one provided by imaging), but the negative and positive predictive values (NPV and PPV) of this strategy are low. In a new, recently validated individualized model,³⁸ of the eight pre-specified predictor variables related to SCD risk at 5 years assessed at baseline evaluation, half were derived from echocardiography, strengthening the crucial role of imaging in this topic.

Additional future prediction of SCD may emerge from assessment of ischaemia and fibrosis. The presence of late gadolinium

Table 2 Resolution and contrast to noise ratio of the different imaging techniques

	Echo	CMR	CCT	CNI
Spatial resolution	+++ ^a	+++	++++	++
Temporal resolution	++++	+++	++	+
Contrast to noise ratio	++	++++	+++	++

CMR, cardiac magnetic resonance; CCT, cardiac computed tomography; Echo, echocardiography; CNI, cardiac nuclear imaging.

^aThe absolute spatial resolution of ultrasound is excellent, but in the clinical setting it is affected by probe frequency and depth (penetration), as well as by patient's factors.

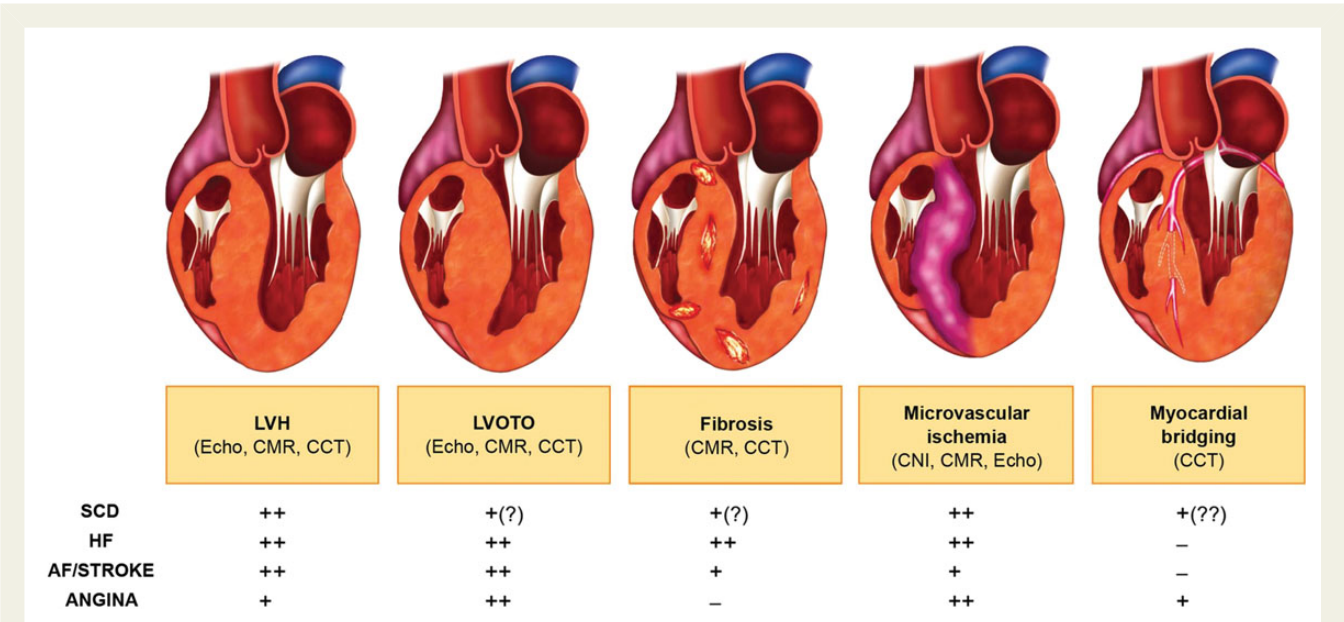

Figure 1 Imaging phenotypes (LVH, LVOTO, fibrosis, microvascular ischaemia, and myocardial bridging) and clinical profiles/phenotypes (SCD, HF, AF/stroke, and angina) of HCM. LVH: an important determinant (++) of SCD, HF, and AF in HCM, may be associated with angina (+). LVOTO: an important determinant (++) of HF, AF, and angina in HCM; its role in SCD is still in research [+(?)]. Fibrosis: an important determinant of HF (++), it is also related (+) to AF in HCM; its precise role in SCD is still in investigation [+(?)]; no role in angina. Microvascular ischaemia (more common in subendocardial regions of hypertrophied walls) is thought to be a strong determinant of angina, SCD, and HF (++) and is also related (+) to AF. Myocardial bridging is a common feature of HCM. It may cause angina and anecdotal cases have linked it to SCD. It has no clear role in HF and AF. LVOTO, left ventricular outflow tract obstruction.

Table 3 What an echo report in HCM should include

Left ventricle findings	<ul style="list-style-type: none"> – Wall thickness Involved segments and maximal thickness (consider contrast echo); septal: posterior wall ratio Consider asymmetric septal hypertrophy and septal morphology (reverse curvature, neutral, and sigmoid), concentric, midventricular, and apical variants Consider RV hypertrophy – Left ventricle cavity size – Systolic function EF, fractional shortening, and indexed stroke volume also consider s' (DMI) and longitudinal strain (2D-STE) – Diastolic function E/e' lateral, Ar-A, LA volume index, sPAP – Left ventricular outflow tract obstruction Mechanism, provokable vs. fixed obstruction Level of obstruction (consider midventricular obstruction) Presence and severity at rest and under provocative manoeuvres—Valsalva, standing (obstructive, provokable obstructive or non-obstructive HCM)
Mitral valve findings	<ul style="list-style-type: none"> Mitral SAM and its characterization (septal contact and duration) Leaflets, chordae and PM abnormalities Exclude concurrent organic disease Presence, mechanism, and severity of MR
Aortic valve findings	<ul style="list-style-type: none"> Leaflet sclerosis Mid-systolic partial valve closure

EF, ejection fraction; DMI, Doppler myocardial imaging; HCM, hypertrophic cardiomyopathy; SAM, systolic anterior motion of the mitral valve; LA, left atria; PAP, pulmonary arterial systolic pressure; STE, speckle tracking echocardiography; PM, papillary muscles.

Table 4 What a CMR report in HCM should include

1. Left ventricle volumes, mass, and ejection fraction
2. Location, type, distribution of hypertrophy, maximal WT and diastolic wall thickness to volume ratio
Septum, apex, and midventricular
Concentric, focal, intermediate, diffuse
3. Degree of asymmetry
Compare the thickest with thinnest wall (e.g. septum and lateral wall)
4. LVOT or mid-cavity obstruction
Provide peak velocity/gradient
5. LGE
Presence/absence
Pattern (RV insertion points and intramural) and extension (%)
6. Evidence of MR
7. Mitral valve apparatus (leaflets, chordae, PMs)
Description and its relation to obstruction /MR

HCM, hypertrophic cardiomyopathy; CMR, cardiac magnetic resonance; LVOT, left ventricular outflow tract; RV, right ventricle; LGE, late gadolinium enhancement.

enhancement (LGE) on CMR has recently been linked with SCD, but its clear role in risk stratification is yet to be defined (Table 5).^{39,40}

Table 5 EACVI expert consensus key points on MMI in HCM

1. Imaging tests play an essential role in HCM, and a MMI approach is encouraged in the assessment of this disease.
2. Experts in different imaging techniques must collaborate and the different imaging methods must be seen as complementary rather than competitive. Each test must be selected in an integrated and rational way, providing answers to specific clinical questions and problems, trying to avoid redundant and duplicated information, always taking into account its availability, benefits, risks, and cost.
3. Echocardiography is recommended in all HCM patients and should be performed every 1–2 years in clinically stable patients.
4. CMR should be considered in all HCM patients. It should be performed at least once (at the initial evaluation) if local resources and expertise permit, and may be repeated according to potential changes in the clinical status, in order to answer to specific clinical questions and problems.
5. Cardiac CT and nuclear imaging techniques have more limited indications in this disease and are only indicated in specific clinical situations.

The assessment of anatomy

Imaging hypertrophy

Imaging plays a major role in the assessment of hypertrophy in HCM, contributing to its diagnosis, assessment of regional distribution, and quantification, with relevant prognostic implications.

LVH is a dynamic process in HCM: it is rare in childhood (only seen in very severe disease and in phenocopies), during adolescence the beginning and growth of LVH often occurs, and in adults the rule is stabilization, often with mild regression of WT. In the presence of 'paradoxical reverse remodelling' in adults (increase of LVH), an additional cause of LVH [obesity, sports, hypertension (HT), aortic stenosis, and infiltration] should be excluded.

In HCM, LVH is often segmental, with non-contiguous patterns of increased WT. It may affect from only one to all LV segments,⁴¹ but the basal interventricular septum (IVS) is the most common region of hypertrophy.

As hypertrophy can be found at any location, its presence, distribution, and severity should be documented using a common standardized protocol for all imaging techniques. Measurements of LV WT should be performed at end-diastole and are more accurate in short-axis views (though all available views should be used²¹). All LV segments should be examined from base to apex.⁴²

Echocardiography

TTE is the initial imaging modality for the evaluation of LVH² (Figure 2). The following two-dimensional (2D) echo diagnostic criteria are used:

- (i) unexplained maximal WT > 15 mm (or higher than 2 standard deviation (SD) for age, gender, and height) in any myocardial segment, or

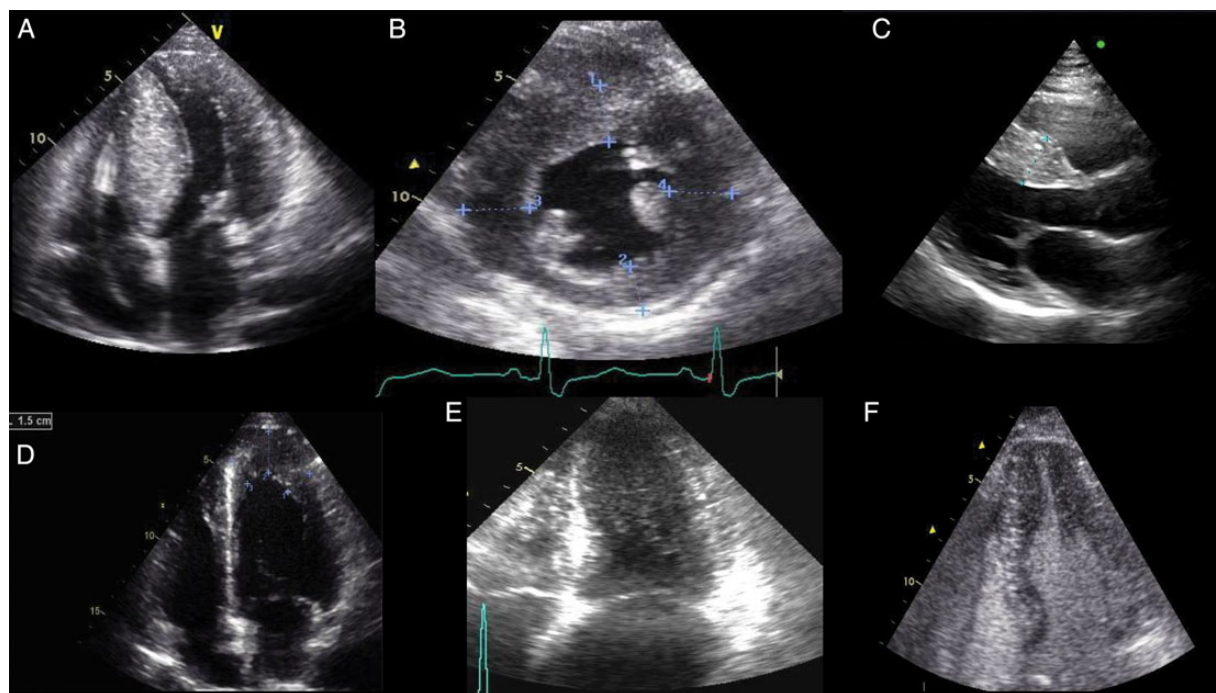

Figure 2 Echocardiography and LVH. Top: (A) apical 4C view, diffuse massive LVH, an ICD lead may be seen in the right chambers; (B) short-axis view, PMs level; (C) parasternal long-axis view, with ASH. Bottom: Apical HCM. (D) Apical four-chamber view, telediastolic frame, apical thickness 15 mm. (E) Apical HCM, four-chamber view, no contrast, ace of spade configuration. (F) Apical HCM, four-chamber view, left ventricular cavity opacification with contrast.

- (ii) Asymmetric septal hypertrophy (ASH): septal/posterior WT ratio of >1.3 in normotensive patients (>1.5 in HT).

In first-degree relatives of patients with an established diagnosis of HCM, lower cut-off values are used, and a WT of ≥ 13 mm in the anterior septum or posterior wall suggests the diagnosis.⁴³

The distribution of hypertrophy in HCM is classically assessed by 2D echo and several time-honoured classifications have been proposed. Though attractive by their simplicity, its clinical implications are limited.^{44–48}

Asymmetric septal hypertrophy (ASH) is common, but non-specific of HCM (early HT, RV hypertrophy, and inferior myocardial infarction with previous LVH can present with ASH).

To diagnose other localized forms of LVH, the addition of contrast echocardiographic agents to induce LV cavity opacification is useful when echo images are suboptimal (specifically in the lateral or antero-lateral LV wall and in the apex).

IVS morphology has also been correlated with the probability of a positive genetic test for sarcomeric mutations: accordingly, a reverse IVS is associated with a high probability of a positive genetic test, apical or neutral IVS with a moderate probability, and a 'sigmoid' IVS with a low probability of a positive test.⁷

Correct orientation and beam alignment is essential to avoid foreshortened or oblique sections that overestimate WT. Measurements should be done at end-diastole and are more accurate in short-axis views using bidimensional echo at the mitral valve, papillary muscles (PMs), and apical levels. Though all available views may be

used to confirm WT, measurements in apical views overestimate WT because of the constraints of lateral resolution.

Additionally, as the inclusion of RV structures (elements of the tricuspid valve apparatus, RV moderator band, *crista supraventricularis*, and RV trabeculations) in measurements often leads to false septal hypertrophy, the identification of these structures and its exclusion from measurements must be systematically performed.

3D echo might provide more accurate information on LV geometry and mass⁴⁹ and also on left ventricular outflow tract (LVOT) morphology, specifically in the assessment of the aorto-septal angle, a marker of inducible left ventricular outflow tract obstruction (LVOTO).⁵⁰ However, 3D echo is still underutilized in HCM and its incremental value remains largely unknown.⁵¹

RV WT should also be measured. (Normal RV WT is <5 mm in subcostal or parasternal long-axis views at end-diastole, at the level of the tricuspid chordae²). Inclusion of epicardial fat in the measurement of RV free WT is a common cause of false RVH.

Cardiac magnetic resonance

CMR should be considered in the initial evaluation of all patients with HCM if local resources and expertise permit.¹⁹ It provides complete coverage of both ventricles and is the gold standard for the assessment of WT^{28,52–54} and chamber volumes, with high spatial and temporal resolution, in any plane and without ionizing radiation^{2,36} (Figure 3).

Cine CMR using steady-state free precession (SSFP) pulse sequences is recommended and produces sharp contrast between

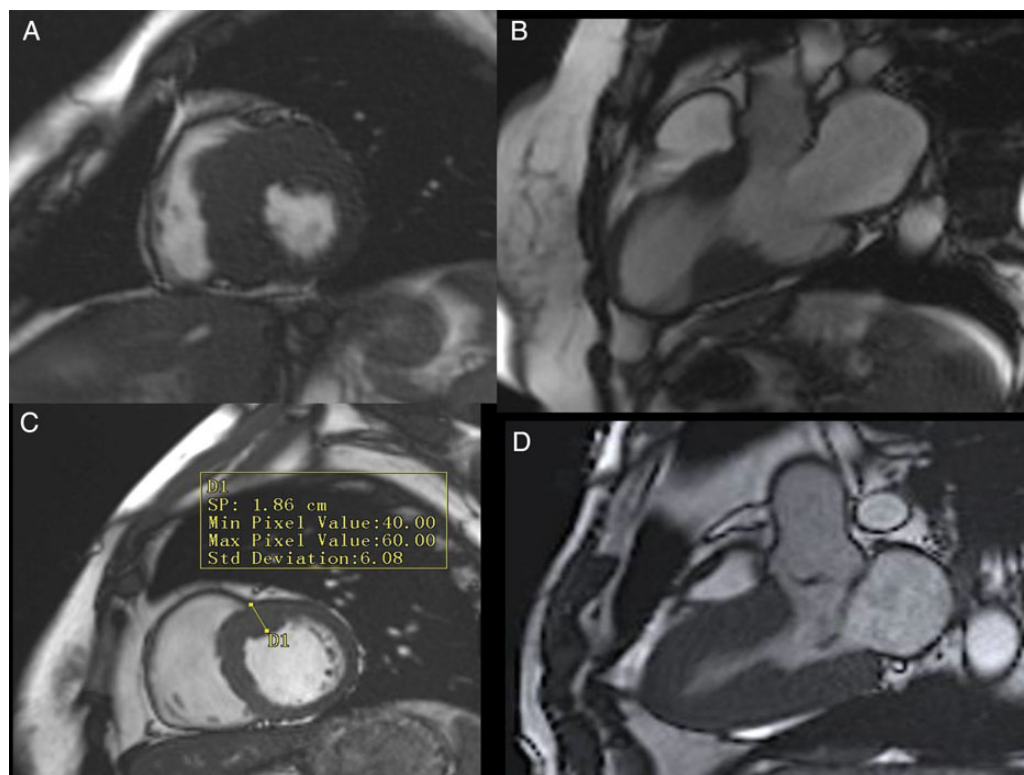

Figure 3 CMR and LVH. Cine CMR-SSFP in different HCM patients. Top: (A) Basal short-axis view, LVH only sparing the lateral wall. (B) Three-chamber view, midventricular hypertrophy of the medial segments of the posterior wall and anterior IVS. Bottom: (C) short-axis view, LVH localized in the transition between the anterior wall and the anterior septum (18 mm), undetected by echocardiography. (D) Three-chamber view, systole. Courtesy: Ferreira A, MD and Marques H, MD, Multimodality Cardiac Imaging Department, Hospital da Luz, Lisbon, Portugal.

the bright blood pool and the dark myocardium with clear delineation of the epicardial and endocardial borders.

CMR detects LVH more frequently than echo (6% in one recent series⁵³) and shows that echo underestimates maximal diastolic WT measurements by 20%.^{52–54}

The diastolic WT to volume ratio by CMR (which corresponds to the echo parameter relative WT) has been proposed as an accurate way to differentiate physiological from pathological hypertrophy (lower than 0.15 mm m²/mL in physiological LVH).⁵⁵

The extension of LVH may also be defined with CMR as focal (1–2 hypertrophic segments, present in >10% of HCM patients), intermediate (3–7 segments, seen in >30%), and diffuse LVH (8–16 hypertrophic segments, observed in >50% of patients). In the presence of focal hypertrophy, LV mass is usually not increased.⁴¹

Finally, CMR is also able to identify the RV structures that can be incorrectly included in the echocardiographic measurements of septal thickness.

Cardiac CT

CCT may be used to assess anatomy in the presence of suboptimal echocardiographic images and of contraindications to CMR. (CCT has higher spatial resolution than CMR, but its routine use is limited by radiation exposure.)

Cardiac nuclear imaging

Because of low spatial resolution and radiation, its use is not indicated.

The mitral valve and its apparatus

More than 50% of HCM patients have abnormal mitral leaflets, and more than 25% show abnormalities of the chordae and PMs (Figure 4).

These abnormalities include leaflets elongation with excessive tissue,⁵⁶ dysplasia and prolapse, and chordal elongation, laxity and hypermobility. In some patients, leaflets and chordae length are increased in absolute terms (length exceeding age, sex, and body size matched controls by 2 SDs), as a primary phenotypic expression of HCM; in other patients, leaflets and chordae are normal sized but relatively too large to the small LV cavity and LVOT size, also contributing to obstruction.

PM abnormalities include hypertrophy, bifidity, anterior/apical displacement, and direct insertion into the anterior mitral valve leaflet.

Echocardiography

A systematic assessment of all the components of the mitral valve apparatus is required in HCM.

Systolic anterior motion (SAM) of the mitral valve, an important determinant in LVOTO in HCM, is common but non-specific (alternative causes, with or without LVH, are hypovolaemia, inotropic drugs use, normal or HT individuals with small ventricles, and

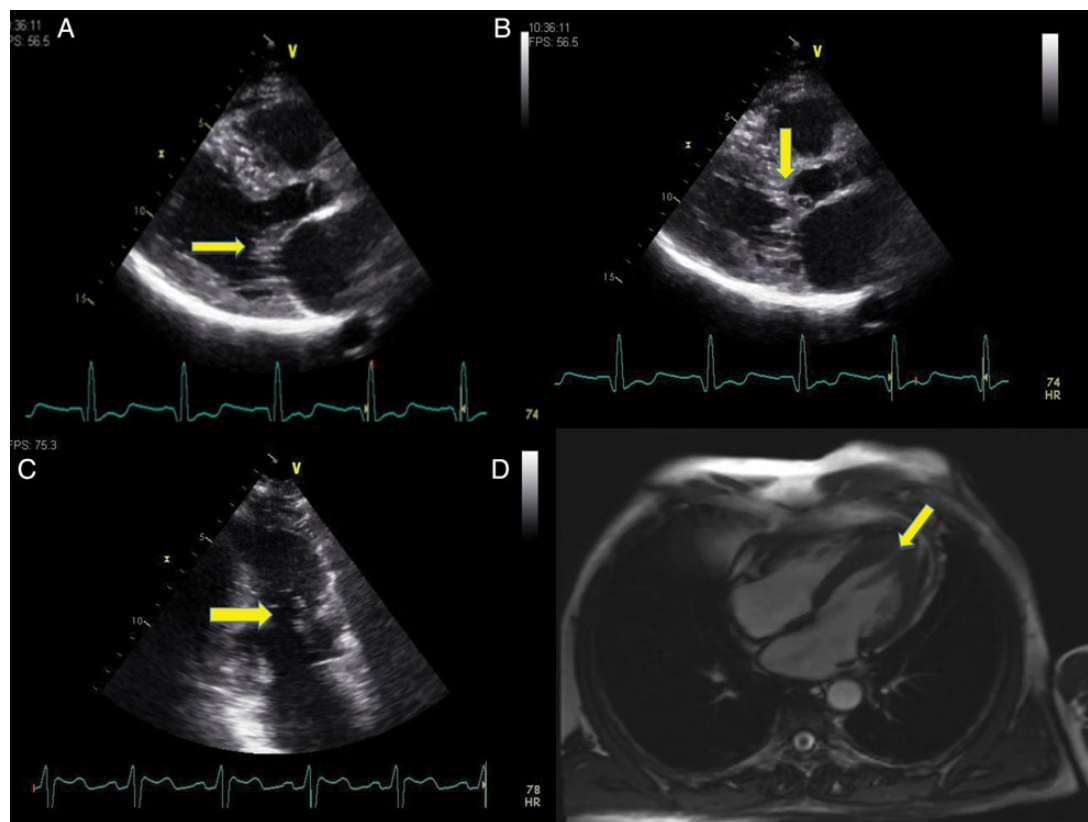

Figure 4 MMI and the mitral valve apparatus. Top: (A and B) long-axis parasternal view—dysplastic mitral valve leaflets. Bottom: (C) 2D echocardiography, apical two/three-chamber view—elongated, dysplastic, hypermobile chordae. (D) Cine CMR (SSFP), four-chamber view, apical insertion of a PM contributing to the intraventricular obstruction.

mitral valve surgical repair³⁶). Its presence and severity is better documented with M-mode (high temporal resolution), being incomplete if it does not touch the IVS, mild if the mitral-septal contact occurs in late systole and for <10% of systole, and severe if it starts at mid-systole, occupying >30% of its duration.⁵⁷

The anterior leaflet elongation⁵⁸ and its increased mobility impair adequate leaflet coaptation, resulting in SAM-related, eccentric posterior and lateral MR (a central or anterior jet often indicates the presence of organic disease).

The quantification of MR should be performed according to the published recommendations⁵⁹ and its dynamic component evaluated using exercise echo (EE).⁶⁰

When 2D and TTE images are insufficient to assess mitral valve morphology and function, 3D echo and transoesophageal echo (TOE) may be considered.

Cardiac magnetic resonance

CMR can image the mitral valve apparatus and quantify MR, and may be determinant in the selection of the invasive gradient reduction therapy procedure.⁶¹

The anatomical information provided by cine CMR can be comparable to or better than that of echo, but imaging slices in CMR are relatively thick, potentially leading to partial volume effects and data are

averaged over several cardiac cycles, so that small structures are not well visualized. CMR protocols in HCM should include the assessment of the mitral valve, with slices positioned perpendicular to the valve plane (through-plane) along with in-plane views of the valve orifice. Velocity-encoded CMR imaging is added for assessment of flow abnormalities. The mitral valve leaflet length by CMR has been shown to be an important determinant of LVOTO.⁵⁶

Cardiac CT

CCT is seldom used in this setting, only when echocardiographic images (including contrast and TOE) are suboptimal and CMR is contraindicated.⁶²

Cardiac nuclear imaging

CNI has no role in this setting in HCM.

Intraventricular obstruction

Obstruction may occur at the LVOT (Figure 5) or at the midventricular level (Figure 6).

LVOTO is defined by the presence of a peak gradient higher than 30 mmHg at rest or after provocative manoeuvres (Valsalva, standing, and exercise).³

LVOTO at rest is present in about one-third of HCM patients and is an independent determinant of adverse prognosis.⁶³ In another

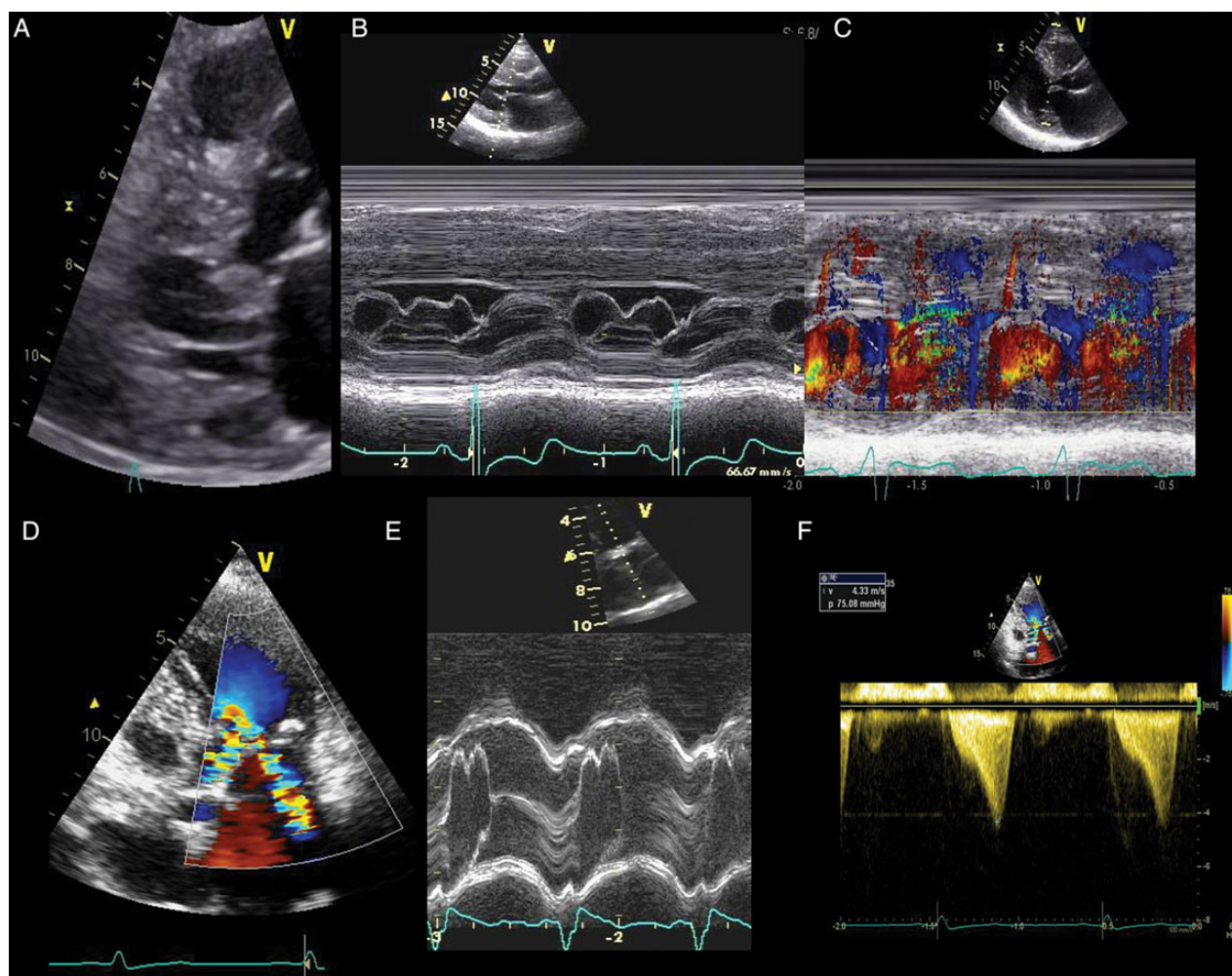

Figure 5 Echocardiographic assessment of left ventricular outflow tract obstruction. (A) 2D-echo parasternal long-axis view with systolic anterior motion of the anterior mitral valve leaflet. (B) Systolic anterior motion (SAM) of the anterior mitral valve leaflet in M-mode. (C) M-mode colour Doppler flow imaging of the localization of the obstruction (colour aliasing in SAM). (D) 2D echocardiography with colour Doppler flow imaging of the localization of the obstruction in the LVOT. Note the SAM-related MR. (E) M-mode partial mid-systolic closure of the aortic valve. (F) CW Doppler recording of the obstruction with a maximal peak gradient of 75 mmHg. Note the “dagger-shaped” envelope with late systolic peak.

one-third of HCM patients, LVOTO is only seen after provocative manoeuvres.⁶⁴ The most widely accepted explanation for LVOTO is the presence of IVS hypertrophy and narrowing of the LVOT with mitral SAM towards the IVS.⁶⁵ According to loading conditions and contractility status, LVOTO shows unpredictable and spontaneous variability,⁶⁶ and even a ‘paradoxical’ gradient reduction with exercise was recently described.⁶⁰

Echocardiography

The echo report should provide the description, mechanism, and the anatomical level of obstruction.

LVOTO usually causes aortic valve mid-systolic partial closure and mitral SAM with septal contact and turbulent colour Doppler flow in the LVOT. The severity of obstruction is quantified with continuous wave (CW) Doppler, from the apical view. The typical morphological appearance of the Doppler envelope in LVOTO is a ‘dagger-shaped’

and late-peaking curve. Care should be taken to avoid contamination with the MR jet, overestimating the obstruction. The assessment should be performed under resting conditions and after provocative manoeuvres (Valsalva manoeuvre, standing, and exercise; *Figure 7*). The use of nitrates and of dobutamine as provocative drugs is not indicated (the use of dobutamine may lead to confounding results because of the induction of non-physiological intraventricular gradients, caused by the pharmacological effects of this drug and not by the disease itself).⁶⁷

Exercise echocardiography (EE) using treadmill exercise is an important technique in the detection of inducible obstruction in HCM.^{64,68} The assessment should be taken during exercise and at the beginning of the recovery period, when preload decreases, increasing LVOTO⁶⁹ (*Figure 8*). EE is feasible, safe, and physiological (mimicking real-life load conditions), allowing the clinical integration of obstruction, exercise . . . exercise tolerance, symptoms, blood pressure, and arrhythmias, and may provide incremental information

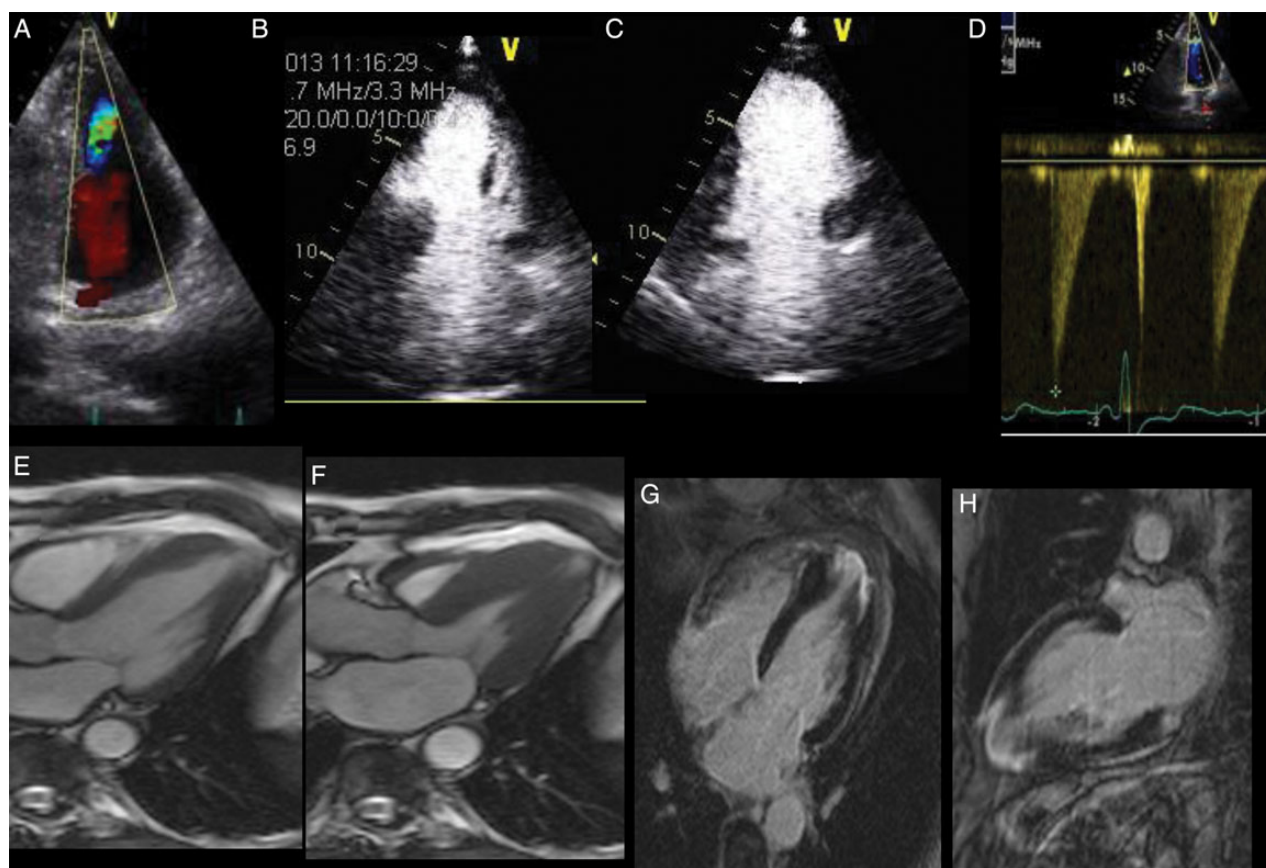

Figure 6 MMI—midventricular obstruction with a small apical aneurysm. (A) 2D TTE, apical view—paradoxical colour aliasing in the apex. (B and C) Contrast echocardiography showing an 'hourglass' chamber. Courtesy: Dr A. Hagendorff, Leipzig, Germany. (D) CW Doppler—paradoxical apical-basal diastolic gradient, peak 24 mmHg. (E) Cine CMR-SSFP, diastole, four-chamber view. (F) Cine CMR-SSFP, systole, four-chamber view. (G) CMR-LGE in the apical aneurysm, four-chamber view. (H) CMR-LGE in the apical aneurysm, two-chamber view. Courtesy: Ferreira A, MD, Marques H, MD and Gonçalves P, MD, PhD, Hospital da Luz, Lisbon, Portugal.

over other provocative manoeuvres in such an unpredictable and heterogeneous disease.

EE should be performed in symptomatic patients if bedside manoeuvres fail to induce LVOTO higher or equal to 50 mmHg; in asymptomatic patients, it may be considered when the presence of an LVOT gradient is relevant to lifestyle advice and decisions on medical treatment.¹⁹

Additionally, EE provokable gradients can be useful in clinical practice to support the diagnosis of HCM in individuals with familial history of HCM and doubtful/borderline but non-diagnostic TTE. Midventricular obstruction is due to midventricular hypertrophy or anomalous PM insertion. The LV chamber is typically 'hourglass shaped' and apical aneurysms are common. Colour Doppler often shows aliasing in the sequestered apical area and a paradoxical apex to base diastolic gradient. Contrast echo may also be important in these patients.

Cardiac magnetic resonance

CMR allows for a precise depiction of the morphology of the LV, LVOT, and mitral valve, and thus of the location and cause of obstruction. Complex interactions between LV shape and LVOTO can be

identified with cine CMR. In addition, phase-contrast velocity-encoded CMR allows visualization and quantification of flow. In the LVOTO, the turbulence can be readily depicted with velocity-encoded CMR in imaging planes aligned with the LVOT. Accurate quantification requires acquisition of additional imaging planes perpendicular to the maximal velocity jet. CMR during physical exercise is feasible, but rarely performed.

Cardiac CT

Since CCT is a cross-sectional technique, all cardiac structures may theoretically be studied, as well as hypertrophy, the mitral apparatus, and obstruction may be reliably assessed and quantified.^{70–73}

However, these additional pieces of information must be only considered as 'add-ons', when performing CCT with different indications [to assess coronary artery disease (CAD)] or when echocardiographic images are suboptimal and CMR is contraindicated.

Cardiac nuclear imaging

The use of CNI is limited to the detection of a hyperdynamic LV with cavity obliteration in gated blood pool radionuclide angiography (RA).

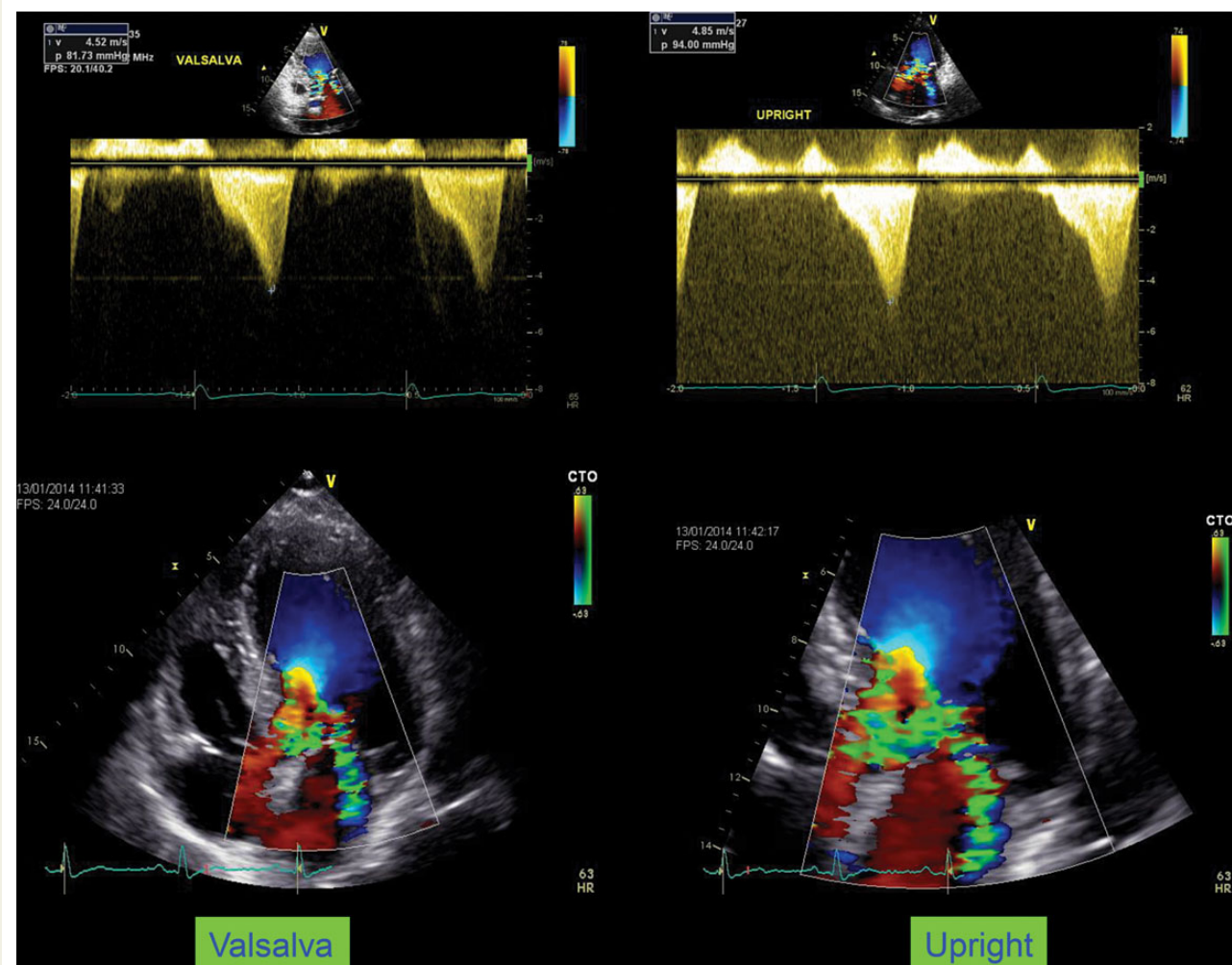

Figure 7 Provocative manoeuvres in an 18-year-old male with non-obstructive HCM at rest (LVOT peak gradient in the left lateral decubitus 21 mmHg, mild MR). Left—Valsalva manoeuvre; top: CWD, LVOT peak gradient 81 mmHg; bottom: 2D colour Doppler flow aliasing in the LVOT and SAM-related eccentric MR, at least moderate. Right: standing in the upright position; top: CWD, LVOT peak gradient 94 mmHg; bottom: 2D colour Doppler, turbulence in the LVOT and SAM-related eccentric MR, moderate to severe.

Tissue characterization

CMR is the most important technique in tissue characterization, though echo and CNl may also provide indirect information.^{74–76}

Cardiac magnetic resonance

The method of LGE CMR is based on the principle that tissues with an expanded extracellular space provide a larger distribution volume for the conventional CMR contrast agents, which are extravascular and extracellular. After administration, these agents are distributed in the extracellular myocardial space before being gradually cleared. Several minutes later (5–20 min, depending on the contrast agent dose, metabolism, and other factors), differences between tissue with normal and expanded extracellular volumes are largest and LGE acquisition is performed. Because CMR contrast agents have T_1 shortening properties, imaging uses a strongly T_1 -sensitive pulse sequence. Current LGE methods provide a very high spatial

resolution (in plane 1 mm or less) and provide a very high contrast to noise ratio, allowing to delineate small amounts of myocardial fibrosis.

In HCM patients, fibrosis is progressive⁷⁷ and frequent (found in about two-thirds of patients).^{35,39,40} Two major distribution patterns of LGE are seen:⁷⁸ intramural LGE, within the hypertrophied segments, thought to correspond to replacement fibrosis; and RV insertion points LGE,¹⁵ thought to correspond to interstitial fibrosis and/or myocyte disarray (Figure 9). However, the histological basis of LGE in HCM has been difficult to assess because of the lack of a spontaneous HCM animal model.⁷⁹

Moreover, the pathophysiological consequences of the different types of fibrosis and its prognostic role are also debated:^{17,18,76,80–82} myocardial fibrosis is associated with a strong and independent adverse outcome in HCM patients^{17,39,40,83} and in one early study,³⁹ LGE was the strongest predictor of cardiac mortality and SCD. However, to be incorporated into routine clinical and

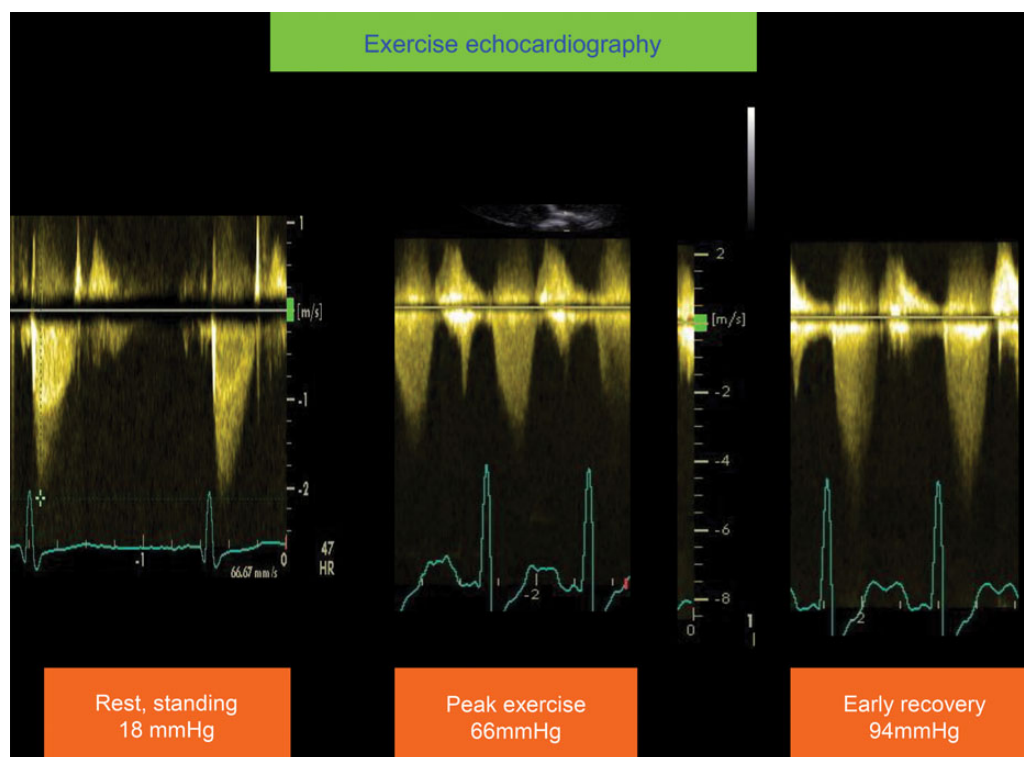

Figure 8 Treadmill EE in a patient with non-obstructive HCM at rest but with provokable obstruction. LVOT gradient (in mmHg): left—rest, standing: 18; center—peak exercise: 66; right—initial recovery: 94.

prognostic evaluation, quantification of CMR-LGE is needed. In a recent study,⁸⁴ a linear relation was found between the amount of LGE (in terms of percentage of myocardial mass) and SCD risk, even after adjustment for LV ejection fraction (LVEF) and additionally, a continuous relation was found between the percentage of LGE and the future development of systolic dysfunction.⁸⁴ However, these results were not confirmed in a concomitant work from a different group:⁸⁵ though the amount of fibrosis was, in this study, a strong univariable predictor of SCD, this effect was not maintained after adjusting it for LVEF. Remarkably, both studies agree that it is the total amount of LGE, not its pattern or location that have impact in outcomes.

Though LGE-CMR has been considered the gold standard for non-invasive assessment of fibrosis, its usefulness is still under research because it underestimates fibrosis (specially the diffuse interstitial type⁸⁶) and only performs an indirect assessment of fibrosis.

New promising methods include T_1 mapping, an emerging tool that allows direct signal quantification on a standardized scale for each myocardial voxel, overcoming some of the limitations of LGE, permitting an estimate of the extracellular volume fraction, accurately detecting interstitial fibrosis underestimated by LGE-CMR (Figure 10). Evidence for T_1 mapping in HCM is currently limited and a field of intensive research.^{87,88}

Finally, techniques to image disarray, like CMR diffusion tensor imaging (or ultrasound-based shear-wave imaging), are not yet ready for clinical use.⁸⁹

Cardiac CT

CCT may be rarely used for the evaluation of fibrosis (only if CMR is contraindicated). In this setting, a second delayed scan is needed to evaluate a potential late enhancement in fibrotic areas. The principle is comparable to CMR, as the iodinated contrast agent of CCT accumulates in areas without regular structure of the myocytes, for example in fibrosis, leading to higher density levels.⁹⁰

The additional radiation of this second scan limits its clinical applicability, in particular in follow-up studies (Table 6).

The assessment of cardiac function

The assessment of ventricular function by MMI is essential in patients with HCM.

LV systolic function

Echocardiography

The echo Doppler evaluation of LV systolic function in HCM patients (fractional shortening (FS), LV ejection fraction (EF), and stroke volume) has traditionally been assessed by M-mode, 2D, and pulsed wave Doppler (PWD), using volumetric and flow methods (Figure 11).

The limitations of LVEF are well known when LVH is present.⁹¹ EF, mostly reflecting radial wall thickening, is often preserved in HCM, compensating the reduced longitudinal function seen in this disease. Moreover, the normal/supernormal global EF of HCM

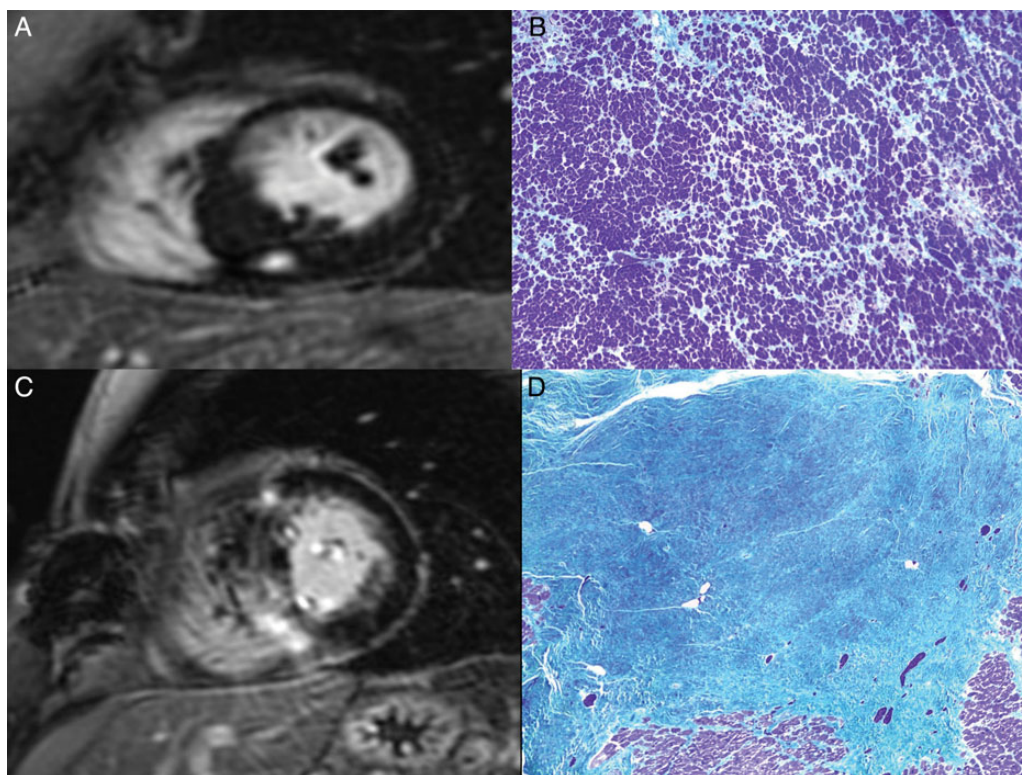

Figure 9 Major distribution patterns of LGE in HCM and its histological correlation. (A) RV insertion points LGE, thought to correspond to interstitial fibrosis in histology. (B) Interstitial fibrosis (increased synthesis of collagen and extracellular matrix components, without evidence of myocyte loss) Masson's trichrome, $\times 40$. (C) Intramural LGE, within the LVH segments, thought to correspond to replacement fibrosis in histology. (D) Replacement fibrosis (increased interstitial collagen with evidence of myocyte loss). Masson's trichrome $\times 40$. (B,D) Courtesy: Homem Gouveia R, MD, PhD, Portugal. (A,C) Courtesy: Ferreira A, MD and Marques H, MD, Hospital da Luz, Lisbon, Portugal.

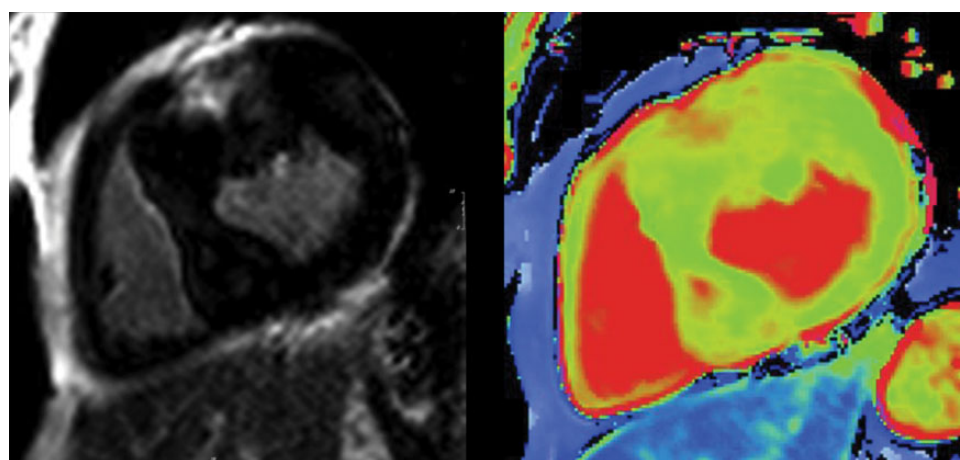

Figure 10 LGE and native T_1 map in a patient with HCM. The LGE image (left) shows enhancement in the anterior wall that is also seen on the T_1 map. The T_1 map (right) shows an additional high signal in the inferior septum. Images courtesy of Dr Rina Ariga, Prof. Stefan Neubauer, University of Oxford Centre for Clinical Magnetic Resonance Research.

Table 6 EACVI expert consensus key points on MMI assessment of anatomy in HCM

- 1. TTE is the first-line technique for the assessment of anatomy in patients with HCM.
- 2. The presence, distribution, and severity of LVH should be documented in all HCM patients using a common standardized protocol for all imaging modalities. Measurements of LV wall thickness should be performed at end diastole and are more accurate in short-axis views.
- 3. The systematic assessment of intraventricular obstruction (at rest and with bedside manoeuvres—Valsalva and standing) and of all the components of the mitral valve apparatus is mandatory.
- 4. Exercise echo should be performed in symptomatic patients if bedside manoeuvres fail to induce LVOTO ≥ 50 mmHg; in asymptomatic patients, it may be considered when the presence of a LVOT gradient is relevant to lifestyle advice and decisions on medical treatment.
- 5. CMR with LGE assessment should be performed to provide tissue characterization (presence, location, type, and extension of fibrosis) and to accurately document anatomy (WT, mitral valve apparatus, and mechanism of obstruction and MR when these are not conclusively defined on echocardiography).

patients may also result from pseudo-normalization of systolic volumetric indexes. Indexed stroke volume is often reduced in HCM due to the small LV cavity typical of this disease.

Doppler myocardial imaging (DMI) and 2D-speckle tracking echocardiography (2D-STE) overcome some of these pitfalls. The assessment of systolic function in HCM is possible and reproducible with DMI, if standardization and adequate acquisition planes are performed.⁹² By the use of DMI, HCM patients show low annular and regional LV systolic velocities in both hypertrophic and non-hypertrophic segments and increased systolic asynchrony.^{93–97} Moreover, a systolic (*s'*) velocity of <4 cm/s at the lateral mitral annulus was shown to be an independent predictor of worse prognosis and a marker of occult severe LV systolic dysfunction and disease progression.^{95,96} Another study associated systolic asynchrony (intraventricular delay between six basal segments longer than 45 ms) with an increased risk of ventricular arrhythmias and SCD.⁹⁷

Colour DMI-derived strain and strain rate have also been used,^{98–100} but this Doppler method is limited by angle dependence and low reproducibility. Moreover, these measures of regional deformation are affected by translational global heart motion and by tethering from adjacent segments.

2D-STE provides a direct measure of myocardial strain, independently of the insonation angle, assessing circumferential, radial, and longitudinal functions, as well as rotational/twist mechanics.^{101–104}

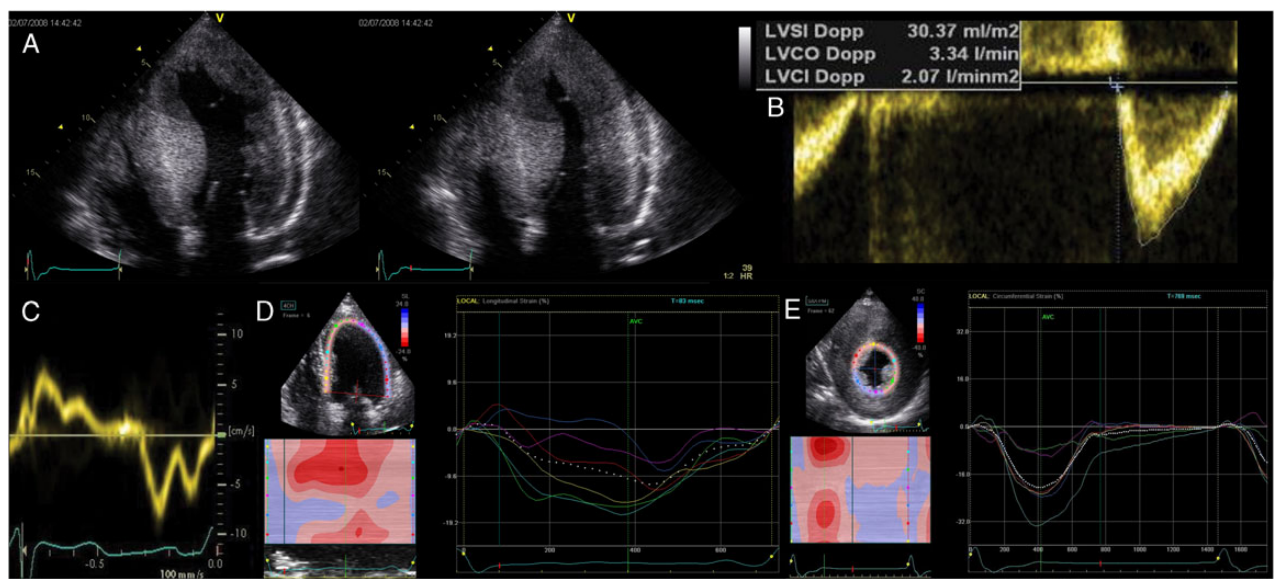

Figure 11 Typical echocardiographic systolic function findings in a patient with HCM. (A) Supernormal ejection fraction (72%). Apical four-chamber view: end-diastole (left) and end systole (right). (B) The patient has low indexed stroke volume (30 mL/m²). (C) PW-DMI of the IVS: low systolic (*s*) myocardial velocity (7 cm/s). (D) 2D-STE—longitudinal strain. Reduced LV longitudinal function (Global longitudinal strain = -9%). (E) 2D-STE—circumferential strain. The average LV systolic circumferential strain is only slightly reduced (-19.5%), whereas some segments have clearly reduced function. PW-DMI, pulsed wave Doppler myocardial imaging.

As early signs of LV systolic dysfunction, HCM patients show a decrease in regional and global longitudinal strain (LS), before the impairment of LVEF. Additionally, a decreased septal and regional LS (higher than -10%) has been related to susceptibility for ventricular arrhythmias in HCM.¹⁰⁵

Other studies have correlated the occurrence and magnitude of strain to the presence and extent of fibrosis,^{76,106,107} suggesting that 2D-STE may be more accurate than CMR in its detection.⁸³ However, the role of 2D-STE in the detection of total and specific types of fibrosis, as well as its prognostic implications, needs further clarification⁷⁶ in larger sample sizes of HCM patients.

Global and regional circumferential strain, dependent on mid-wall fibres, may be reduced in HCM, reflecting mid-wall disease involvement. However, circumferential strain analysis has yielded inconsistent results in HCM, because it may be either decreased (as a consequence of mid-wall circumferential fibres involvement) or increased (as a compensatory mechanism for early longitudinal impairment). Rotational mechanics is also abnormal in HCM. Though the extent and amplitude of rotation and twisting is usually normal, its direction is sometimes abnormal and LV twist time is often prolonged.¹⁰⁸ However, because of their suboptimal feasibility, LV rotation and twist mechanics are not yet ready to be used in clinical practice.

3D echo provides potential further insights on LV function in HCM, showing good correlations with CMR.⁵¹ 3D-STE is also a promising tool, but not yet shown to be useful in HCM.

Cardiac magnetic resonance

CMR provides a reproducible and reliable quantification of LVEF in HCM and may help in the assessment of LV function, whenever image quality is suboptimal with echo or in the presence of atypical variants.⁵³

It might also be useful in the assessment of regional function, using myocardial tagging, but this technique has not yet found wide clinical application.^{109,110}

As stated above, the presence . . . presence and extent of fibrosis has been related to progressive LV dilatation and LV systolic dysfunction in HCM,¹⁸ and the prediction of evolution to LV systolic dysfunction seems to depend on the extension of LGE in terms of percentage ($>10\%$) of LV mass.

Cardiac CT

CCT may provide an accurate assessment of LV volumes and EF, but data on its application in HCM are lacking and its use is limited by radiation.

Cardiac nuclear imaging

Though LVEF assessed by RA was shown to be accurate and reproducible in HCM,¹¹¹ its routine application for the sole purpose of EF assessment is nowadays not needed, given the accuracy and availability of echo and CMR.

LV diastolic function

HCM is classically defined as a 'diastolic disease' and the hallmark of diastolic HF.^{112–115}

Echocardiography

TTE is the technique of choice for assessing LV diastolic function in HCM. However, this evaluation is difficult and complex,^{116–119} reflecting the multifactorial nature of LV diastolic dysfunction in this condition.

No single non-invasive echo Doppler parameter has been validated to be completely accurate in the assessment of LV filling pressures (LV-FP) in HCM. Remarkably, the transmitral inflow profile shows weak correlations with invasive measurements and should not be used alone to quantify LV-FP in HCM.^{116,117} However, the difference between the duration of atrial reverse wave of the pulmonary venous flow Ar and the duration of transmitral A wave ($Ar-A \geq 30$ ms) seems to be associated with elevated LV-FP in HCM.¹¹⁹

Moreover, two other parameters—LA dilation and PHT—can indirectly reflect increased LV-FP in HCM.¹¹⁹ 2D echo LA volume indexed to body surface area (LAVI, mL/m^2 , in the four-chamber view) is a simple and mandatory parameter³¹ to assess diastolic function in HCM patients. It provides long-term information of the chronically elevated LV-FP, particularly in the absence of significant MR and AF. Moreover, LAVI predicts exercise capacity in non-obstructive HCM and when $\geq 34 \text{ mL}/\text{m}^2$ it is associated with increased LV-FP, HF, AF, and increased mortality in HCM.^{31,120,121}

With the systematic use of LAVI, the classical flow and volumetric methods of assessment of LA function^{122–124} have lost clinical importance. However, strain analysis of the LA is gaining popularity. 2D-STE shows that LS of the LA is reduced in all three atrial phases.¹²² The most studied parameter is the LA peak strain during the reservoir phase (corresponding to LV systole).¹²² In another 2D-STE study,¹²⁵ LA dysfunction represented the main correlate of HF symptoms in HCM.

LV early diastolic function is abnormal in HCM, and several DMI studies have shown^{126,127} reduced early diastolic myocardial velocity (e'), in segments with and without hypertrophy. Septal e' was also found to be an independent predictor of ventricular arrhythmias and death in children with HCM.⁹⁵

The role of pulsed DMI in the assessment of LV-FP in HCM is controversial, as the correlations between the E/e' ratio and LV-FP found in one study¹¹⁷ were not confirmed.¹¹⁸ Despite these findings, the E/e' ratio has been correlated with exercise tolerance in HCM.^{50,95}

In accordance with the EAE/ASE recommendations,¹¹⁹ we suggest a comprehensive and integrated four criteria approach to assess high LV-FP in HCM: $E/e' \geq 10$,¹¹⁷ $Ar-A \geq 30$ ms, LAVI $\geq 34 \text{ mL}/\text{m}^2$, and systolic pulmonary artery pressure (PAPs) $> 35 \text{ mmHg}$ (Figure 12).

The role of 2D-STE on the assessment of diastole is promising, and preliminary studies with small sample sizes have shown a delayed and prolonged LV untwist, extending beyond the initial 25% of diastole¹⁰⁸ and low apical reverse rotation.¹²⁸ However, the feasibility of 2D STE-derived twist and untwist is in general poor. The assessment of diastolic LS is also promising in HCM.

Cardiac magnetic resonance

CMR allows the assessment of mitral inflow/pulmonary vein profiles and annular velocities. However, the value of these measurements

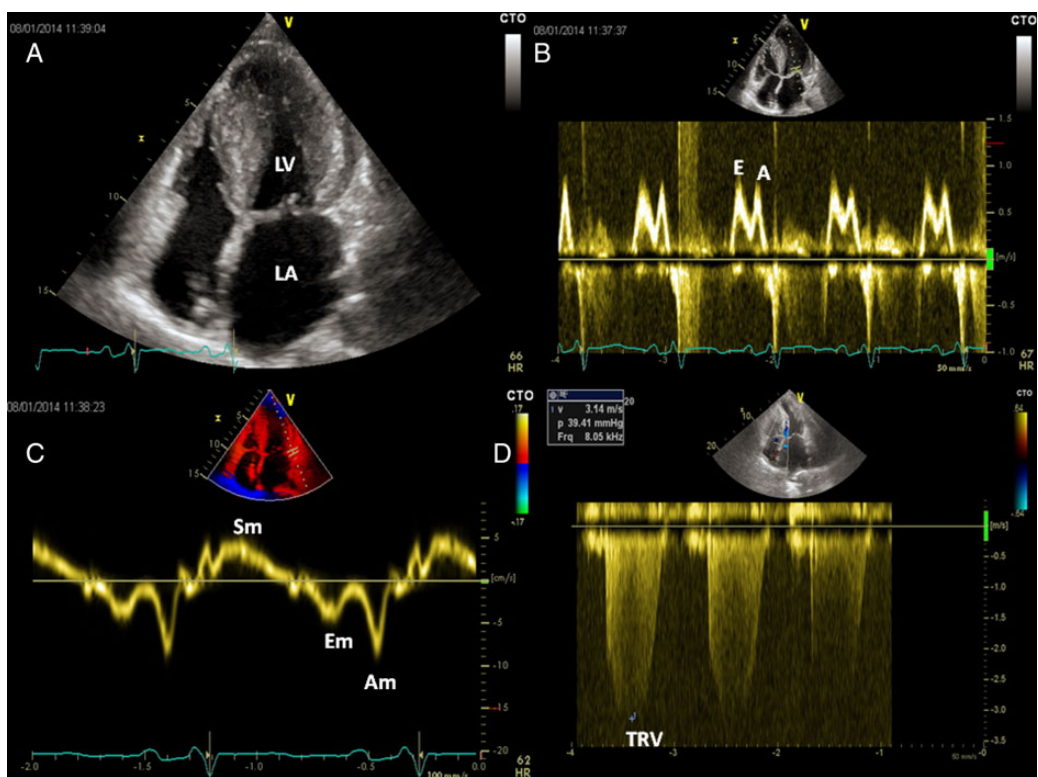

Figure 12 Typical echocardiographic DF findings in a young male 31-year-old patient with HCM. (A) Two-dimensional apical four-chamber view: severe LV hypertrophy and LA dilatation, with an increased LA volume index ($> 34 \text{ mL/m}^2$). (B) Transmitral Doppler flow pattern. (C) Pulsed DMI of the lateral annulus: reduced Em wave, with inverted Em/Am ratio; $E/e' > > 10$. (D) Tricuspid regurgitation velocity (TRV), with evidence of increased estimated systolic pulmonary pressures (Courtesy of Dr Pacileo G. et al.). LV, left ventricle; E, transmitral early filling wave; A, transmitral atrial contraction wave; Sm, peak systolic velocity; Em, early diastolic wave; Am, late diastolic wave.

has not been validated in HCM. Posterior wall (PW) velocity using phase-contrast CMR shows that HCM patients have increased aortic stiffness (higher in patients with LGE) that correlates adversely with exercise capacity, independently of LV morphology, diastolic function and LVOT obstruction.^{127,129,130}

Cardiac CT

There are no convincing data on the usefulness of CCT in this setting in HCM and it is rare to need CCT with this aim.

Cardiac nuclear imaging

Due to the wide availability of echo, RA is not any longer used to assess diastolic function. However, time-honoured studies showed that RA could assess diastolic filling in patients with HCM. Peak filling rate (PFR) and the time to PFR were the most commonly measured parameters. Using RA, improvement in diastolic function has been shown with verapamil.¹³¹ Gated single photon-emission computed tomography (SPECT) myocardial perfusion imaging was also used to assess LV diastolic function¹¹¹ (Table 7).

Table 7 EACVI expert consensus key points on MMI assessment of myocardial function in HCM

1. Echocardiography is the first-line technique to assess systolic and diastolic function in HCM.
2. The assessment of systolic function should include conventional data (EF, FS, and indexed stroke volume) and recent parameters (longitudinal LV function with DMI and 2D-STE). The 2D-STE assessment of LV systolic radial and circumferential function as well as rotational and twist mechanics are currently not recommended as clinical but as research tools.
3. Diastolic parameters should include lateral E/e' , Ar-A, LAVI and PAP. Isolated transmitral inflow patterns and grades should not be used to quantify LV FPs. The 2D-STE assessment of diastolic function (LV and LA) is still a research tool.
4. CMR with LGE assessment is recommended in HCM in this setting as the presence and extent of replacement fibrosis has been related to progressive LV dilatation and systolic dysfunction in HCM.
5. Nuclear imaging methods and cardiac CT have limited indications in the assessment of systolic and diastolic function in this disease.

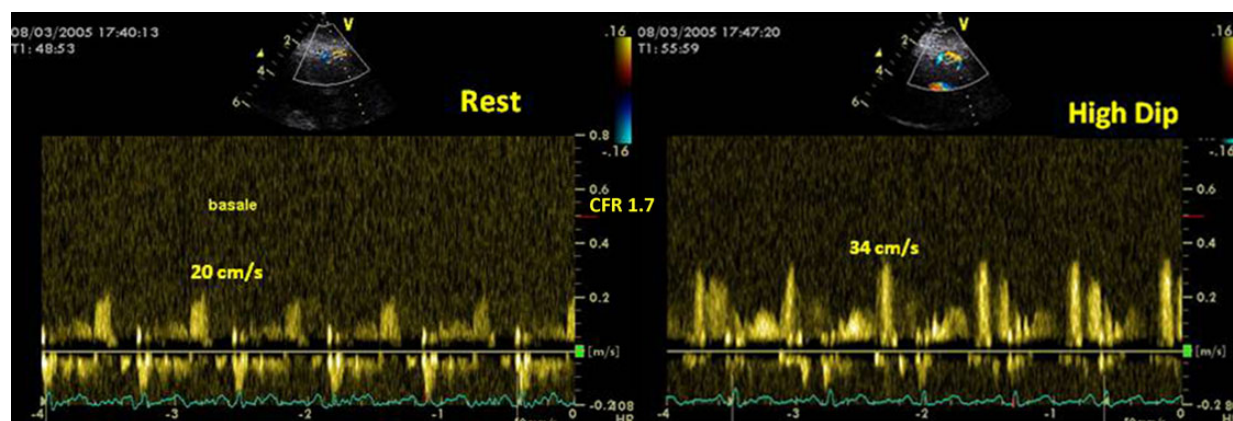

Figure 13 Functional imaging of ischaemia: dipyridamole stress echo in a HCM patient without epicardial CAD. Left—PWD flow of the medial LAD at rest. Right—PWD flow of the same artery and segment during high-dosage dipyridamole. The increase in velocity from rest to stress is 1.7 (reference range >2): low CFR due to microvascular dysfunction, associated with worse outcome.

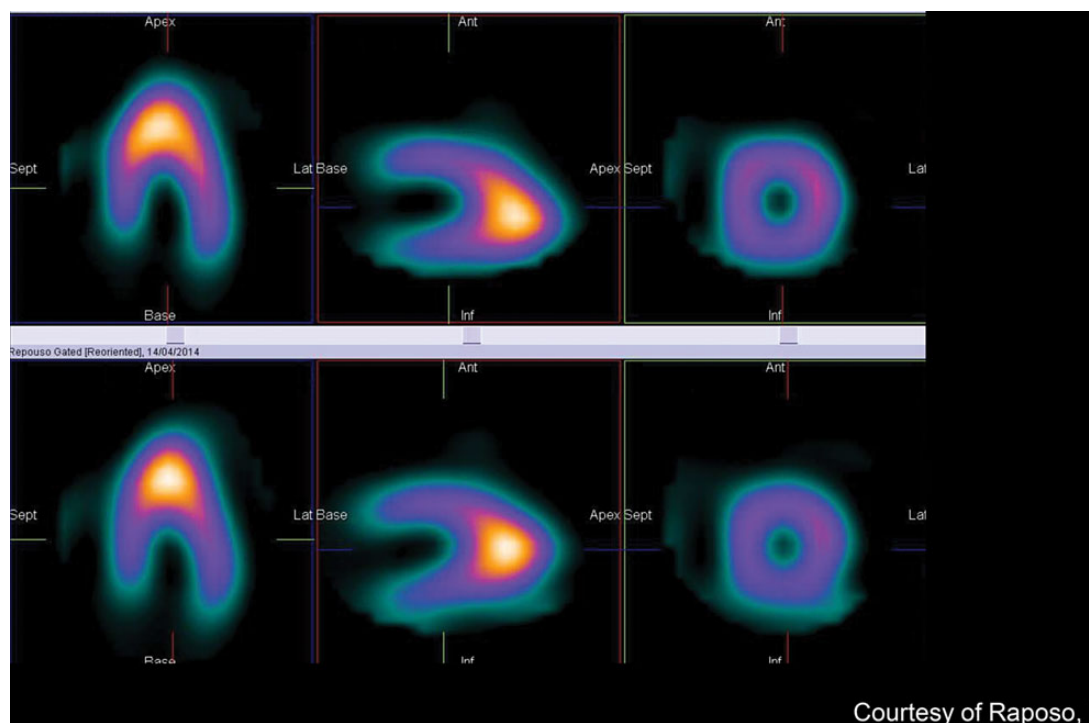

Figure 14 Functional imaging of ischaemia with CNI: SPECT (Tc-99m-Sestamibi) in a 34-year-old male patient with HCM with history of chest pain in the absence of epicardial CAD). Stress (upper row) and rest (lower row). The figure apparently shows a fixed, non-reversible defect (scar) in the basal segments of the LV, with a non-coronary artery distribution. The apical perfusion is normal. However, this pattern may be a false perfusion defect due to increased hypertrophic midventricular and apical uptake of the radiotracer. Courtesy: Raposo L, MD, Hospital da Luz, Lisbon, Portugal.

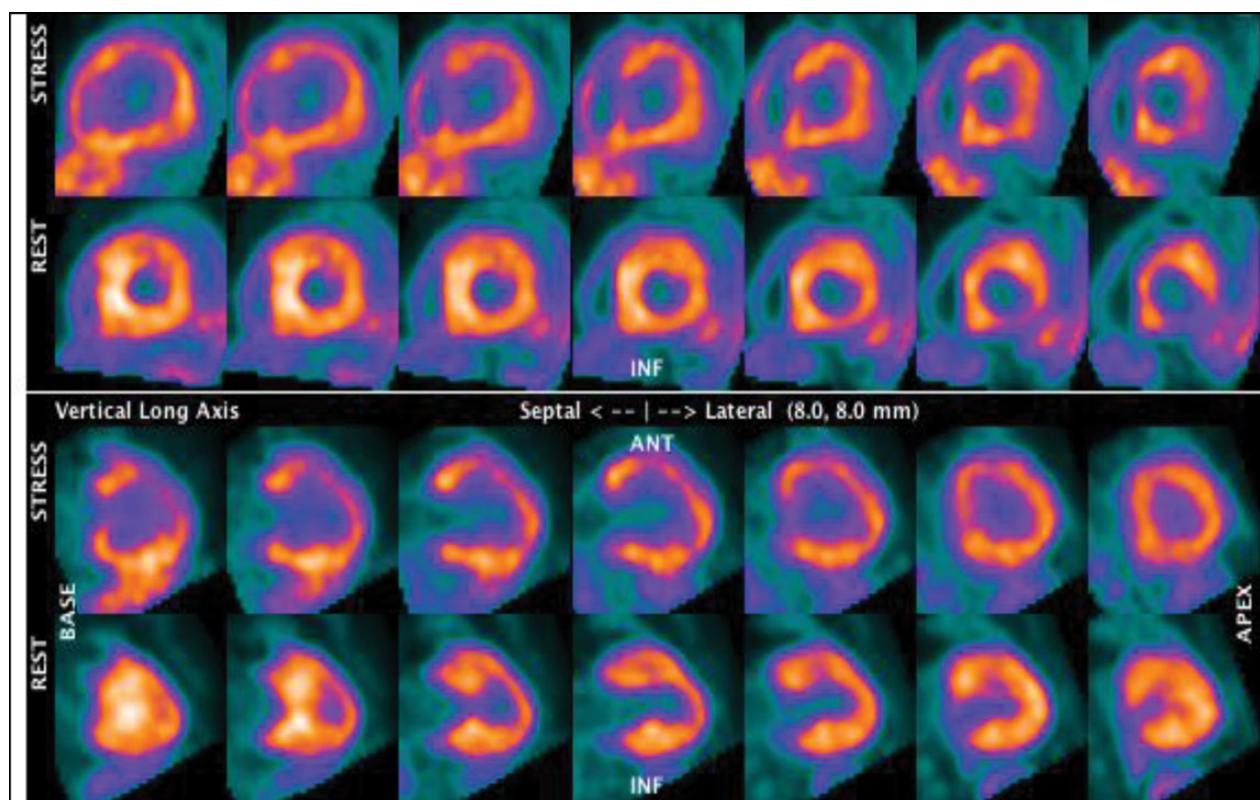

Figure 15 Functional imaging of ischaemia with nuclear imaging techniques: PET. Stress dipyridamole (upper row) and rest (lower row) $^{13}\text{NH}_3$ perfusion PET images in a 14-year-old girl with HCM IVS 29 mm. Stress: LV dilation and subendocardial hypoperfusion (IVS and antero-lateral wall). Rest: increased IVS $^{13}\text{NH}_3$ uptake is seen, indicative of IVS hypertrophy. Courtesy of Prof. Roberto Sciagrà, University of Florence, Italy and of I. Olivetto, Florence, Italy.

The detection of myocardial ischaemia and the assessment of myocardial metabolism and beta-adrenergic receptors

Myocardial ischaemia in the absence of epicardial CAD is common in HCM¹³² and may be responsible for symptoms and complications of this disease.^{132–134} As stated above, the pathophysiological cascade of microvascular ischaemia causing myocyte necrosis, followed by replacement fibrosis and LV remodelling with systolic dysfunction, is rational and conceptually attractive, explaining the natural history of some HCM patients.

Thus, ischaemia assessment in HCM adds an incremental value to the clarification of symptoms, to risk stratification and definition of prognosis.²¹ However, its routine assessment is often neglected and remains controversial.

Myocardial ischaemia: functional imaging

Echocardiography

Decreased coronary flow reserve (CFR), related to coronary microvascular dysfunction,¹³⁵ is a major mechanism for ischaemia in HCM.¹³⁶

CFR, assessed by TTE using PWD sampling of the left anterior descending artery (LAD), is often decreased in HCM patients with or without symptoms,¹³⁷ and an abnormal CFR (CFR <2) is a strong and independent predictor of unfavourable outcome¹³⁷ (Figure 13).

Additionally, the concomitant presence of epicardial CAD may contribute to ischaemia.¹³⁸ Stress echo¹³⁹ with dual echo imaging (regional wall motion analysis and induced CFR on the LAD using high-dosage dipyridamole, 0.84 mg/kg iv in 6 min) or adenosine is useful in the distinction between epicardial CAD and microvascular ischaemia. Patients with epicardial CAD show reduced CFR and inducible wall motion abnormalities, whereas patients with isolated coronary microcirculatory damage show reduced CFR without wall motion abnormalities.¹³⁹

The role of EE in the assessment of wall motion abnormalities in HCM patients is controversial, but in one study¹⁴⁰ it was predictive of adverse outcomes.

Cardiac magnetic resonance

Pharmacological stress CMR (with vasodilators) confirms, with excellent spatial resolution, that HCM patients have blunted myocardial blood flow in hypertrophied and non-hypertrophied segments, greater in the subendocardium.³⁵ CMR also provides insights between the pathophysiology of ischaemia by matching areas of abnormal perfusion with morphological abnormalities such as LVH

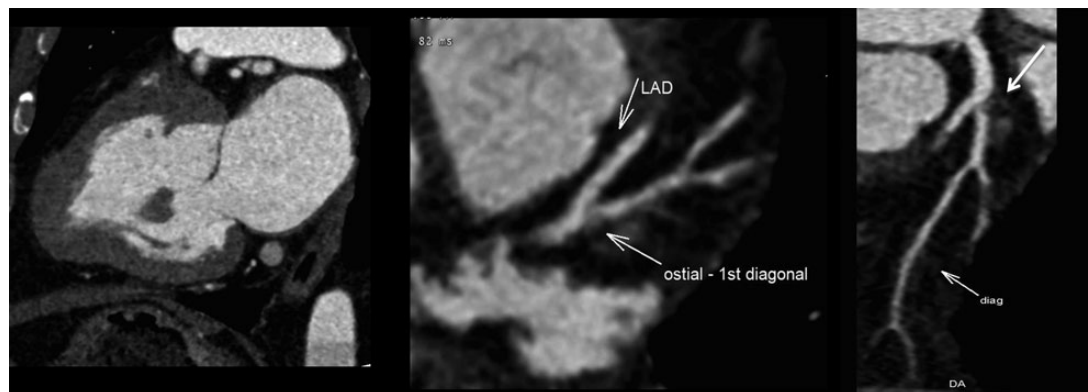

Figure 16 Non-invasive coronary angiography (CCT). Anatomical imaging of epicardial CAD in a 52-year-old patient with HCM and chest pain. Left—apical HCM. Centre and right—moderate-to-severe stenosis of the first diagonal branch of the LAD (arrows).

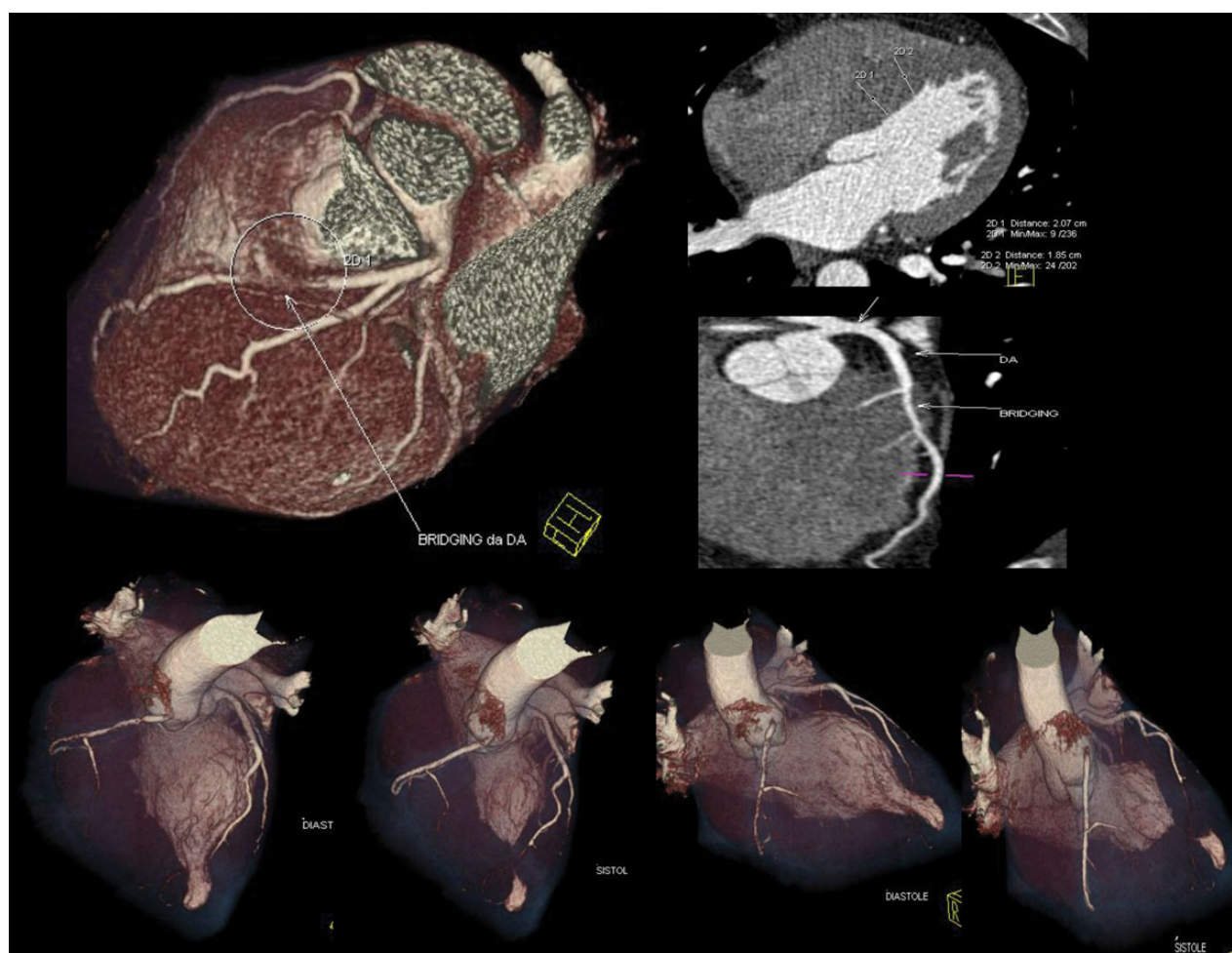

Figure 17 Non-invasive coronary angiography (CCT). Anatomical imaging of the epicardial coronary arteries in a patient with HCM and chest pain. Top row—Myocardial bridging of the medial segment of the LAD. Lower row—volumetric reconstructions of the same individual, in systole and in diastole. Courtesy of Gonçalves P, MD, PhD, Hospital da Luz, Lisbon, Portugal.

Table 8 EACVI expert consensus key points on MMI assessment of myocardial ischaemia in HCM

1. The assessment of myocardial ischaemia is an important but often forgotten topic in HCM and its assessment remains controversial. In patients with chest pain of uncertain aetiology, and for determination of prognosis, myocardial ischemia may be investigated with functional and/or anatomical imaging tests.
2. For functional imaging of ischaemia, PET or CMR myocardial perfusion imaging under vasodilators stress may be used. Alternatively, stress echocardiography CFR assessment of the LAD with concomitant wall motion analysis provides diagnostic and prognostic information and may allow the distinction between obstructive epicardial CAD and microvascular ischaemia.
3. Cardiac CT plays a role in the anatomical assessment of the epicardial coronary arteries in HCM (bridging, epicardial CAD, and before ASA)
4. For studying pathophysiological processes related to ischaemia, metabolism, myocardial receptors and innervation, nuclear imaging techniques may be useful, though their routine clinical use is not recommended.

and LGE.¹⁴¹ However, data on the prognostic impact of this features are still missing.

Cardiac CT

At the present time, CCT has no role in the functional assessment of ischaemia in HCM.

Cardiac nuclear imaging

Though SPECT is not a first-line test to assess myocardial ischaemia in HCM, this method is, in some centres, requested to detect ischaemia in this disease.

SPECT myocardial perfusion imaging (using Thallium-201 and Tc-99 m labelled tracers) often shows the presence of reversible and fixed defects (suggesting ischaemia and scar), even in the absence of epicardial CAD.¹⁴² Thus, a positive SPECT study in HCM has a relatively low PPV for epicardial CAD detection and a negative study high NPV for epicardial CAD. The presence of ischaemia and scarring has been associated with worse prognosis (adverse remodelling, overt-systolic dysfunction, syncope arrhythmias, and SCD).¹³³ The relief of obstruction post-myectomy was associated

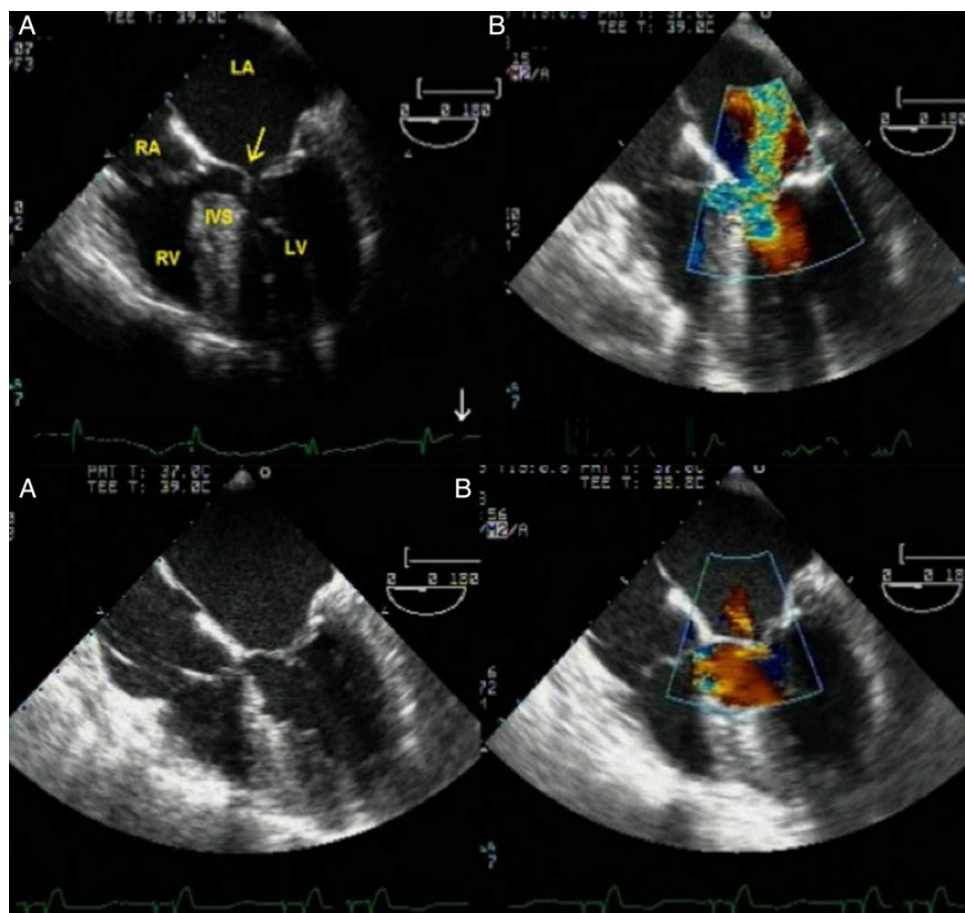

Figure 18 Surgical myectomy monitoring with intraoperative TOE, 0°. Upper row—before surgery: IVS hypertrophy, mitral SAM (arrow) (left), colour aliasing in the site of obstruction (LVOT) and SAM-related MR (right). Lower row—after myectomy and after weaving from cardiopulmonary bypass pump before chest closure: reduction of WT in the basal septum, no mitral SAM (left), no turbulence in the LVOT and minimal residual MR (right). TOE, transoesophageal echocardiography; LA, left atrium; RA, right atrium. Courtesy: Silva F, MD, Hospital da Luz, Lisbon, Portugal.

with improvement or with normalization of perfusion.¹⁴³ However, careful interpretation of the images is needed, because areas with hypertrophy appear much brighter (higher uptake and counts), leading to false-positive diagnosis of ischaemia in non-hypertrophied segments^{2,111,144,145} (Figure 14).

Proton emission tomography (PET) imaging (using N-13 labelled ammonia and O-15 labelled water) has been used to measure absolute myocardial blood flow in patients with HCM. In opposition to SPECT, PET allows the direct quantification (in mL/min/gr) of myocardial blood flow (Figure 15) and is the most reliable non-invasive quantitative method for assessing myocardial ischaemia in HCM.²⁷ Despite PET generalization is still limited by the high cost of cameras and radiotracers, the invaluable information provided by this technique will in the future contribute to spread its use in clinical practice.

Myocardial perfusion PET studies in HCM patients without epicardial CAD have shown that myocardial blood flow may be normal at baseline, but the increase in response to pharmacological vasodilation may be significantly blunted,^{34,35,146,147} with an adverse prognostic impact.^{146,148}

Stress perfusion PET with dipyridamole show selective subendocardial ischaemia that improves with verapamil.³⁵

Anatomical imaging of the coronary arteries

Anatomical imaging of the coronary arteries in HCM is usually performed with invasive coronary angiography, but CCT is used in specialized centres.

Myocardial bridging is an inborn abnormality with an intramural course of an epicardial artery, usually the mid-segments of the LAD.^{149–151} Its precise prevalence in the general population is unknown, varying from 0.5 to 16% on angiography and a recent autopsy study showed that it is very common in HCM (41% of

patients).¹⁵² Since coronary blood flow is derived during diastole, myocardial bridging is often asymptomatic, but because of the systolic 'milking effect' of the coronary artery, angina, acute myocardial infarction, arrhythmias, and SCD have been described. As a usually benign condition, routine screening for myocardial bridging is not appropriate.

Cardiac CT

In the presence of unclear chest pain, CCT is useful to evaluate the presence of epicardial CAD in patients with intermediate probability^{153–156} (Figure 16).

CCT is also accurate in the assessment of bridging^{157,158} (Figure 17), allowing to perform dynamic imaging by reconstructing the vessel diameters in diastole and in systole.¹⁵⁹

Though invasive coronary angiography remains the most indicated technique, another possible indication of CCT in HCM may be the assessment of coronary anatomy, especially if an interventional treatment, e.g. alcohol septal ablation (ASA), is planned.^{2,160}

Cardiac magnetic resonance

Studies on the assessment of the origin and proximal segments of epicardial coronary arteries in HCM are lacking.

Imaging of metabolism, myocardial receptors, and innervation

Though still mostly investigational, CN1 and CMR are powerful research tools in this topics, looking for a clear role in clinical practice.

Echocardiography

Echo has currently no role in the assessment of metabolism in HCM.

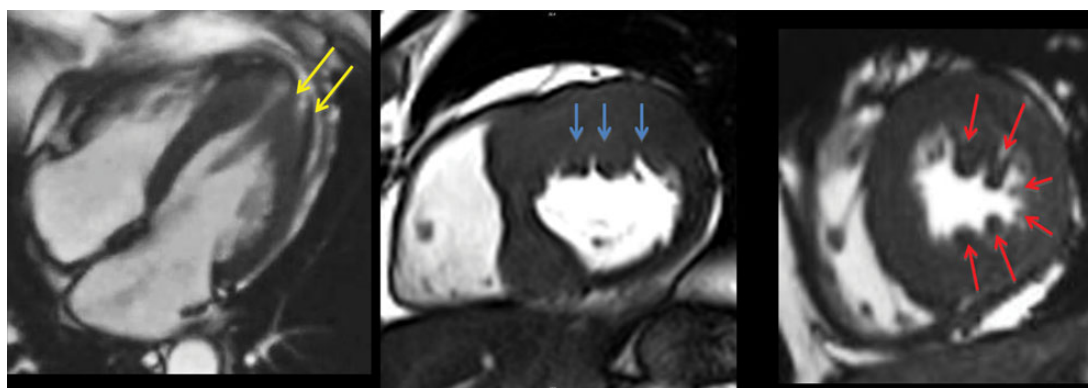

Figure 19 Cine CMR-SSFP four-chamber view—HCM patients with severe obstruction, NYHA class 3 despite maximal medical treatment. The echocardiogram was not completely conclusive on the pathophysiology of obstruction. Left—apical insertion of a PM (yellow arrows) as the cause of obstruction, determinant in the option of gradient reduction therapy (mitral valve apparatus surgical reconstruction and neither myectomy nor ASA). Centre—non-contiguous LVH and anterior displacement of PMs to the anterior wall (blue arrows). Images courtesy of Dr Rina Ariga, Prof. Stefan Neubauer, University of Oxford Centre for Clinical Magnetic Resonance Research. Right—multiple groups of PMs of different location shape and size (red arrows). NYHA, New York Heart Association.

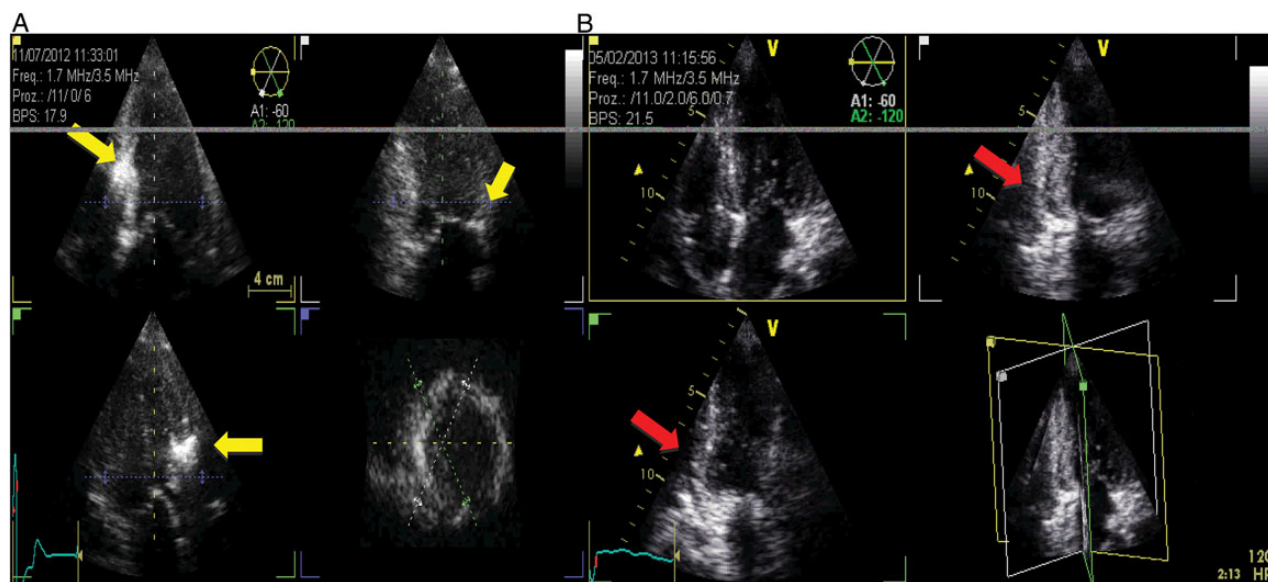

Figure 20 Intracoronary MCE in the selection of patients for ASA. Patient (A) (left)—selective opacification of the basal IVS, close to the contact lesion (yellow arrows), no perfusion of remote segments/walls. This patient underwent ASA. Patient (B) (right)—mild opacification of the basal IVS with opacification of undesired remote segments in the inferior and posterior walls (red arrows). ASA was not performed. Courtesy: Dr A. Hagendorff, Leipzig, Germany. MCE, myocardial contrast echocardiography.

Cardiac magnetic resonance

Some studies have demonstrated impaired myocardial energy metabolism using ^{31}P MR spectroscopy,^{161,162} irrespective of the degree of hypertrophy.¹⁶²

Cardiac CT

CT is not useful in this setting in HCM.

Cardiac nuclear imaging

CNI plays a key role in this topic. SPECT imaging using I-123-beta-methyl-p-iodophenylpentadecanoic acid (BMIPP) can assess fatty acid metabolism and I-123-BMIPP myocardial uptake seems decreased in HCM, especially in the subendocardium of hypertrophic segments.^{163,164}

PET with F-18-fluorodeoxyglucose (FDG) and C-11-acetate, respectively, for glucose and oxidative metabolism assessment has shown impairment in oxidative and glucose metabolism, mainly in the hypertrophic myocardium.¹⁶⁵

PET imaging has also been used to assess autonomic dysfunction in HCM patients, that show normal plasmatic concentrations of catecholamines but increased local catecholamine levels due to impaired neurotransmitter reuptake into the nerve terminals, leading to decreased myocardial β -adrenoceptor density.¹⁶⁶

Myocardial innervation was also found to be abnormal, using I-123-metaiodobenzylguanidine (I-123-MIBG) with SPECT and C-11-hydroxyephedrine with PET.^{167,168}

Further studies are needed to relate changes in metabolism, myocardial receptors and innervation to ischaemia, fibrosis and to the heterogeneous phenotypic expression and prognosis seen among HCM patients (Table 8).

Monitoring of non-invasive and invasive therapeutic procedures

Medical treatment

Imaging plays a major role in the assessment of the effects of medical therapy in HCM patients.

Echocardiography

Echo (at rest and exercise) is widely used in the assessment of efficacy of medical treatment^{169,170} in LVOTO and in the evaluation of the effects of experimental agents on morphology and function, both in animal and clinical studies.¹⁷¹

Cardiac magnetic resonance

CMR may be considered in the case of suboptimal echo data.

Cardiac CT

CCT may be useful in the case of suboptimal echo images or CMR is contraindicated.

Cardiac nuclear imaging

In the past, RA and non-imaging scintillation probe have been used to assess the effects of verapamil on LV systolic and diastolic dysfunction and on exercise tolerance in patients with HCM.^{131,172}

Surgical myectomy and mitral surgery

MMI has an important role in the periprocedural assessment of HCM patients undergoing myectomy, with or without associated mitral surgery.

Table 9 EACVI expert consensus key points on MMI in monitoring non-invasive and invasive treatment procedures in HCM

1. Echocardiography is recommended in all patients undergoing medical and invasive treatment. Intraoperative TOE is mandatory during cardiac surgery and intracoronary MCE is mandatory during ASA.
2. The role of CMR is increasing when gradient reduction therapy is considered (surgical myectomy or ASA), providing detailed anatomical and pathophysiological information on the mechanism of LVOT obstruction and/or of MR, with impact on the choice of procedure (surgery vs. ASA) and on the type of surgery (valve replacement vs. repair of leaflets, chordae, PMs).
3. CT can be used to evaluate the anatomical distribution of the septal arteries before ASA. Moreover, CT is a suitable alternative when echocardiographic images are inadequate and CMR is contraindicated.
4. Routine nuclear imaging for the assessment of therapeutic procedures (non-invasive and invasive) is not recommended in patients with HCM. Nuclear testing may be performed when there are technical limitations, non-availability or contraindications for echocardiography, CMR, or cardiac CT.

Table 10 Echocardiography in HCM

Indications	Major advantages	Major disadvantages
1. First-line method in all HCM patients	Widely available/repeatable	Suboptimal image quality (patient's acoustic window-dependent)
2.	Real-time	interpretation operator-dependent
3.	Inexpensive	
4.	No radiation, usually no contrast	

HCM, hypertrophic cardiomyopathy.

Echocardiography

Intraoperative TEE (Figure 18) plays a key role in surgery, assessing:

- (i) The mechanisms of LVOTO: anatomical definition of the LVOT, of the mitral valve apparatus, and of the IVS (WT, location of the impact lesion, distance of maximum WT to the aortic annulus, and apical extent of the septal bulge).
- (ii) The amount—extension, width, and depth—of the myocardium to be removed (usually higher than in ASA, extending from the point of anterior mitral leaflet–septal contact upwards to the base of the right coronary cusp and downwards to the apex, if necessary).
- (iii) The mechanisms of MR (determinant of the type of mitral surgery).

Table 11 CMR in HCM

Indications ^a	Major advantages	Major disadvantages
1. Fibrosis/LGE assessment	Excellent spatial resolution	Specific metallic medical devices/foreign bodies may contraindicate CMR
2. Anatomical assessment before invasive gradient reduction therapy (surgery vs. ASA, in the case of surgery—type)	Excellent temporal resolution	Claustrophobia may limit CMR use
3. Differential diagnosis (phenocopies)	Excellent contrast to noise ratio	Adverse reactions to contrast agents (rare)
4. Complementing echo (especially, in the case of suboptimal echo images)	Fibrosis (LGE and T ₁ mapping)	

CMR, cardiac magnetic resonance; HCM, hypertrophic cardiomyopathy.

^aShould be considered at least once in all HCM patients and repeated if clinically needed.

Table 12 Cardiac CT in HCM

Indications	Major advantages	Major disadvantages
1. Epicardial CAD	Excellent spatial resolution	Radiation
2. Myocardial bridging	Coronary arteries	Low temporal resolution
3. Septal arteries pre-ASA		No standardized protocols
4. Suboptimal echo images and CMR contraindicated		Iodated contrast use

ASA, alcohol septal ablation; CMR, cardiac magnetic resonance.

- (iv) The immediate results after weaning from cardiopulmonary bypass pump, before chest closure.¹⁷³
- (v) Early complications (ventricular septal defect or aortic regurgitation, when myectomy occurs too close to the right coronary cusp or due to direct leaflets injury).^{174,175}

Cardiac magnetic resonance

CMR provides unique detailed anatomical information on the determinants of LVOTO, specifically of all the elements of the mitral valve apparatus, that may contribute to obstruction and may require repair

or resection.^{176–178} In recent years, the importance of preoperative CMR to guide surgical planning has been progressively increasing (Figure 19).^{61,179,180}

Table 13 CNI in HCM

Indications	Major advantages	Major disadvantages
1. Myocardial perfusion (ischaemia/scar)	Perfusion	Radiation
2. Differential diagnosis with phenocopies	Metabolism, receptors, innervation	Low spatial resolution
3. Metabolism, receptors and innervation		Low temporal resolution
4. Suboptimal echo images, CMR contraindicated, CCT non-available		

CMR, cardiac magnetic resonance; CCT, cardiac computed tomography; CNI, cardiac nuclear imaging.

Cardiac CT
It provides similar information to CMR when this technique is contra-indicated.

Cardiac nuclear imaging
201-Tl-SPECT may assess the impact of myectomy on myocardial perfusion: the majority of patients show normalization or improvement of myocardial perfusion and a small number of patients acquire new fixed defects.¹⁴³

Alcohol septal ablation
Echocardiography
2D echo is useful in patient selection for ASA (IVS WT between 18 and 25 mm). During the procedure, the use of MCE (intracoronary injection—in a septal perforator branch of the LAD—of an echo contrast agent with saline) is mandatory, determining whether the selected branch to occlude supplies the ‘target site’ of SAM—septal contact, without opacifying the ‘non-target undesired’ remote territories (lateral wall, apex, RV, and PM) (Figure 20). This technique is usually performed with TTE in multiple views, conventional and off-axis, though TEE may also be an option. The use of MCE increases the likelihood of success and reduces

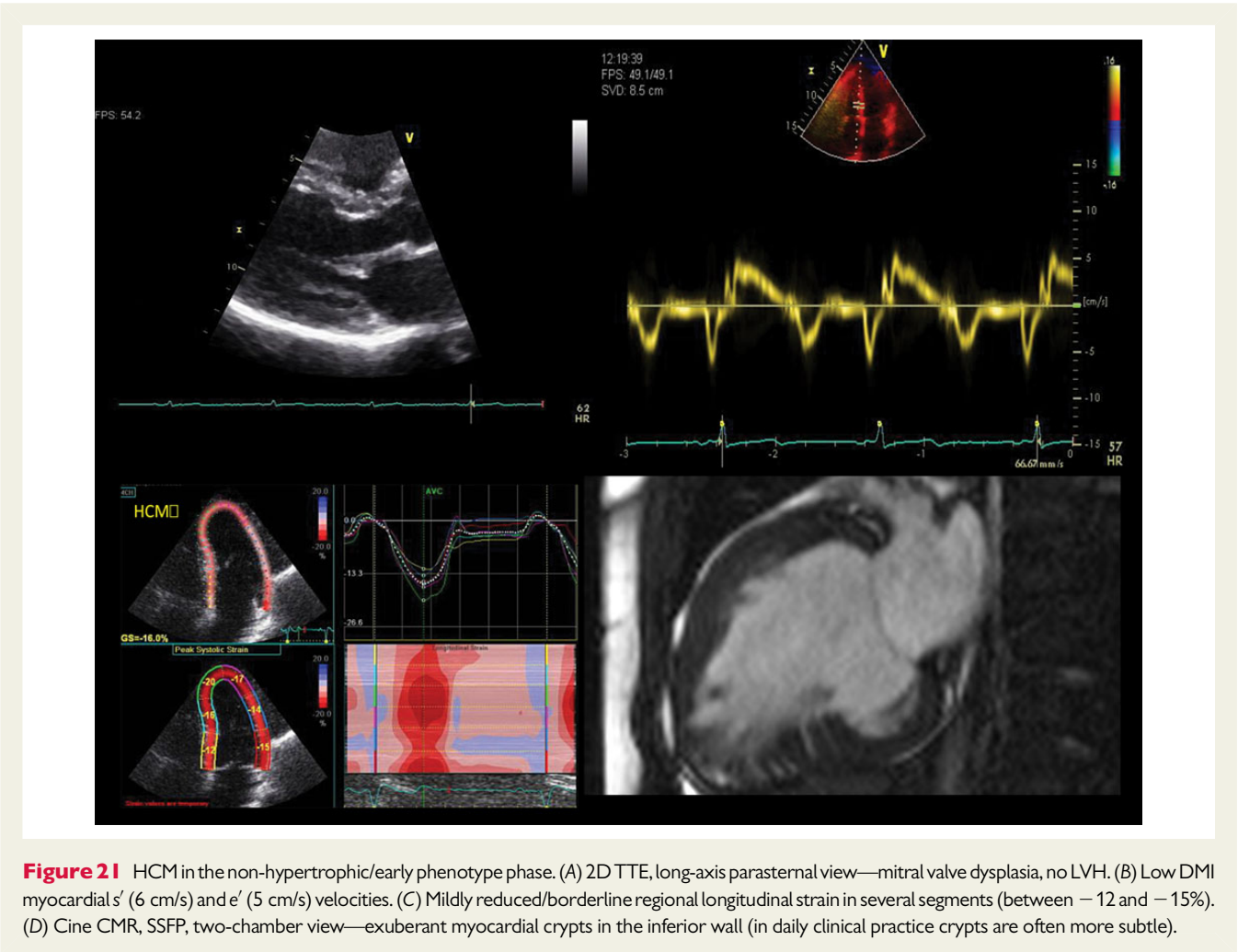

fluoroscopy time, the amount of ethanol used, the infarct size, and the incidence of atrio-ventricular block and remote myocardial infarction.^{181–185}

Echo Doppler is also important in the immediate evaluation of LVOTO and MR reduction, and also in the long-term follow-up including MCE in the late assessment of perfusion after ASA.^{181–185}

Cardiac magnetic resonance

Because of its high signal-to-noise ratio and spatial resolution, LGE-CMR is the gold standard method for detecting the location and volume of the infarcted area. In ASA, it is usually located in the basal septum (lower than in myectomy) and must not reach the RV side of the inferior IVS.¹⁸⁶

Additionally, cine CMR shows the long-term effects of ASA in LV remodelling, with a reduction in LV mass (average of 10%), mainly in the IVS but also in remote regions.^{187–189} The reduction in LV mass was observed between 1 week and 1 year after ASA.^{189,190}

Routine CMR after ASA is not recommended, but it can be useful when LV function and remodelling cannot be satisfactorily assessed with echo, or when gradients recur late after the procedure.³⁶

Cardiac CT

Because of its limitations (lower contrast-to-noise ratios than CMR, less standardized acquisitions, and radiation exposure),^{191,192} CCT is not a first-line method after ASA. Nevertheless, it may be an alternative when echo images are suboptimal, or when CMR is contraindicated.

Moreover, before ASA, CCT may evaluate the anatomical distribution of the septal arteries and the mechanism of LVOTO.^{193,194} After an unsuccessful ASA, CT can evaluate the patency of the septal arteries and the extent of necrosis, assessing the chances of

success of a second procedure. The CCT volumes of hypo- and hyperenhancement areas correlate with CMR, though CCT tends to overestimate hypoperfused areas and total infarct size.^{191,195}

Cardiac nuclear imaging

CNI is rarely used in clinical practice after ASA. Gated SPECT LVEF usually does not change after ASA,^{196,197} and phase analysis has shown that LV dyssynchrony improved in the subset of HCM patients who had septal activation delay and LV mechanical dyssynchrony at baseline.¹⁴⁴

SPECT perfusion studies after ASA showed fixed defects in the basal and midseptum in the vast majority of patients (96.7%) that, in another study, significantly decreased in size over time.¹⁴⁴

Dual-chamber pacing

The contemporary role of dual-chamber pacing (DCP) in gradient reduction in HCM is controversial.

Echocardiography

During implantation, TTE may be exceptionally needed to confirm apical RV lead position or to exclude perforation. After the procedure, it may be helpful to assess the reduction in LVOTO and the increase in LV filling.

Later, echo is important in pacing optimization, selecting the best A–V delay, according to the PWD transmitral inflow and/or aortic flow analysis.¹⁹⁸

Cardiac resonance imaging

As CMR compatible pacing systems are increasingly becoming available, the role of CMR will certainly increase in the future.

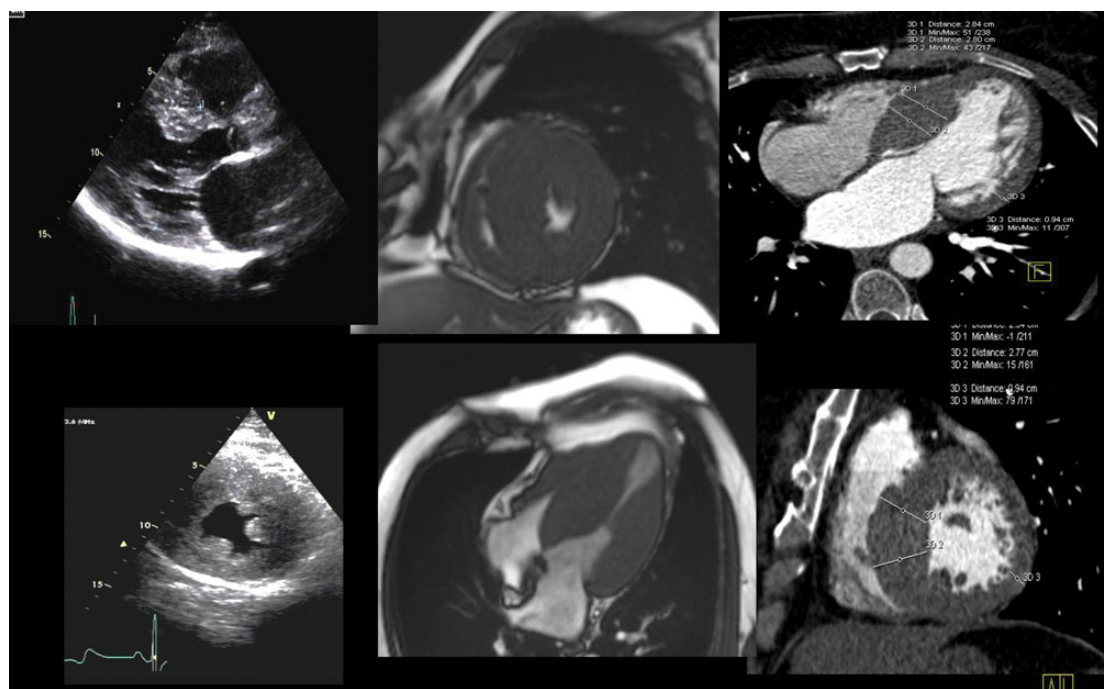

Figure 22 Profile SCD: MMI in the assessment of maximal WT in HCM by echo (left), CMR (centre), and CCT (right).

Cardiac CT

CT may be rarely useful, only in the case of suboptimal echo images and non-CMR compatible pacing systems.

Cardiac nuclear imaging

At the present time, CNI has no clinical indications in this field. However, after DCP in HCM, CNI has shown decrease of stress thallium-201 perfusion defects and more homogeneous PET N-13-ammonia myocardial perfusion reserve¹⁹⁷ (Table 9).

Integrated MMI in HCM

MMI techniques are complementary to face several clinical problems of HCM (Tables 10–13).

MMI in family screening and in preclinical diagnosis

TTE is the first-line imaging modality for clinical screening in first-degree relatives (Figure 21). Between 10 and 21 years old, yearly

screening is recommended, and in adults, periodic screening should be performed every 5 years, as late-onset hypertrophy can occur.^{36,199}

The criteria for the detection of HCM in these individuals include low cut-off values and a WT of > 13 mm in the anterior septum and/ or in the posterior LV wall is suggestive of HCM.⁴³

Though several small studies have observed functional and morphological abnormalities in G+ patients in the absence of LVH, none is consistently present and none has reliably been linked with the development of LVH or with clinical outcome.

In the absence of LVH, some individuals show minor mitral valve abnormalities (dysplasia, prolapse, incomplete SAM, chordal elongation, laxity, and hypermobility).⁴² Several DMI studies also have shown the presence of reduced s' and e' velocities before the onset of LVH,²⁰⁰ and one²⁰¹ found that a lateral s' < 13 cm/s had a sensitivity of 100% and a specificity of 93% for differentiating the G+ individuals without LVH from the controls. This impaired regional longitudinal myocardial function,²⁰² as well as abnormal apical rotation,²⁰³ were later described with 2D-STE.

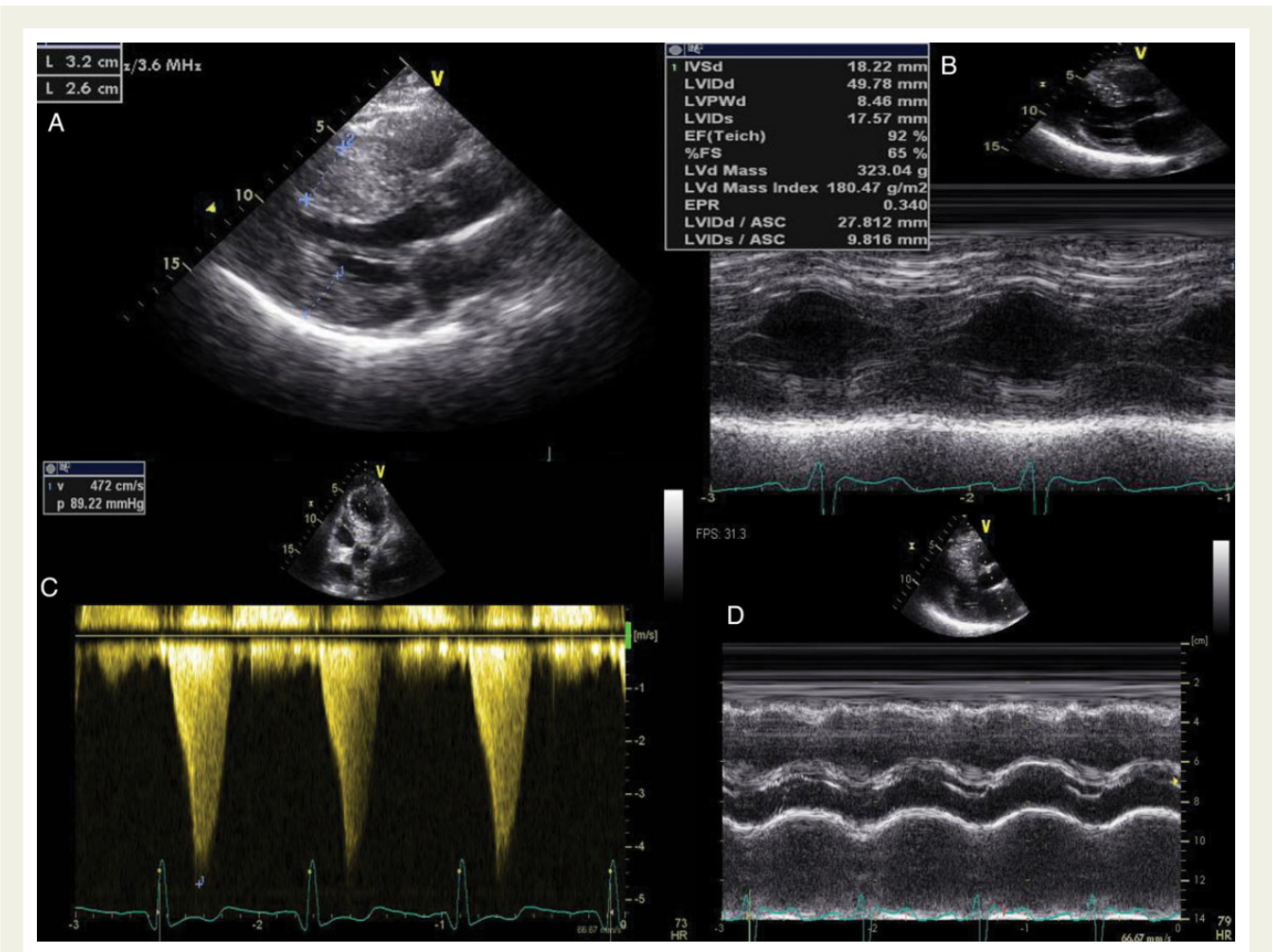

Figure 23 Novel SCD risk prediction model: role of imaging (in this case echocardiography). Of the eight pre-specified predictor variables assessed at baseline evaluation related to SCD risk at 5 years, half are derived from imaging: (A) Maximal wall thickness; (B) fractional shortening (not included in the final risk prediction model); (C) LVOT obstruction (peak gradient 89 mmHg), please note the “dagger- shaped” envelope; (D) Left atrium dimensions in left parasternal view.

Though these abnormalities do not establish the diagnosis of HCM, they are useful in identifying gene carriers, leading to closer follow-up. The limitations include the absence of large studies confirming cut-off values and the low specificity in older individuals (aging and coexisting diseases may change velocities and strain). Moreover, their predictive value is unknown: given the incomplete disease penetrance, subjects with abnormal findings may never develop the classical phenotype (low PPV). On the other hand, the presence of normal data does not exclude the later development of LVH (low NPV). Of consequence, the prognostic impact of normal and abnormal myocardial velocities or strain in G+ patients without LVH remains controversial.

CMR should be considered in the case of suboptimal echo images, borderline or doubtful echo data, in high-risk families when the diagnosis of HCM is still in doubt but would have direct implications on management (implantation of ICD or exclusion from competitive sports),³⁶ or when the electrocardiogram (ECG) becomes abnormal and the echocardiogram is normal.

CMR may improve the diagnosis of HCM by detecting LVH unrecognized by echo and providing additional morphological and functional data: mitral valve abnormalities, myocardial crypts (narrow, deep invaginations within the LV myocardium, often in the inferior IVS),^{204,205} false tendons running parallel to IVS,²⁰⁶ reduced segmental peak systolic circumferential strain, and peak diastolic circumferential strain rate and regional fibrosis.^{207,208}

Again, none of these abnormalities is specific of HCM, limiting its clinical usefulness.

MMI in the approach according to clinical evolution profiles (SCD,²⁰⁹ HF,²¹⁰ and AF stroke¹²⁰)

Profile SCD

In the classical stratification model, echo is useful in the detection of massive LVH (> 30 mm) (Figure 22), a conventional risk factor for SCD,^{37,81,211} and in the assessment of a number of non-conventional

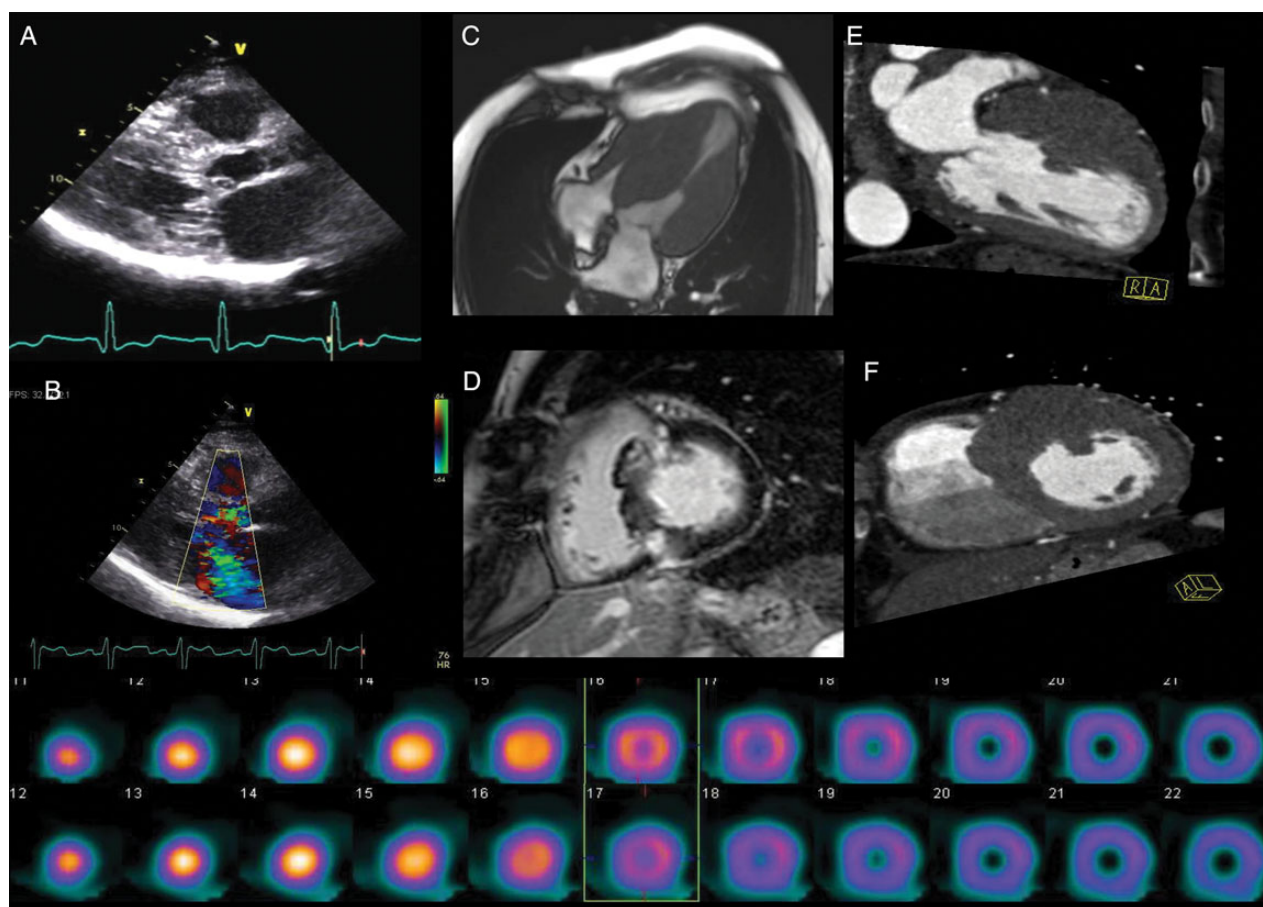

Figure 24 MMI in HCM, classical phenotype [echocardiography: (A) asymmetrical septal hypertrophy, mitral SAM, mild-to-moderate LA dilation; (B) SAM-related MR and turbulence in the LVOT]. CMR—(C) apical 4C, cine CMR, SSFP-midventricular hypertrophy, and obstruction, small apical aneurysm. (D) LGE-CMR with concomitant intramural and RV insertion points LGE. Cardiac CT—(E) two-chamber view, severe hypertrophy of the anterior wall and (F) short-axis view: LVH involving both the anterior wall and the anterior IVS. Nuclear SPECT perfusion imaging—bottom row—increased tracer uptake in apical and midventricular hypertrophic walls, fixed basal circumferential defect (scar vs. false defect, see text).

risk factors (LV aneurysms, LVOTO,²¹² LA dilation, LV systolic dysfunction, and low DMI velocities).

In a recent SCD risk prediction model,³⁸ eight pre-specified predictor variables were assessed at baseline evaluation, allowing the estimation of SCD risk at 5 years. Remarkably, four out of eight are derived from echocardiography (maximal WT, fractional shortening (not included in the final risk prediction model), LA diameter, LV outflow gradient), strengthening the crucial role of imaging in SCD risk prediction (Figure 23).

Because of its higher spatial resolution, CMR should be used when echocardiographic data are either non-diagnostic or doubtful, especially in the correct quantification of WT and in the detection of small apical aneurysms. Additionally, CMR provides unique information on the presence, location type, and extension of fibrosis, a possible risk factor for SCD in HCM.

CCT is only indicated if echo data are suboptimal or CMR has contraindications. Though CNI tests do not play a major role in this topic, in specific patients, in whom ischaemia is suspected to play a major role, they may provide additional information.¹¹¹

Profile 'HF' and the natural history of HCM

A broad phenotypic evaluation of HCM patients has been recently proposed²³ to define the natural history of HCM. Accordingly, each member of the HCM population belongs to one of the following sequential patterns: (i) non-hypertrophic stage and early phenotype; (ii) 'classical phenotype' (Figure 24); (iii) adverse remodelling; (iv) overt dysfunction (previously 'burnt out' or 'end stage'). This last advanced 'hypokinetic stage' has two different morphological types: the restrictive type (more frequent, still with some residual ASH, small LV with severe diastolic dysfunction and mild or moderate

systolic dysfunction); and the dilated type (more rare, dilated LV, no LVH, severe systolic dysfunction, and high left ventricular filling pressure) (Figure 25).

Though far from perfect and requiring refinements and incremental information, specifically in LV-systolic function (incorporation of DMI and 2D-STE longitudinal function data) and in LV diastolic function (reducing the importance of isolated transmitral inflow as an index of diastolic dysfunction), this classification represents a valid working model of a rational and integrated MMI approach to HCM patients.

Profile AF/stroke

HCM patients have a four-fold increased risk to develop AF that affects ~20% of these individuals.³⁶

In this profile, the assessment of LA remodelling (dilation and dysfunction) is essential. Echo remains the first-line method in assessing the LA, as the prognostic impact of an LAVI of $>34 \text{ mL/m}^2$ is well known.³⁶ Recent studies with 2D-STE have shown reduced LA strain values in the three phases of LA function (reservoir, conduct, and pump) in HCM patients, but the clinical value of these parameters still has to be confirmed (Figure 26).

Though CMR and CCT (excellent spatial resolution) as well as CNI (functional information) may assess the LA, they are seldom used in this setting.

MMI and differential diagnoses with phenocopies

Several diseases may cause the 'LVH phenotype' and their diagnosis may lead to specific treatment, with prognostic impact. MMI techniques are complementary in this setting.

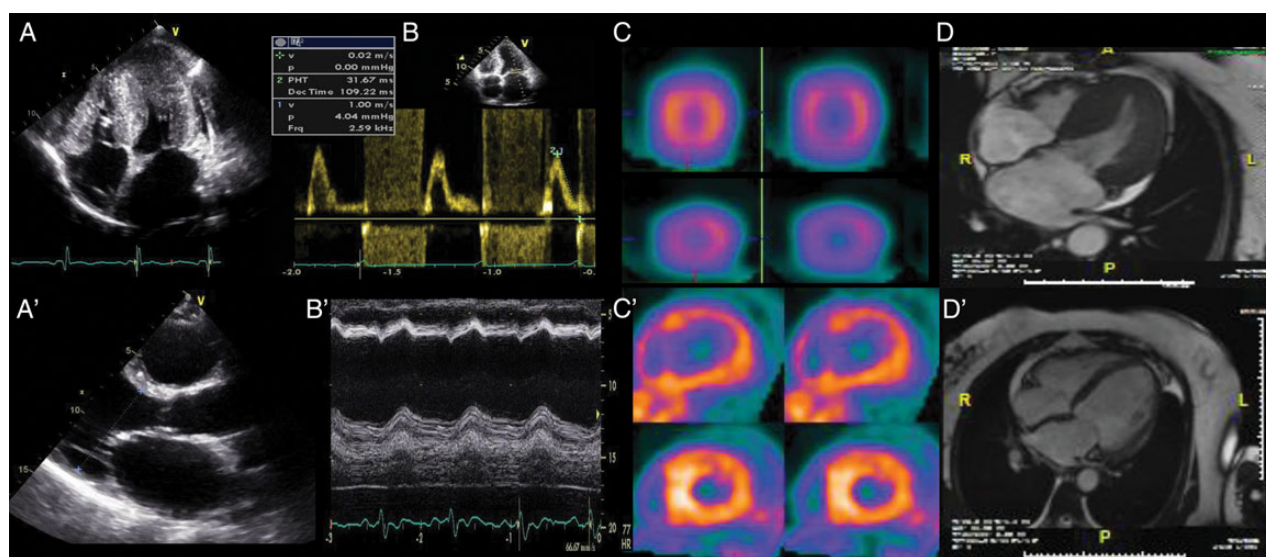

Figure 25 MMI in HCM, overt dysfunction phase. Top: Hypokinetic restrictive form (A) TTE, apical four-chamber view—concentric moderate LVH, small LV cavity, LA dilation. (B) Transmitral inflow profile—restrictive pattern. (C) SPECT perfusion—mild reversible circumferential defect in medial LV segments, (D) cine CMR-SSFP, four-chamber view. Bottom—hypokinetic dilated form in a HCM patient. (A') TTE, long axis left parasternal view, no hypertrophy, LV and LA dilation. (B') M-mode, fractional shortening 20%. (C') Stress PET perfusion, severe septal and anterior wall ischaemia with ischaemia-induced LV dilation. (D') Cine CMR-SSFP, four-chamber view. TTE, transthoracic echocardiography.

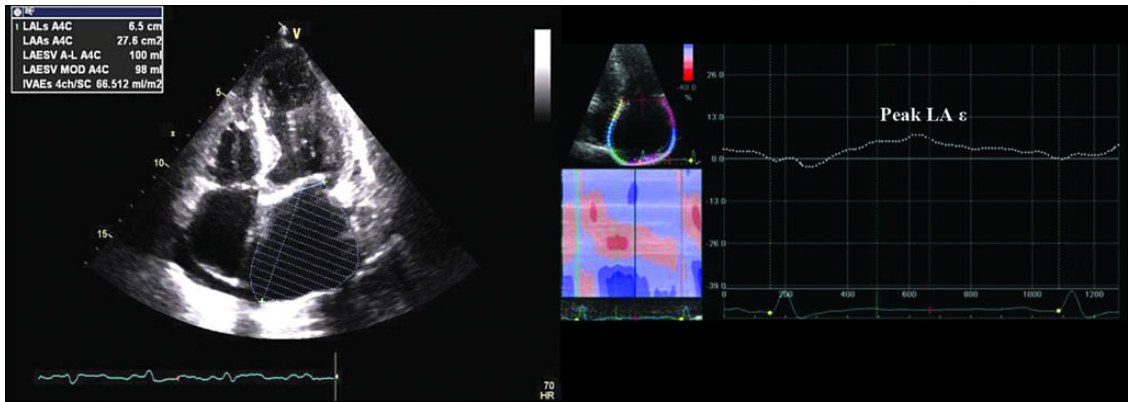

Figure 26 AF—stroke clinical profile in a 52-year-old patient with HCM, paroxysmal AF and embolic stroke. Left—TTE, apical four-chamber view: LA dilation; right—2D-STE: LA deformation parameters in the same patient—low LA longitudinal strain values in all the three phases of atrial function (reservoir, conduct and pump). Courtesy of Roșca M, MD, Bucharest, Romania.

Table 14 The eight EACVI MMI criteria to differentiate HCM from cardiac amyloidosis

Imaging data	HCM	Cardiac amyloidosis
Echo, CMR, CCT		
LVH	Severe, asymmetric	Moderate, concentric, ‘sparkling’
LVOTO	Frequent	Rare (may exist in early stages)
Pericardial effusion	Rare	Frequent
IAS hypertrophy	Rare	Frequent
Apical sparing	Rare	Frequent
CMR		
LGE	RV insertion points, intramural	Diffuse, subendocardial (global or segmental)
T ₁ mapping	Under research	Work in progress; typical patterns
CNI		
^{99m} Tc-DPD uptake	No	Yes (TTR—senile and familial)

HCM, hypertrophic cardiomyopathy; CMR, cardiac magnetic resonance; CCT, cardiac computed tomography; Echo, echocardiography; CNI, cardiac nuclear imaging; LVH, left ventricular hypertrophy.

Amyloid heart disease is a good example of the complementary role of the different imaging techniques in the differential diagnosis with HCM (Table 14 and Figure 27).

The discrepancy between ECG (no LVH criteria or low-voltage QRS) and echo (LVH) is suggestive of cardiac amyloidosis (CA). Typically, CA patients show moderate LVH, ‘sparkling’ myocardial texture, valvular thickening, RV free wall, and interatrial septum hypertrophy (loss of physiological interatrial septal echo drop-out), pericardial effusion, and, in early stages, ASH with LVOT obstruction.²¹³ Regional and global diastolic dysfunction are early features in CA, and global systolic dysfunction a late finding. DMI shows low systolic and diastolic velocities and a recent 2D-STE study described relative apical sparing in CA.²¹⁴

However, at early stages, other imaging techniques may be useful.²¹⁵ CNI, using ^{99m}Tc-DPD scintigraphy [specifically in trans-thyretin (TTR)-related amyloidosis—senile and familial], is an

inexpensive and useful technique, as TTR is avid for ^{99m}Tc-DPD, in opposition to sarcomeric HCM.

CMR also provides useful information in CA²¹⁶ showing a highly specific pattern of global or segmental subendocardial LGE, with similar myocardial and blood pool gadolinium kinetics (similar T₁). T₁ mapping is also promising in CA.²¹⁷

In hypertensive heart disease, maximal WT rarely exceeds 15 mm (except in blacks, in the presence of renal failure and exceptionally in elderly HT patients). In HT, LVH is usually concentric or mildly asymmetric, sometimes with a ‘sigmoid IVS’ or with mild-to-moderate basal septum hypertrophy (a IVS/PW thickness ratio of >1.5 and/or an unusual distribution of hypertrophy suggest HCM).²¹⁸

Though LVOT obstruction points to HCM, it may be seen in HT, particularly in the case of significant basal hypertrophy. Associated structural anomalies of the mitral valve apparatus suggest HCM.

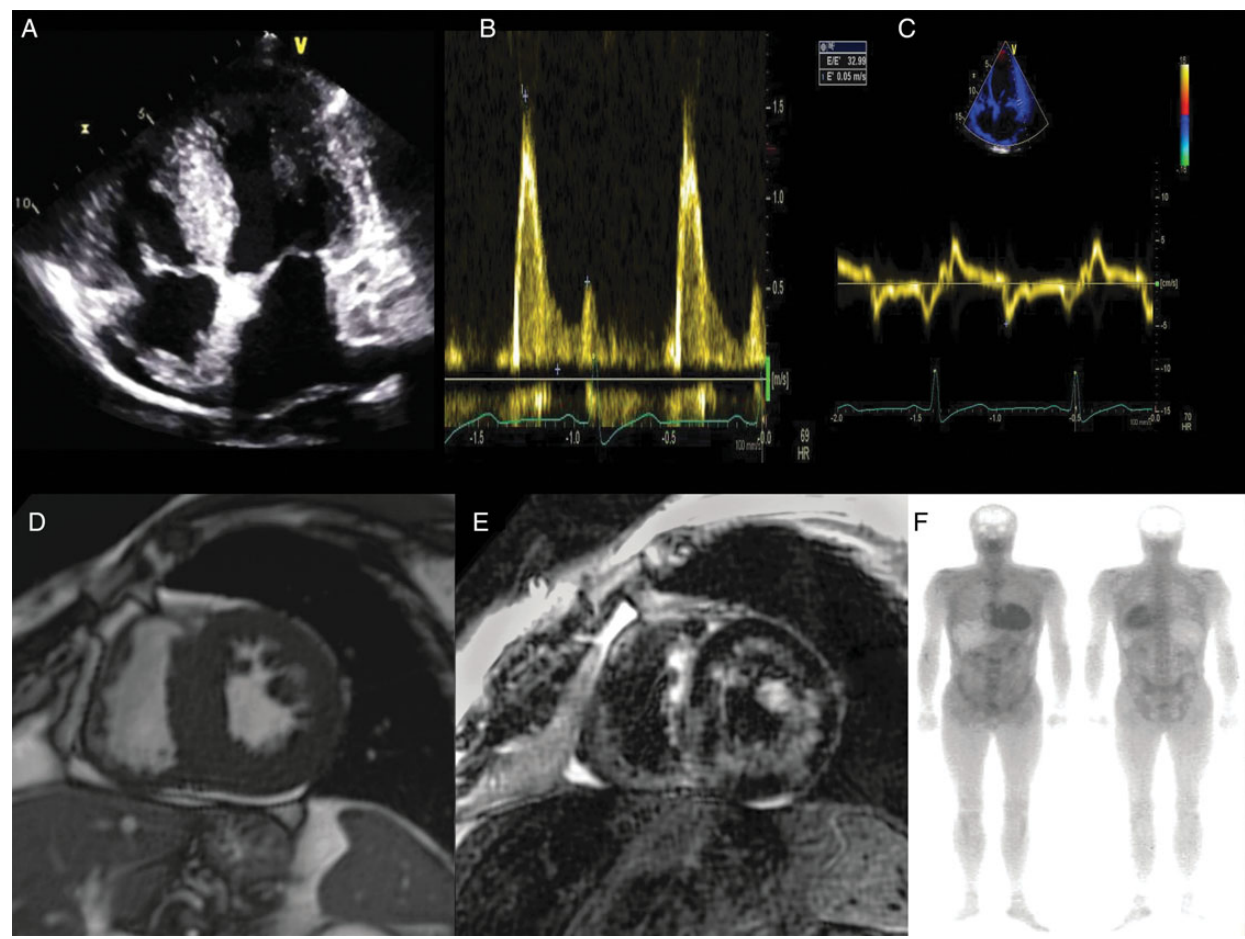

Figure 27 MMI in a 79-year-old individual with cardiac amyloidosis. (A) TTE, apical 4C view—LVH with sparkling texture, IAS hypertrophy, pericardial effusion, LA dilation, normal/reduced LV cavity. (B) Transmitral inflow—restrictive pattern. (C) DMI—low myocardial velocities (s' , e' , and a'). (D) Cine CMR, SSFP, short-axis view—concentric to mildly asymmetric LVH. (E) Global subendocardial LGE, with similar myocardial and blood pool gadolinium kinetics ((similar T_1), highly specific of amyloidosis. (D,E) Courtesy of Ferreira A, Hospital da Luz, Lisbon, Portugal. (F) Increased uptake of ^{99m}Tc -DPD, a scintigraphic feature specific of TTR-related amyloidosis (senile and familial). In opposition to sarcomeric HCM, TTR is specifically avid for ^{99m}Tc -DPD. (F) Courtesy: Rapezzi C, MD, PhD, Italy. DMI, Doppler myocardial imaging; TTR, transthyretin; DPD, diphosphono-1,2-propanodicarboxylic acid.

Table 15 The seven EACVI MMI criteria to differentiate HCM from hypertensive heart disease

Imaging data	HCM	Hypertensive heart disease
Echo, CMR, CCT		
LVH	Severe, asymmetric, IVS/PW >1.3 (1.5)	Moderate (<15 mm—except CRF and blacks), concentric, or mildly asymmetric IVS/PW <1.3 (1.5)
LVOTO	Frequent	Rare
'Sigmoid septum'	Rare	Frequent
Severe longitudinal systolic dysfunction	Frequent	Rare
Inhomogeneity (velocities and strain)	High	Low
Asynchrony (time intervals)	High	Low
CMR		
LGE	Frequent, RV insertion points, and intramural	Less frequent, non-subendocardial, no specific pattern

HCM, hypertrophic cardiomyopathy; CMR, cardiac magnetic resonance; CCT, cardiac computed tomography; Echo, echocardiography; CNIT, cardiac nuclear imaging tests; LVH, left ventricular hypertrophy; PW, posterior wall; RV, right ventricle; CRF, chronic renal failure.

DMI and 2D-STE may help in the differential diagnosis as HT patients have more homogeneity and synchrony of velocities and time intervals (in HCM, non homogeneity and asynchrony rule).³⁶ Moreover, HCM patients have more severe longitudinal systolic dysfunction (a LS of <10% suggests HCM).²¹⁸

Additionally, while in HT LGE is not so common, mostly non-subendocardial, with no specific pattern of distribution, it is more frequent and of different types (intramural and in RV insertion points) in HCM²¹⁹ (Table 15).

Finally, (Table 13) imaging may be useful in the identification of many other phenocopies (Anderson–Fabry disease,²²⁰ mitochondrial cytopathies,^{221–223} LV non-compaction,^{224,225} and Noonan syndrome,²²⁶ among others), providing imaging ‘red flags’ determinant of the diagnosis; however, their detailed description is beyond the scope of this document (Table 16).

Future perspectives

In the future, echo will remain the first-line technique in the assessment of HCM patients, but the role of CMR, CCT, and CNI is likely to increase, providing answers to specific clinical questions unsolved by echo.

Table 16 EACVI expert consensus key points on integrated MMI in HCM

1. Echocardiography is the first-line imaging modality for family screening and for preclinical diagnosis. CMR is indicated in cases of suboptimal echocardiographic image quality, doubtful or borderline echo data, abnormal ECG with normal echo, or in high-risk families with a non-diagnostic echocardiogram.
2. In the classical SCD risk assessment, echocardiography identifies one classical risk factor (massive LVH) and several non-conventional ones. CMR, nuclear imaging techniques, and CT may be indicated for a more complete SCD risk assessment, including the assessment of fibrosis, ischaemia, and anatomical information on the coronary arteries.
3. In the recent SCD risk prediction model, of the eight pre-specified predictor variables assessed at baseline evaluation related to SCD risk at 5 years, half are derived from echocardiography: maximal WT, fractional shortening (not included in the final model), LA diameter, and LV outflow gradient, strengthening the crucial role of imaging in SCD risk prediction.
4. In the HF profile, echocardiography and CMR play complementary roles. Echocardiography is still first-line modality, with CMR indicated when echocardiography is inconclusive or when information related to tissue characterization or to the presence of myocardial fibrosis is needed. In the staging process of the natural history of the disease, echocardiography, CMR, and nuclear imaging may be used. Cardiac CT must be used if CMR is contraindicated or not tolerated.
5. In the AF profile, echocardiography remains the first-line technique to assess LA dimensions and remodelling. CMR, CT, and nuclear techniques may be useful if echo data are inconclusive or for specific information.
6. In the differential diagnosis with phenocopies, an integrated sequential assessment (in whom all different imaging techniques may be useful) is indicated.

Considering its clinical relevance, imaging-based research on SCD and on obstruction will certainly continue. However, the assessment of fibrosis and tissue characterization (for instance with CMR- T_1 mapping, with 2D-LGE, integrated backscatter,^{202,227} and shear-wave elastography²²⁸), of myocardial ischaemia (with CNI-PET and stress CMR) and of myocardial function, represents imaging future priorities of HCM imaging.

Accordingly, the correct evaluation of these issues is a major requisite for the development of tailored and individualized management strategies to reverse disease progression and to improve symptoms and survival of our HCM patients.

Acknowledgements

The authors thank to Rita Pereira, CPL from Hospital da Luz, Lisbon, Portugal, for her outstanding technical assistance and commitment in the revision of this document.

Conflict of interest: none declared.

References

1. Elliott P, Andersson B, Arbustini E, Bilinska Z, Cecchi F, Charron P *et al.* Classification of the cardiomyopathies: a position statement from the European Society of Cardiology working group on myocardial and pericardial diseases. *Eur Heart J* 2008;**29**:270–6.
2. Gersh BJ, Maron BJ, Bonow RO, Dearani JA, Fifer MA, Link MS *et al.* 2011 ACCF/AHA Guideline for the Diagnosis and Treatment of Hypertrophic Cardiomyopathy. *J Am Coll Cardiol* 2011;**58**:e212–60.
3. Maron B. American College of Cardiology/European Society of Cardiology Clinical Expert Consensus Document on Hypertrophic Cardiomyopathy: a report of the American College of Cardiology Foundation Task Force on Clinical Expert Consensus Documents and the European Society of Cardiology Committee for Practice Guidelines. *Eur Heart J* 2003;**24**:1965–91.
4. Maron BJ, Gardin JM, Flack JM, Gidding SS, Kurosaki TT, Bild DE. Prevalence of hypertrophic cardiomyopathy in a general population of young adults. Echocardiographic analysis of 4111 subjects in the CARDIA Study. Coronary Artery Risk Development in (Young) Adults. *Circulation* 1995;**92**:785–9.
5. Zou Y, Song L, Wang Z, Ma A, Liu T, Gu H *et al.* Prevalence of idiopathic hypertrophic cardiomyopathy in China: a population-based echocardiographic analysis of 8080 adults. *Am J Med* 2004;**116**:14–8.
6. Alcalai R, Seidman JG, Seidman CE. Genetic basis of hypertrophic cardiomyopathy: from bench to the clinics. *J Cardiovasc Electrophysiol* 2008;**19**:104–10.
7. Bos JM, Towbin JA, Ackerman MJ. Diagnostic, prognostic, and therapeutic implications of genetic testing for hypertrophic cardiomyopathy. *J Am Coll Cardiol* 2009;**54**:201–11.
8. Maron BJ, Maron MS, Semsarian C. Genetics of hypertrophic cardiomyopathy after 20 years. *J Am Coll Cardiol* 2012;**60**:705–15.
9. Konno T, Chang S, Seidman JG, Seidman CE. Genetics of hypertrophic cardiomyopathy. *Curr Opin Cardiol* 2010;**25**:205–9.
10. Arad M, Maron BJ, Gorham JM, Johnson WH, Saul JP, Perez-Atayde AR *et al.* Glycogen storage diseases presenting as hypertrophic cardiomyopathy. *N Engl J Med* 2005;**352**:362–72.
11. Ackerman MJ, Priori SG, Willems S, Berul C, Brugada R, Calkins H *et al.* HRS/EHRA expert consensus statement on the state of genetic testing for the channelopathies and cardiomyopathies: this document was developed as a partnership between the Heart Rhythm Society (HRS) and the European Heart Rhythm Association (EHRA). *Heart Rhythm* 2011;**8**:1308–39.
12. Pelliccia A, Zipes DP, Maron BJ. Bethesda Conference #36 and the European Society of Cardiology Consensus Recommendations revisited a comparison of U.S. and European criteria for eligibility and disqualification of competitive athletes with cardiovascular abnormalities. *J Am Coll Cardiol* 2008;**52**:1990–6.
13. Poliac LC, Barron ME, Maron BJ. Hypertrophic cardiomyopathy. *Anesthesiology [Internet]* 2006;**104**:183.
14. Elliott PM, Reith S, McKenna WJ. Hypertrophic cardiomyopathy. In: Crawford MH, DiMarco JP, Paulus WJ (eds). *Cardiology*. London: Mosby, 2004.
15. Moon JCC, Reed E, Sheppard MN, Elkington AG, Ho S, Burke M *et al.* The histologic basis of late gadolinium enhancement cardiovascular magnetic resonance in hypertrophic cardiomyopathy. *J Am Coll Cardiol* 2004;**43**:2260–4.

16. Kwon DH, Smedira NG, Rodriguez ER, Tan C, Setser R, Thamilarasan M et al. Cardiac magnetic resonance detection of myocardial scarring in hypertrophic cardiomyopathy. *J Am Coll Cardiol* 2009;**54**:242–9.
17. Adabag AS, Maron BJ, Appelbaum E, Harrigan CJ, Buros JL, Gibson CM et al. Occurrence and frequency of arrhythmias in hypertrophic cardiomyopathy in relation to delayed enhancement on cardiovascular magnetic resonance. *J Am Coll Cardiol* 2008;**51**:1369–74.
18. Moon JCC, McKenna WJ, McCrohon JA, Elliott PM, Smith GC, Pennell DJ. Toward clinical risk assessment in hypertrophic cardiomyopathy with gadolinium cardiovascular magnetic resonance. *J Am Coll Cardiol* 2003;**41**:1561–7.
19. Elliott P, Anastakis A, Borger M, Borggreve MF, Cecchi F, Charron P et al. 2014 ESC Guidelines on diagnosis and management of hypertrophic cardiomyopathy. The Task Force for the Diagnosis and Management of Hypertrophic Cardiomyopathy of the European Society of Cardiology. *Eur Heart J* 2014;**35**:2733–79.
20. Elliott P, McKenna WJ. Hypertrophic cardiomyopathy. *The Lancet* 2004;**363**:1881–91.
21. Maron BJ. Hypertrophic cardiomyopathy: a systematic review. *JAMA* 2002;**287**:1308–20.
22. Force T, Bonow RO, Houser SR, Solaro RJ, Hersherberger RE, Adhikari B et al. Research priorities in hypertrophic cardiomyopathy: report of a working group of the National Heart, Lung, and Blood Institute. *Circulation* 2010;**122**:1130–3.
23. Olivetto I, Cecchi F, Poggesi C, Yacoub MH. Patterns of disease progression in hypertrophic cardiomyopathy: an individualized approach to clinical staging. *Circ Heart Fail* 2012;**5**:535–46.
24. Ferrantini C, Belus A, Piroddi N, Scellini B, Tesi C, Poggesi C. Mechanical and energetic consequences of HCM-causing mutations. *J Cardiovasc Trans Res* 2009;**2**:441–51.
25. Bai F, Weis A, Takeda AK, Chase PB, Kawai M. Enhanced active cross-bridges during diastole: molecular pathogenesis of Tropomyosin's HCM mutations. *Biophys J Biophys Soc* 2011;**100**:1014–23.
26. Ho CYC, López BB, Coelho-Filho ORO, Lakdawala NKN, Cirino ALA, Jarolim PP et al. Myocardial fibrosis as an early manifestation of hypertrophic cardiomyopathy. *N Engl J Med* 2010;**363**:552–63.
27. Maron MS, Olivetto I, Maron BJ, Prasad SK, Cecchi F, Udelson JE et al. The case for myocardial ischemia in hypertrophic cardiomyopathy. *J Am Coll Cardiol* 2009;**54**:866–75.
28. Maron MS, Appelbaum E, Harrigan CJ, Buros J, Gibson CM, Hanna C et al. Clinical profile and significance of delayed enhancement in hypertrophic cardiomyopathy. *Circ Heart Fail* 2008;**1**:184–91.
29. Olivetto I, Maron BJ, Appelbaum E, Harrigan CJ, Salton C, Gibson CM et al. Spectrum and clinical significance of systolic function and myocardial fibrosis assessed by cardiovascular magnetic resonance in hypertrophic cardiomyopathy. *Am J Cardiol* 2010;**106**:261–7.
30. Biagini E, Coccio F, Ferlito M, Perugini E, Rocchi G, Bacchi-Reggiani L et al. Dilated-hypokinetic evolution of hypertrophic cardiomyopathy. *J Am Coll Cardiol* 2005;**46**:1543–50.
31. Nistri S, Olivetto I, Betocchi S, Losi MA, Valsecchi G, Pinamonti B et al. Prognostic significance of left atrial size in patients with hypertrophic cardiomyopathy (from the Italian Registry for Hypertrophic Cardiomyopathy). *Am J Cardiol* 2006;**98**:960–5.
32. Olivetto I, Girolami F, Nistri S, Rossi A, Rega L, Garbini F et al. The many faces of hypertrophic cardiomyopathy: from developmental biology to clinical practice. *J Cardiovasc Trans Res* 2009;**2**:349–67.
33. Olivetto I, Girolami F, Sciarà R, Ackerman MJ, Sotgia B, Bos JM et al. Microvascular function is selectively impaired in patients with hypertrophic cardiomyopathy and sarcomere myofibrillar gene mutations. *J Am Coll Cardiol* 2011;**58**:839–48.
34. Cecchi F, Olivetto I, Gistri R, Lorenzoni R, Chiriatto G, Camici PG. Coronary microvascular dysfunction and prognosis in hypertrophic cardiomyopathy. *N Engl J Med* 2003;**349**:1027–35.
35. Petersen SE, Jerosch-Herold M, Hudsmith LE, Robson MD, Francis JM, Doll HA et al. Evidence for microvascular dysfunction in hypertrophic cardiomyopathy: new insights from multiparametric magnetic resonance imaging. *Circulation* 2007;**115**:2418–25.
36. Nagueh SF, Bierig SM, Budoff MJ, Desai M, Dilsizian V, Eidem B et al. American Society of Echocardiography Clinical Recommendations for multimodality cardiovascular imaging of patients with hypertrophic cardiomyopathy. *J Am Soc Echocardiogr* 2011;**24**:473–98.
37. Elliott PM, Poloniecki J, Dickie S, Sharma S, Monserrat L, Varnava A et al. Sudden death in hypertrophic cardiomyopathy: identification of high risk patients. *J Am Coll Cardiol* 2000;**36**:2212–8.
38. O'Mahony C, Jichi F, Pavlou M, Monserrat L, Anastakis A, Rapezzi C et al. A novel clinical risk prediction model for sudden cardiac death in hypertrophic cardiomyopathy (HCM Risk-SCD). *Eur Heart J* 2014;**35**:2010–20.
39. Bruder O, Wagner A, Jensen CJ, Schneider S, Ong P, Kispert EM et al. Myocardial scar visualized by cardiovascular magnetic resonance imaging predicts major adverse events in patients with hypertrophic cardiomyopathy. *J Am Coll Cardiol* 2010;**56**:875–87.
40. O'Hanlon R, Grasso A, Roughton M, Moon JC, Clark S, Wage R et al. Prognostic significance of myocardial fibrosis in hypertrophic cardiomyopathy. *J Am Coll Cardiol* 2010;**56**:867–74.
41. Maron MS, Maron BJ, Harrigan C, Buros J, Gibson CM, Olivetto I et al. Hypertrophic cardiomyopathy phenotype revisited after 50 years with cardiovascular magnetic resonance. *J Am Coll Cardiol* 2009;**54**:220–8.
42. Maron BJ, Epstein SE. Clinical significance and therapeutic implications of the left ventricular outflow tract pressure gradient in hypertrophic cardiomyopathy. *Am J Cardiol* 1986;**58**:1093–6.
43. McKenna WJ, Spirito P, Desnos M, Dubourg O, Komajda M. Experience from clinical genetics in hypertrophic cardiomyopathy: proposal for new diagnostic criteria in adult members of affected families. *Heart* 1997;**77**:130–2.
44. Klues HG, Schiffer A, Maron BJ. Phenotypic spectrum and patterns of left ventricular hypertrophy in hypertrophic cardiomyopathy: morphologic observations and significance as assessed by two-dimensional echocardiography in 600 patients. *J Am Coll Cardiol* 1995;**26**:1699–708.
45. Maron BJ, Gottdiener JS, Epstein SE. Patterns and significance of distribution of left ventricular hypertrophy in hypertrophic cardiomyopathy. A wide angle, two dimensional echocardiographic study of 125 patients. *Am J Cardiol* 1981;**48**:418–28.
46. Rose AG. Evaluation of pathological criteria for diagnosis of hypertrophic cardiomyopathy. *Histopathology* 1984;**8**:395–406.
47. Shapiro LM, McKenna WJ. Distribution of left ventricular hypertrophy in hypertrophic cardiomyopathy: a two-dimensional echocardiographic study. *J Am Coll Cardiol* 1983;**2**:437–44.
48. Wigle ED, Sasson Z, Henderson MA, Ruddy TD, Fulop J, Rakowski H et al. Hypertrophic cardiomyopathy. The importance of the site and the extent of hypertrophy. A review. *Prog Cardiovasc Dis* 1985;**28**:1–83.
49. Chang S-A, Kim H-K, Lee S-C, Kim E-Y, Hahn S-H, Kwon OM et al. Assessment of left ventricular mass in hypertrophic cardiomyopathy by real-time three-dimensional echocardiography using single-beat capture image. *J Am Soc Echocardiogr* 2013;**26**:436–42.
50. Kwon DH, Smedira NG, Popović ZB, Lytle BW, Setser RM, Thamilarasan M et al. Steep left ventricle to aortic root angle and hypertrophic obstructive cardiomyopathy: study of a novel association using three-dimensional multimodality imaging. *Heart* 2009;**95**:1784–91.
51. de Gregorio C, Recupero A, Grimaldi P, Coglitore S. Can transthoracic live 3-dimensional echocardiography improve the recognition of midventricular obliteration in hypertrophic obstructive cardiomyopathy? *J Am Soc Echocardiogr* 2006;**19**:1190.e1–e4.
52. Moon JCC. Detection of apical hypertrophic cardiomyopathy by cardiovascular magnetic resonance in patients with non-diagnostic echocardiography. *Heart* 2004;**90**:645–9.
53. Rickers C, Wilke NM, Jerosch-Herold M, Casey SA, Panse P, Panse N et al. Utility of cardiac magnetic resonance imaging in the diagnosis of hypertrophic cardiomyopathy. *Circulation* 2005;**112**:855–61.
54. Maron BJ, Haas TS, Lesser JR. Diagnostic utility of cardiac magnetic resonance imaging in monozygotic twins with hypertrophic cardiomyopathy and identical pattern of left ventricular hypertrophy. *Circulation* 2007;**115**:e627–8.
55. Petersen SE, Selvanayagam JB, Francis JM, Myerson SG, Wiesmann F, Robson MD et al. Differentiation of athlete's heart from pathological forms of cardiac hypertrophy by means of geometric indices derived from cardiovascular magnetic resonance. *J Cardiovasc Magn Reson* 2005;**7**:551–8.
56. Maron MS, Olivetto I, Harrigan C, Appelbaum E, Gibson CM, Lesser JR et al. Mitral valve abnormalities identified by cardiovascular magnetic resonance represent a primary phenotypic expression of hypertrophic cardiomyopathy. *Circulation* 2011;**124**:40–7.
57. Cavalcante JL, Barboza JS, Lever HM. Diversity of mitral valve abnormalities in obstructive hypertrophic cardiomyopathy. *Prog Cardiovasc Dis* 2012;**54**:517–22.
58. Klues HG, Proschan MA, Dollar AL, Spirito P, Roberts WC, Maron BJ. Echocardiographic assessment of mitral valve size in obstructive hypertrophic cardiomyopathy. Anatomic validation from mitral valve specimen. *Circulation* 1993;**88**:548–55.
59. Lancellotti P, Tribouilloy C, Hagendorff A, Popescu BA, Edvardsen T, Piérard LA et al. Recommendations for the echocardiographic assessment of native valvular regurgitation: an executive summary from the European Association of Cardiovascular Imaging. *Eur Heart J Cardiovasc Imaging* 2013;**14**:611–44.
60. Lafitte S, Reant P, Touche C, Pillois X, Dijos M, Arsac F et al. Paradoxical response to exercise in asymptomatic hypertrophic cardiomyopathy: a new description of outflow tract obstruction dynamics. *J Am Coll Cardiol* 2013;**62**:842–50.
61. Maron MSM. The current and emerging role of cardiovascular magnetic resonance imaging in hypertrophic cardiomyopathy. *J Cardiovasc Trans Res* 2009;**2**:415–25.
62. Alkadhi H, Desbiolles L, Stolzmann P, Leschka S, Scheffel H, Plass A et al. Mitral annular shape, size, and motion in normals and in patients with cardiomyopathy: evaluation with computed tomography. *Invest Radiol* 2009;**44**:218–25.

63. Maron MS, Olivetto I, Betocchi S, Casey SA, Lesser JR, Losi MA et al. Effect of left ventricular outflow tract obstruction on clinical outcome in hypertrophic cardiomyopathy. *N Engl J Med* 2003;**348**:295–303.
64. Shah JS, Esteban MTT, Thaman R, Sharma R, Mist B, Pantazis A et al. Prevalence of exercise-induced left ventricular outflow tract obstruction in symptomatic patients with non-obstructive hypertrophic cardiomyopathy. *Heart* 2007;**94**:1288–94.
65. Levine RA, Vlahakes GJ, Lefebvre X, Guerrero JL, Cape EG, Yoganathan AP et al. Papillary muscle displacement causes systolic anterior motion of the mitral valve. Experimental validation and insights into the mechanism of subaortic obstruction. *Circulation* 1995;**91**:1189–95.
66. Kizilbash AM, Heinle SK, Grayburn PA. Spontaneous variability of left ventricular outflow tract gradient in hypertrophic obstructive cardiomyopathy. *Circulation* 1998;**97**:461–6.
67. Cardim N, Campos P, Ferreira D, Carmelo V, Toste J, Trabulo M et al. Are intraventricular gradients a cause of false positive treadmill exercise tests? *Rev Port Cardiol* 2012;**31**:485–92.
68. Maron MS, Olivetto I, Zenovich AG, Link MS, Pandian NG, Kuvlin JT et al. Hypertrophic cardiomyopathy is predominantly a disease of left ventricular outflow tract obstruction. *Circulation* 2006;**114**:2232–9.
69. Sicari R, Nihoyannopoulos P, Evangelista A, Kasprzak J, Lancellotti P, Poldermans D et al. Stress echocardiography expert consensus statement: European Association of Echocardiography (EAE) (a registered branch of the ESC). *Eur J Echocardiogr* 2008;**9**:415–37.
70. Williams TJ, Manghat NE, McKay-Ferguson A, Ring NJ, Morgan-Hughes GJ, Roobottom CA. Cardiomyopathy: appearances on ECG-gated 64-detector row computed tomography. *Clin Radiol* 2008;**63**:464–74.
71. Takx RAP, Moscarello A, Schoepf UJ, Barraza JM Jr, Nance JW Jr, Bastarrika G et al. Quantification of left and right ventricular function and myocardial mass: comparison of low-radiation dose 2nd generation dual-source CT and cardiac MRI. *Eur J Radiol* 2012;**81**:e598–604.
72. Grbic S, Ionasec R, Vitanovski D, Voigt I, Wang Y, Georgescu B et al. Complete valvular heart apparatus model from 4D cardiac CT. *Med Image Comput Comput Assist Interv* 2010;**13**(Pt 1):218–26.
73. Beaudoin J, Thai W-E, Wai B, Handschumacher MD, Levine RA, Truong QA. Assessment of mitral valve adaptation with gated cardiac computed tomography: validation with three-dimensional echocardiography and mechanistic insight to functional mitral regurgitation. *Circ Cardiovasc Imaging* 2013;**6**:784–9.
74. Weidemann F, Niemann M, Herrmann S, Kung M, Störk S, Waller C et al. A new echocardiographic approach for the detection of non-ischemic fibrosis in hypertrophic myocardium. *Eur Heart J* 2007;**28**:3020–6.
75. Mor-Avi V, Lang RM, Badano LP, Belohlavek M, Cardim NM, Derumeaux G et al. Current and evolving echocardiographic techniques for the quantitative evaluation of cardiac mechanics: ASE/EAE Consensus Statement on methodology and indications endorsed by the Japanese Society of Echocardiography. *Eur J Echocardiogr* 2011;**12**:167–205.
76. Almaas VM, Haugaa KH, Strøm EH, Scott H, Smith H-J, Dahl CP et al. Noninvasive assessment of myocardial fibrosis in patients with obstructive hypertrophic cardiomyopathy. *Heart* 2013;**100**:631–8.
77. Todiere G, Aquaro GD, Piaggi P, Formisano F, Barison A, Masci PG et al. Progression of myocardial fibrosis assessed with cardiac magnetic resonance in hypertrophic cardiomyopathy. *J Am Coll Cardiol* 2012;**60**:922–9.
78. Moravsky G, Ofek E, Rakowski H, Butany J, Williams L, Ralph-Edwards A et al. Myocardial fibrosis in hypertrophic cardiomyopathy. *J Am Coll Cardiol Imaging* 2013;**6**:587–96.
79. Maron MS. Contrast-enhanced CMR in HCM: what lies behind the bright light of LGE and why it now matters. *J Am Coll Cardiol Imaging* 2013;**6**:597–9.
80. Cannan CR, Reeder GS, Bailey KR, Melton LJ, Gersh BJ. Natural history of hypertrophic cardiomyopathy. A population-based study, 1976 through 1990. *Circulation* 1995;**92**:2488–95.
81. Maron BJ, Olivetto I, Spirito P, Casey SA, Bellone P, Gohman TE et al. Epidemiology of hypertrophic cardiomyopathy-related death: revisited in a large non-referral-based patient population. *Circulation* 2000;**102**:858–64.
82. Spirito P, Seidman CE, McKenna WJ, Maron BJ. The management of hypertrophic cardiomyopathy. *N Engl J Med* 1997;**336**:775–85.
83. Suk T, Edwards C, Hart H, Christiansen JP. Myocardial scar detected by contrast-enhanced cardiac magnetic resonance imaging is associated with ventricular tachycardia in hypertrophic cardiomyopathy patients. *Heart Lung Circ* 2008;**17**:370–4.
84. Chan RH, Maron BJ, Olivetto I, Pencina MJ, Assenza GE, Haas T et al. Prognostic value of quantitative contrast-enhanced cardiovascular magnetic resonance for the evaluation of sudden death risk in patients with hypertrophic cardiomyopathy. *Circulation* 2014;**130**:484–95.
85. Ismail TF, Jabbour A, Mallorie A, Cowling T, Das B, Gulati A et al. Role of late gadolinium enhancement cardiovascular magnetic resonance in the risk stratification of hypertrophic cardiomyopathy. *Heart* 2014;**100**:1851–8.
86. To ACY, Dhillon A, Desai MY. Cardiac magnetic resonance in hypertrophic cardiomyopathy. *J Am Coll Cardiol Imaging* 2011;**4**:1123–37.
87. Won S, Davies-Venn C, Liu S, Bluemke DA. Noninvasive imaging of myocardial extracellular matrix for assessment of fibrosis. *Curr Opin Cardiol* 2013;**28**:282–9.
88. Flett AS, Hayward MP, Ashworth MT, Hansen MS, Taylor AM, Elliott PM et al. Equilibrium contrast cardiovascular magnetic resonance for the measurement of diffuse myocardial fibrosis: preliminary validation in humans. *Circulation* 2010;**122**:138–44.
89. Lee W-N, Larrat B, Pernot M, Tanter M. Ultrasound elastic tensor imaging: comparison with MR diffusion tensor imaging in the myocardium. *Phys Med Biol* 2012;**57**:5075–95.
90. Zhao L, Ma X, Delano MC, Jiang T, Zhang C, Liu Y et al. Assessment of myocardial fibrosis and coronary arteries in hypertrophic cardiomyopathy using combined arterial and delayed enhanced CT: comparison with MR and coronary angiography. *Eur Radiol* 2013;**23**:1034–43.
91. MacIver DH. A new method for quantification of left ventricular systolic function using a corrected ejection fraction. *Eur J Echocardiogr* 2011;**12**:228–34.
92. Ho CYC, Solomon SDS. A clinician's guide to tissue Doppler imaging. *Circulation* 2006;**113**:e396–8.
93. Cardim N, Longo S, Ferreira T, Pereira A, Gouveia A, Reis RP et al. Tissue Doppler imaging assessment of long axis left ventricular function in hypertensive patients with concentric left ventricular hypertrophy: differential diagnosis with hypertrophic cardiomyopathy. *Rev Port Cardiol* 2002;**21**:709–40.
94. Oki T, Mishiyo Y, Yamada H, Onose Y, Matsuoka M, Wakatsuki T et al. Detection of left ventricular regional relaxation abnormalities and asynchrony in patients with hypertrophic cardiomyopathy with the use of tissue Doppler imaging. *Am Heart J* 2000;**139**:497–502.
95. McMahon CJ. Characterization of left ventricular diastolic function by tissue Doppler imaging and clinical status in children with hypertrophic cardiomyopathy. *Circulation* 2004;**109**:1756–62.
96. Bayrak F, Kahveci G, Mutlu B, Sonmez K, Degertekin M. Tissue Doppler imaging to predict clinical course of patients with hypertrophic cardiomyopathy. *Eur J Echocardiogr* 2008;**9**:278–83.
97. D'Andrea A. Prognostic value of intra-left ventricular electromechanical asynchrony in patients with mild hypertrophic cardiomyopathy compared with power athletes * Commentary. *Br J Sports Med* 2006;**40**:244–50. discussion 244–50.
98. Edvardsen T. Quantitative assessment of intrinsic regional myocardial deformation by Doppler strain rate echocardiography in humans: validation against three-dimensional tagged magnetic resonance imaging. *Circulation* 2002;**106**:50–6.
99. Sengupta PP, Mehta V, Arora R, Mohan JC, Khandheria BK. Quantification of regional nonuniformity and paradoxical intramural mechanics in hypertrophic cardiomyopathy by high frame rate ultrasound myocardial strain mapping. *J Am Soc Echocardiogr* 2005;**18**:737–42.
100. Yang H, Sun JP, Lever HM, Popovic ZB, Drinko JK, Greenberg NL et al. Use of strain imaging in detecting segmental dysfunction in patients with hypertrophic cardiomyopathy. *J Am Soc Echocardiogr* 2003;**16**:233–9.
101. Amundsen BH, Helle-Valle T, Edvardsen T, Torp H, Crosby J, Lyseggen E et al. Non-invasive myocardial strain measurement by speckle tracking echocardiography. *J Am Coll Cardiol* 2006;**47**:789–93.
102. Serrì K, Reant P, Lafitte M, Berhouet M, Le Bouffes V, Roudaut R et al. Global and regional myocardial function quantification by two-dimensional strain. *J Am Coll Cardiol* 2006;**47**:1175–81.
103. Carasso S, Yang H, Woo A, Vannan MA, Jamorski M, Wigle ED et al. Systolic myocardial mechanics in hypertrophic cardiomyopathy: novel concepts and implications for clinical status. *J Am Soc Echocardiogr* 2008;**21**:675–83.
104. Nagueh SF. Tissue Doppler imaging predicts the development of hypertrophic cardiomyopathy in subjects with subclinical disease. *Circulation* 2003;**108**:395–8.
105. Thaman R. Prevalence and clinical significance of systolic impairment in hypertrophic cardiomyopathy. *Heart* 2005;**91**:920–5.
106. Popović ZB, Kwon DH, Mishra M, Buakhamsri A, Greenberg NL, Thamilarasan M et al. Association between regional ventricular function and myocardial fibrosis in hypertrophic cardiomyopathy assessed by speckle tracking echocardiography and delayed hyperenhancement magnetic resonance imaging. *J Am Soc Echocardiogr* 2008;**21**:1299–305.
107. Saito M, Okayama H, Yoshii T, Higashi H, Morioka H, Hiasa G et al. Clinical significance of global two-dimensional strain as a surrogate parameter of myocardial fibrosis and cardiac events in patients with hypertrophic cardiomyopathy. *Eur Heart J Cardiovasc Imaging* 2012;**13**:617–23.
108. Pacileo G, Baldini L, Limongelli G, Di Salvo G, Iacomino M, Capogrosso C et al. Prolonged left ventricular twist in cardiomyopathies: a potential link between systolic and diastolic dysfunction. *Eur J Echocardiogr* 2011;**12**:841–9.
109. Ennis DB, Epstein FH, Kellman P, Fananapazir L, McVeigh ER, Arai AE. Assessment of regional systolic and diastolic dysfunction in familial hypertrophic cardiomyopathy using MR tagging. *Magn Reson Med* 2003;**50**:638–42.

110. Kim YJ, Choi BW, Hur J, Lee H-J, Seo JS, Kim TH et al. Delayed enhancement in hypertrophic cardiomyopathy: comparison with myocardial tagging MRI. *J Magn Reson Imaging* 2008;**27**:1054–60.
111. Shirani J, Dilsizian V. Nuclear cardiac imaging in hypertrophic cardiomyopathy. *J Nucl Cardiol* 2011;**18**:123–34.
112. Spindler M, Saupe KW, Christe ME, Sweeney HL, Seidman CE, Seidman JG et al. Diastolic dysfunction and altered energetics in the alphaMHC403/+ mouse model of familial hypertrophic cardiomyopathy. *J Clin Invest* 1998;**101**:1775–83.
113. Ohsato K, Shimizu M, Sugihara N, Konishi K, Takeda R. Histopathological factors related to diastolic function in myocardial hypertrophy. *Jpn Circ J* 1992;**56**:325–33.
114. Rakowski H, Carasso S. Quantifying diastolic function in hypertrophic cardiomyopathy: the ongoing search for the Holy Grail. *Circulation* 2007;**116**:2662–5.
115. Maron BJ, Ferrans VJ, Henry VL, Clark CE, Redwood DR, Roberts WC et al. Differences in distribution of myocardial abnormalities in patients with obstructive and nonobstructive asymmetric septal hypertrophy (ASH): light and electron microscopic findings. *Circulation* 1974;**50**:436–46.
116. Nishimura RA, Appleton CP, Redfield MM, Lstrup DM, Holmes DR, Tajik AJ. Non-invasive Doppler echocardiographic evaluation of left ventricular filling pressures in patients with cardiomyopathies: a simultaneous Doppler echocardiographic and cardiac catheterization study. *J Am Coll Cardiol* 1996;**28**:1226–33.
117. Nagueh SF, Lakkis NM, Middleton KJ, Spencer WH, Zoghbi WA, Quinones MA. Doppler estimation of left ventricular filling pressures in patients with hypertrophic cardiomyopathy. *Circulation* 1999;**99**:254–61.
118. Geske JB, Sorajja P, Nishimura RA, Ommen SR. Evaluation of left ventricular filling pressures by Doppler echocardiography in patients with hypertrophic cardiomyopathy: correlation with direct left atrial pressure measurement at cardiac catheterization. *Circulation* 2007;**116**:2702–8.
119. Nagueh SF, Appleton CP, Gillebert TC, Marino PN, Oh JK, Smiseth OA et al. Recommendations for the evaluation of left ventricular diastolic function by echocardiography. *Eur J Echocardiogr* 2008;**10**:165–93.
120. Olivetto I, Cecchi F, Casey SA, Dolara A, Traverse JH, Maron BJ. Impact of atrial fibrillation on the clinical course of hypertrophic cardiomyopathy. *Circulation* 2001;**104**:2517–24.
121. Yang H, Woo A, Monakier D, Jamorski M, Fedwick K, Wigle ED et al. Enlarged left atrial volume in hypertrophic cardiomyopathy: a marker for disease severity. *J Am Soc Echocardiogr* 2005;**18**:1074–82.
122. Paraskevaidis IA, Panou F, Papadopoulos C, Farmakis D, Parissis J, Ikonomidis I et al. Evaluation of left atrial longitudinal function in patients with hypertrophic cardiomyopathy: a tissue Doppler imaging and two-dimensional strain study. *Heart* 2009;**95**:483–9.
123. Nagueh SF, Lakkis NM, Middleton KJ, Killip D, Zoghbi WA, Quinones MA et al. Changes in left ventricular filling and left atrial function six months after nonsurgical septal reduction therapy for hypertrophic obstructive cardiomyopathy. *J Am Coll Cardiol* 1999;**34**:1123–8.
124. Anwar AM, Soliman O II, Nemes A, Geleijnse ML, Cate ten FJ. An integrated approach to determine left atrial volume, mass and function in hypertrophic cardiomyopathy by two-dimensional echocardiography. *Int J Cardiovasc Imaging* 2007;**24**:45–52.
125. Roşca M, Popescu BA, Beladan CC, Călin A, Muraru D, Popa EC et al. Left atrial dysfunction as a correlate of heart failure symptoms in hypertrophic cardiomyopathy. *J Am Soc Echocardiogr* 2010;**23**:1090–8.
126. Severino S, Caso P, Galderisi M, De Simone L, Petrocchi A, de Divitiis O et al. Use of pulsed Doppler tissue imaging to assess regional left ventricular diastolic dysfunction in hypertrophic cardiomyopathy. *Am J Cardiol* 1998;**82**:1394–8.
127. Matsumura Y, Elliott PM, Virdee MS, Sorajja P, Doi Y, McKenna WJ. Left ventricular diastolic function assessed using Doppler tissue imaging in patients with hypertrophic cardiomyopathy: relation to symptoms and exercise capacity. *Heart* 2002;**87**:247–51.
128. Carasso S, Yang H, Woo A, Jamorski M, Wigle ED, Rakowski H. Diastolic myocardial mechanics in hypertrophic cardiomyopathy. *J Am Soc Echocardiogr* 2010;**23**:164–71.
129. Boonyasirinant T, Rajiah P, Setser RM, Lieber ML, Lever HM, Desai MY et al. Aortic stiffness is increased in hypertrophic cardiomyopathy with myocardial fibrosis. *J Am Coll Cardiol* 2009;**54**:255–62.
130. Austin BA, Popovic ZB, Kwon DH, Thamilarasan M, Boonyasirinant T, Flamm SD et al. Aortic stiffness independently predicts exercise capacity in hypertrophic cardiomyopathy: a multimodality imaging study. *Heart* 2010;**96**:1303–10.
131. Bonow RO, Dilsizian V, Rosing DR, Maron BJ, Bacharach SL, Green MV. Verapamil-induced improvement in left ventricular diastolic filling and increased exercise tolerance in patients with hypertrophic cardiomyopathy: short- and long-term effects. *Circulation* 1985;**72**:853–64.
132. Cannon RO, Rosing DR, Maron BJ, Leon MB, Bonow RO, Watson RM et al. Myocardial ischemia in patients with hypertrophic cardiomyopathy: contribution of inadequate vasodilator reserve and elevated left ventricular filling pressures. *Circulation* 1985;**71**:234–43.
133. Dilsizian V, Bonow RO, Epstein SE, Fananapazir L. Myocardial ischemia detected by thallium scintigraphy is frequently related to cardiac arrest and syncope in young patients with hypertrophic cardiomyopathy. *J Am Coll Cardiol* 1993;**22**:796–804.
134. Basso C. Hypertrophic cardiomyopathy and sudden death in the young: pathologic evidence of myocardial ischemia. *Hum Pathol* 2000;**31**:988–98.
135. Schwartzkopff B, Mundhenke M, Strauer BE. Alterations of the architecture of sub-endothelial arterioles in patients with hypertrophic cardiomyopathy and impaired coronary vasodilator reserve: a possible cause for myocardial ischemia. *J Am Coll Cardiol* 1998;**31**:1089–96.
136. McKenna WJ, Behr ER. Hypertrophic cardiomyopathy: management, risk stratification, and prevention of sudden death. *Heart* 2002;**87**:169–76.
137. Cortigiani L, Rigo F, Gherardi S, Galderisi M, Sicari R, Picano E. Prognostic implications of coronary flow reserve on left anterior descending coronary artery in hypertrophic cardiomyopathy. *Am J Cardiol* 2008;**102**:1718–23.
138. Lazzeroni E, Picano E, Dodi C, Morozzi L, Chiriatto GP, Lu C et al. Dipyridamole echocardiography for diagnosis of coexistent coronary artery disease in hypertrophic cardiomyopathy. Echo-Persantine International Cooperative (EPIC) Study Group—subproject hypertrophic cardiomyopathy. *Am J Cardiol* 1995;**75**:810–3.
139. Sicari R, Nihoyannopoulos P, Evangelista A, Kasprzak J, Lancellotti P, Poldermans D et al. Stress Echocardiography Expert Consensus Statement—executive summary: European Association of Echocardiography (EAE) (a registered branch of the ESC). *Eur Heart J* 2008;**30**:278–89.
140. Peteiro J, Bouzas-Mosquera A, Fernandez X, Monserrat L, Pazos P, Estevez-Loureiro R et al. Prognostic value of exercise echocardiography in patients with hypertrophic cardiomyopathy. *J Am Soc Echocardiogr* 2012;**25**:182–9.
141. Knaapen P, van Dockum WG, Götte MJ, Broeze KA, Kuijer JP, Zwanenburg JJ et al. Regional heterogeneity of resting perfusion in hypertrophic cardiomyopathy is related to delayed contrast enhancement but not to systolic function: a PET and MRI study. *J Nucl Cardiol* 2006;**13**:660–7.
142. O'Gara PT, Bonow RO, Maron BJ, Damske BA, Van Lingen A, Bacharach SL et al. Myocardial perfusion abnormalities in patients with hypertrophic cardiomyopathy: assessment with thallium-201 emission computed tomography. *Circulation* 1987;**76**:1214–23.
143. Cannon RO, Dilsizian V, O'Gara PT, Udelsom JE, Tucker E, Panza JA et al. Impact of surgical relief of outflow obstruction on thallium perfusion abnormalities in hypertrophic cardiomyopathy. *Circulation* 1992;**85**:1039–45.
144. Chen J, Nagaraj H, Bhambhani P, Kliner DE, Soman P, Garcia EV et al. Effect of alcohol septal ablation in patients with hypertrophic cardiomyopathy on left-ventricular mechanical dyssynchrony as assessed by phase analysis of gated SPECT myocardial perfusion imaging. *Int J Cardiovasc Imaging* 2012;**28**:1375–84.
145. Camici P, Chiriatto G, Lorenzoni R, Bellina RC, Gistri R, Italiani G et al. Coronary vasodilation is impaired in both hypertrophied and nonhypertrophied myocardium of patients with hypertrophic cardiomyopathy: a study with nitrogen-13 ammonia and positron emission tomography. *J Am Coll Cardiol* 1991;**17**:879–86.
146. Olivetto I, Cecchi F, Camici PG. Coronary microvascular dysfunction and ischemia in hypertrophic cardiomyopathy. Mechanisms and clinical consequences. *Ital Heart J* 2004;**5**:572–80.
147. Choudhury L, Rosen SD, Lefroy DC, Nihoyannopoulos P, Oakley CM, Camici PG. Myocardial beta adrenoceptor density in primary and secondary left ventricular hypertrophy. *Eur Heart J* 1996;**17**:1703–9.
148. Choudhury LL, Elliott PP, Rimoldi OO, Ryan MM, Lammertsma AAA, Boyd HH et al. Transmural myocardial blood flow distribution in hypertrophic cardiomyopathy and effect of treatment. *Basic Res Cardiol* 1999;**94**:49–59.
149. Bourassa MG, Butnaru A, Lespérance J, Tardif J-C. Symptomatic myocardial bridges: overview of ischemic mechanisms and current diagnostic and treatment strategies. *J Am Coll Cardiol* 2003;**41**:351–9.
150. Schwarz ER, Klues HG, Dahl vom J, Klein I, Krebs W, Hanrath P. Functional characteristics of myocardial bridging. A combined angiographic and intracoronary Doppler flow study. *Eur Heart J* 1997;**18**:434–42.
151. Schwarz ER, Klues HG, Dahl vom J, Klein I, Krebs W, Hanrath P. Functional, angiographic and intracoronary Doppler flow characteristics in symptomatic patients with myocardial bridging: effect of short-term intravenous beta-blocker medication. *J Am Coll Cardiol* 1996;**27**:1637–45.
152. Basso C, Thiene G, Mackey-Bojack S, Frigo AC, Corrado D, Maron BJ. Myocardial bridging, a frequent component of the hypertrophic cardiomyopathy phenotype, lacks systematic association with sudden cardiac death. *Eur Heart J* 2009;**30**:1627–34.
153. Schroeder S, Achenbach S, Bengel F, Burgstahler C, Cademartiri F, de Feyter P et al. Cardiac computed tomography: indications, applications, limitations, and training requirements: report of a writing group deployed by the Working Group Nuclear Cardiology and Cardiac CT of the European Society of Cardiology and the European Council of Nuclear Cardiology. *Eur Heart J* 2008;**29**:531–56.
154. Taylor AJ, Cerqueira M, Hodgson JM, Mark D, Min J, O'Gara P et al. ACCF/SCCT/ACR/AHA/ASE/ASNC/NASCI/SCAI/SCMR 2010 Appropriate Use Criteria for

- Cardiac Computed Tomography: a report of the American College of Cardiology Foundation Appropriate Use Criteria Task Force, the Society of Cardiovascular Computed Tomography, the American College of Radiology, the American Heart Association, the American Society of Echocardiography, the American Society of Nuclear Cardiology, the North American Society for Cardiovascular Imaging, the Society for Cardiovascular Angiography and Interventions, and the Society for Cardiovascular Magnetic Resonance. *Circulation* 2010;**122**:e525–55.
155. Menke J, Unterberg-Buchwald C, Staab W, Sohns JM, Hosseini ASA, Schwarz A. Head-to-head comparison of prospectively triggered vs retrospectively gated coronary computed tomography angiography: meta-analysis of diagnostic accuracy, image quality, and radiation dose. *Am Heart J* 2013;**165**:154–63.e3.
 156. Bamberg F, Sommer WH, Hoffmann V, Achenbach S, Nikolaou K, Conen D et al. Meta-analysis and systematic review of the long-term predictive value of assessment of coronary atherosclerosis by contrast-enhanced coronary computed tomography angiography. *J Am Coll Cardiol* 2011;**57**:2426–36.
 157. Nakanishi R, Park HB, Arsanjani R, Berman DS, Min JK. Coronary CT angiography can be used as a substitute for coronary angiography in patients with significant LV dysfunction. *Prog Cardiovasc Dis* 2013;**55**:498–503.
 158. Leschka S, Koepfli P, Husmann L, Plass A, Vachenaue R, Gaemperli O et al. Myocardial bridging: depiction rate and morphology at CT coronary angiography—comparison with conventional coronary angiography. *Radiology* 2008;**246**:754–62.
 159. Ma E-S, Ma G-L, Yu H-W, Wu W, Li K. Assessment of myocardial bridge and mural coronary artery using ECG-gated 256-slice CT angiography: a retrospective study. *TheScientificWorld J* 2013;**2013**:947876, 6 pages.
 160. Sundaram B, Patel S, Bogot N, Kazerooni EA. Anatomy and terminology for the interpretation and reporting of cardiac MDCT: part 1, structured report, coronary calcium screening, and coronary artery anatomy. *AJR Am J Roentgenol* 2009;**192**:574–83.
 161. Jung WJ, Sieverding L, Breuer J, Hoess T, Widmaier S, Schmidt O et al. ³¹P NMR spectroscopy detects metabolic abnormalities in asymptomatic patients with hypertrophic cardiomyopathy. *Circulation* 1998;**97**:2536–42.
 162. Crilley JG, Boehm EA, Blair E, Rajagopalan B, Blamire AM, Styles P et al. Hypertrophic cardiomyopathy due to sarcomeric gene mutations is characterized by impaired energy metabolism irrespective of the degree of hypertrophy. *J Am Coll Cardiol* 2003;**41**:1776–82.
 163. Zhao C, Shuke N, Okizaki A, Yamamoto W, Sato J, Ishikawa Y et al. Comparison of myocardial fatty acid metabolism with left ventricular function and perfusion in cardiomyopathies: by ¹²³I-BMIPP SPECT and ^{99m}Tc-tetrofosmin electrocardiographically gated SPECT. *Ann Nucl Med* 2003;**17**:541–8.
 164. Amano Y, Kumita S, Takayama M, Kumazaki T. Comparison of contrast-enhanced MRI with iodine-123 BMIPP for detection of myocardial damage in hypertrophic cardiomyopathy. *AJR Am J Roentgenol* 2005;**185**:312–8.
 165. Shiba N, Kagaya Y, Ishide N, Otani H, Takeyama D, Yamane Y et al. Heterogeneity of myocardial fluoro-18 2-deoxyglucose uptake in patients with apical hypertrophic cardiomyopathy. *Jpn Circ J* 1997;**61**:223–30.
 166. Schäfers MM, Dutka DD, Rhodes CGC, Lammertsma AAA, Hermansen FF, Schober OO et al. Myocardial presynaptic and postsynaptic autonomic dysfunction in hypertrophic cardiomyopathy. *Circ Res* 1998;**82**:57–62.
 167. Zhao C, Shuke N, Yamamoto W, Okizaki A, Sato J, Ishikawa Y et al. Comparison of cardiac sympathetic nervous function with left ventricular function and perfusion in cardiomyopathies by (123I)-MIBG SPECT and (99mTc)-tetrofosmin electrocardiographically gated SPECT. *J Nucl Med* 2001;**42**:1017–24.
 168. Matsunari I, Aoki H, Nomura Y, Takeda N, Chen WP, Taki J et al. Iodine-123 metaiodobenzylguanidine imaging and carbon-11 hydroxyephedrine positron emission tomography compared in patients with left ventricular dysfunction. *Circ Cardiovasc Imaging* 2010;**3**:595–603.
 169. Pacileo G, De Cristofaro M, Russo MG, Sarubbi B, Pisacane C, Calabro R. Hypertrophic cardiomyopathy in pediatric patients: effect of verapamil on regional and global left ventricular diastolic function. *Can J Cardiol* 2000;**16**:146–52.
 170. Sherrid MV, Shetty A, Winson G, Kim B, Musat D, Alviar CL et al. Treatment of obstructive hypertrophic cardiomyopathy symptoms and gradient resistant to first-line therapy with β -blockade or verapamil. *Circ Heart Fail* 2013;**6**:694–702.
 171. Marian AJ. Experimental therapies in hypertrophic cardiomyopathy. *J Cardiovasc Trans Res* 2009;**2**:483–92.
 172. Bonow RO, Ostrow HG, Rosing DR, Cannon RO, Lipson LC, Maron BJ et al. Effects of verapamil on left ventricular systolic and diastolic function in patients with hypertrophic cardiomyopathy: pressure-volume analysis with a nonimaging scintillation probe. *Circulation* 1983;**68**:1062–73.
 173. Marwick TH, Stewart WJ, Lever HM, Lytle BW, Rosenkranz ER, Duffy CI et al. Benefits of intraoperative echocardiography in the surgical management of hypertrophic cardiomyopathy. *J Am Coll Cardiol* 1992;**20**:1066–72.
 174. Morrow AG, Reitz BA, Epstein SE, Henry WL, Conkle DM, Itsoit SB et al. Operative treatment in hypertrophic subaortic stenosis. Techniques, and the results of pre and postoperative assessments in 83 patients. *Circulation* 1975;**52**:88–102.
 175. Sasson Z, Prieur T, Skrobik Y, Fulop JC, Williams WG, Henderson MA et al. Aortic regurgitation: a common complication after surgery for hypertrophic obstructive cardiomyopathy. *J Am Coll Cardiol* 1989;**13**:63–7.
 176. Harrigan CJ, Appelbaum E, Maron BJ, Buross JL, Gibson CM, Lesser JR et al. Significance of papillary muscle abnormalities identified by cardiovascular magnetic resonance in hypertrophic cardiomyopathy. *Am J Cardiol* 2008;**101**:668–73.
 177. Kwon DH, Setser RM, Thamilarasan M, Popovic ZV, Smedira NG, Schoenhagen P et al. Abnormal papillary muscle morphology is independently associated with increased left ventricular outflow tract obstruction in hypertrophic cardiomyopathy. *Heart* 2008;**94**:1295–301.
 178. Minakata K, Dearani JA, Nishimura RA, Maron BJ, Danielson GK. Extended septal myectomy for hypertrophic obstructive cardiomyopathy with anomalous mitral papillary muscles or chordae. *J Thorac Cardiovasc Surg [Internet]* 2004;**127**:481–9.
 179. Maron MS. Clinical utility of cardiovascular magnetic resonance in hypertrophic cardiomyopathy. *J Cardiovasc Magn Reson* 2012;**14**:13.
 180. Hundley WG, Bluemke DA, Finn JP, Flamm SD, Fogel MA, Friedrich MG et al. ACCF/ACR/AHA/NASCI/SCMR 2010 expert consensus document on cardiovascular magnetic resonance. *J Am Coll Cardiol* 2010;**55**:2614–62.
 181. Faber L, Ziemssen P, Seggewiss H. Targeting percutaneous transluminal septal ablation for hypertrophic obstructive cardiomyopathy by intraprocedural echocardiographic monitoring. *J Am Soc Echocardiogr* 2000;**13**:1074–9.
 182. Monakier D, Horlick E, Ross J, Woo A, Rakowski H, Schwartz L et al. Intracoronary myocardial contrast echocardiography in a patient with drug refractory hypertrophic obstructive cardiomyopathy revealing extensive myocardium at risk for infarction with alcohol septal ablation. *J Invasive Cardiol* 2004;**16**:482–4.
 183. Lothar F, Seggewiss H, Welgea D, Fassbender D, Schmidta HK, Gleichmann U et al. Echo-guided percutaneous septal ablation for symptomatic hypertrophic obstructive cardiomyopathy: 7 years of experience. *Eur J Echocardiogr* 2004;**5**:347–55.
 184. Flores-Ramirez R, Lakkis NM, Middleton KJ, Killip D, He ZX, Verani MS et al. Echocardiographic insights into the mechanisms of relief of left ventricular outflow tract obstruction after nonsurgical septal reduction therapy in patients with hypertrophic obstructive cardiomyopathy. *J Am Coll Cardiol* 2001;**37**:208–14.
 185. Lakkis NM, Nagueh SF, Kleiman NS, Killip D, He ZX, Verani MS et al. Echocardiography-guided ethanol septal reduction for hypertrophic obstructive cardiomyopathy. *Circulation* 1998;**98**:1750–5.
 186. Valeti US, Nishimura RA, Holmes DR, Araoz PA, Glockner JF, Breen JF et al. Comparison of surgical septal myectomy and alcohol septal ablation with cardiac magnetic resonance imaging in patients with hypertrophic obstructive cardiomyopathy. *J Am Coll Cardiol* 2007;**49**:350–7.
 187. van Dockum WG. Early onset and progression of left ventricular remodeling after alcohol septal ablation in hypertrophic obstructive cardiomyopathy. *Circulation* 2005;**111**:2503–8.
 188. van Dockum WG, Cate ten FJ, Berg ten JM, Beek AM, Twisk JWR, Vos J et al. Myocardial infarction after percutaneous transluminal septal myocardial ablation in hypertrophic obstructive cardiomyopathy: evaluation by contrast-enhanced magnetic resonance imaging. *J Am Coll Cardiol* 2004;**43**:27–34.
 189. Yuan J, Qiao S, Zhang Y, You S, Duan F, Hu F et al. Follow-up by cardiac magnetic resonance imaging in patients with hypertrophic cardiomyopathy who underwent percutaneous ventricular septal ablation. *Am J Cardiol* 2010;**106**:1487–91.
 190. van Dockum WG, Kuijper JPA, Gotte MJW, Cate ten FJ, Berg ten JM, Beek AM et al. Septal ablation in hypertrophic obstructive cardiomyopathy improves systolic myocardial function in the lateral (free) wall: a follow-up study using CMR tissue tagging and 3D strain analysis. *Eur Heart J* 2006;**27**:2833–9.
 191. Nieman K, Shapiro MD, Ferencik M, Nomura CH, Abbasa S, Hoffmann U et al. Reperfused myocardial infarction: contrast-enhanced 64-section CT in comparison to MR imaging 1. *Radiology* 2008;**247**:49–56.
 192. Tsai I-C, Lee W-L, Tsao C-R, Chang Y, Chen M-C, Lee T et al. Comprehensive evaluation of ischemic heart disease using MDCT. *AJR Am J Roentgenol* 2008;**191**:64–72.
 193. Members WC, Mark DB, Berman DS, Budoff MJ, Carr JJ, Gerber TC et al. ACCF/ACR/AHA/NASCI/SAIP/SCAI/SCCT 2010 expert consensus document on coronary computed tomographic angiography: a report of the American College of Cardiology Foundation Task Force on Expert Consensus Documents. *J Am Coll Cardiol* 2010;**55**:2663–99.
 194. Orakzai SH, Orakzai RH, Nasir K, Budoff MJ. Assessment of cardiac function using multidetector row computed tomography. *J Comput Assist Tomogr* 2006;**30**:555–63.
 195. Gerber BL. Characterization of acute and chronic myocardial infarcts by multidetector computed tomography: comparison with contrast-enhanced magnetic resonance. *Circulation* 2006;**113**:823–33.
 196. Aqel RA, Hage FG, Zohgbi GJ, Tabereaux PB, Lawson D, Heo J et al. Serial evaluations of myocardial infarct size after alcohol septal ablation in hypertrophic cardiomyopathy and effects of the changes on clinical status and left ventricular outflow pressure gradients. *Am J Cardiol* 2008;**101**:1328–33.

197. Thomson H, Fong W, Stafford W, Frenneaux M. Reversible ischaemia in hypertrophic cardiomyopathy. *Heart* 1995;**74**:220–3.
198. Posma JL, Posma JL, Blanksma PK, Blanksma PK, van der Wall EE, van der Wall EE et al. Effects of permanent dual chamber pacing on myocardial perfusion in symptomatic hypertrophic cardiomyopathy. *Heart* 1996;**76**:358–62.
199. Maron BJ, Seidman JG, Seidman CE. Proposal for contemporary screening strategies in families with hypertrophic cardiomyopathy. *J Am Coll Cardiol* 2004;**44**:2125–32.
200. Cardim N, Perrot A, Ferreira T et al. Usefulness of Doppler myocardial imaging for identification of mutation carriers of familial hypertrophic cardiomyopathy. *Am J Cardiol* 2002;**90**:128–32.
201. Nagueh SF, Bachinski LL, Meyer D, Hill R, Zoghbi WA, Tam JW et al. Tissue Doppler imaging consistently detects myocardial abnormalities in patients with hypertrophic cardiomyopathy and provides a novel means for an early diagnosis before and independently of hypertrophy. *Circulation* 2001;**104**:128–30.
202. Yiu KH, Atsma DE, Delgado V, Ng ACT, Witkowski TG, Ewe SH et al. Myocardial structural alteration and systolic dysfunction in preclinical hypertrophic cardiomyopathy mutation carriers. *PLoS ONE* 2012;**7**:e36115.
203. Forsey J, Benson L, Rozenblyum E, Friedberg MK, Mertens L. Early changes in apical rotation in genotype positive children with hypertrophic cardiomyopathy mutations without hypertrophic changes on two-dimensional imaging. *J Am Soc Echocardiogr* 2014;**27**:215–21.
204. Germans T, Wilde AAM, Dijkmans PA, Chai W, Kamp O, Pinto YM et al. Structural abnormalities of the inferoseptal left ventricular wall detected by cardiac magnetic resonance imaging in carriers of hypertrophic cardiomyopathy mutations. *J Am Coll Cardiol* 2006;**48**:2518–23.
205. Brouwer WPW, Germans TT, Head MCM, van der Velden JJ, Heymans MWM, Christians II et al. Multiple myocardial crypts on modified long-axis view are a specific finding in pre-hypertrophic HCM mutation carriers. *Eur Heart J Cardiovasc Imaging* 2012;**13**:292–7.
206. Gruner C, Chan RH, Crean A, Rakowski H, Rowin EJ, Care M et al. Significance of left ventricular apical-basal muscle bundle identified by cardiovascular magnetic resonance imaging in patients with hypertrophic cardiomyopathy. *Eur Heart J* 2014;**35**:2706–13.
207. Rowin EJ, Maron MS, Lesser JR, Maron BJ. CMR with late gadolinium enhancement in genotype positive–phenotype negative hypertrophic cardiomyopathy. *J Am Coll Cardiol Img* 2012;**5**:119–22.
208. Germans T, Rüssel IK, Götte MJ, Spreuwerberg MD, Doevevans PA, Pinto YM et al. How do hypertrophic cardiomyopathy mutations affect myocardial function in carriers with normal wall thickness? Assessment with cardiovascular magnetic resonance. *J Cardiovasc Magn Reson* 2010;**12**:13.
209. Maron BJ. Contemporary insights and strategies for risk stratification and prevention of sudden death in hypertrophic cardiomyopathy. *Circulation* 2010;**121**:445–56.
210. Harris KM. Prevalence, clinical profile, and significance of left ventricular remodeling in the end-stage phase of hypertrophic cardiomyopathy. *Circulation* 2006;**114**:216–25.
211. Spirito P, Bellone P, Harris KM, Bernabo P, Bruzzi P, Maron BJ. Magnitude of left ventricular hypertrophy and risk of sudden death in hypertrophic cardiomyopathy. *N Engl J Med* 2000;**342**:1778–85.
212. Elliott PM, Gimeno JR, Tome MT, Shah J, Ward D, Thaman R et al. Left ventricular outflow tract obstruction and sudden death risk in patients with hypertrophic cardiomyopathy. *Eur Heart J* 2006;**27**:1933–41.
213. Liu D, Niemann M, Hu K, Herrmann S, Störk S, Knop S et al. Echocardiographic evaluation of systolic and diastolic function in patients with cardiac amyloidosis. *Am J Cardiol* 2011;**108**:591–8.
214. Phelan D, Collier P, Thavendiranathan P, Popovic ZB, Hanna M, Plana JC et al. Relative apical sparing of longitudinal strain using two-dimensional speckle-tracking echocardiography is both sensitive and specific for the diagnosis of cardiac amyloidosis. *Heart* 2012;**98**:1442–8.
215. Rapezzi CC, Longhi SS, Milandri AA, Lorenzini MM, Gagliardi CC, Gallelli II et al. Cardiac involvement in hereditary transthyretin related amyloidosis. *Amyloid* 2012;**19**(Suppl 1):16–21.
216. Falk RH, Dubrey SW. Amyloid heart disease. *Prog Cardiovasc Dis* 2010;**52**:347–61.
217. Karamitsos TD, Piechnik SK, Baniyerasad SM, Fontana M, Ntusi NB, Ferreira VM et al. Noncontrast T₁ mapping for the diagnosis of cardiac amyloidosis. *J Am Coll Cardiol Imaging* 2013;**6**:488–97.
218. Kato TS. Discrimination of nonobstructive hypertrophic cardiomyopathy from hypertensive left ventricular hypertrophy on the basis of strain rate imaging by tissue Doppler ultrasonography. *Circulation* 2004;**110**:3808–14.
219. Rudolph A, Abdel-Aty H, Bohl S, Boyé P, Zagrosek A, Dietz R et al. Noninvasive detection of fibrosis applying contrast-enhanced cardiac magnetic resonance in different forms of left ventricular hypertrophy: relation to remodeling. *J Am Coll Cardiol* 2009;**53**:284–91.
220. O'Mahony C, Elliott P. Anderson-Fabry disease and the heart. *Prog Cardiovasc Dis* 2010;**52**:326–35.
221. Tafaneli L, Avierinos J-F, Thuny F, Pelissier J-F, Jacquier A, Renard S et al. [Mitochondrial cardiomyopathy in an adult: a case history]. *Arch Mal Coeur Vaiss* 2007;**100**:1021–4.
222. Bates MGD, Bourke JP, Giordano C, d'Amati G, Turnbull DM, Taylor RW. Cardiac involvement in mitochondrial DNA disease: clinical spectrum, diagnosis, and management. *Eur Heart J* 2012;**33**:3023–33.
223. Bates MGD, Hollingsworth KG, Newman JH, Jakovljevic DG, Blamire AM, MacGowan GA et al. Concentric hypertrophic remodelling and subendocardial dysfunction in mitochondrial DNA point mutation carriers. *Eur Heart J Cardiovasc Imaging* 2013;**14**:650–8.
224. Habib G, Charron P, Eicher J-C, Giorgi R, Donal E, Laperche T et al. Isolated left ventricular non-compaction in adults: clinical and echocardiographic features in 105 patients. Results from a French registry. *Eur J Heart Fail* 2011;**13**:177–85.
225. Jacquier A, Thuny F, Jop B, Giorgi R, Cohen F, Gaubert JY et al. Measurement of trabeculated left ventricular mass using cardiac magnetic resonance imaging in the diagnosis of left ventricular non-compaction. *Eur Heart J* 2010;**31**:1098–104.
226. Roberts AE, Allanson JE, Tartaglia M, Gelb BD. Noonan syndrome. *The Lancet* 2013;**381**:333–42.
227. Kawasaki T, Yamano M, Sakai C, Harimoto K, Miki S, Kamitani T et al. Diagnostic performance of ultrasonic tissue characterization for subendocardial ischaemia in patients with hypertrophic cardiomyopathy. *Eur Heart J Cardiovasc Imaging* 2013;**14**:790–6.
228. Pernot M, Couade M, Mateo P, Crozatier B, Fischmeister R, Tanter M. Real-time assessment of myocardial contractility using shear wave imaging. *J Am Coll Cardiol* 2011;**58**:65–72.