

ORIGINAL ARTICLE: CLINICAL

Association between Epstein-Barr virus and Hodgkin's lymphoma in Belgium: A pathological and virological studyMOUNIR TRIMÈCHE¹, CHRISTOPHE BONNET², SADOK KORBI¹,
JACQUES BONIVER³, & LAURENCE DE LEVAL³¹Department of Pathology, CHU Farhat-Hached of Sousse, Sousse, Tunisia, ²Department of Hematology, CHU Sart-Tilman, Liège, Belgium, and ³Department of Pathology CHU Sart-Tilman, Liège, Belgium

(Received 16 February 2007; revised 11 April 2007; accepted 19 April 2007)

Abstract

The association between Epstein-Barr virus (EBV) and classical Hodgkin's lymphoma (cHL) varies according to the geographic location. In this work we sought to characterize EBV involvement in a series of 111 cHL cases diagnosed in Belgium. The overall prevalence of EBV infection detected by *in situ* hybridization in Reed-Sternberg cells was 33%. EBV positivity correlated with older age at diagnosis (> 54 years; $p = 0.01$), mixed cellularity subtype ($p = 0.000001$), male gender ($p = 0.004$) and tended to be associated with higher clinical stage (III/IV; $p = 0.02$). The molecular features of the virus in EBV-positive cHL were studied by comparison with a series of reactive tonsils. A 30-bp deletion within the LMP-1 gene was in 15/28 (53.6%) EBV-positive cHL cases, and in 41.7% of reactive tonsil samples. This variant did not correlate with any clinical or pathological feature. The EBV strain was type A in all cHL and reactive samples.

Keywords: Epstein-Barr virus, Hodgkin's lymphoma, latent membrane protein-1 deletions, typing of EBV, polymerase chain reaction, *in situ* hybridization

Introduction

Classical Hodgkin's lymphoma (cHL) accounts for about one fourth of all lymphoma cases in European and North American populations [1]. The most characteristic epidemiological feature of cHL as seen in most Western populations is its bimodal age-incidence peak in early adulthood (15–34 years) and over 50 years [2].

Early suggestions that the Epstein-Barr virus (EBV) might be involved in the pathogenesis of cHL came from epidemiological and serological studies demonstrating an increased risk of cHL in patients with a history of infectious mononucleosis, and elevated antibody titers and altered antibody patterns against EBV antigens in patients with cHL [3,4]. A firm association was finally established by molecular demonstration of the presence of EBV DNA in the malignant Hodgkin- and Reed-Sternberg (HRS) cells in a significant proportion of

cHL cases, ranging on average from 22% to 52% [5–20] in Europe and North America, and from 61% to 100% in less developed countries [9,11,12, 21–26]. Moreover, Southern blot analysis has shown that HRS cells contain identical EBV episomes suggesting that EBV infection is an early event in tumor development [27]. Since EBV is capable of immortalizing B cells *in vitro*, these data have been interpreted by most observers as obvious evidence for a causative role of EBV in the pathogenesis of cHL [5,7,9,21,28,29], although the exact mechanisms involved are still unclear.

In EBV-positive cHL, infection of the tumor cells is characterized by a type II pattern of latency, i.e., expression of the EBV nuclear antigen (EBNA) -1, of the latent membrane proteins (LMP) -1 and 2, and of the EBV-encoded RNAs (EBERs). Expression of LMP-1 is of particular interest because it is considered to be the only viral oncogene with clear transforming properties when transfected into rodent

Correspondence: Laurence de Leval, Department of Pathology, CHU Sart-Tilman, B23, 4000 Liège, Belgium. Tel: +32-4-3662405. Fax: +32-4-3662919. E-mail: l.deleval@ulg.ac.be

fibroblast cells [30,31]. The product of LMP-1 gene with a 30-bp deletion identified in several cases of nasopharyngeal carcinomas (NPC), lymphomas and lymphoproliferative disorders [32–38] has a higher transforming capacity than the wild-type variant *in vitro* [32]. It has been suggested that the EBV harboring this deletion is associated with clinically and histologically more aggressive forms of cHL [32,34]. However, recent studies have found the 30-bp deletion similarly in reactive lymphoid tissues and EBV-associated tumors [11,23,39]. Another LMP-1 variant with a larger 69-bp deletion has also been reported in histologically aggressive cHL [33]. It has been suggested that this variant also harbors high transforming potential [40].

Two strain types of EBV (types A and B) defined on the basis of specific sequence variation within EBNA genes, differ in their biological and epidemiological properties. Type A virus is widespread among the healthy adult population. Infection with type B virus, a less potent transformer than type A [41], is endemic in Central Africa and has been found more frequently in non-Hodgkin's lymphomas and cHL in immunocompromized patients [42,43].

We have previously reported a high prevalence of EBV (70%) in cHL in Tunisia [26] similar to that observed in the developing countries, with a high association of EBV to extreme age groups and male patients, and a predominant prevalence of type A EBV carrying the 30-bp deletion in both cHL and healthy carriers [39].

The features of EBV-associated HL occurring in Belgium have not yet been investigated. The aim of the present study was to evaluate the prevalence and to delineate the characteristics of the association of EBV with cHL occurring in Belgian patients through the investigation of 111 cHL cases. The presence of EBV was assessed by EBER *in situ* hybridization (ISH) and LMP-1 gene deletions and genotype were investigated by polymerase chain reaction (PCR). The data were correlated with the demographical and clinico-pathological features. Results obtained for cHL cases were compared with those of EBV-positive healthy carriers.

Materials and methods

HL cases and controls group

Formalin- or Bouin-fixed paraffin-embedded blocks of 111 cases of cHL, diagnosed between 1989 and 2004, were retrieved from the files of the Department of Pathology of the CHU Sart-Tilman of Liège, Belgium. This pathology department collects all cases from the University Hospital and affiliated clinics and also from other regional hospitals; thus

the cases presented in this study are representative of the local adult and pediatric population. All cases were from patients with no history or signs of congenital and/or acquired immune deficiency.

For each case, diagnostic slides, comprising standard hematoxylin and eosin-stained sections and a panel of immunohistochemical stains (including at least staining for CD45, CD15, CD30, one pan-B and one pan-T antigen), were reviewed by two pathologists (MT and LdL). Established morphologic and immunophenotypic criteria were used for the diagnosis and subclassification of HL [44,45]. Clinical stage at presentation, available for 44 cHL cases, was established according to the Ann Arbor system [46]. Twenty-five reactive tonsils obtained from healthy persons were used as controls for EBV molecular typing.

In situ hybridization

ISH for detection of EBERs (EBER1 and 2) was performed using fluorescein-conjugated oligonucleotides probes (Dako, Glostrup, Denmark) and Dako ISH detection kit, as described previously [47]. A blue-black color in the nucleus was considered a positive reaction. A known EBV-positive neoplasm was used as positive control. All cases with EBER+ HRS cells were assessed as EBV+ cHL.

DNA extraction

DNA was extracted from paraffin-embedded tissues using the QIAamp DNA extraction kit (Qiagen GmbH, Hilden, Germany) according to the manufacturer's protocol. The presence of amplifiable DNA was assessed by amplification of a 281-bp fragment of the β -actin gene, as described [48].

Detection of LMP-1 gene deletions and EBV genotyping

PCR analysis of LMP-1 gene deletions and EBV genotyping were performed as described previously [39]. PCR analysis of the C-terminal domain of the LMP-1 gene was performed using two oligonucleotide primers flanking the site of the characteristic deletions: 5'-TAG-CGA-CTC-TGC-TGG-AAA-TG-3' and 5'-GTC-GTC-ATC-ATC-TCC-ACC-GG-3' [49]. EBV genotyping was performed by amplifying a strain-specific variation in EBNA-3C gene locus with the following primers: 5'-AGA-AGG-GGA-GCG-TGT-GTT-GT-3' and reverse 5'-GGC-TCG-TTT-TTG-ACG-TCG-GC-3' [50]. Using these methods, the amplified product of the undelated LMP-1 gene is 196 bp, and the products containing the 30-bp and 69-bp deleted variants are 166 bp 127 bp, respectively. The sizes of amplicons

are 153 bp for EBV type A and 246 bp for EBV type B. Neoplasms carrying undeleted and deleted variants and containing types A and B EBV were used as positive controls. A negative control without DNA was included for each PCR reaction.

Statistical analysis

Comparison of the distribution of categorical data between groups was made using chi-square and Fisher exact tests. A *p* value of 0.05 was chosen as the significance level. Logistic regression analysis was performed to identify independent factors correlating with EBV association.

Results

Demographic and pathological features

The demographic, histological, and clinical features are summarized in Table I. The ages of the cHL patients ranged from 8 to 88 years, with a median of 34 years. The age distribution of the cHL was bimodal, with two peaks of incidence occurring in young adults and elderly people [Figure 2(A)]. Only 7 of 111 patients (6%) were less than 15 years old. The male-to-female (M:F) ratio was 1.17:1. The most common histological subtype was nodular sclerosis (NS), accounting for 74.8% of cases, and the second most common subtype was mixed cellularity (MC), representing 17% of the cases. Nine cases of cHL could not be ascribed to a specific subtype of cHL. Clinical stage was available for 44

patients, 38.6% of them were diagnosed at clinical stage III/IV.

The reactive tonsils used as controls were removed from patients aged 3 to 62 years, (median, 22 years), and the M:F ratio was 1.09:1.

EBV in situ hybridization

EBERs ISH gave positive signals in HRS tumor cells in 37 of 111 (33.3%) cHL cases. In positive cases, EBERs were identified in virtually all HRS cells (Figure 1). A few scattered EBER-positive non-neoplastic lymphocytes were also observed in 11 cHL cases, of which 9 also harbored EBER-positive HRS cells.

Features of the association between EBER positivity and cHL are shown in Table I. The distribution of EBV-positive tumors was significantly associated with the age categories (*p*=0.04), indeed the frequency of EBV detection in cHL occurring in elderly patients (> 54 years; 50%) was significantly higher than those in the middle-aged group (15–54 years; 27.5%) and in the pediatric age group (14.3%). The EBV positivity rate was also higher in males than in females (45% versus 19.6%; *p*=0.004), in MC histological subtype than in NS group (84.2% versus 21.7%; *p*=0.000001), and in clinical stage III/IV at diagnosis than I/II (41.2% versus 11.1%; *p*=0.02).

Logistic regression analysis revealed that the relationships of histological subtypes, sex, and age with EBV association were independently significant (odds ratio were respectively 13.81, 95% confidence

Table I. Clinicopathological features of EBV-positive classical Hodgkin's lymphoma cases with and without LMP-1 gene deletion.

	Number of cases (% of all)	Prevalence of EBV in tumor cells		LMP-1 gene analysis		
		EBER-positive cases (%)	<i>p</i> value	LMP-1 DNA-positive cases	30-bp LMP-1 deletion (%)	<i>p</i> value
All cases	111	37 (33.3)		28	15 (53.5)	
Age (years)						
< 15	7 (6.3)	1 (14.3)	0.04	1	0 (0)	0.23
15–54	69 (62.7)	19 (27.5)		15	10 (66.7)	
> 54	34 (30.9)	17 (50)		12	5 (41.6)	
Gender						
Male	60 (54)	27 (45)	0.004	21	12 (57.1)	0.41
Female	51 (46)	10 (19.6)		7	3 (42.9)	
Histological subtype						
Nodular sclerosis	83 (74.8)	18 (21.7)	0.000001	14	9 (64.3)	0.11
Mixed cellularity	19 (17.1)	16 (84.2)		12	4 (33.3)	
Classical not classifiable	9 (8.1)	3 (33.3)		2	2 (100)	
Stage (Ann Arbor)						
I/II	27 (61.4)	3 (11.1)	0.02	2	0 (0)	0.14
III/IV	17 (38.6)	7 (41.2)		5	4 (80)	

interval (CI): 3.52–54.19; 3.75, CI: 1.31–10.73; 3.36, and CI: 1.18–9.56).

The age group analysis of EBV-positive and EBV-negative cHL [Figures 2(B–D)] showed that the

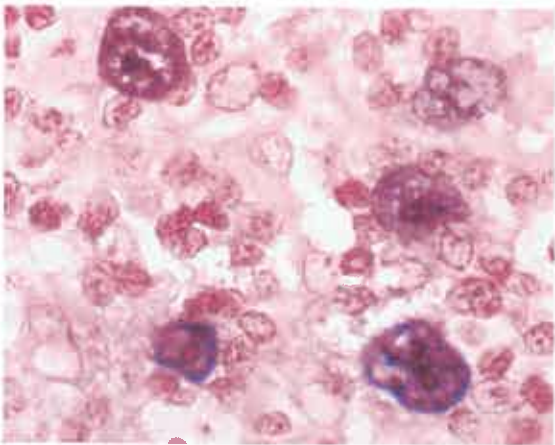

Figure 1. Epstein-Barr virus-encoded RNA (EBER) in situ hybridization showing a positive signal in nuclei of Hodgkin and Reed-Sternberg cells (Original magnification > 1000). (Please see colour online.)

distribution of EBV-positive cases appeared to be trimodal, especially in men; the first peak of frequency occurred in the 15–24 years age group, the second peak in the 35–44 years age group and the third peak in older patients (over 54 years). In contrast, the age distribution of EBV-negative cases appeared to be bimodal, especially in women. Furthermore, in young adult females EBV-positive cHL cases were rare as compared to older women ($p = 0.04$).

LMP-1 gene deletions

Amplifiable DNA assessed by positive beta-actin amplification, was obtained from 32 EBER-positive and 66 EBER-negative cHL specimens. No LMP-1 amplification product was observed in 4 EBER-positive cHL cases. Among 28 EBER-positive cHL cases successfully tested, 15/28 (53.6%) displayed the 30-bp LMP-1 gene deletion and 13/28 showed a wild-type LMP-1 gene configuration (Table II and Figure 3). No case with the 69-bp deletion was found. No significant correlation was found between the presence of the LMP-1 deletions and age, sex, histological subtype, or clinical stage at diagnosis

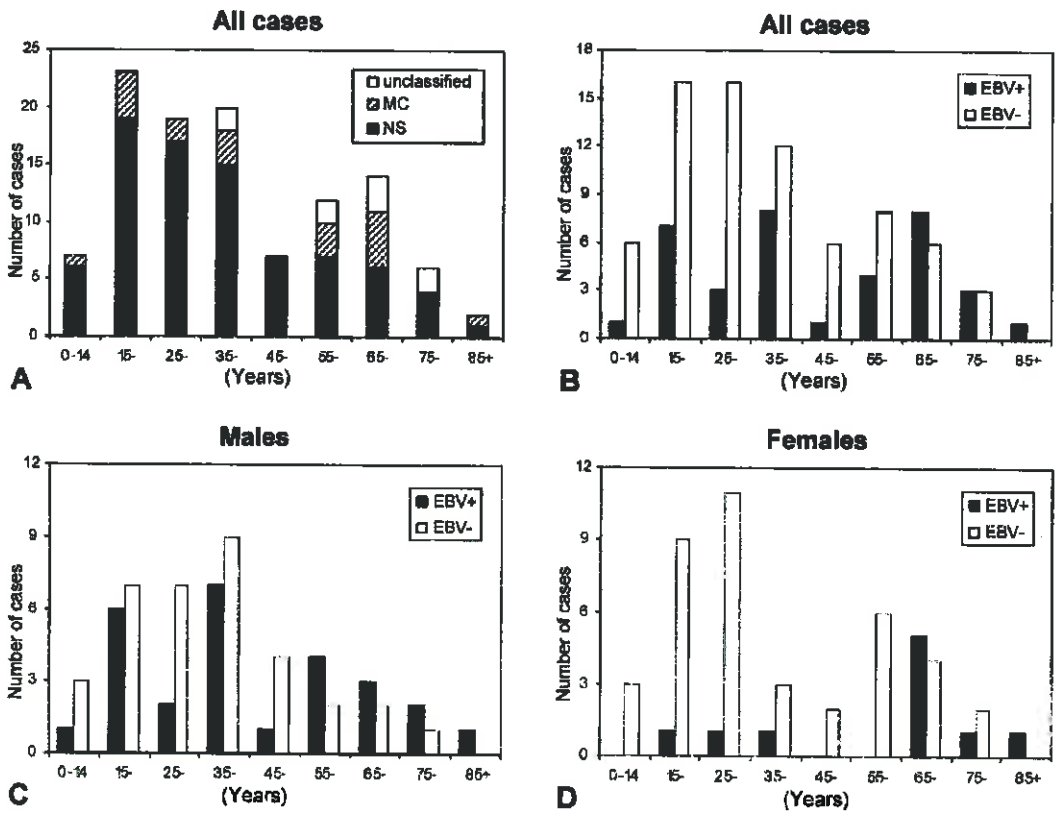

Figure 2. Age group distribution of all Belgian classical Hodgkin's lymphoma cases (A), and of EBV-positivity and EBV-negativity in all cases (B), in males (C) and females (D).

(Table I). LMP-1 DNA amplification was obtained from 16/66 cHL cases with EBER-negative HRS. The 30-bp LMP-1 gene deletion was detected in 6/16 (37.5%) cases, 9 cases (56.3%) showed the wild-type LMP-1 gene and one case (6.2%) displayed the 69-bp LMP-1 gene deletion.

Amplifiable DNA was obtained from 22/25 reactive tonsils. Amplified LMP-1 gene fragments were obtained in 12 of these (54.5%). The 30-bp deletion was found in 5/12 (41.7%) cases, while the remaining the 7 cases (48.3%) showed the wild-type LMP-1 gene configuration.

EBV strains

PCR analysis of the EBNA-3C gene to determine the strain type of EBV was successful in 30/32 EBV-positive cHL cases, 16/66 EBV-negative cHL cases and in 11 cases of reactive tonsils. In all of these cases

PCR amplification yielded a 153-bp fragment characteristic of type A. No type B EBV infection was found (Table II and Figure 4).

Discussion

Classical Hodgkin's lymphoma is characterized by heterogeneous clinical, histological and epidemiological features. It classically shows a bimodal age distribution curve with two incidence peaks occurring in childhood and older adult age groups in developing countries, and in young adult and older adult age groups in industrialized countries [2]. NS is the predominant histological subtype in industrialized countries and accounts for the young adult age incidence peak, whereas MC is relatively more frequent in children and older adults and therefore more common in developing countries [2].

In our study, the clinicopathological features and age distribution of the cHL cases from Belgium, characterized by two peaks of incidence in the early and late adulthood and a predominance of the NS subtype, were in accordance with the pattern described in other western countries.

The detection rate of EBV in tumor cells of tissues from patients with cHL varies according to the geographic location and/or the detection method [5,8-12,15-21,23-26,51-63]. Using EBER-ISH, currently considered as the gold standard method for in situ detection of EBV infection [64], we have detected EBV in HRS cells in 37 of 111 (33%) of cHL Belgian cases. This prevalence is at the lower end of the reported prevalence in European countries (26 to 52%) [5,7,12-20].

We have found that EBV positivity is higher in MC subtype compared to NS (84.2% versus 21.7%; $p=0.000001$), is in agreement with literature reports indicating a strong association between EBV and MC subtype in American [9,10] and

Table II. Prevalence of deletion in LMP-1 gene and EBV A and B types in Belgian classical Hodgkin's lymphoma and in EBV healthy carriers.

	Classical Hodgkin's lymphoma		Reactive tonsils	p value
	EBER+ HRS cells	EBER- HRS cells		
N=111	37	74	25	
Beta-actin+	32	66	22	
LMP-1+	28	16	12	
No deletion	13	9	7	0.72
30-bp deletion	15	6	5	
69-bp deletion	0	1	0	
EBNA-3C+	30	16	11	
Type A	30	16	11	
Type B	0	0	0	

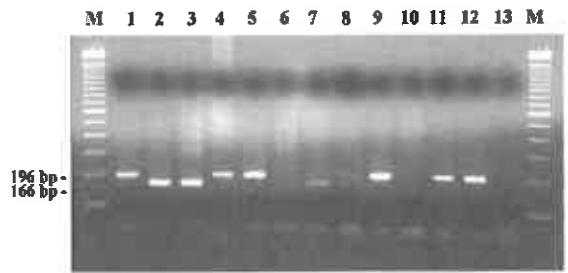

Figure 3. PCR analysis for LMP-1 deletions in representative cases of cHL. Lane M indicates the molecular weight marker (100-bp ladder) and lane 13 corresponds to the negative water control. In lanes 1, 4, 5, 8, 9, 11 and 12, a 196-bp product was observed, consistent with wild-type LMP-1; in lanes 2, 3 and 7, a 166-bp product was found, consistent with a 30-bp deletion. In lanes 6 and 10 no DNA was amplified.

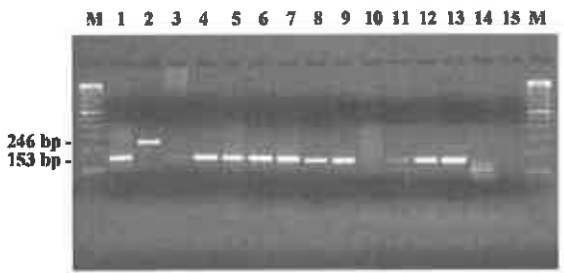

Figure 4. EBV subtyping by PCR analysis from EBNA-3C gene sequences. Lane M indicates the molecular weight marker (100-bp ladder) and lane 15 corresponds to the negative water control. Lanes 1 and 2 correspond to the EBV type A and type B controls, respectively. In lanes 3-9, 11-13, PCR generated a 153-bp product consistent with type A EBV; in lanes 10 and 14 no DNA was amplified.

most European populations [6–8,13,14,16,18–20, 51,54,58,62,63,65] and in contrast with most developing countries where all histological subtypes appear to be strongly associated with EBV [9,21,23,66].

In the present series of cHL cases EBV prevalence in males was higher than in females (45% *versus* 19.6%). Many studies of cHL have found that males are more likely than females to have EBV-positive cHL [21,26,58,65,66]. As previously reported [13,66], our results showed that young adult females show a lower risk than males to have EBV-positive NS cHL; this observation might be explained by a possible protective role of female reproductive experience and hormones against the development of EBV-positive cHL [66].

Our study showed a significant correlation between EBV positivity and older patients compared with the other groups ($p=0.01$), consistent with literature reports [8,13,14,18,21,26,66,67]. The variation of EBV positivity with age, gender, and histological subtype in our series is also consistent with the multiple-etiology hypothesis [68], which states that the cause of cHL differs by age groups and that cHL can be divided into 4 “entities,” on the basis of age and EBV status. The first of these entities which is usually of MC subtype occurs in children and is thought to be associated with primary infection by EBV. Indeed, this pattern is very rare in our Belgian series as in other developed countries because primary EBV-infection is often delayed until adolescence and only 50% of children are seropositive at age 3–4 years in this country [69]. The second disease is also an EBV-associated entity related to the delayed primary EBV-infection and it accounts for a small incidence peak in the (young) adult age group 15–34 years; this pattern may explain the EBV-positive cases in age group 15–24 years of males patients observed in the current series [see Figure 2(C)]. The third entity is not EBV-associated cHL, this disease is usually NS subtype, affects males and females equally and accounts for the young adult age-incidence peak in developed countries; this form of cHL accounts for most of the cases in our series from Belgium. The fourth entity is EBV-associated cHL and predominantly affects older adults (> 54 years); it is mainly MC cHL, has a high male:female ratio, and shows less geographic variation. This entity might be related to EBV reactivation which may be induced by the reduction of immune function associated with ageing. This form of EBV-positive cHL is also present in older patients (> 54 years) in our Belgian series.

However, this model cannot easily explain the peak of EBV-positive cHL observed in Belgian men aged 35–44 years. It might be due to an early reactivation

of the EBV latent infection, which would be promoted by an unknown cofactor that remains to be determined.

With regard to clinical stage, our study showed a high rate of HRS EBV-positive cases in patients with advanced clinical stages III and IV (41%) compared to the group of stages I and II (11%; $p=0.02$). There are controversial reports in the literature regarding the relationship between EBV status and clinical stage in cHL. Some studies have reported a significant correlation between EBV and advanced clinical stages [13,51,56,65,70] whereas other studies failed to identify such a correlation [71]. The advanced stage disease of EBV-positive cHL cases contrasts in some studies with longer disease-free survival [55,57,65] or overall survival [62]. These controversial data might be explained by the age of patients included in these studies: indeed, as shown by Jarrett et al. [72], EBV associated cases in patients aged 16–34 years had a slight survival advantage as compared with EBV-negative cases, while among patients 50 years or older, EBV was significantly associated with much lower prognosis.

In the current study, molecular analysis of the LMP-1 gene revealed the presence of the LMP-1 variant with the 30-bp deletion in a significant fraction of Belgian cHL cases (53.5%) and healthy carriers (41.7%), although the difference was statistically nonsignificant. The LMP-1 variant with the 69-bp deletion was detected in only one case of HL with EBV-negative HRS cells. We could not find any correlation between the presence of the LMP-1 deletions and the histological subtype, age, sex and clinical stage. These findings indicate that the prevalence of EBV strain carrying LMP-1 deletions is comparable to that of EBV strain with full-length LMP-1 in Belgian cHL and general population which is to suggest that the prevalence of the LMP-1 deleted EBV variant in cHL is not affected by either the geographic location [11,23,39] or the clinicopathological characteristics of immunocompetent patients.

All Belgian cHL cases and EBV-positive healthy carriers analyzed in this study were associated with type A EBV. Our findings were identical to the type of distribution in immunocompetent patients with cHL reported previously [9,11,67]. It is well known that type-B EBV has a close association with cHL occurring in the context of HIV infection [42].

In conclusion, our results showed the presence of EBV in one third of Belgian cHL cases, more frequently in older patients, male individuals, and in tumors with mixed cellularity histological subtype. Type A EBV is the most frequent genotype in both cHL and EBV healthy carriers. The 30-bp LMP-1 gene deleted EBV variant strains associated with cHL.

did not correlate with clinicopathological parameters, likely reflecting the prevalence of this variant in the general population.

Acknowledgements

This work was supported by the Belgian National Fund for Scientific Research, Télévie, the Fonds Léon Frédéricq and the Centre AntiCancéreux près l'Université de Liège. Laurence de Leval is a senior research associate of the Belgian National Fund for Scientific Research.

References

1. IARC Cancer Base No. 5. GLOBOCAN 2000: Cancer Incidence, Mortality and Prevalence Worldwide, Version 1.0. Lyon: IARC Press; 2001.
2. Correa P, O'Connor GT. Epidemiologic patterns of Hodgkin's disease. *Int J Cancer* 1971;8:192-201.
3. Gutensohn N, Cole P. Childhood social environment and Hodgkin's disease. *N Engl J Med* 1981;304:135-140.
4. Mueller N, Evans A, Harris NL, Comstock GW, Jellum E, Magnus K, et al. Hodgkin's disease and Epstein-Barr virus. Altered antibody pattern before diagnosis. *N Engl J Med* 1989;320:689-695.
5. Herbst H, Dallenbach F, Hummel M, Niedobitek G, Pileri S, Muller-Lantzsch N, et al. Epstein-Barr virus latent membrane protein expression in Hodgkin and Reed-Sternberg cells. *Proc Natl Acad Sci USA* 1991;88:4766-4770.
6. Pallesen G, Hamilton-Dutoit SJ, Rowe M, Young LS. Expression of Epstein-Barr virus latent gene products in tumour cells of Hodgkin's disease. *Lancet* 1991;337:320-322.
7. Delsol G, Brousset P, Chital S, Rigal-Huguet F. Correlation of the expression of Epstein-Barr virus-latent membrane protein and in situ hybridization with biotinylated Bam HI-W probes in Hodgkin's disease. *Am J Pathol* 1992;140:247-253.
8. Khan G, Norton AJ, Slavin G. Epstein-Barr virus in Hodgkin disease relation to age and subtype. *Cancer* 1993;71:3124-3129.
9. Ambinder RF, Browning PJ, Lorenzana I, Leventhal BG, Cosenza H, Mann RB, et al. Epstein-Barr virus and childhood Hodgkin's disease in Honduras and the United States. *Blood* 1993;81:462-467.
10. Pinkus GS, Lones M, Shintaku IP, Said JW. Immunohistochemical detection of Epstein-Barr virus-encoded latent membrane protein in Reed-Sternberg cells and variants of Hodgkin's disease. *Mod Pathol* 1994;7:456-461.
11. Hayashi K, Chen WG, Chen YY, Bacchi MM, Bachi CE, Alvarenga M, et al. Deletion of Epstein-Barr virus latent membrane protein-1 gene in United States and Brazilian Hodgkin's disease and reactive lymphoid tissue: high frequency of a 30-bp deletion. *Hum Pathol* 1997;28:1408-1414.
12. Belkaid ML, Briere J, Djebbara Z, Beldjord K, Andrieu JM, Colonna P. Comparison of Epstein-Barr virus markers in Reed-Sternberg cells in adult Hodgkin's disease tissues from an industrialized and a developing country. *Leuk Lymphoma* 1995;17:163-168.
13. Enblad G, Sandvej K, Sundstrom C, Pallesen G, Glimelius B. Epstein-Barr virus distribution in Hodgkin's disease in an unselected Swedish population. *Acta Oncol* 1999;38:425-429.
14. Armstrong AA, Alexander FE, Cartwright R, Angus B, Krajewski AS, Wright DH, et al. Epstein-Barr virus and Hodgkin's disease: further evidence for the three disease hypothesis. *Leukemia* 1998;12:1272-1276.
15. Herbst H, Steinbrecher E, Niedobitek G, Young LS, Brooks L, Muller-Lantzsch N, et al. Distribution and phenotype of Epstein-Barr virus-harboring cells in Hodgkin's disease. *Blood* 1992;80:484-491.
16. Hummel M, Anagnostopoulos I, Dallenbach F, Korbjuhn P, Dimmler C, Stein H. EBV infection patterns in Hodgkin's disease and normal lymphoid tissue: expression and cellular localization of EBV gene products. *Br J Haematol* 1992;82:689-694.
17. Niedobitek G, Rowlands DC, Young LS, Herbst H, Williams A, Hall P, et al. Overexpression of p53 in Hodgkin's disease: lack of correlation with Epstein-Barr virus infection. *J Pathol* 1993;169:207-212.
18. Jarrett AF, Armstrong AA, Alexander E. Epidemiology of EBV and Hodgkin's lymphoma. *Ann Oncol* 1996;7 (Suppl 4): 5-10.
19. Macak J, Habanec B, Fabian P. Detection of Epstein-Barr virus in Hodgkin's lymphoma (patients in the Czech Republic). *Neoplasma* 2000;47:156-161.
20. Leoncini L, Spina D, Nyong'o A, Abinya O, Minacci C, Disanto A, et al. Neoplastic cells of Hodgkin's disease show differences in EBV expression between Kenya and Italy. *Int J Cancer* 1996;65:781-784.
21. Chang KL, Albuja PF, Chen YY, Johnson RM, Weiss LM. High prevalence of Epstein-Barr virus in the Reed-Sternberg cells of Hodgkin's disease occurring in Peru. *Blood* 1993;81:496-501.
22. Zarate-Osorno A, Roman LN, Kingma DW, Meneses-Garcia A, Jaffe ES. Hodgkin's disease in Mexico. Prevalence of Epstein-Barr virus sequences and correlations with histologic subtype. *Cancer* 1995;75:1360-1366.
23. Dirnhofer S, Angeles-Angeles A, Ortiz-Hidalgo C, Reyes E, Gredler E, Krugmann J, et al. High prevalence of a 30-base pair deletion in the Epstein-Barr virus (EBV) latent membrane protein 1 gene and of strain type B EBV in Mexican classical Hodgkin's disease and reactive lymphoid tissue. *Hum Pathol* 1999;30:781-787.
24. Weinreb M, Day PJ, Niggli F, Green EK, Nyong'o AO, Othieno-Abinya NA, et al. The consistent association between Epstein-Barr virus and Hodgkin's disease in children in Kenya. *Blood* 1996;87:3828-3836.
25. Kusuda M, Toriyama K, Kamidgo NO, Itakura H. A comparison of epidemiologic, histologic, and virologic studies on Hodgkin's disease in western Kenya and Nagasaki, Japan. *Am J Trop Med* 1998;59:801-807.
26. Korbi S, Trimeche M, Sriha B, Yacoubi MT, Hmissa S, Mokni M, et al. Epstein-Barr virus in Hodgkin's disease: the example of central Tunisia. *Ann Pathol* 2002;22:96-101.
27. Weiss LM, Movahed LA, Warnke RA, Sklar J. Detection of Epstein-Barr viral genomes in Reed-Sternberg cells of Hodgkin's disease. *N Engl J Med* 1989;320:502-506.
28. Weiss L, Strickler JG, Warnke PA, Purtilo DT, Sklar J. Epstein-Barr virus-DNA, in tissues of Hodgkin's disease. *Am J Pathol* 1987;129:86-91.
29. Vasef MA, Kamel OW, Chen YY, Medeiros LJ, Weiss LM. Detection of Epstein-Barr virus in multiple sites involved by Hodgkin's disease. *Am J Pathol* 1995;147:1408-1415.
30. Wang D, Liebowitz D, Kieff E. An EBV membrane protein expressed in immortalized lymphocytes transforms established rodent cells. *Cell* 1985;43:831-840.
31. Henderson S, Rowe M, Gregory C, Croom-Carter D, Wang F, Longnecker R, et al. Induction of bcl-2 expression by Epstein-Barr virus latent membrane protein 1 products infected B-cells from programmed cell death. *Cell* 1991;65:1107-1115.

32. Chen MI, Tsai CN, Liang CL, Shu CH, Huang CR, Sulitzeanu D, et al. Cloning and characterization of the latent membrane protein (LMP) of a specific Epstein-Barr virus variant derived from the nasopharyngeal carcinoma in the Taiwanese population. *Oncogene* 1992;7:2131-2140.
33. Knecht H, Bachmann E, Brousset P, Sandvej K, Nadal D, Bachmann F, et al. Deletions within the LMP-1 oncogene of Epstein-Barr virus are clustered in Hodgkin's disease and identical to those observed in nasopharyngeal carcinoma. *Blood* 1993;82:2937-2942.
34. Sandvej K, Peh SC, Andresen BS, Pallesen G. Identification of potential hot spots in the carboxy-terminal part of the Epstein-Barr virus (EBV) BNLF-1 gene in both malignant and benign EBV-associated diseases: high frequency of a 30-bp deletion in Malaysian and Danish peripheral T-cell lymphomas. *Blood* 1994;84:4053-4060.
35. Santon A, Martin C, Manzanal AI, Preciado MV, Bellas C. Paediatric Hodgkin's disease in Spain: association with Epstein-Barr virus strains carrying latent membrane protein-1 oncogene deletions and high frequency of dual infections. *Br J Haematol* 1998;103:129-136.
36. Kingma DW, Weiss WB, Jaffe ES, Kumar S, Frekko K, Raffeld M. Epstein-Barr virus latent membrane protein-1 oncogene deletions: correlations with malignancy in Epstein-Barr virus-associated lymphoproliferative disorders and malignant lymphomas. *Blood* 1996;88:242-251.
37. Bellas C, Santon A, Manzanal A, Campo E, Martin C, Acevedo A, et al. Pathological, immunological, and molecular features of Hodgkin's disease association with HIV infection. Comparison with ordinary Hodgkin's disease. *Am J Surg Pathol* 1996;20:1520-1524.
38. Dolcetti R, Zancai P, De Re P, Gloghini A, Bigoni B, Pivetta B, et al. Epstein-Barr virus strains with latent membrane protein-1 deletions: prevalence in the Italian population and high association with human immunodeficiency virus-related Hodgkin's disease. *Blood* 1997;89:1723-1731.
39. Trimeche M, Korbi S, Ziadi S, Amara K, Boniver J, de Leval L. Molecular characterization of Epstein-Barr virus associated with classical Hodgkin's lymphoma in Tunisia: prevalence of the LMP1 oncogene deletions and A and B viruses strains. *Ann Biol Clin* 2005;63:193-199.
40. Dolcetti R, Quata M, Gloghini A, De Re V, Zancai P, Cariani R, et al. Biologically relevant phenotypic changes and enhanced growth properties induced in B lymphocytes by an EBV strain derived from a histologically aggressive Hodgkin's disease. *Int J Cancer* 1999;80:240-249.
41. Rickinson AB, Young LS, Rowe M. Influence of the Epstein-Barr virus nuclear antigen EBNA 2 on the growth phenotype of virus-transformed B cells. *J Virol* 1987;61:1310-1317.
42. Boyle MJ, Vasak E, Tschuchnigg M, Turner JJ, Sculley T, Penny R, et al. Subtypes of Epstein-Barr virus (EBV) in Hodgkin's disease: association between R-type EBV and immunocompromise. *Blood* 1993;81:468-474.
43. Boyle MJ, Sewell WA, Sculley TB, Apolloni A, Turner JJ, Swanson CE, et al. Subtypes of Epstein-Barr virus in human immunodeficiency virus-associated non-Hodgkin lymphoma. *Blood* 1991;78:3004-3011.
44. Jaffe ES, Harris NL, Stein H, Vardiman JW. *Pathology and Genetics of Tumours of Haematopoietic and Lymphoid Tissues*. Lyon: IARC Press; 2001. 352 p.
45. Lukes RJ, Butler JJ. The pathology and nomenclature of Hodgkin's disease. *Cancer Research* 1966;26:1063-1083.
46. Carbone PP, Kaplan HS, Musshoff K, Smithers DW, Tubiana M. Report of the committee on Hodgkin's disease staging. *Cancer Res* 1966;31:1860-1861.
47. de Leval L, Vivario M, De Pricq B, Zhou Y, Boniver J, Harris NL, et al. Distinct clonal origin in two cases of Hodgkin's lymphoma variant of Richter's syndrome associated With EBV infection. *Am J Surg Pathol* 2004;28:679-686.
48. Edinger JW, Bonneville M, Scotet E, Houssaint E, Schumacher HR, Posnett DN. EBV gene expression not altered in rheumatoid synovia despite the presence of EBV antigen-specific T cell clones. *J Immunol* 1999;162:3694-3701.
49. Tacyildiz N, Cavdar AO, Ertem U, Oksal A, Kutluay L, Uluoglu O, et al. Unusually high frequency of a 69-bp deletion within the carboxy terminus of the LMP-1 oncogene of Epstein-Barr virus detected in Burkitt's lymphoma of Turkish children. *Leukemia* 1998;12:1796-1805.
50. Lin J-C, Lin SC, De BK, Chan WP, Ewart BI. Precision of genotyping of Epstein-Barr virus by polymerase chain reaction using three gene loci (EBNA-2, EBNA-3C, and EBER): predominance of type A virus associated with Hodgkin's disease. *Blood* 1993;81:3372-3381.
51. Weinreb M, Day PJ, Murray PG, Raafat F, Crocker J, Parkes SE, et al. Epstein-Barr virus (EBV) and Hodgkin's disease in children: incidence of EBV latent membrane protein in malignant cells. *J Pathol* 1992;168:365-369.
52. Brousset P, Rochoix P, Chinal S, Rubie H, Robert A, Delsol G. High incidence of Epstein-Barr virus detection in Hodgkin's disease and absence of detection in anaplastic large-cell lymphoma in children. *Histopathology* 1993;23:189-191.
53. Murray PG, Young LS, Rowe M, Crocker J. Immunohistochemical demonstration of the Epstein-Barr virus-encoded latent membrane protein in paraffin sections of Hodgkin's disease. *J Pathol* 1992;166:1-5.
54. Armstrong AA, Alexander FE, Paes RP, Morad NA, Gallagher A, Krajewski AS, et al. Association of Epstein-Barr virus with pediatric Hodgkin's disease. *Am J Pathol* 1993;142:1683-1688.
55. Glavina-Durdov M, Jakic-Razumovic J, Capkun V, Murray P. Assessment of the prognostic impact of the Epstein-Barr virus-encoded latent membrane protein-1 expression in Hodgkin's disease. *Br J Cancer* 2001;84:1227-1234.
56. Stark GL, Wood KM, Jack F, Angus B, Proctor SJ, Taylor PR. Northern Region Lymphoma Group. Hodgkin's disease in the elderly: a population-based study. *Br J Haematol* 2002;119:432-440.
57. Flavell KJ, Billingham LJ, Biddulph JP, Gray L, Flavell JR, Constantinou CM, et al. The effect of Epstein-Barr virus status on outcome in age- and sex-defined subgroups of patients with advanced Hodgkin's disease. *Ann Oncol* 2003;14:282-290.
58. Vestlev PM, Pallesen G, Sandvej K, Hamilton-Dutoit SJ, Bendtzen SM. Prognosis of Hodgkin's disease is not influenced by Epstein-Barr virus latent membrane protein. *Int J Cancer* 1992;50:670-671.
59. Lauritzen AF, Hording U, Nielsen HW. Epstein-Barr virus and Hodgkin's disease: a comparative immunological, in situ hybridization, and polymerase chain reaction study. *APMIS* 1994;102:495-500.
60. Kanavaros P, Jiwa M, van der Valk P, Walboomers J, Horstman A, Meijer CJ. Expression of Epstein-Barr virus latent gene products and related cellular activation and adhesion molecules in Hodgkin's disease and non-Hodgkin's lymphomas arising in patients without overt pre-existing immunodeficiency. *Hum Pathol* 1993;24:725-729.
61. van Gorp J, Jacobse KC, Broekhuizen R, Alers J, van den Tweel JG, de Weger RA. Encoded latent membrane protein 1 of Epstein-Barr virus on follicular dendritic cells in residual germinal centres in Hodgkin's disease. *J Clin Pathol* 1994;47:29-32.

62. Morente MM, Piris MA, Abraira V, Acevedo A, Aguilera B, Bellas C, et al. Adverse clinical outcome in Hodgkin's disease is associated with loss of retinoblastoma protein expression, high Ki67 proliferation index, and absence of Epstein-Barr virus-latent membrane protein 1 expression. *Blood* 1997;90:2429-2436.
63. Kanavaros P, Sakalidou A, Tzardi M, Darivianaki K, Delides G, Kazlaris B, et al. Frequent detection of Epstein-Barr virus (EBV), EBER transcripts and latent membrane protein-1 (LMP-1) in tumor cells in Hodgkin's disease arising in childhood. *Pathol Res Pract* 1994;190:1026-1030.
64. Gully ML, Glaser SL, Craig FE, Borowitz M, Mann RB, Shema SJ, et al. Guidelines for interpreting EBER in situ hybridization and LMP1 immunohistochemical tests for detecting Epstein-Barr virus in Hodgkin lymphoma. *Am J Clin Pathol* 2002;117:259-267.
65. Krugmann J, Tzankov A, Geschwendtner A, Fischhofer M, Grell R, Fend F, et al. Longer failure-free survival interval of Epstein-Barr virus-associated classical Hodgkin's lymphoma: a single-institution study. *Mod Pathol* 2003;16:566-573.
66. Glaser SL, Lin RJ, Stewart SL, Ambinder RF, Jarrett RF, Brousset P, et al. Epstein-Barr virus-associated Hodgkin's disease: epidemiologic characteristics in international data. *Int J Cancer* 1997;70:375-382.
67. Jarrett RF, Gallagher A, Jones DB, Alexander FE, Krajewski AS, Kelsey A, et al. Detection of Epstein-Barr virus genomes in Hodgkin's disease: relation to age. *J Clin Pathol* 1991;44:844-848.
68. Jarrett RF, MacKenzie J. Epstein-Barr virus and other candidate viruses in the pathogenesis of Hodgkin's disease. *Semin Hematol* 1999;36:260-269.
69. Lamy ME, Favart AM, Cornu C, Mendez M, Segas M, Burtonboy G. Study of Epstein Barr virus (EBV) antibodies: IgG and IgM anti-VCA, IgG anti-BA and Ig anti-EBNA obtained with an original microtiter technique: serological criterions of primary and recurrent EBV infections and follow-up of infectious mononucleosis-seroepidemiology of EBV in Belgium based on 5178 sera from patients. *Acta Clin Belg* 1982;37:281-298.
70. Huh J, Park C, Juhng S, Kim CE, Poppema S, Kim C. A pathologic study of Hodgkin's disease in Korea and its association with Epstein-Barr virus infection. *Cancer* 1996;77:949-955.
71. Murray PG, Billingham LJ, Hassen HT, Flavell JR, Nelson PN, Scott K, et al. Effect of Epstein-Barr virus infection on response to chemotherapy and survival in Hodgkin's disease. *Blood* 1999;94:442-447.
72. Jarrett RF, Stark GL, White J, Angus B, Alexander FE, Krajewski AS, et al. Impact of tumor Epstein-Barr virus status on presenting features and outcome in age-defined subgroups of patients with classical Hodgkin lymphoma: a population-based study. *Blood* 2005;106:2444-2451.

Copyright of Leukemia & Lymphoma is the property of Taylor & Francis Ltd and its content may not be copied or emailed to multiple sites or posted to a listserv without the copyright holder's express written permission. However, users may print, download, or email articles for individual use.